

CRUVEILHIER

ANATOMIE

LÉSIONS DE L'APPAREIL
DE LA DIGESTION ET DE
LES DÉPENDANCES
PLANCHES

II.

MALADIES DE L'ESTOMAC. (Ramollissement pultacé.)

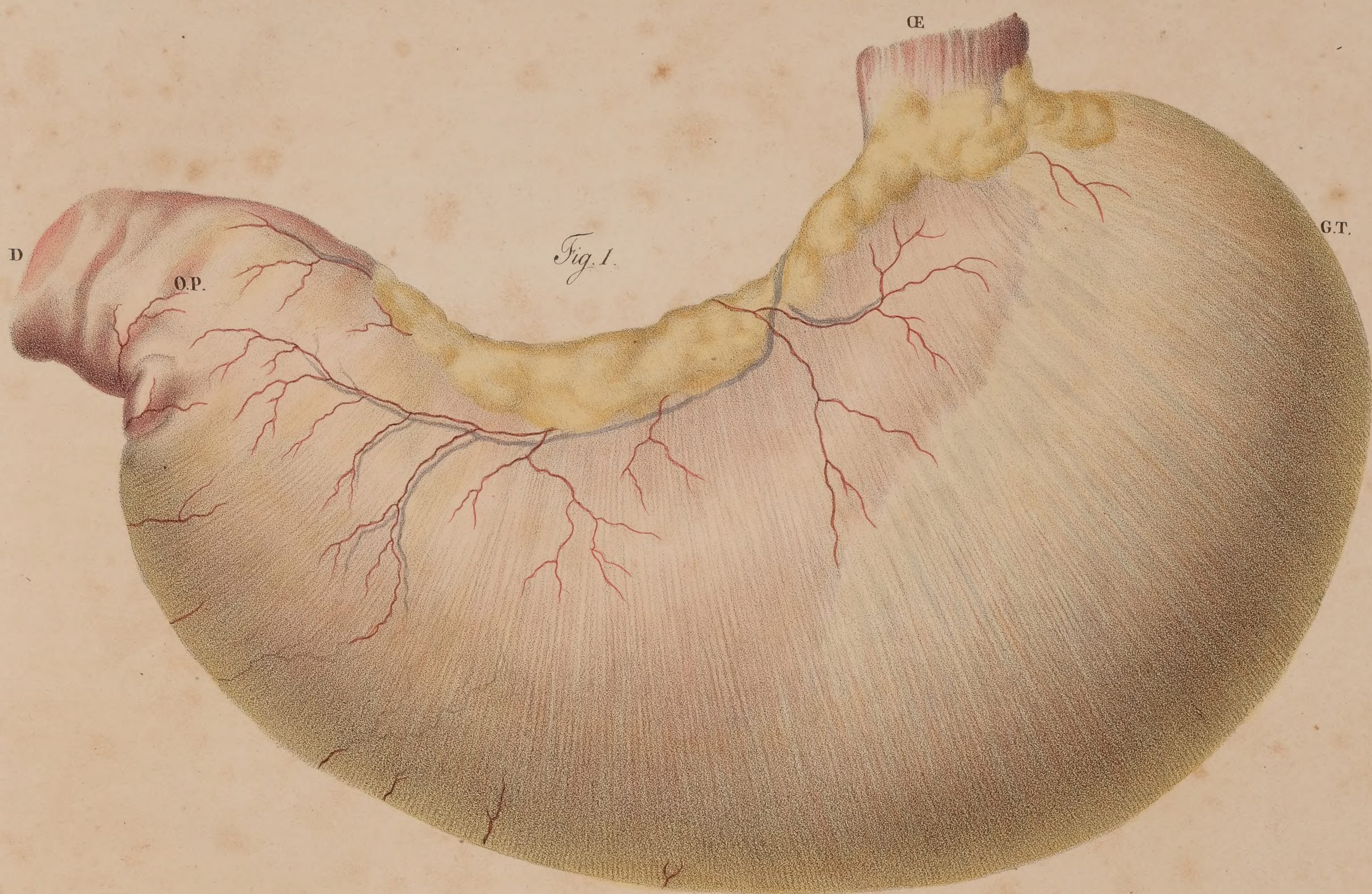

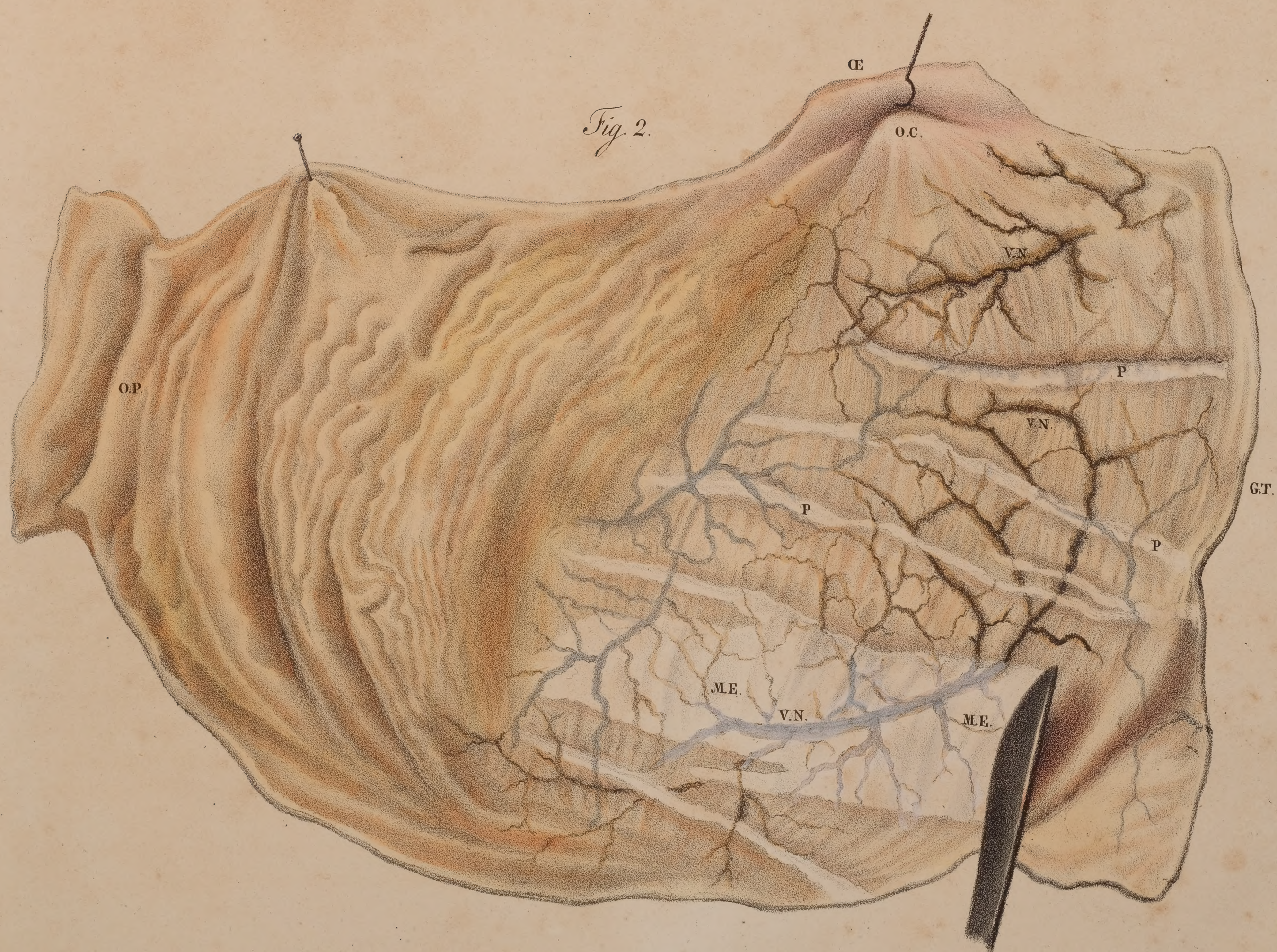

MALADIES DE L'ESTOMAC. (Ramollissement gelatiniforme.)



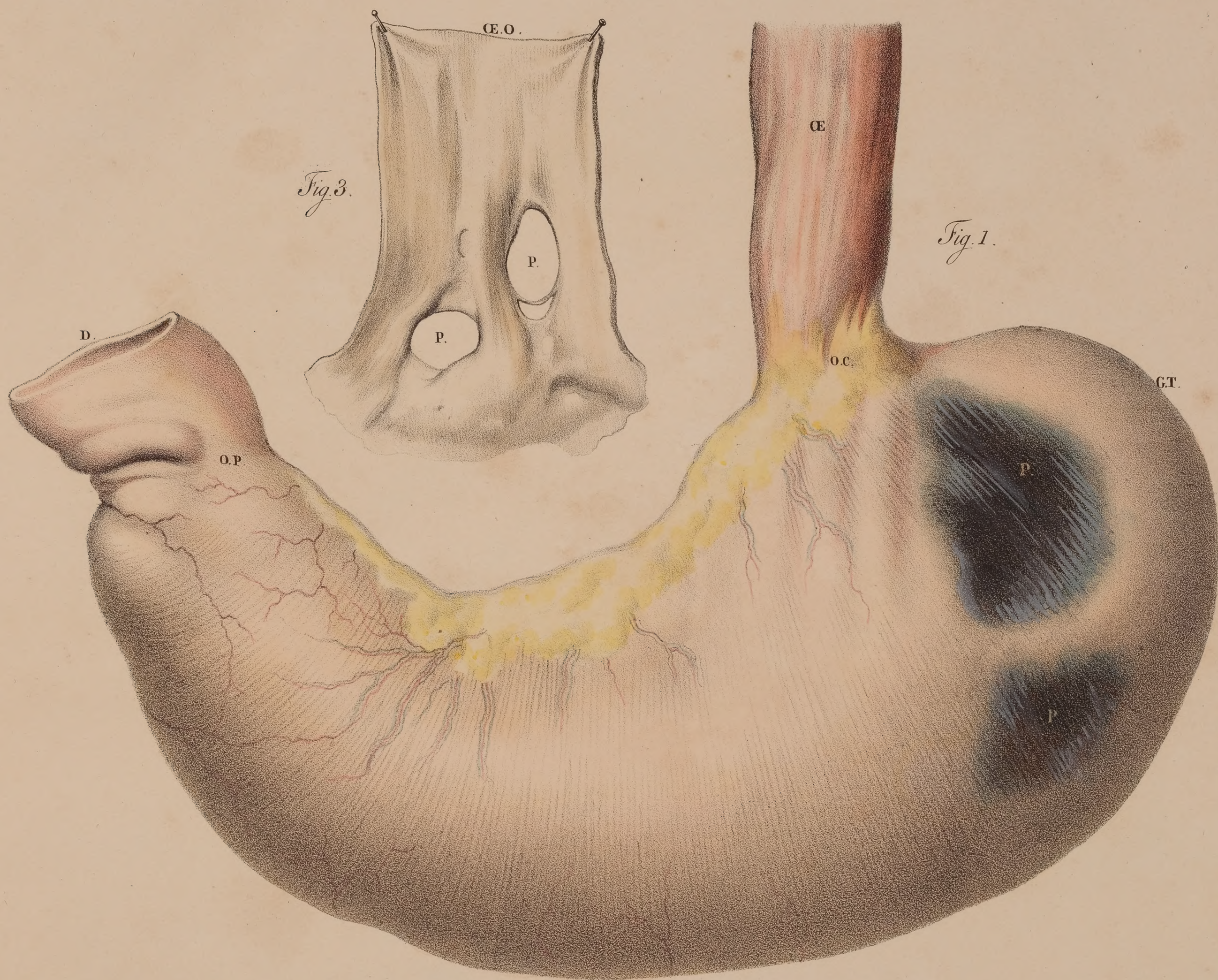

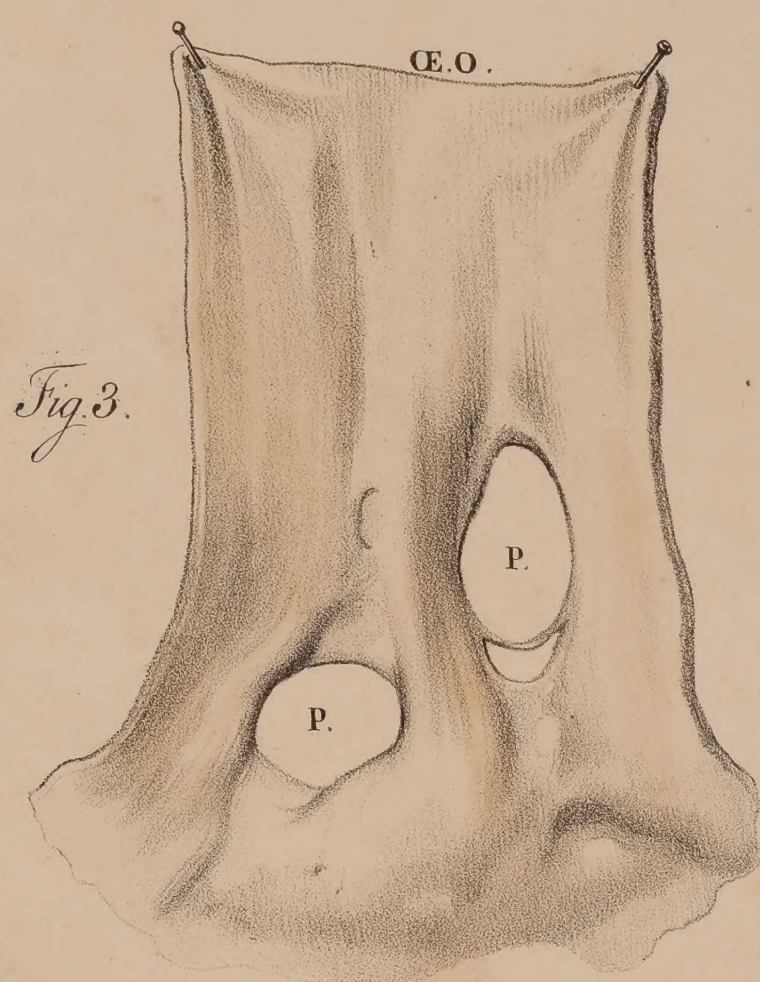

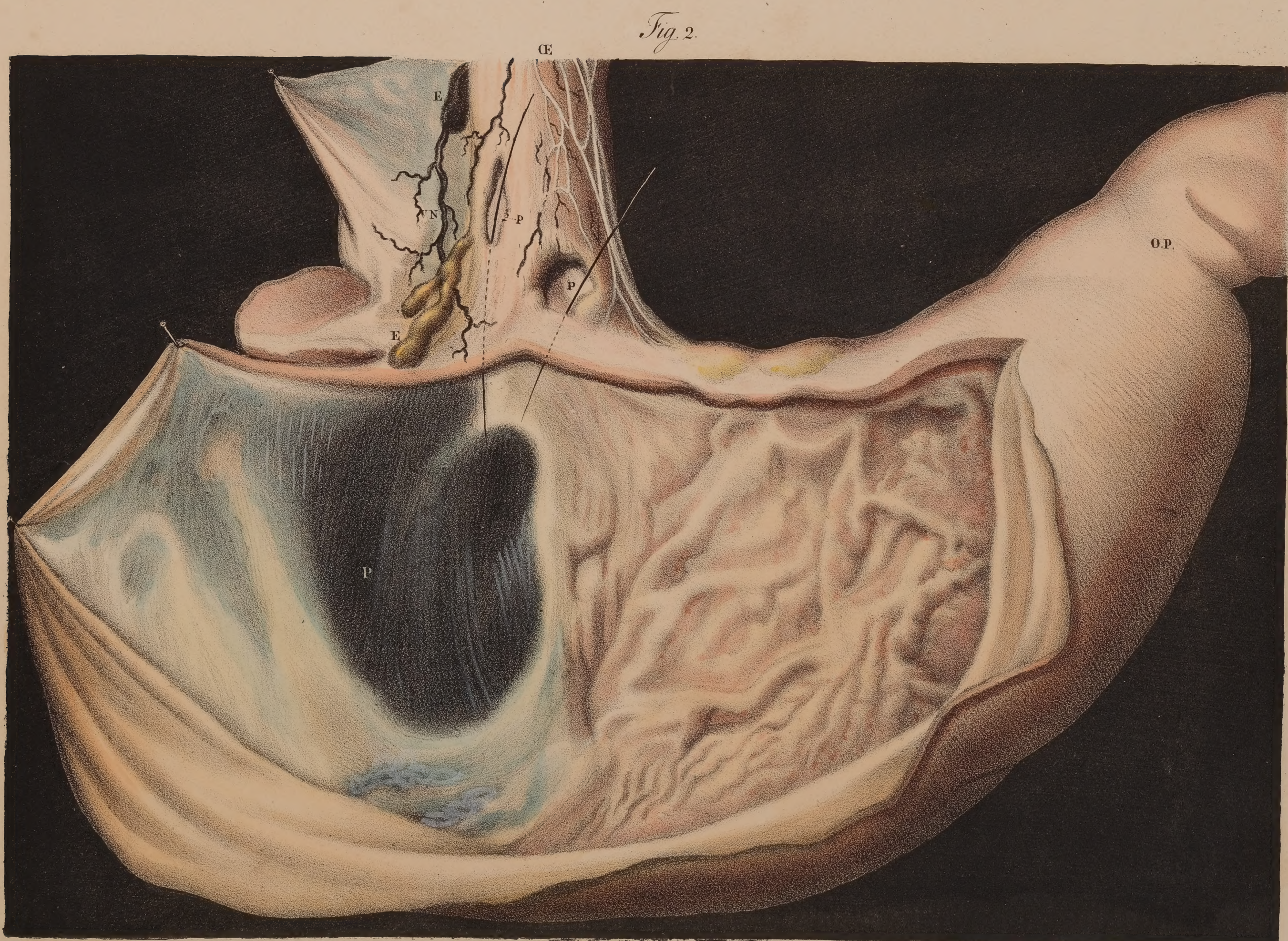

MALADIES DE L'ESTOMAC.

20.^e Livraison, Pl. 5.

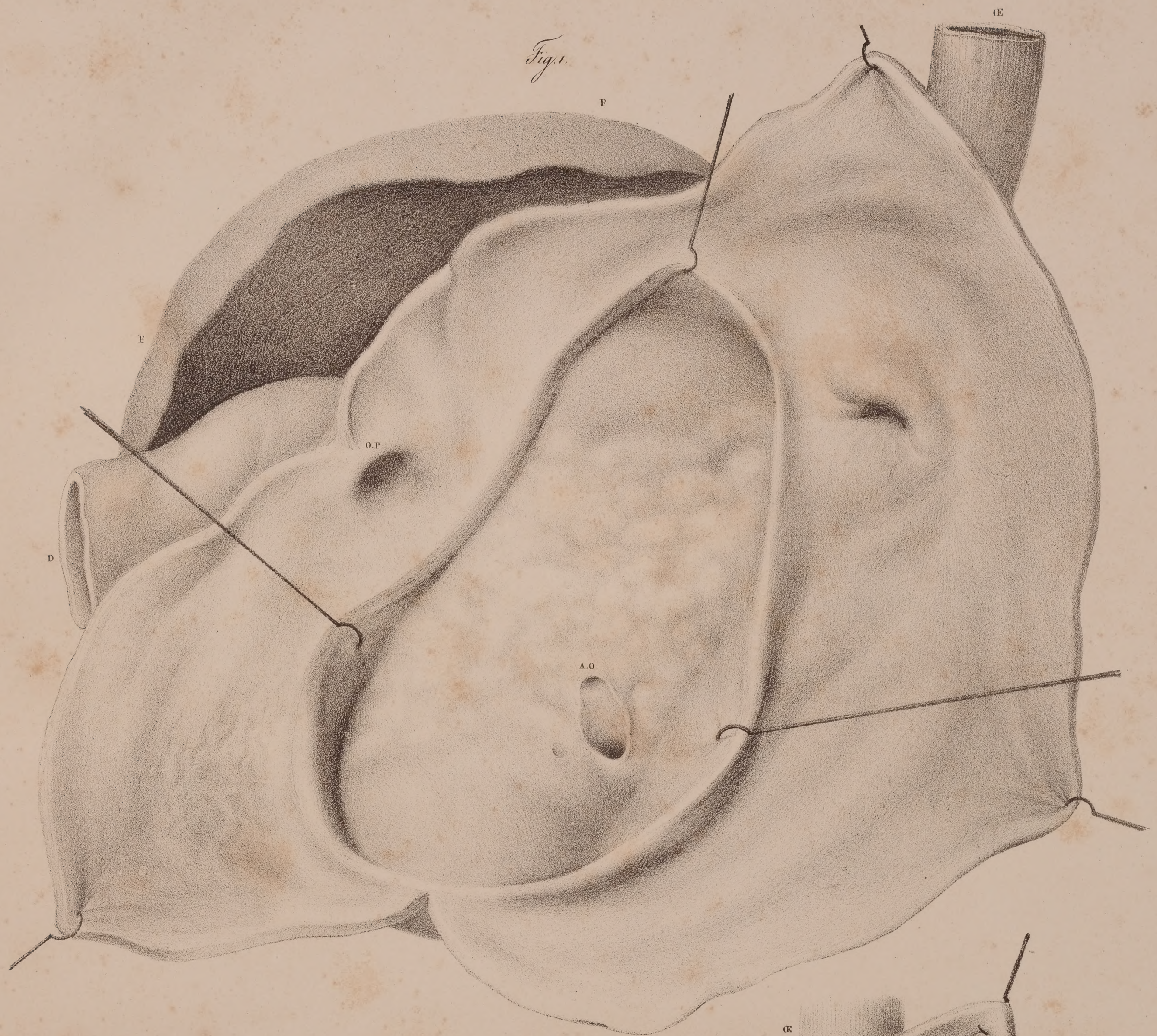

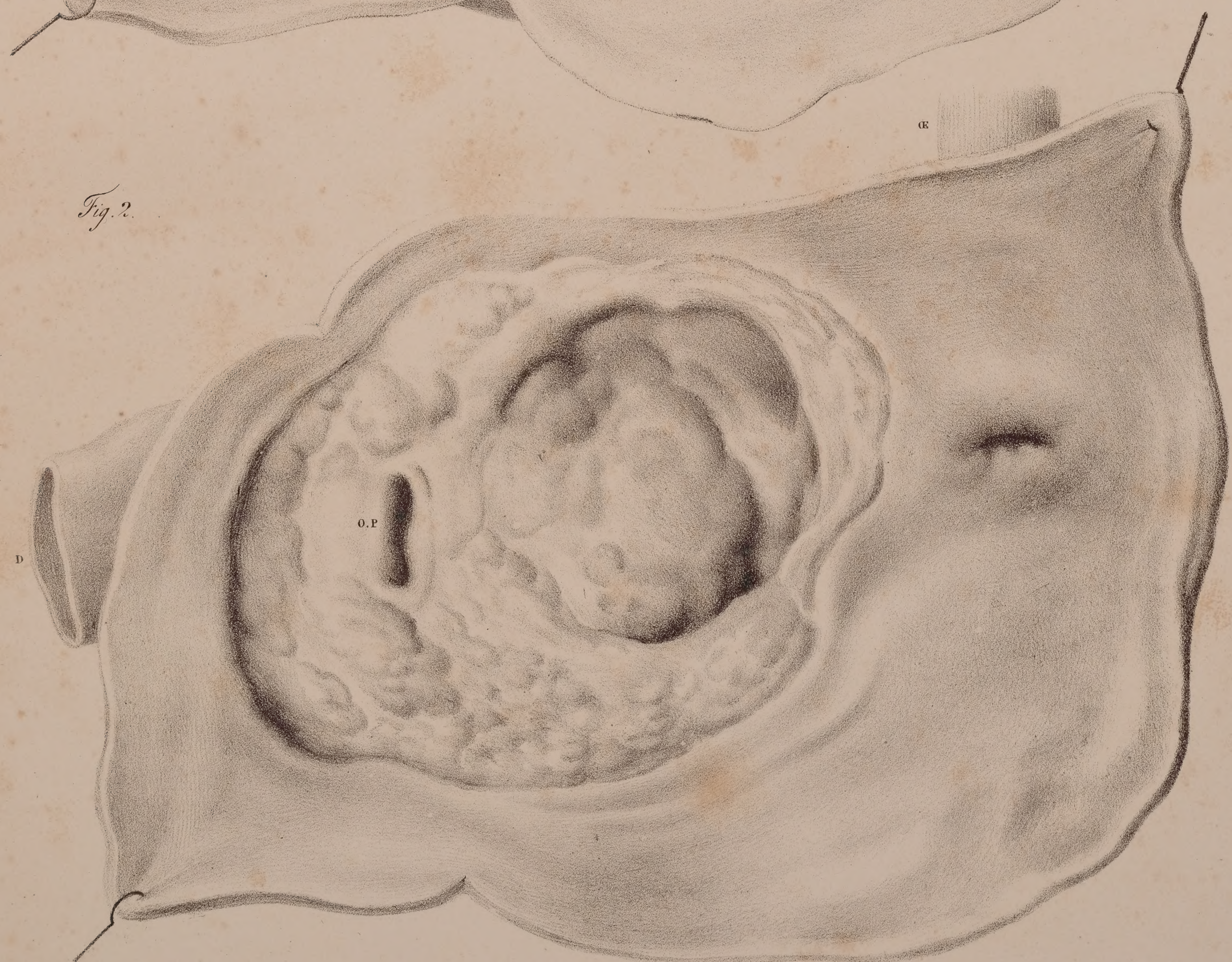

a. Chazal.

L. de Benard.

MALADIES DE L'ESTOMAC.

20^e Livraison, Pl. 6.





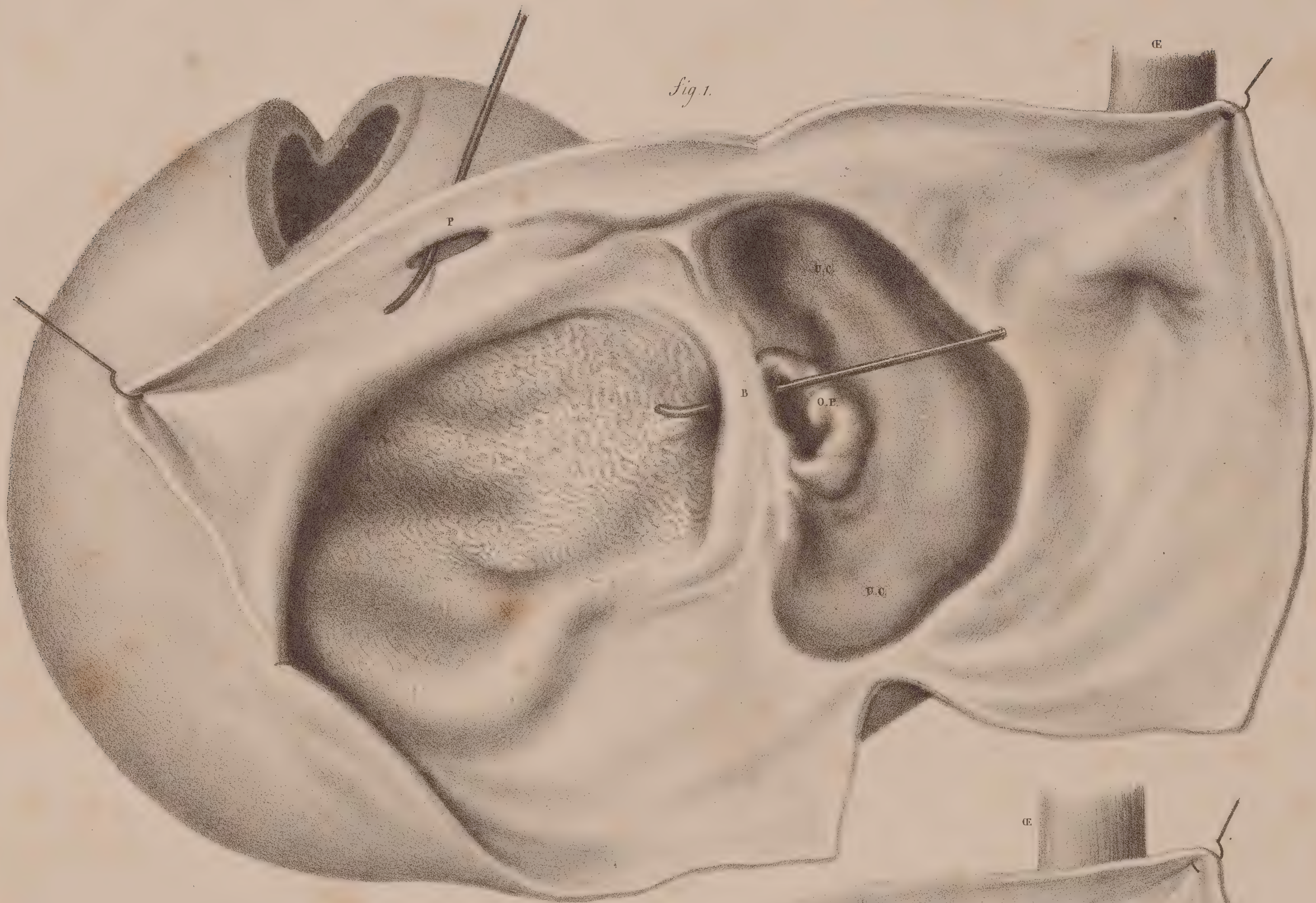

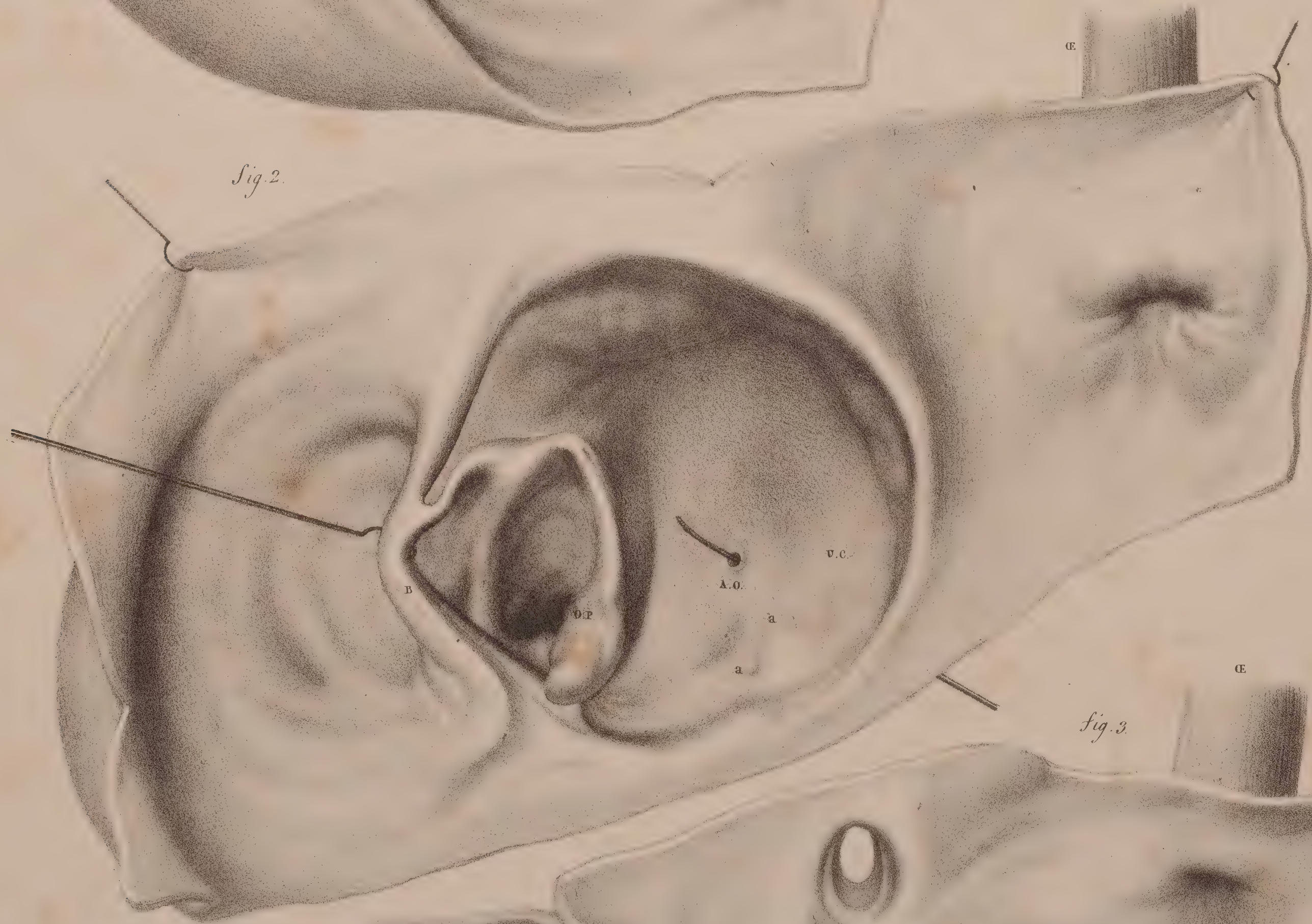

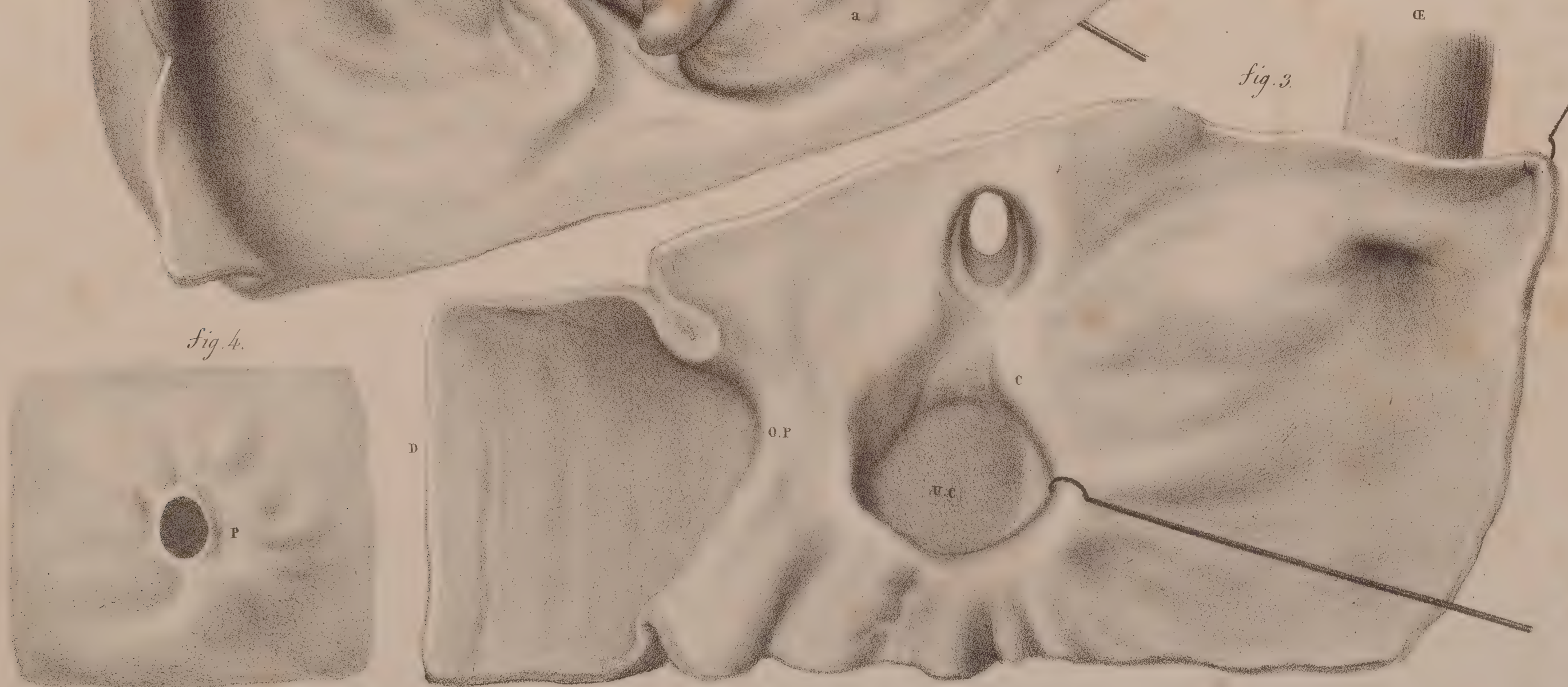

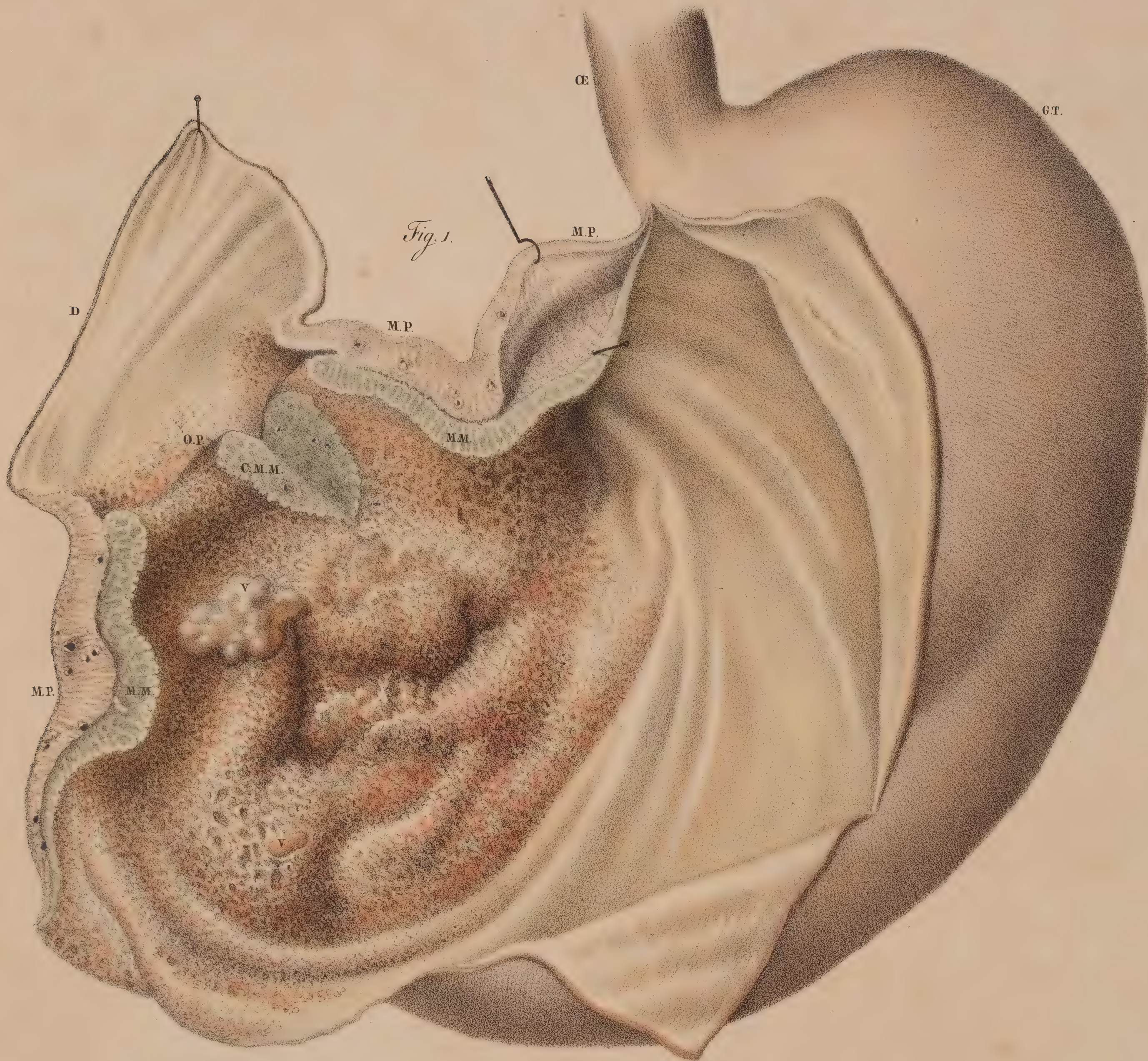

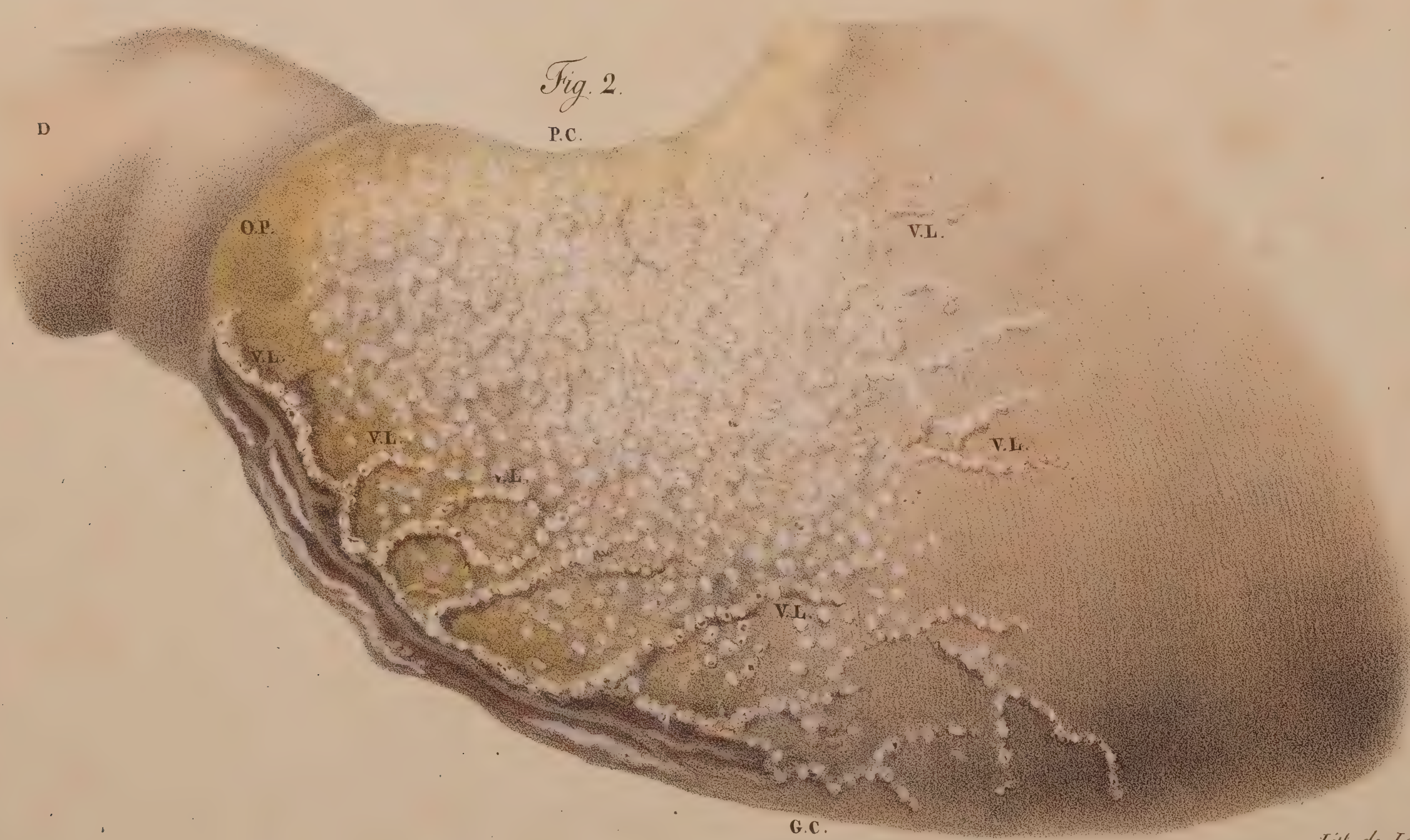

MALADIES DE L'ESTOMAC.
(Cancers.)

Fig. 1.^{re}



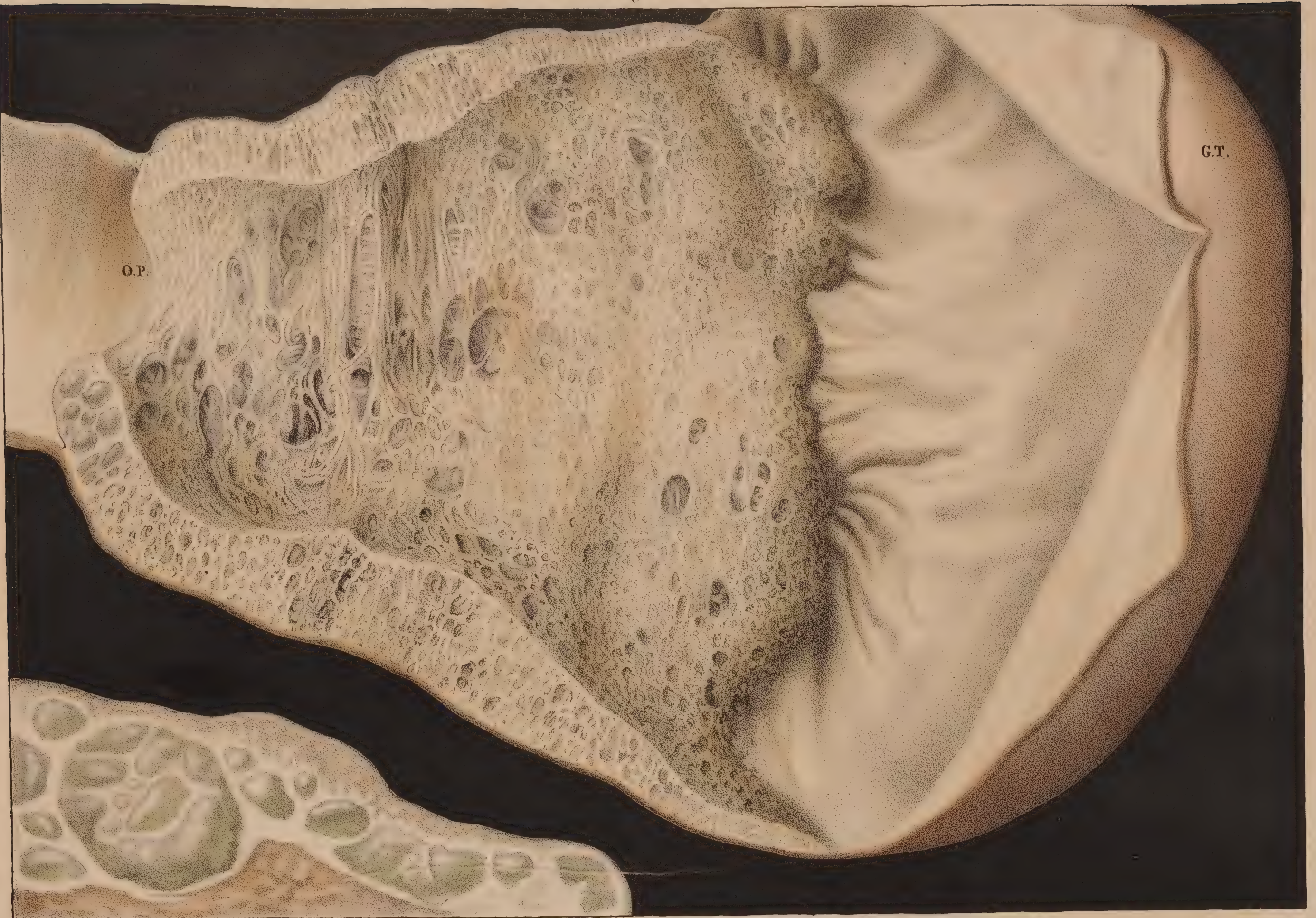

Fig. 2.





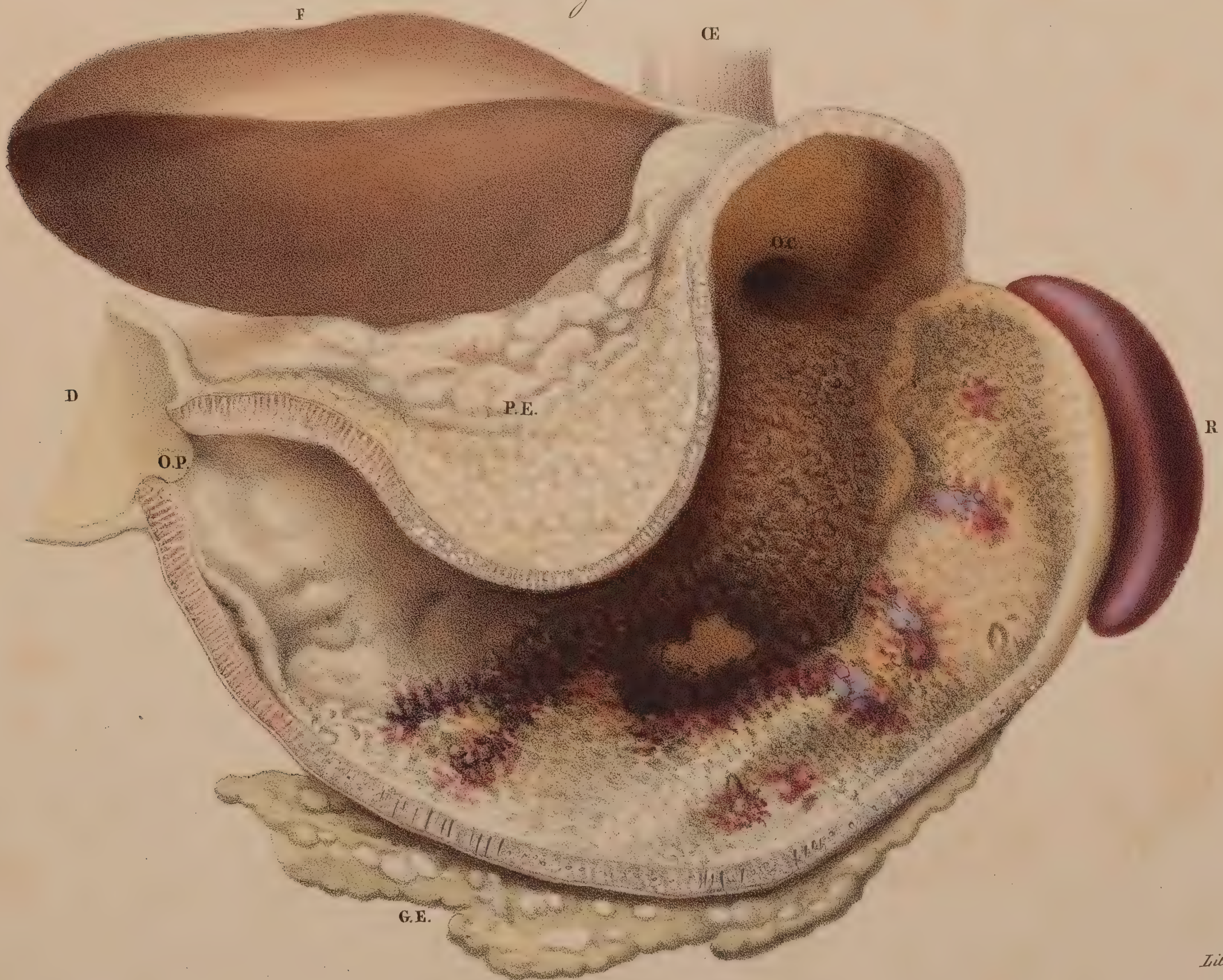

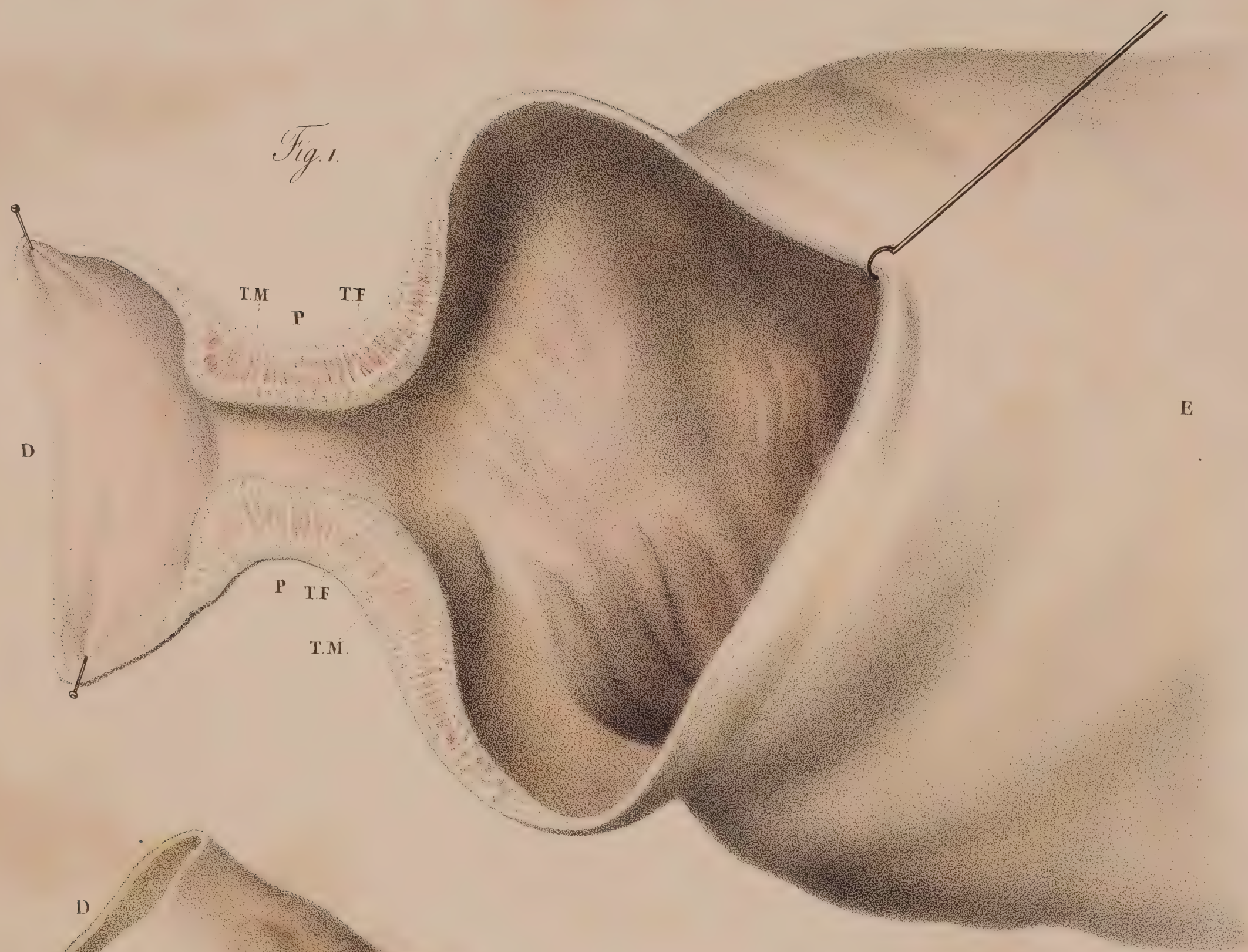

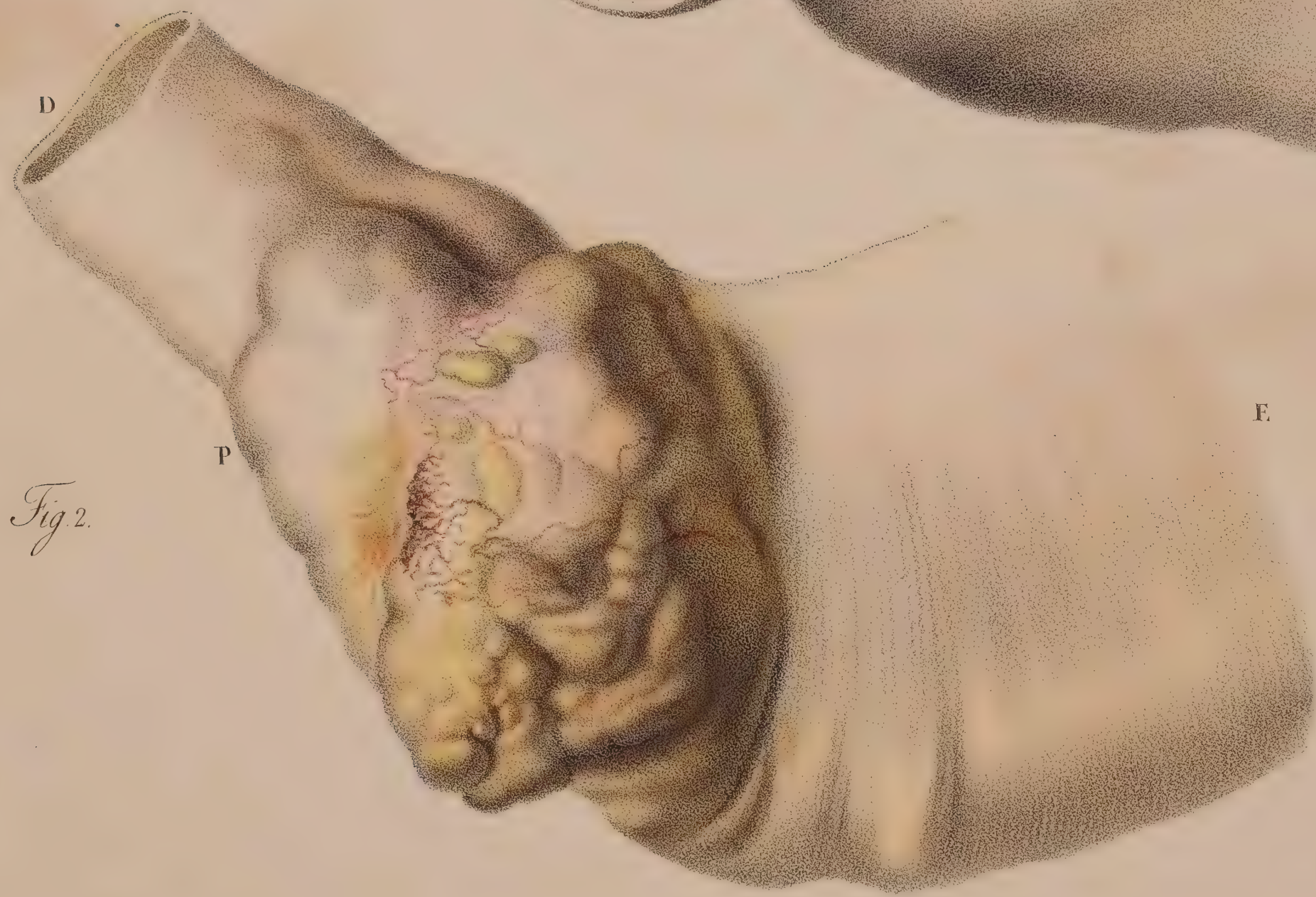

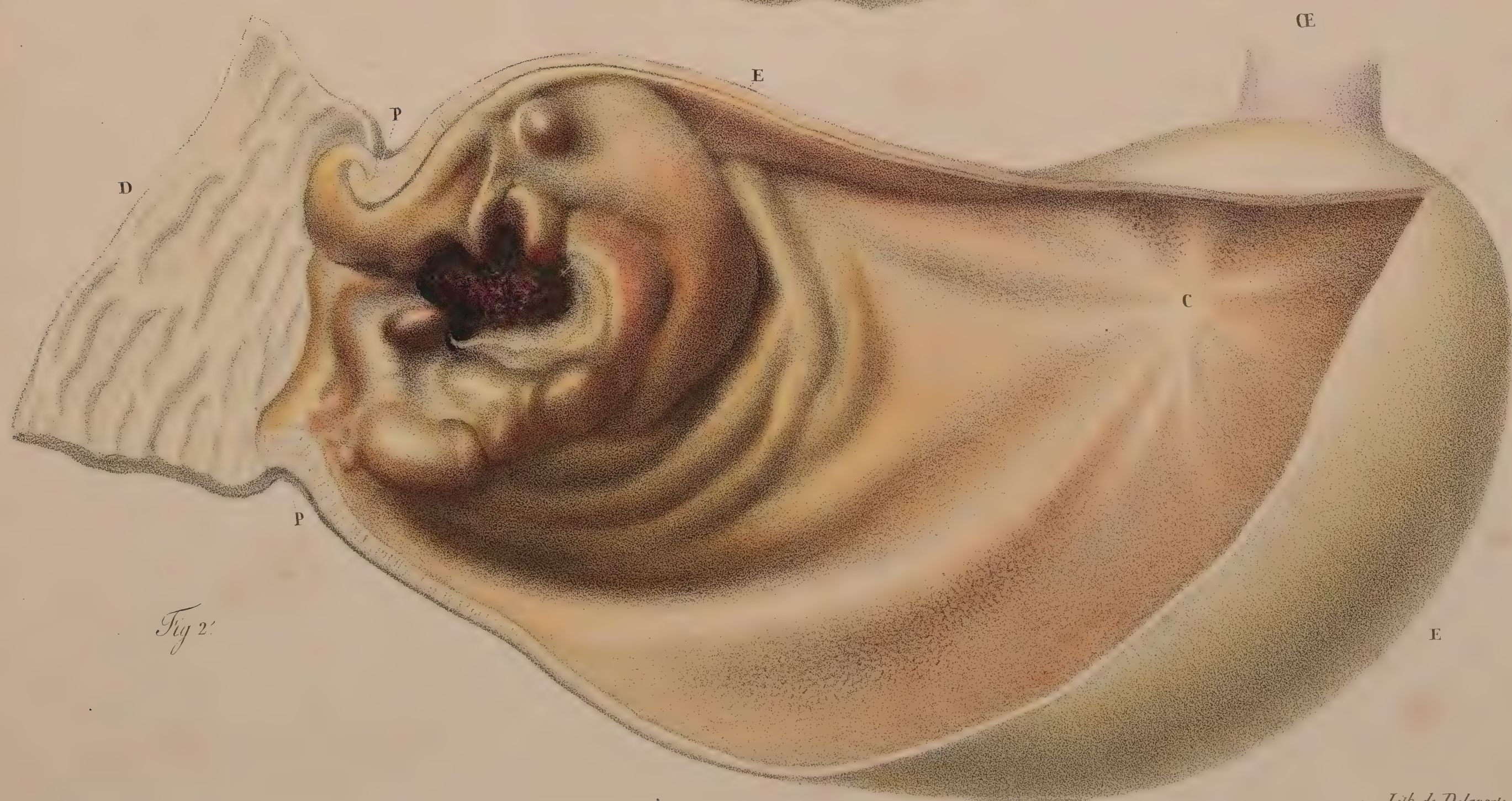

MALADIES DE L'ESTOMAC.

(Ulcères.)

MALADIES DE L'ESTOMAC .

(Ulcères.)



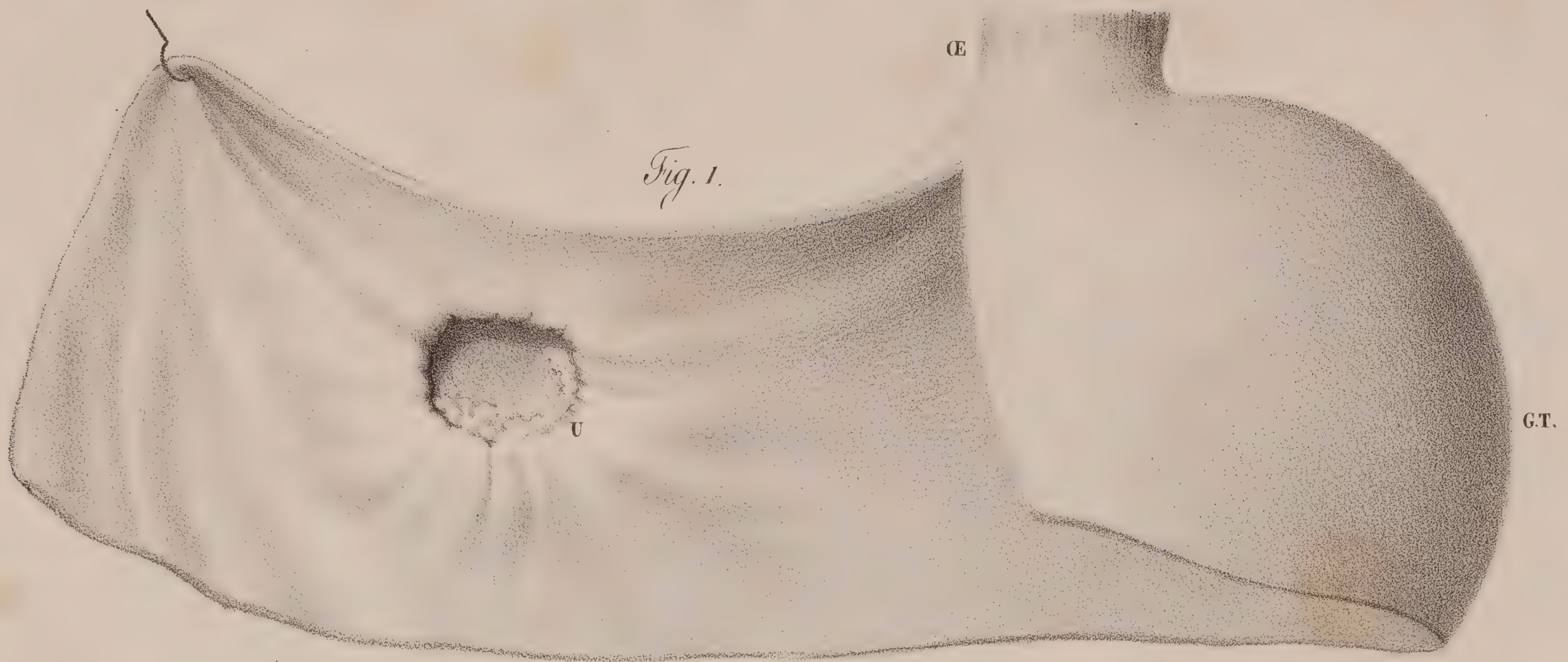

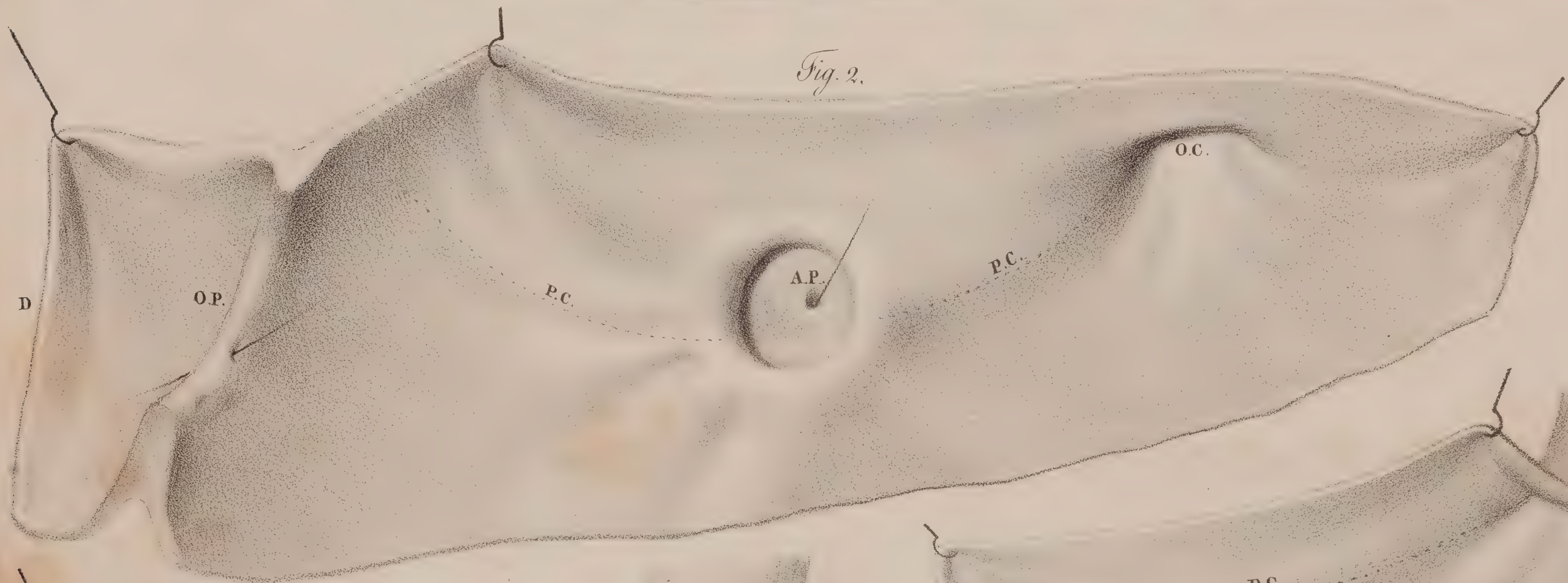

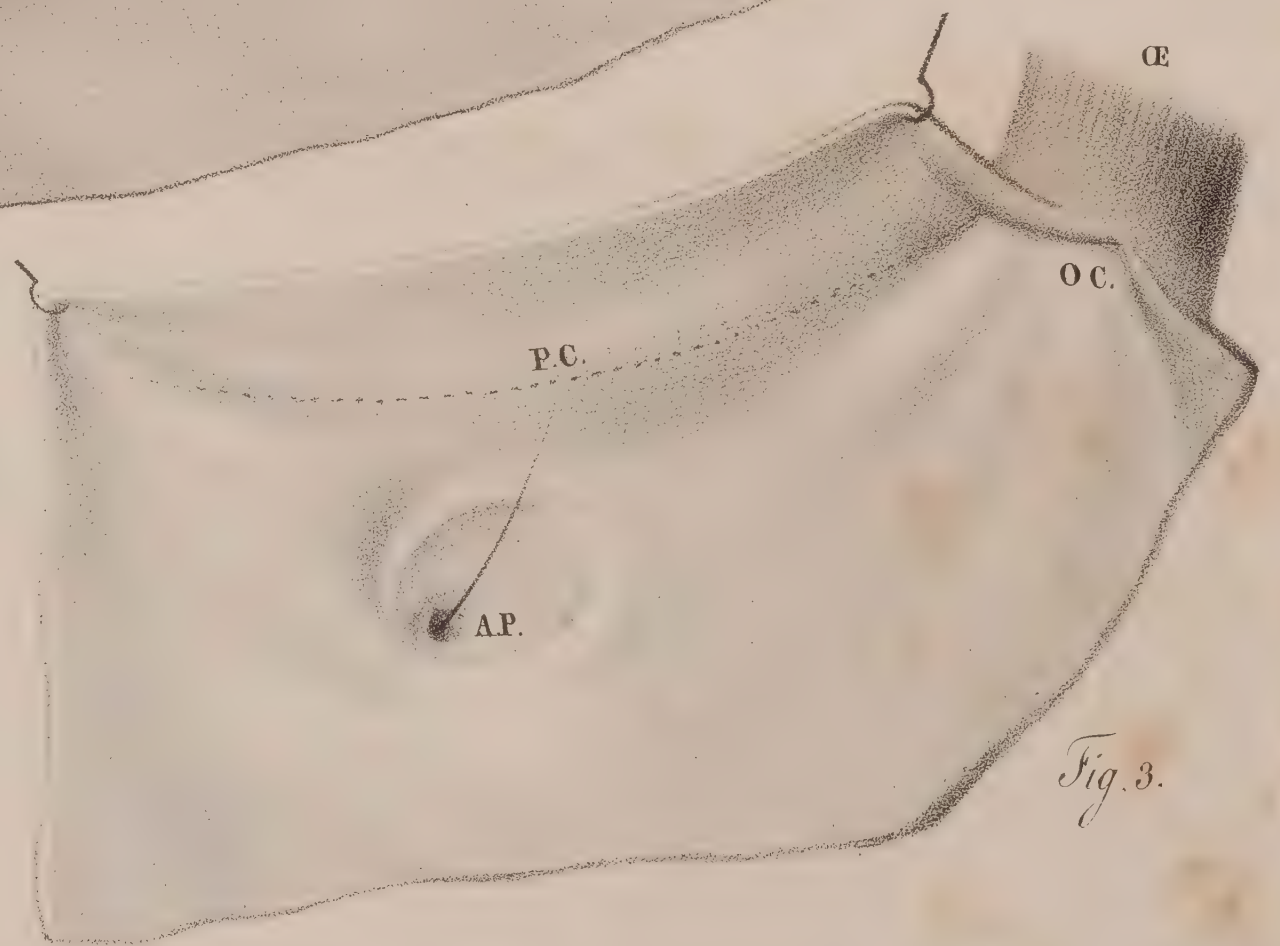

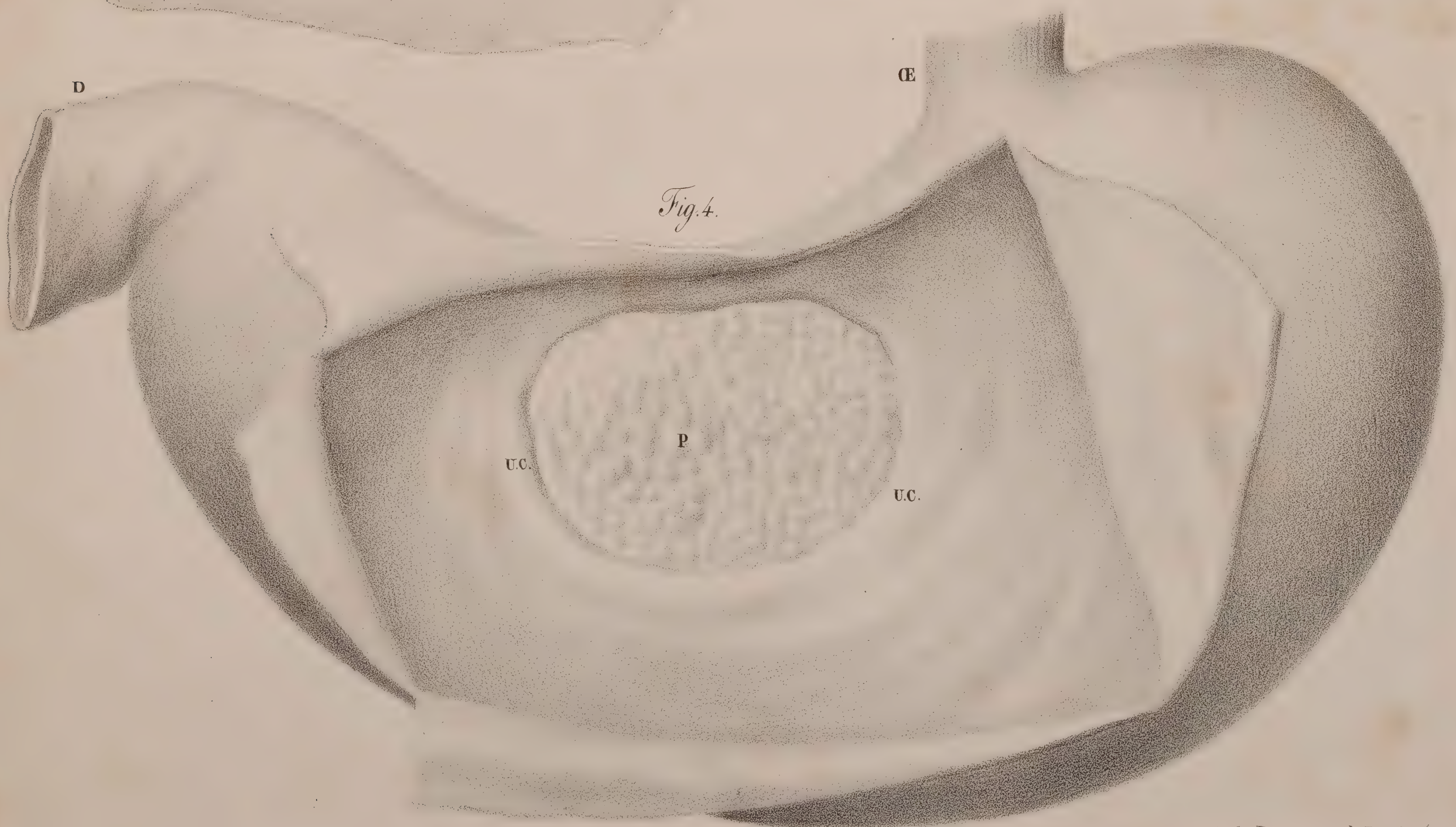

MALADIES DE L'ESTOMAC ET DES INTESTINS.





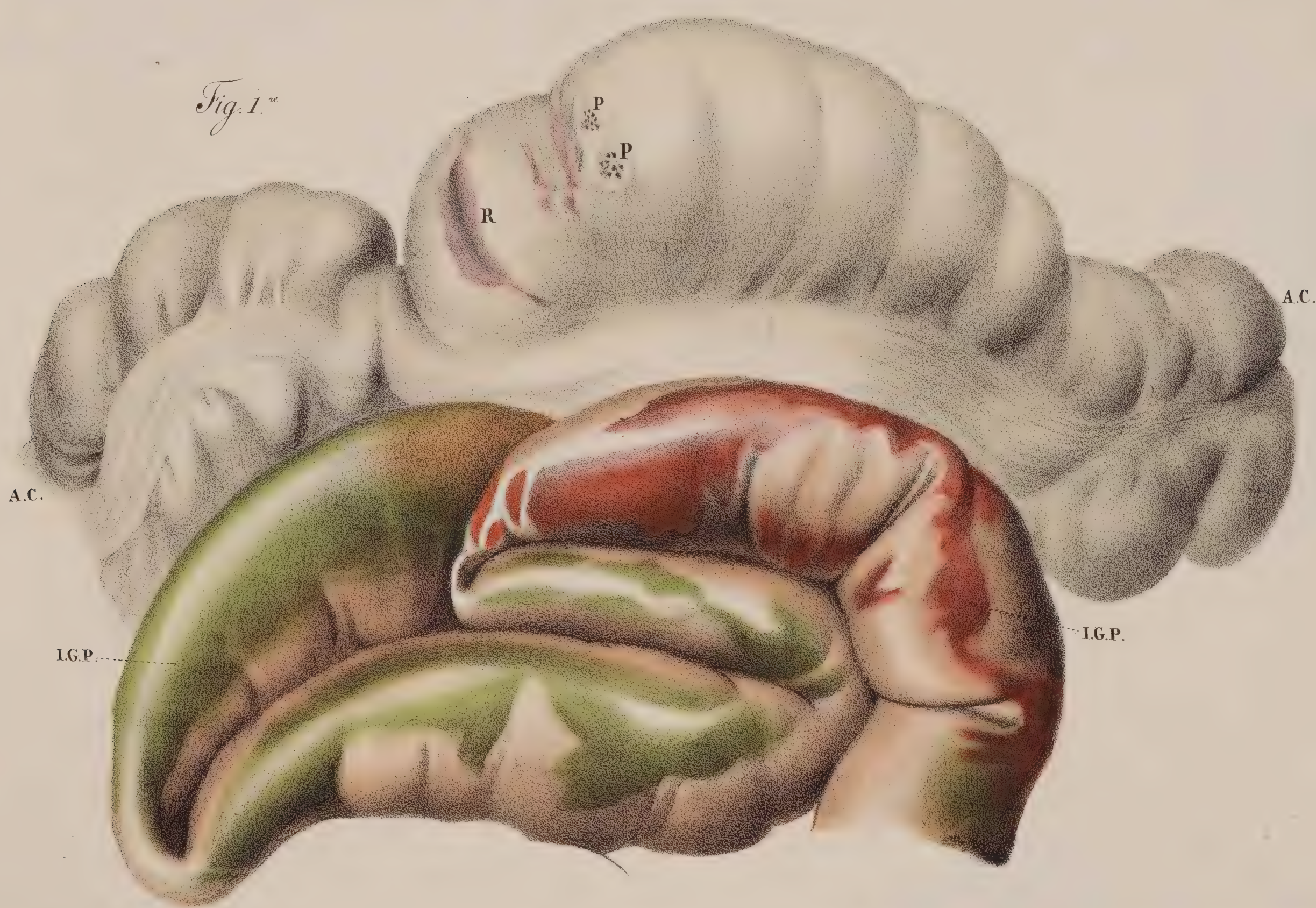

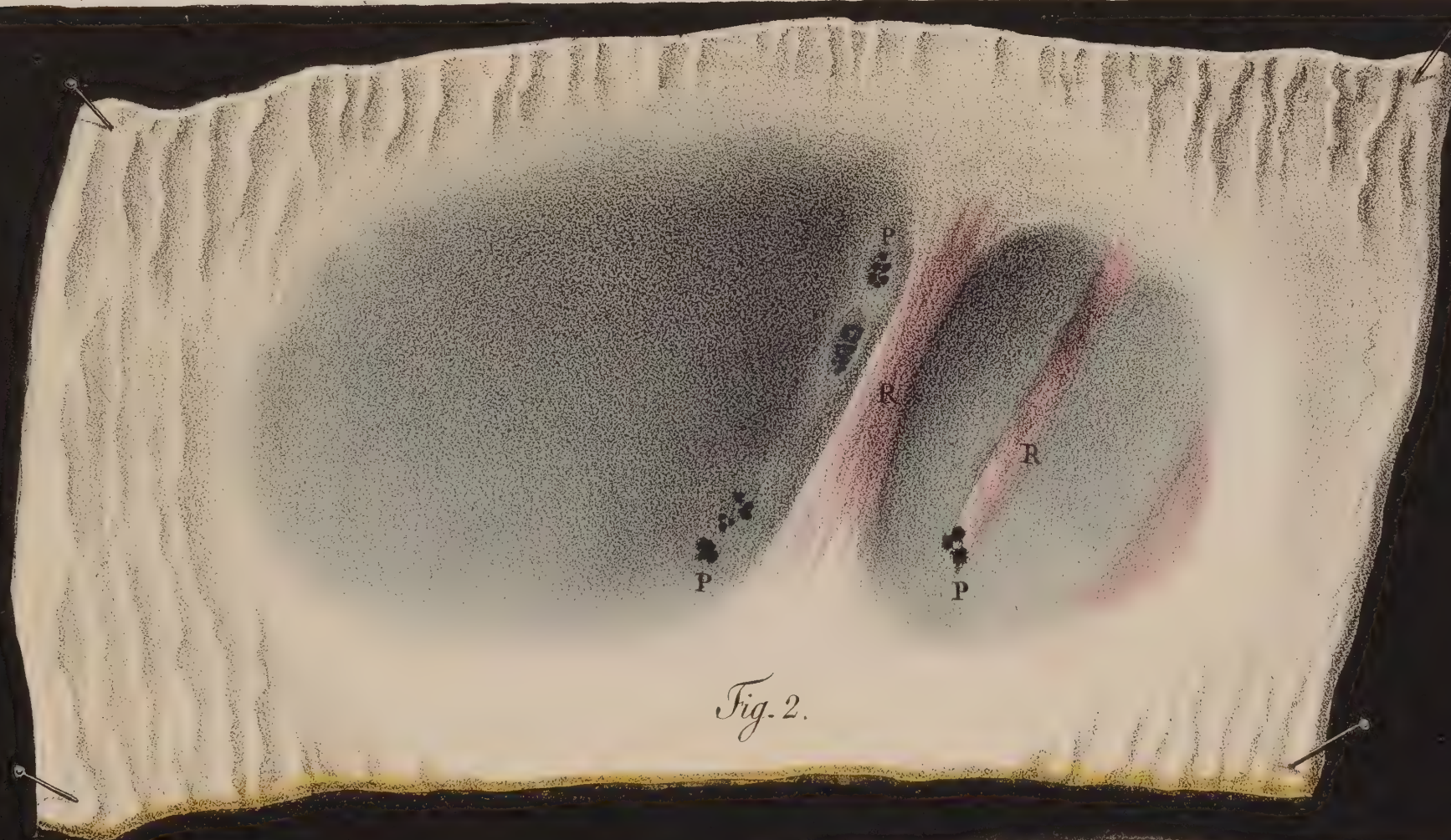

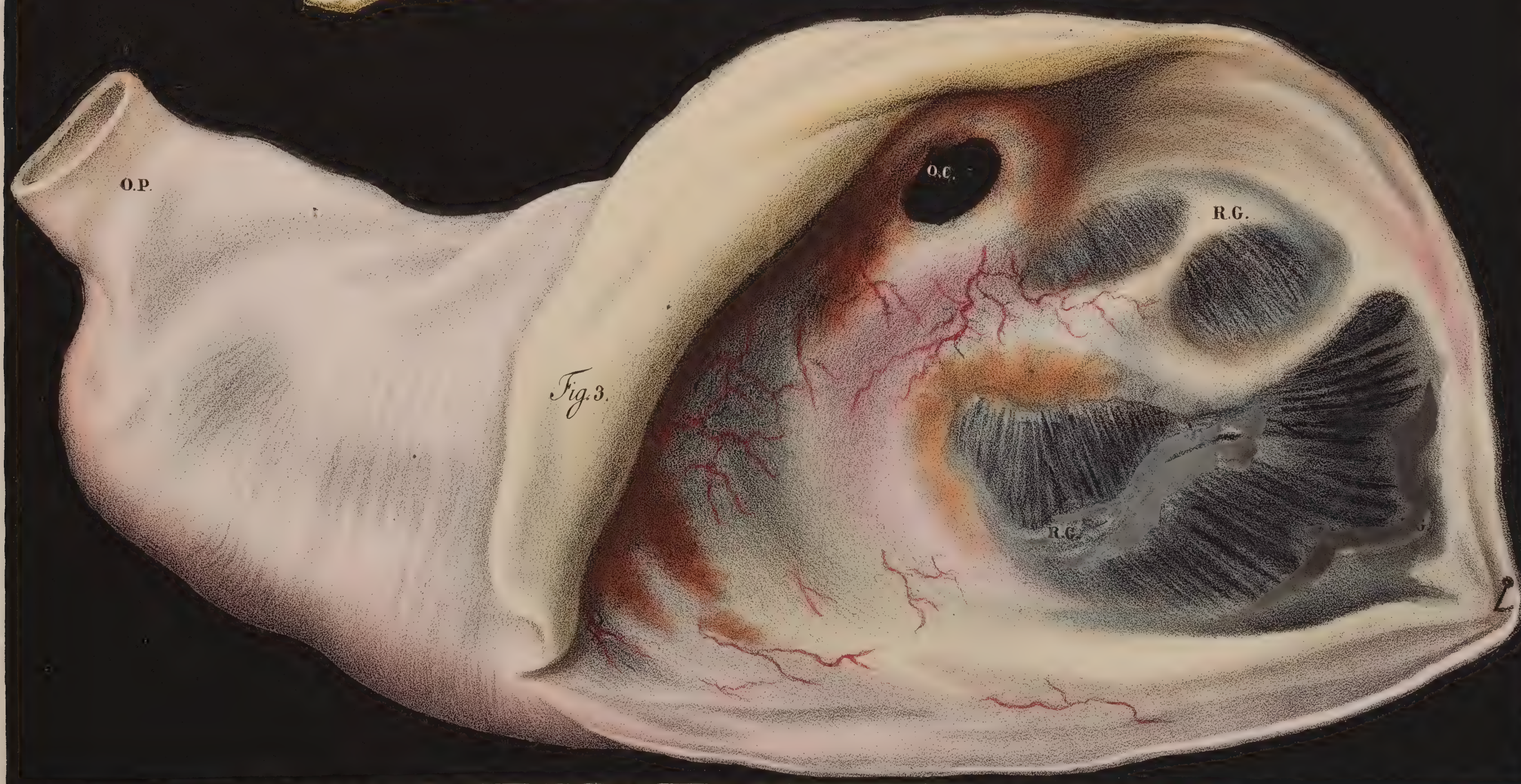

MALADIES DE L'ESTOMAC.

14.^e Livraison. Pl. I.^{re}

Choléra-morbus.

œ

G.T.

Fig. 1.^{re}

P.

D

œ

Fig. 2.

P

D

œ

Fig. 3.

D

P

F

F

F

F

MALADIES DES INTESTINS.

114.^e Livraison, Pl. 2.

Choléra-morbus.



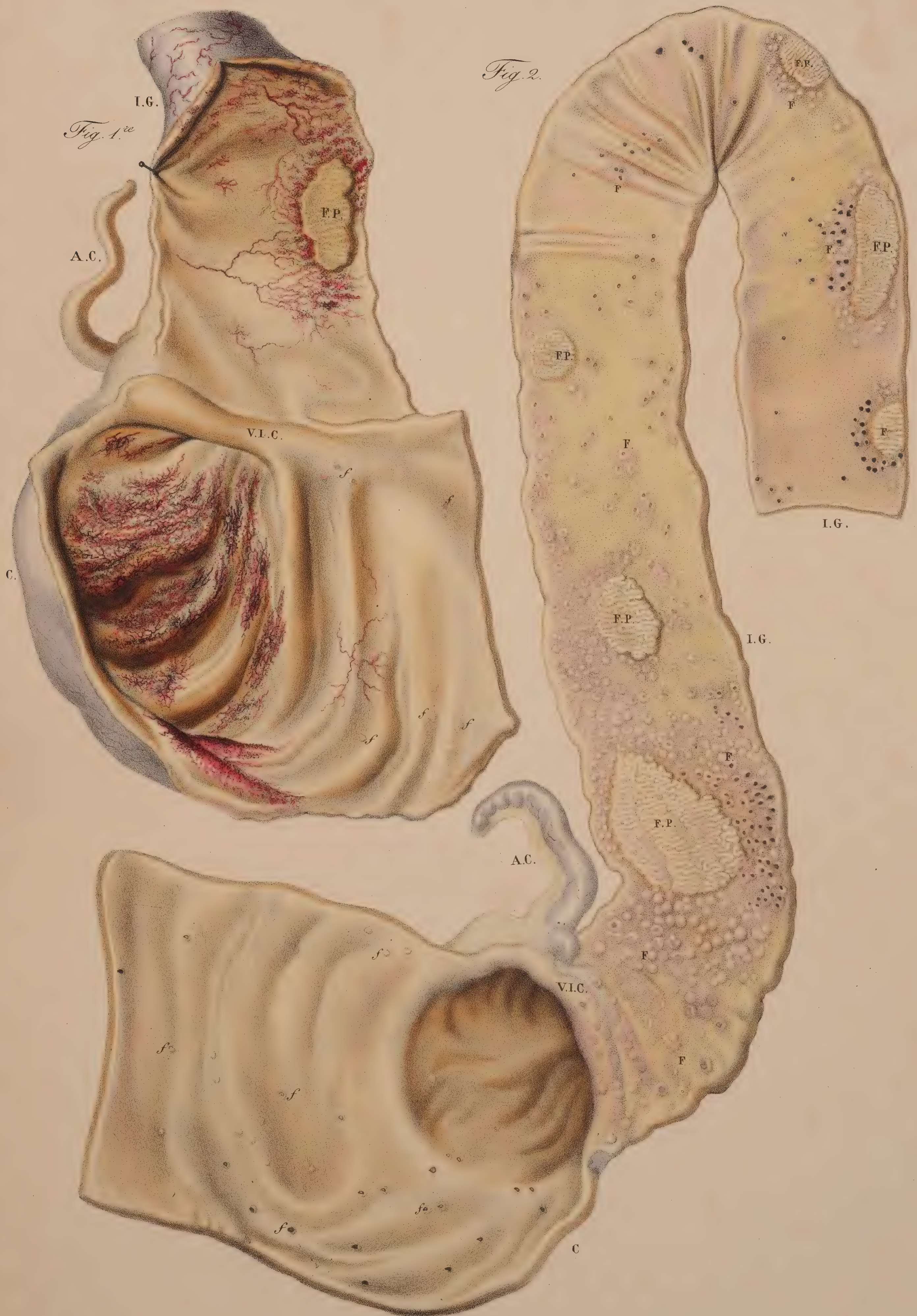

MALADIES DES INTESTINS.

14^e Livraison, Pl. 3.

Choléra-morbus.



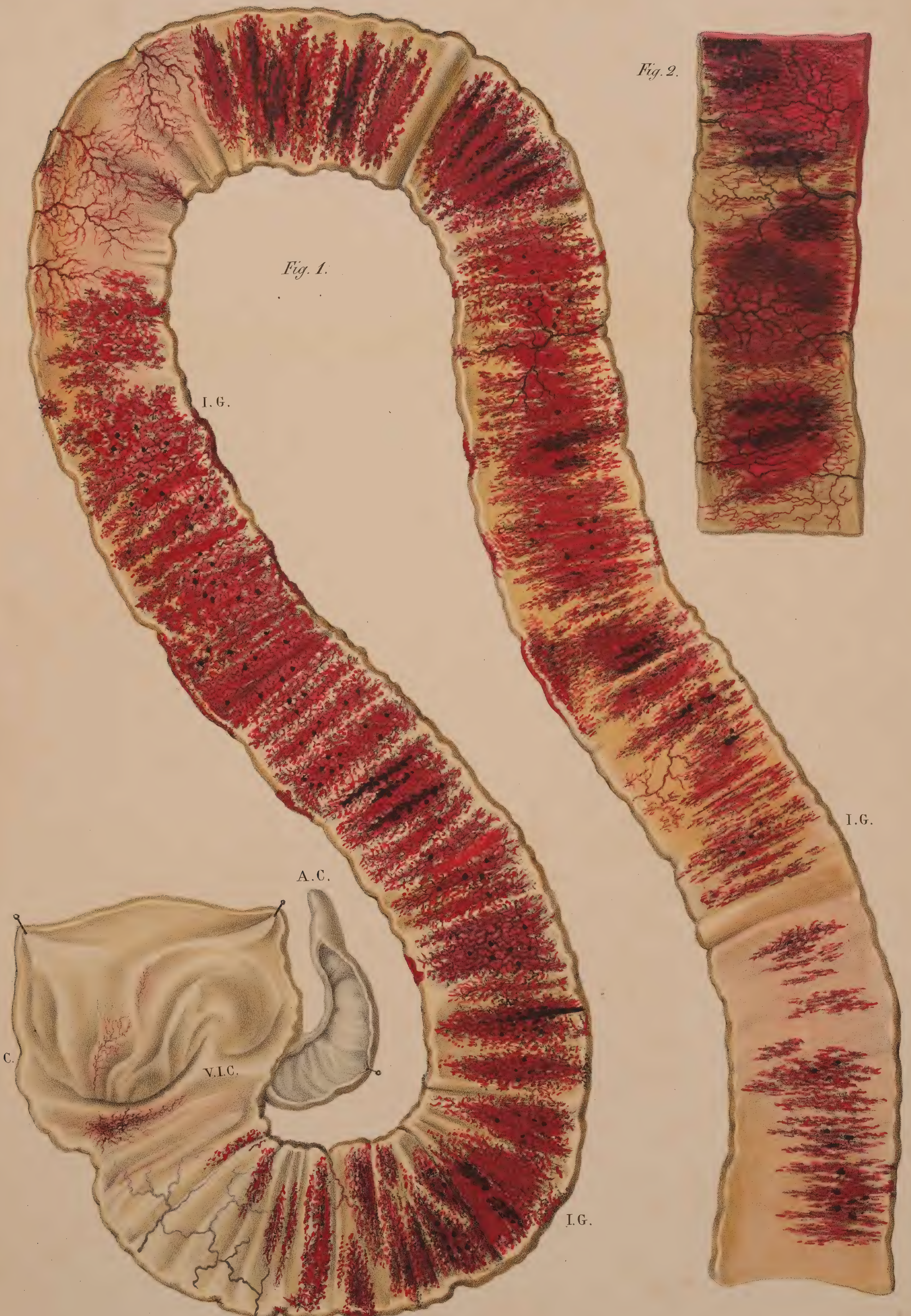

MALADIES DES INTESTINS.

14^e Livraison. Pl. 4.

Choléra-morbus.



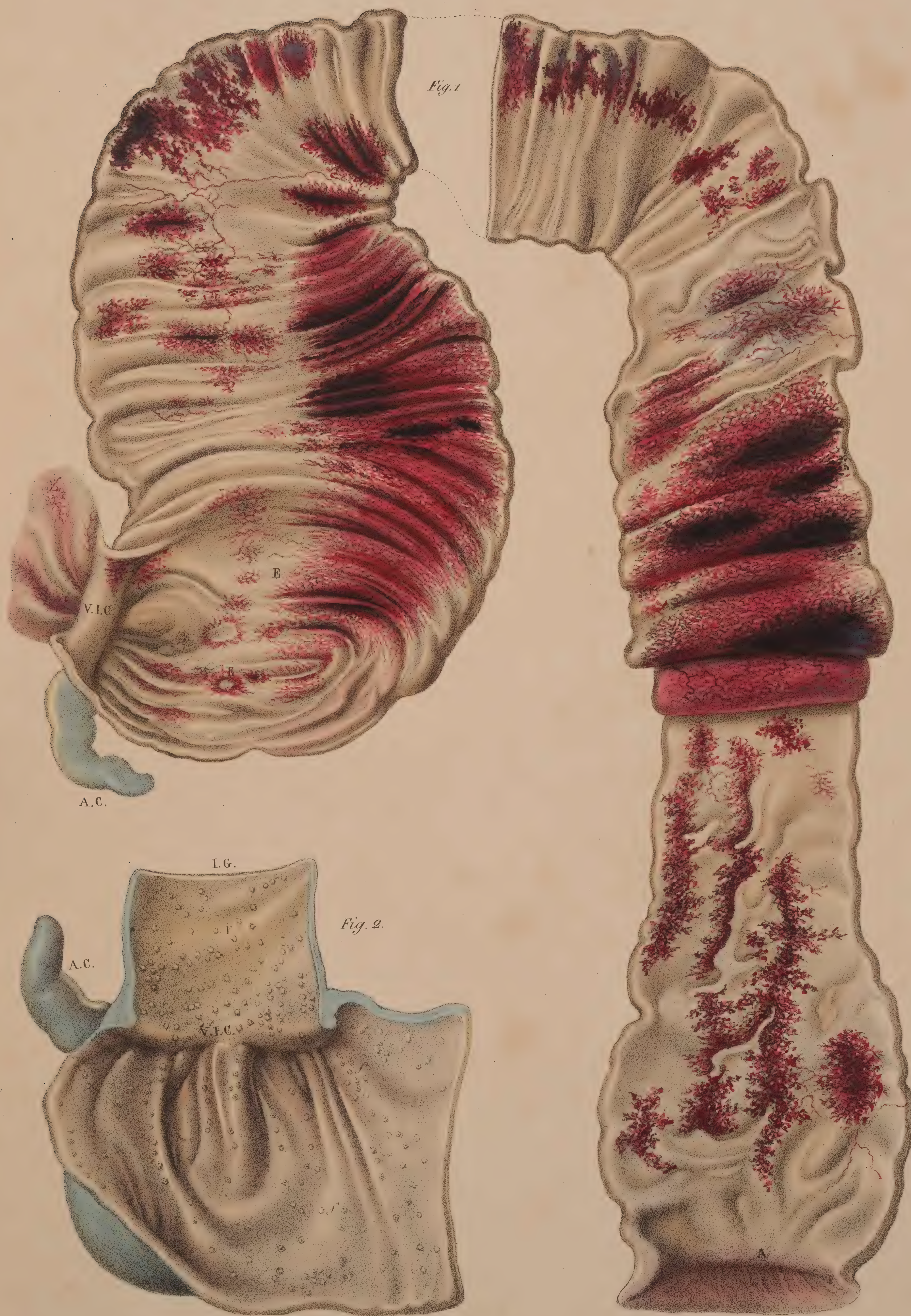

A. Chazal. del.

Lith. de Béard.

MALADIES DES INTESTINS .

11.^e Livraison, PL. 5.

Choléra - morbus.



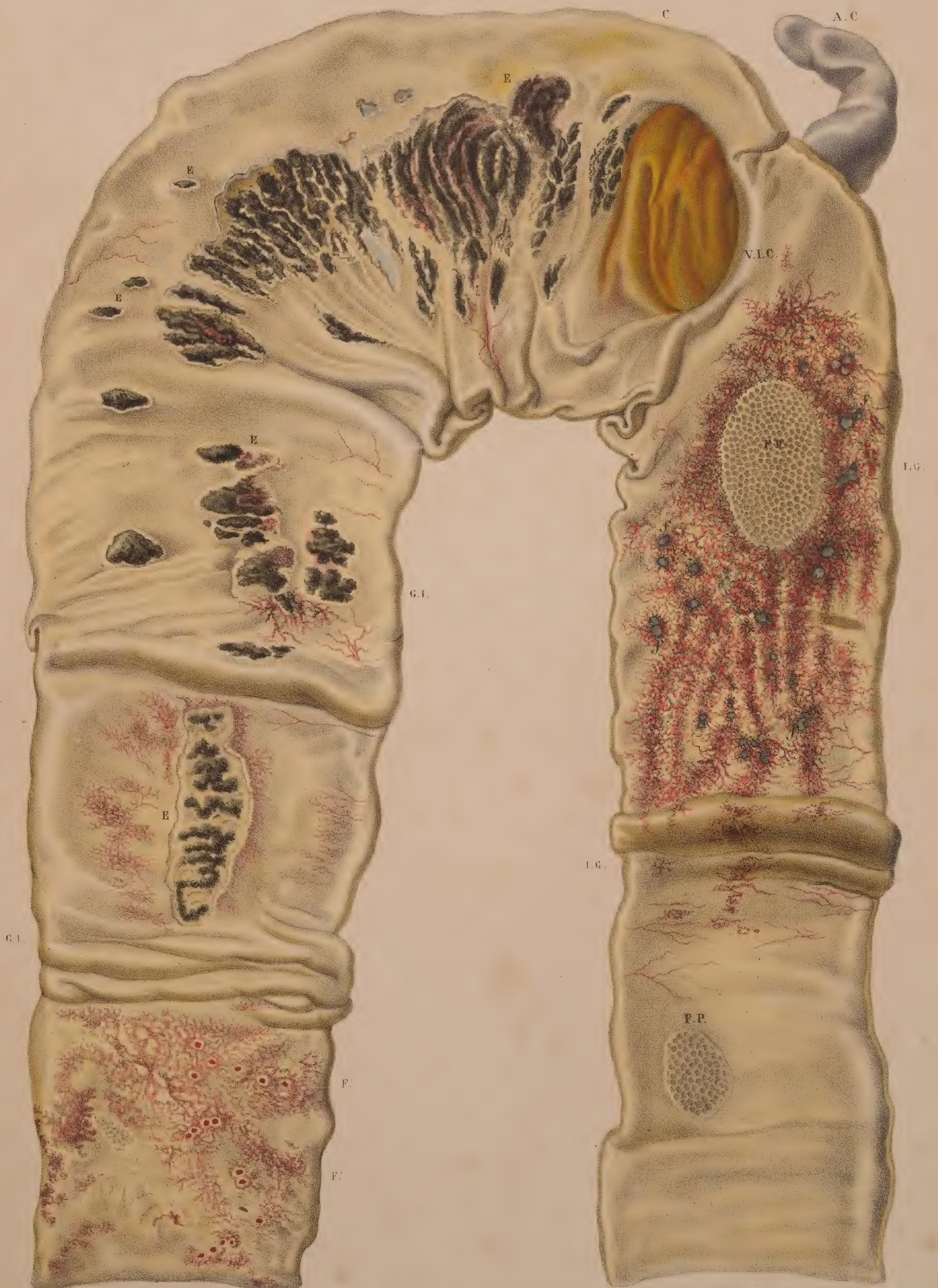

MALADIES DE L'INTESTIN GRÊLE (Entérite Folliculeuse aigue)



MALADIES DE L'INTESTIN GRÊLE. (Enterite folliculeuse aigue.)

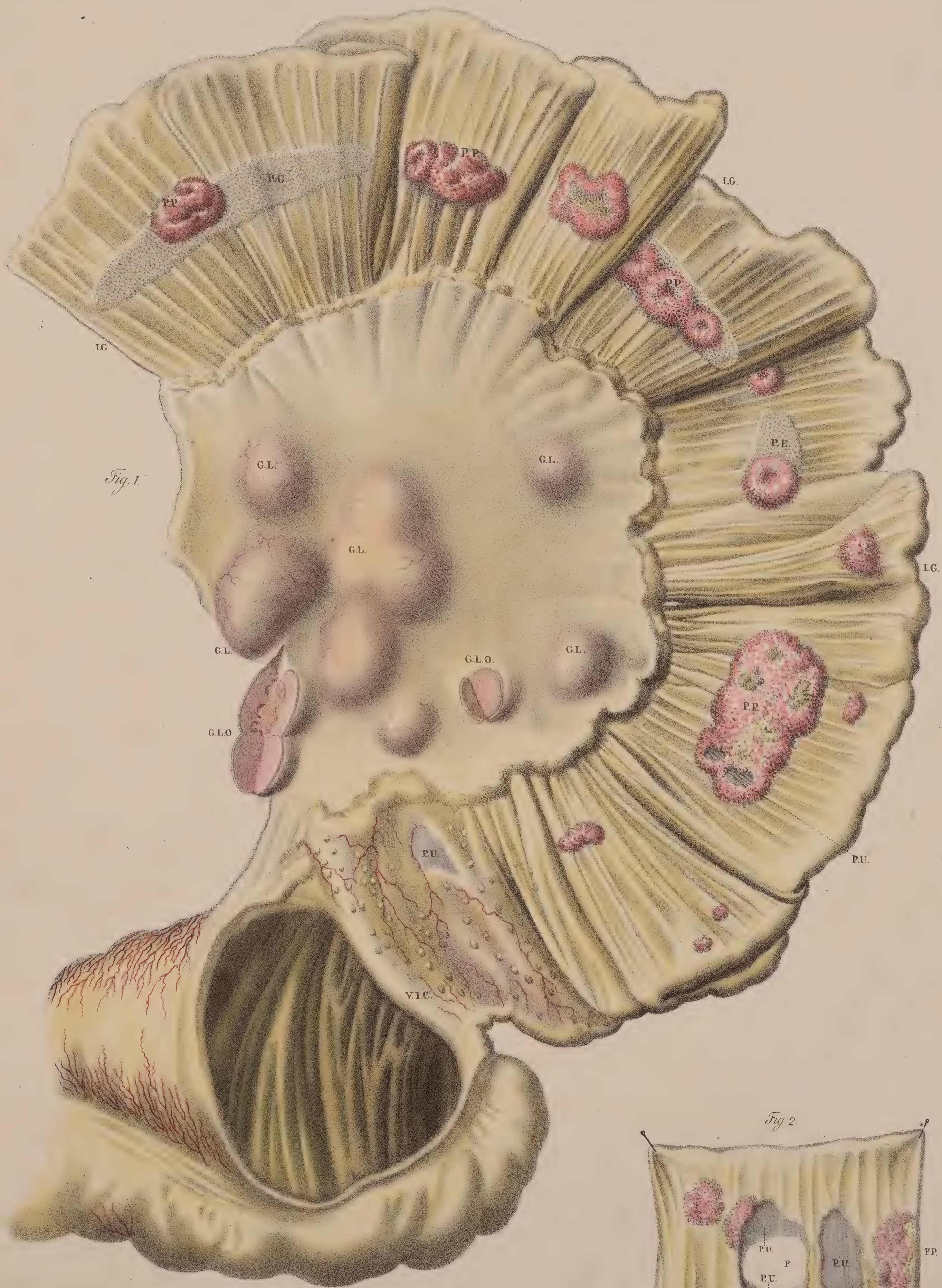

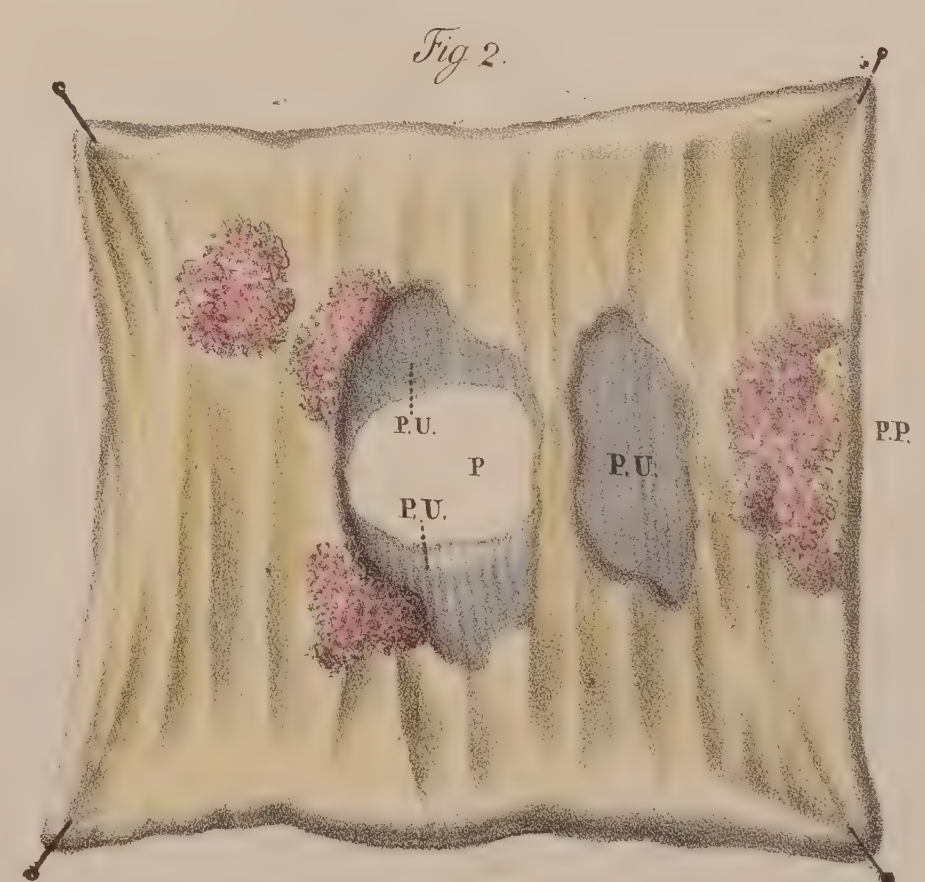

Fig. 1^{re}



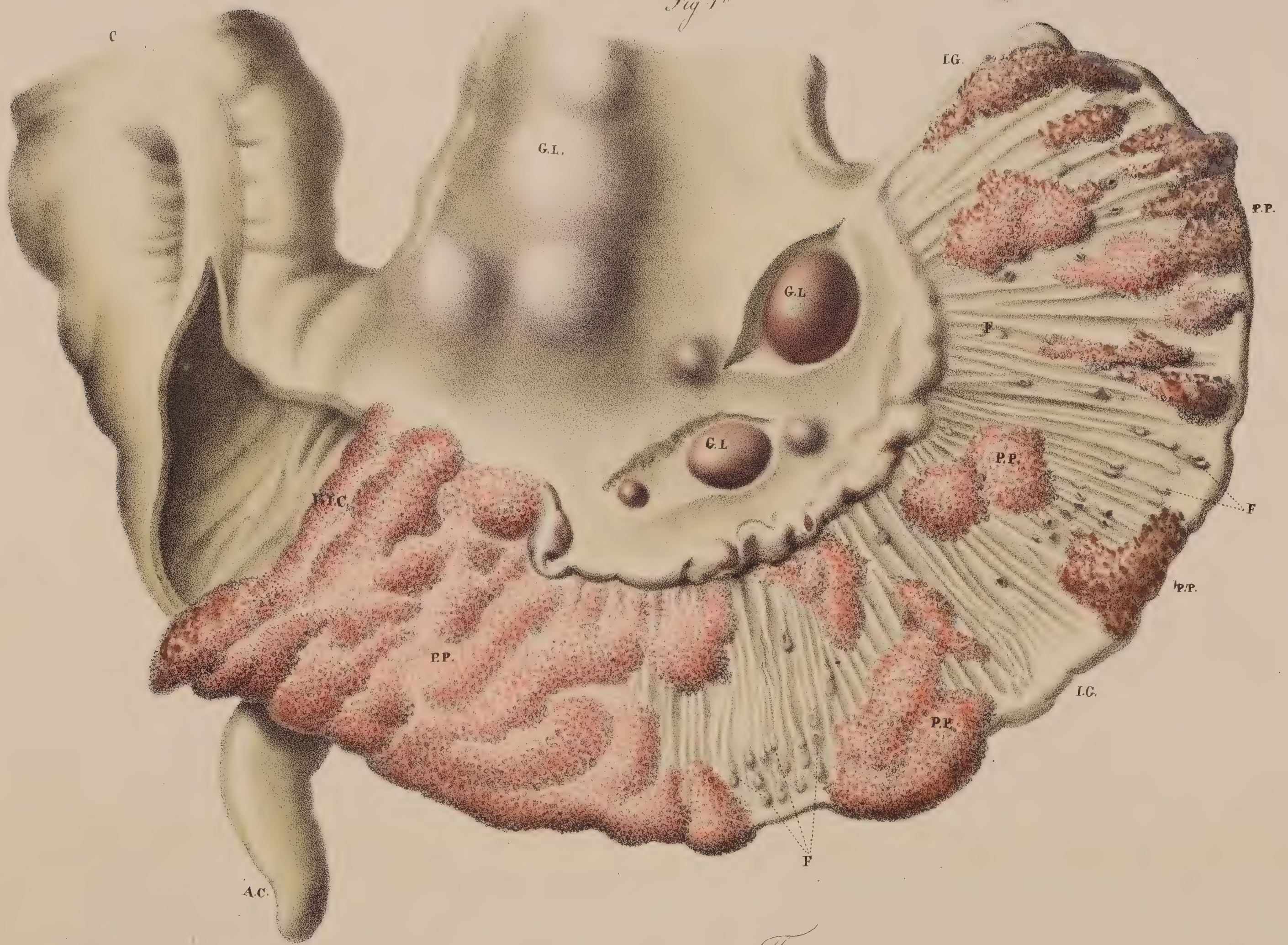

Fig. 2^e



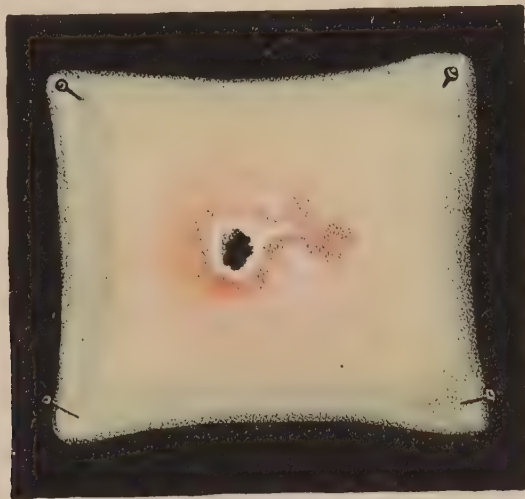

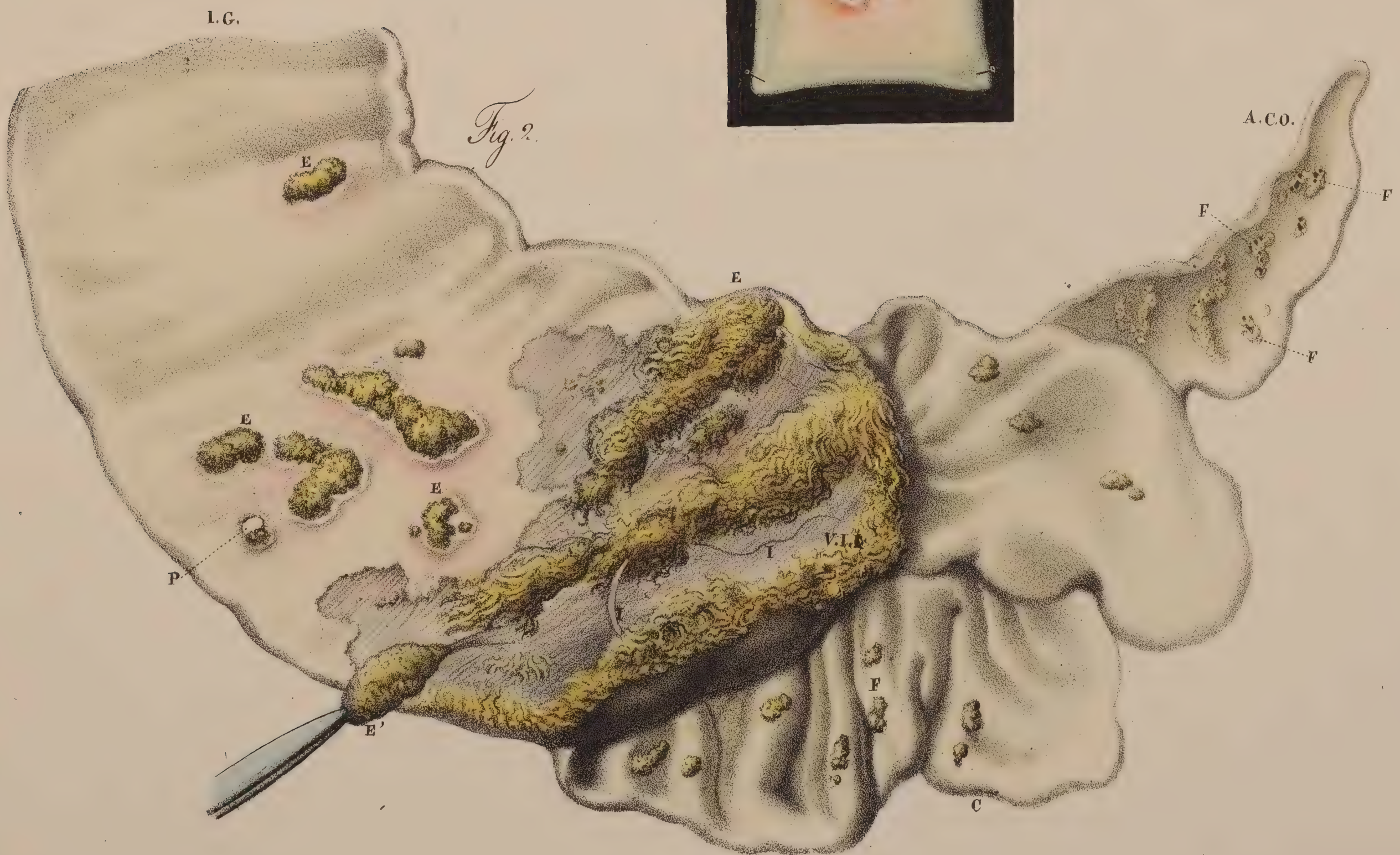

MALADIES DE L'INTESTIN GRÊLE. (Entérite folliculeuse aigue.)



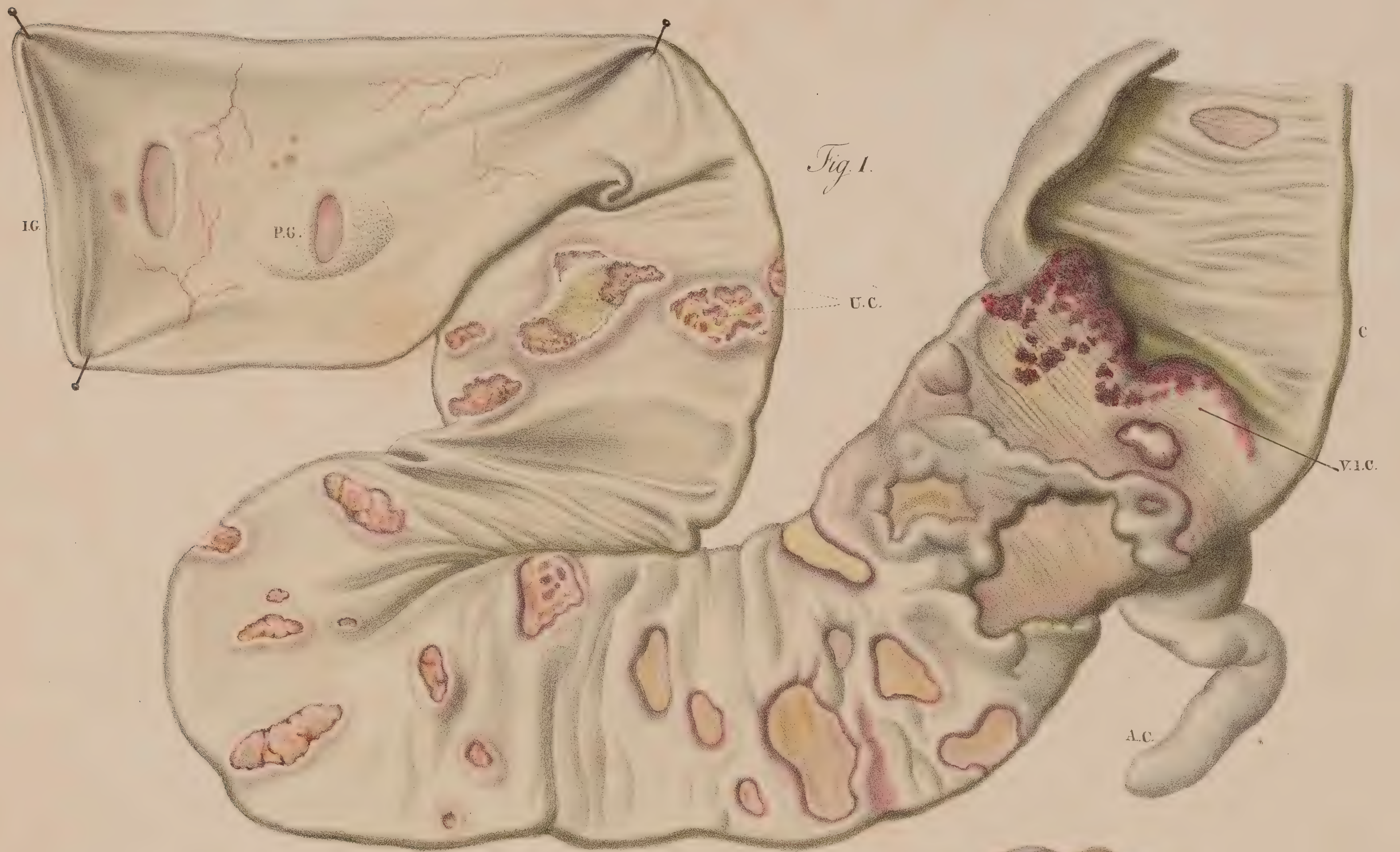

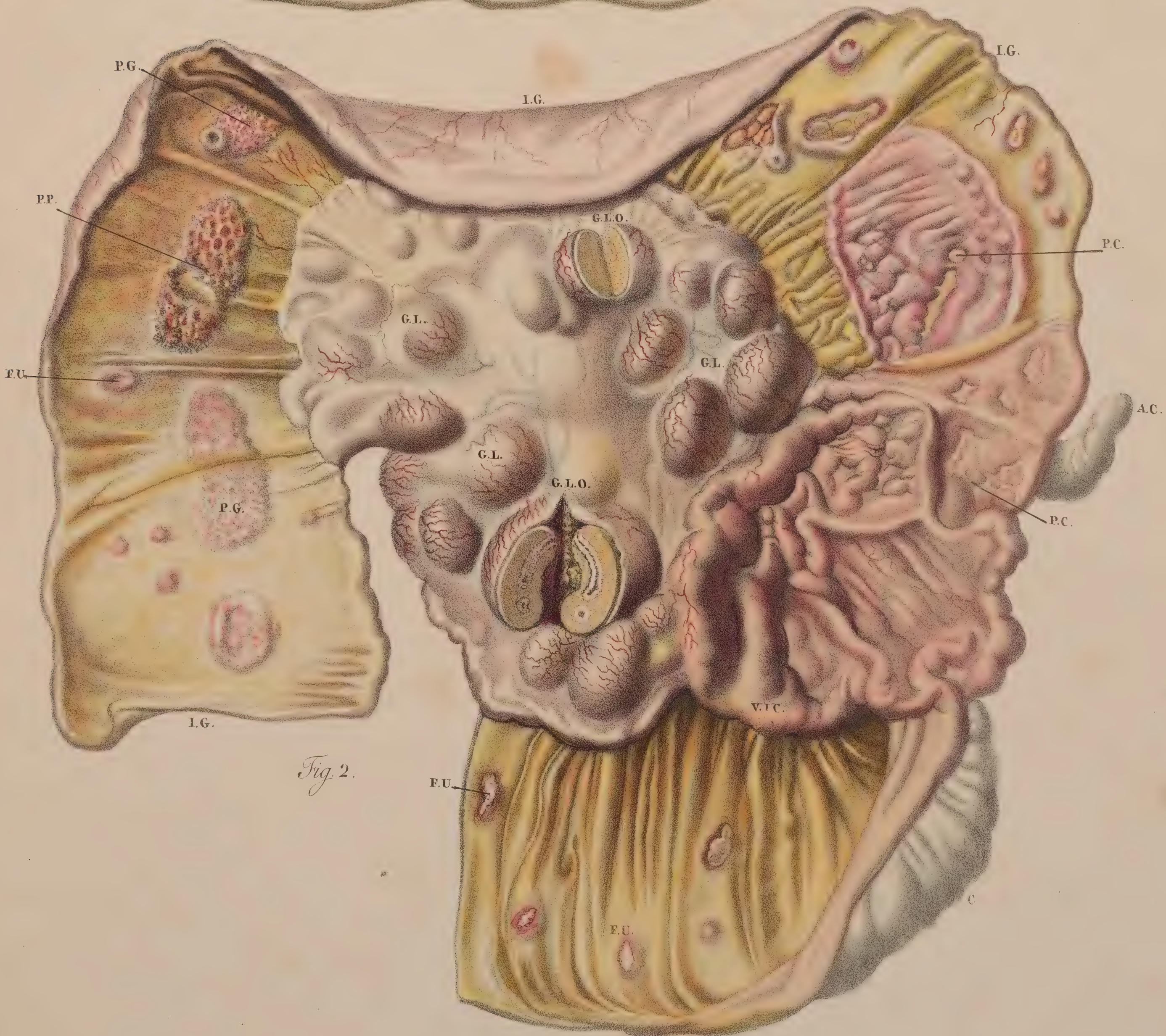

MALADIES DE L'ESTOMAC.
(Cancers.)

Fig. 1^{re}



Fig. 1^{re}



Fig. 1^{re}



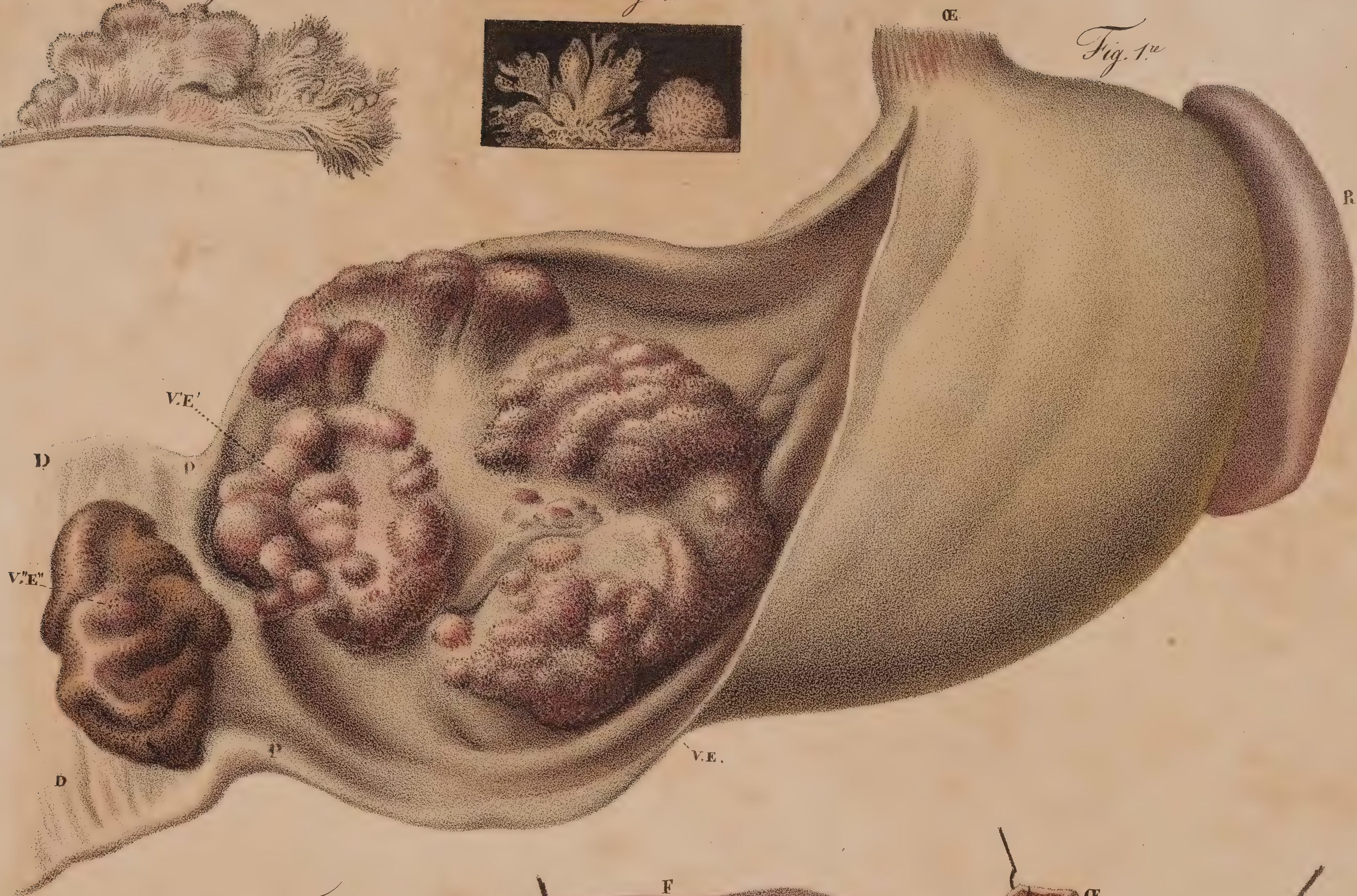

Fig. 2.



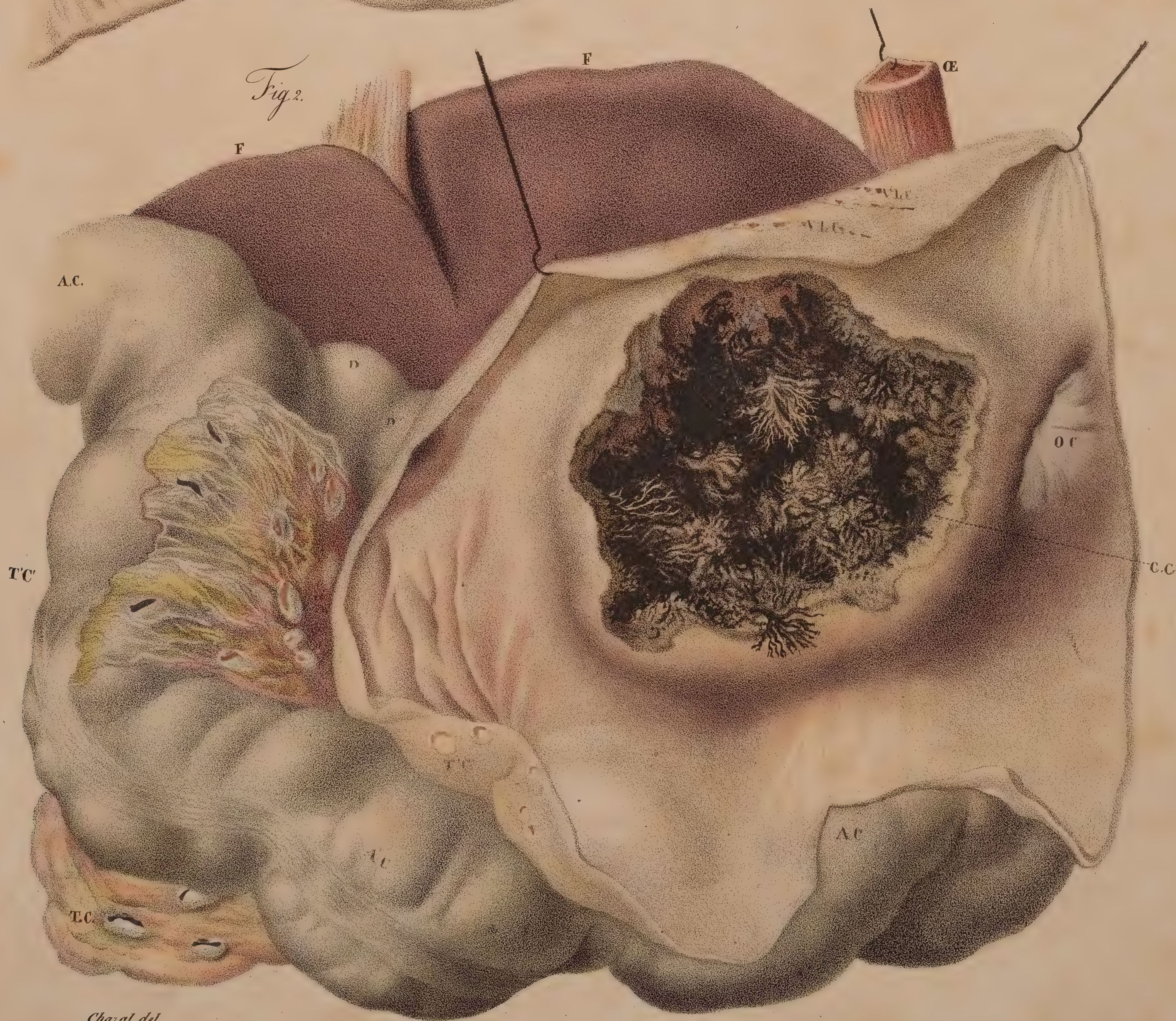

MALADIES DES INTESTINS.

15^e Livraison Pl. 6.

Hernies (*Hernie par le trou Ovalaire*)



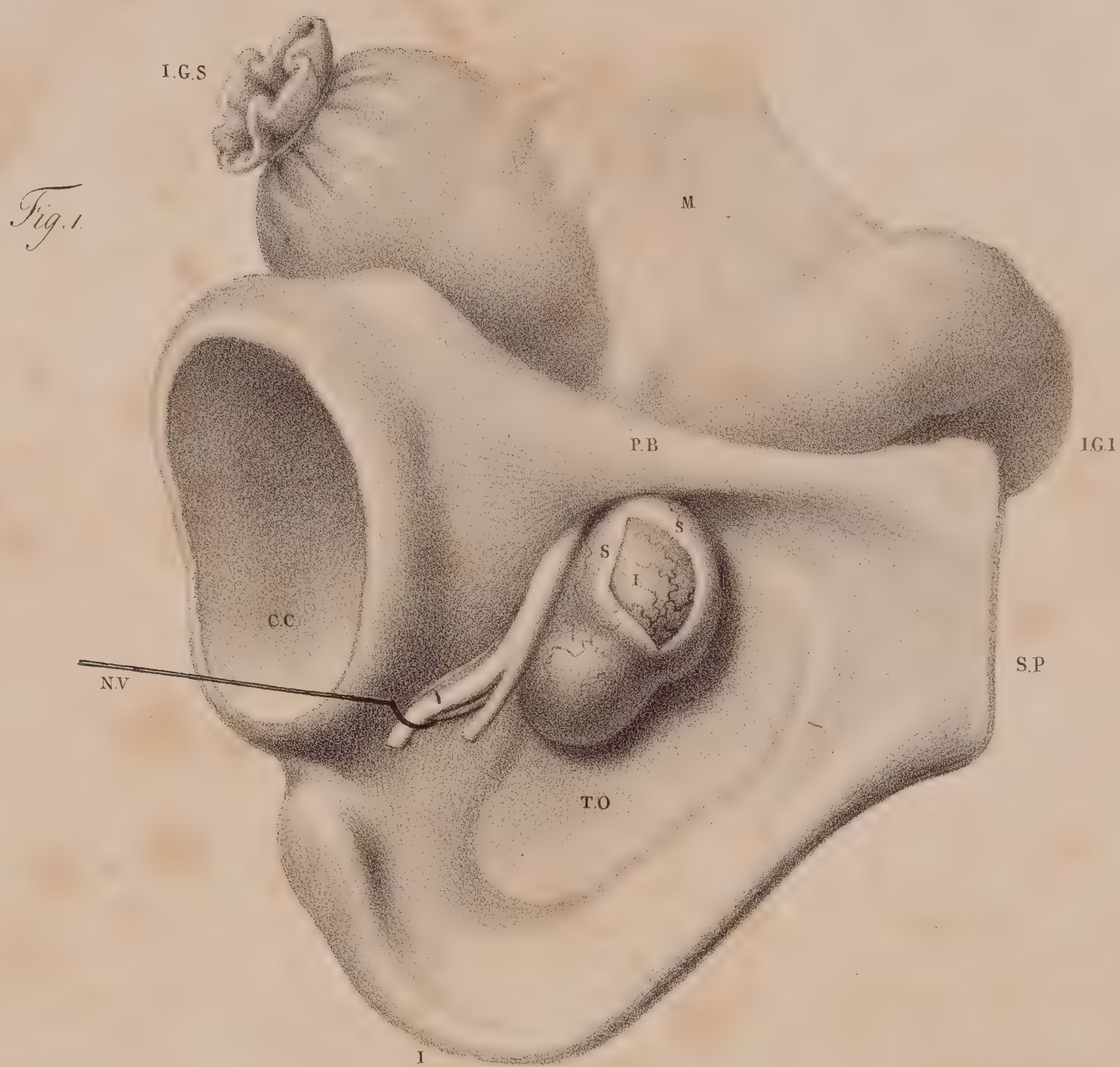

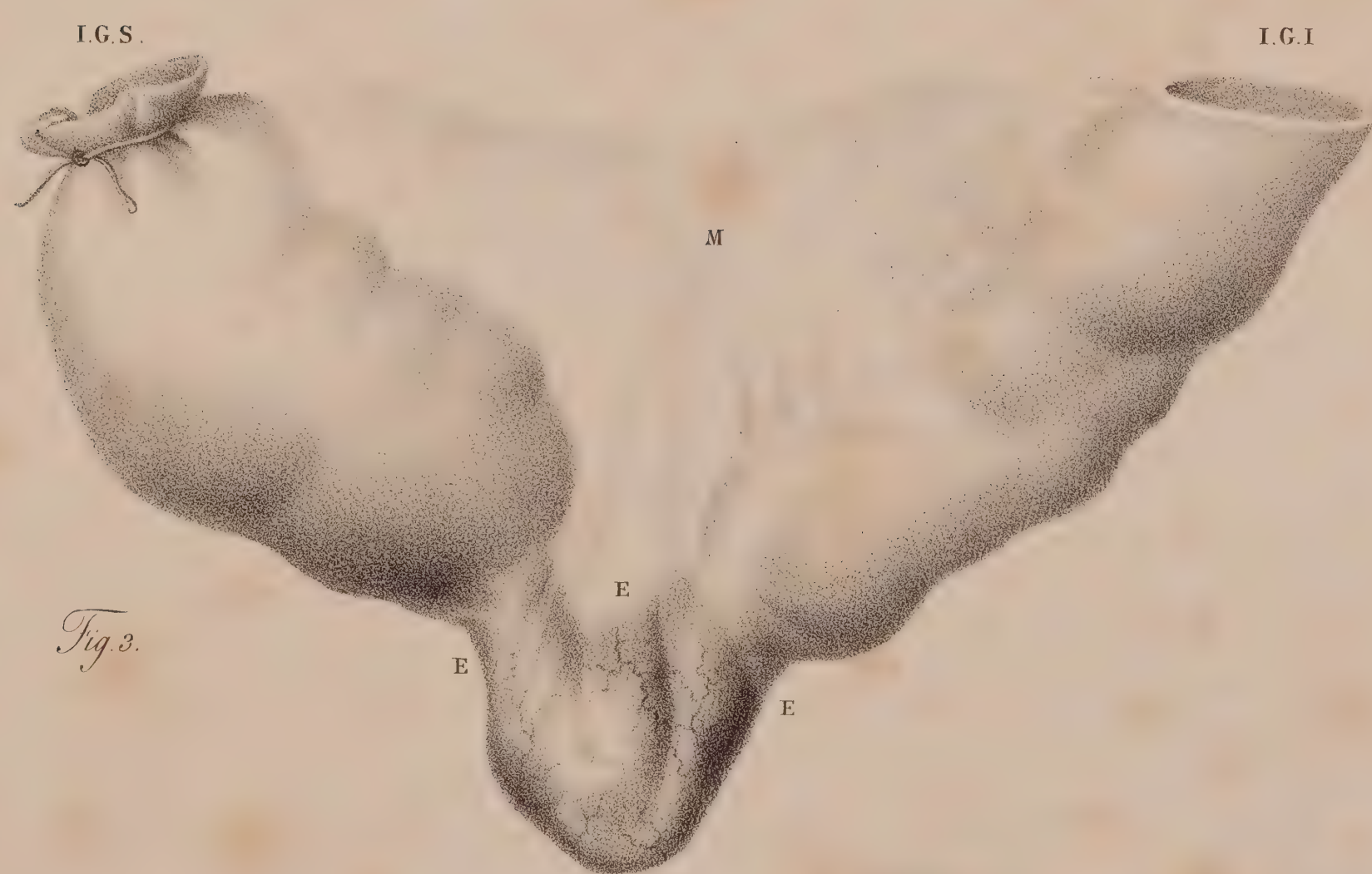

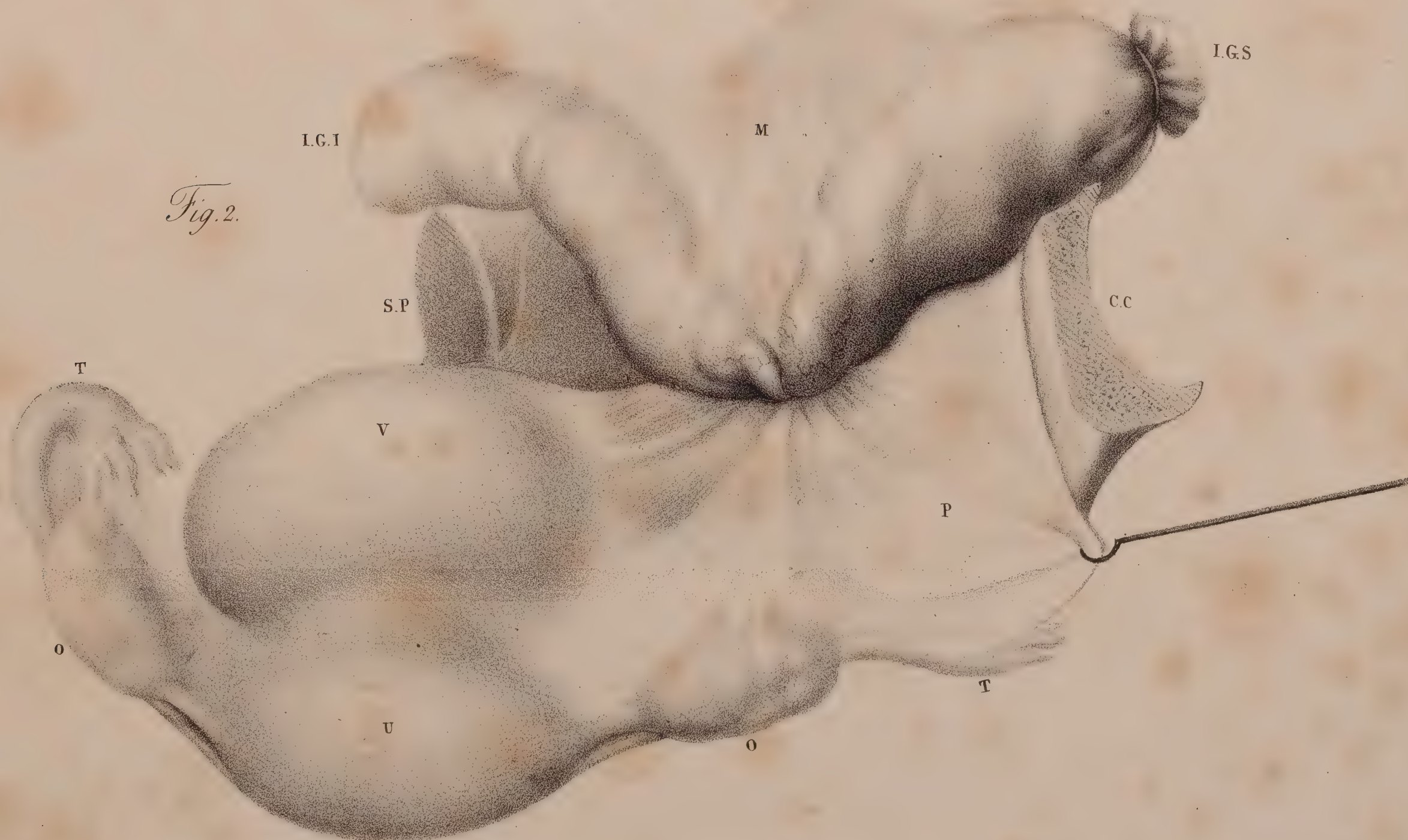

Charcot del.

Lith. de Benard.

MALADIES DES INTESTINS.

17 Livraison Pl. 5.

Hernie diaphragmatique.

Fig. 1.



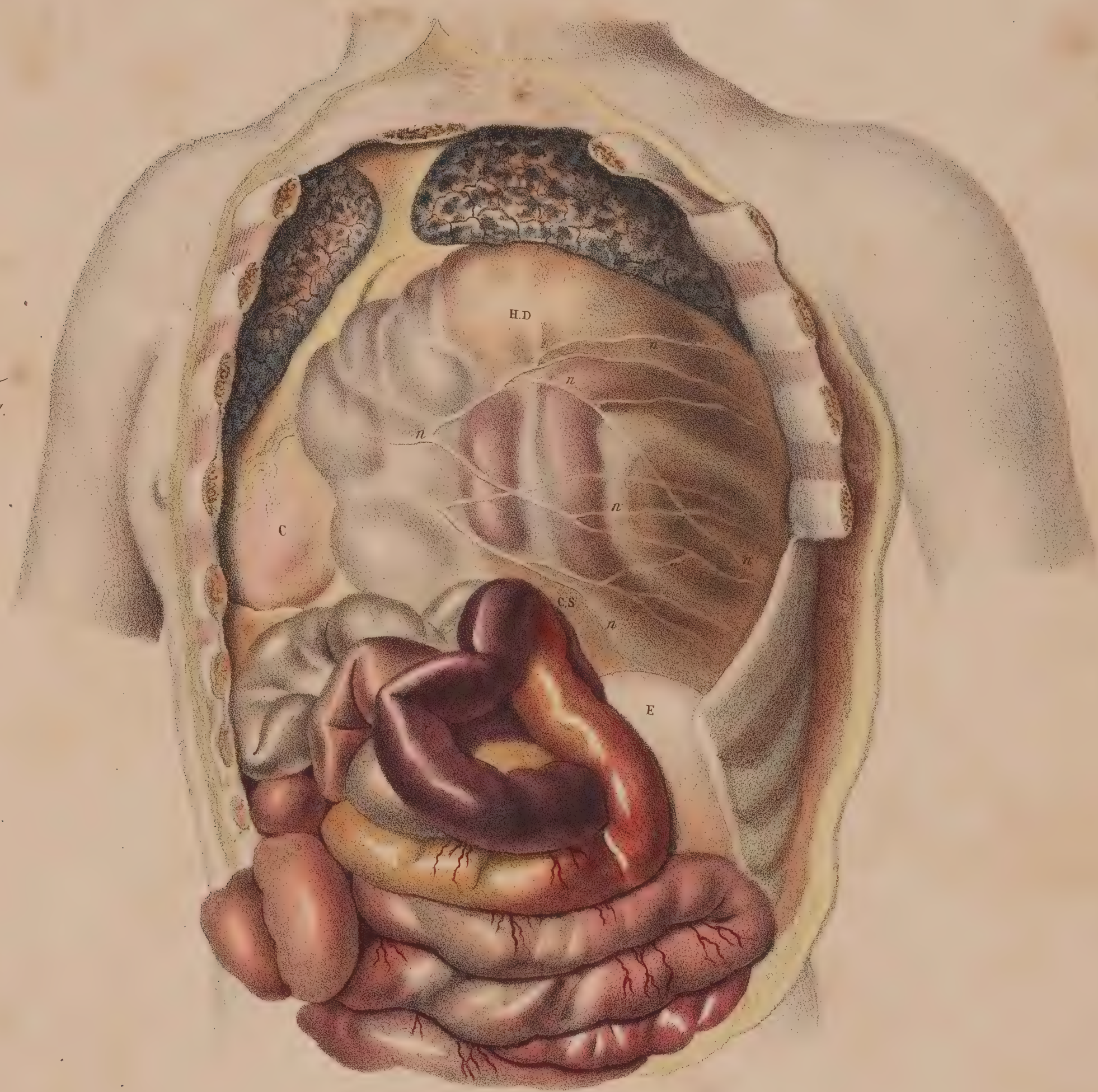

Fig. 2.

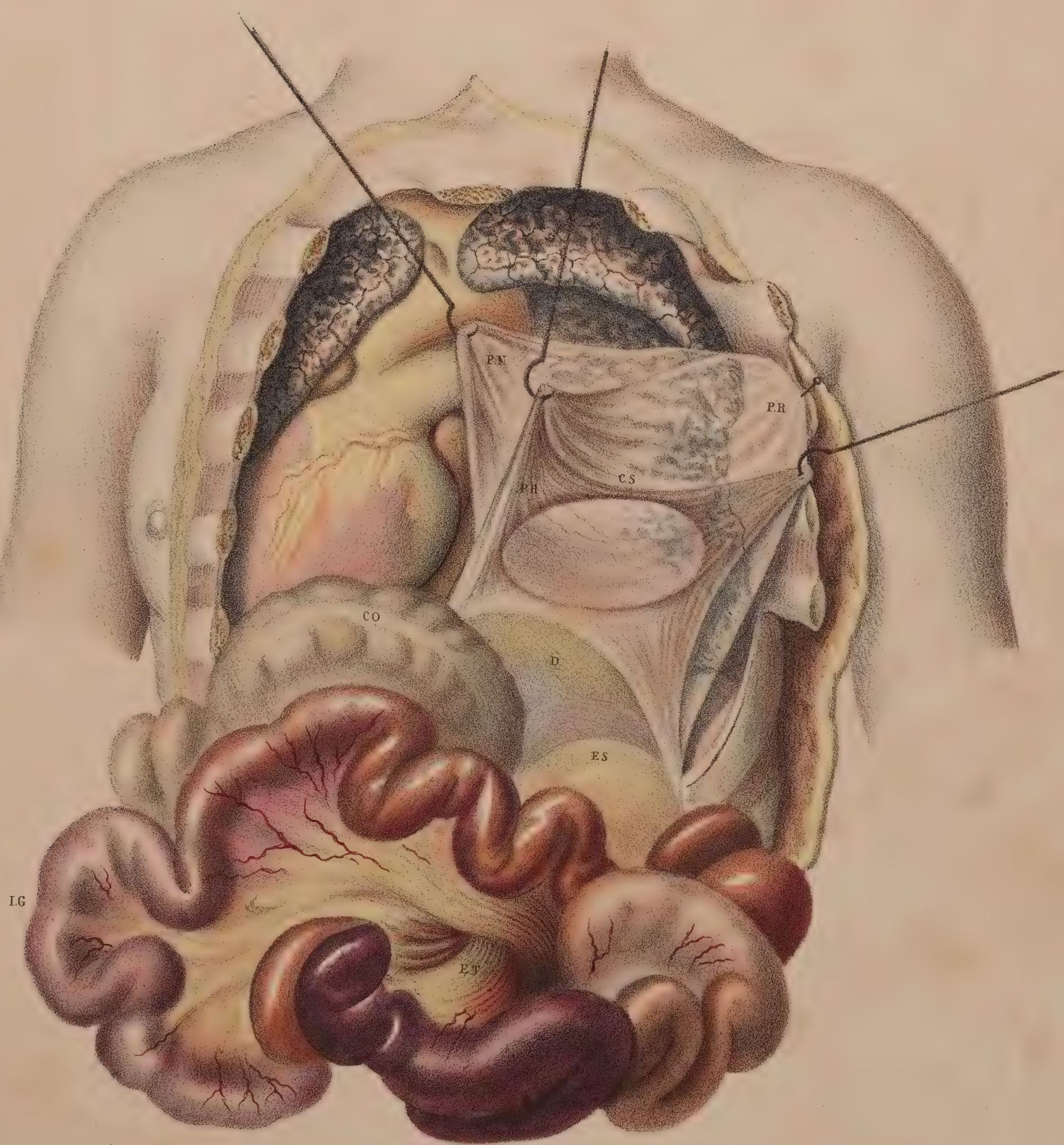

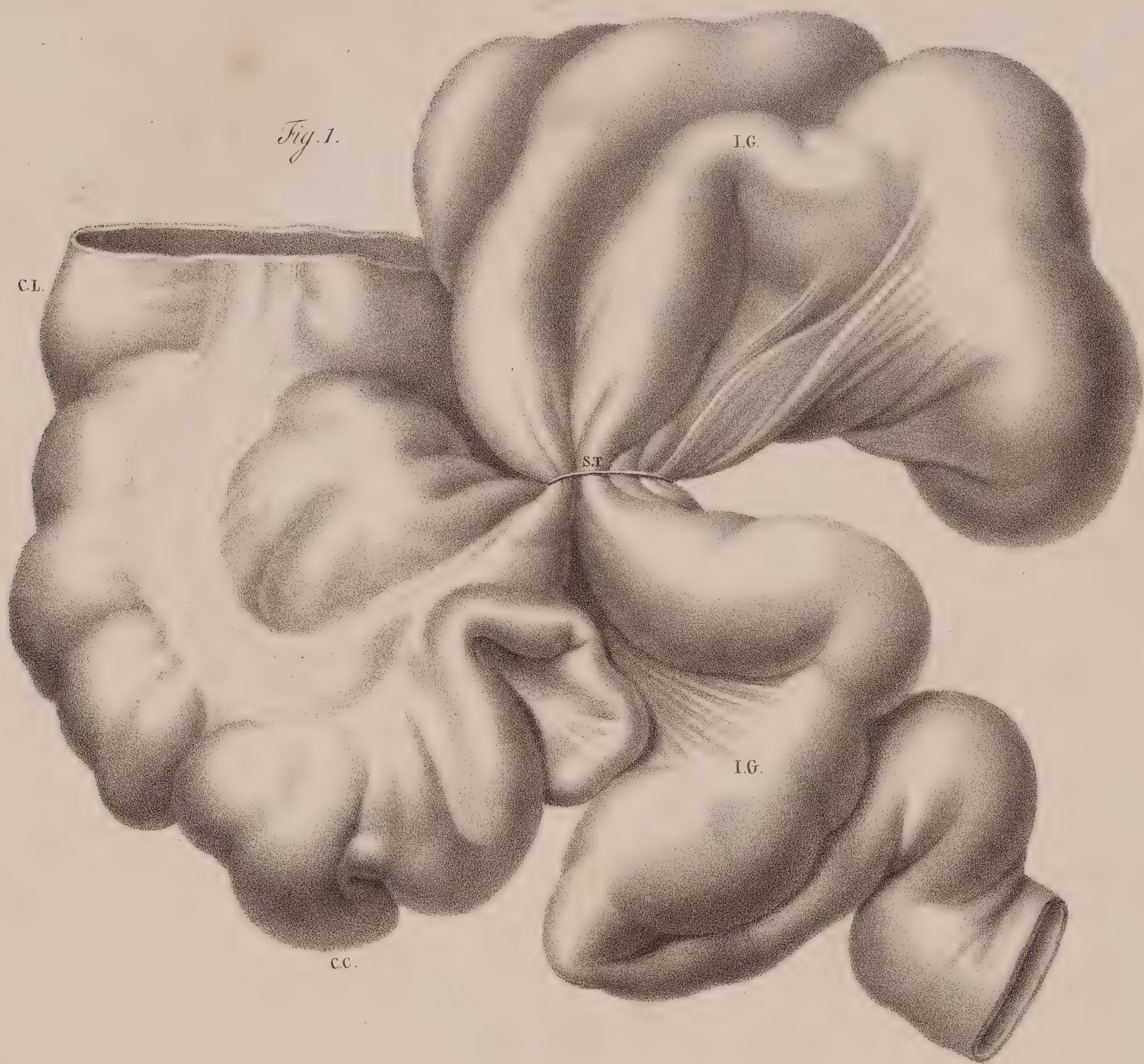

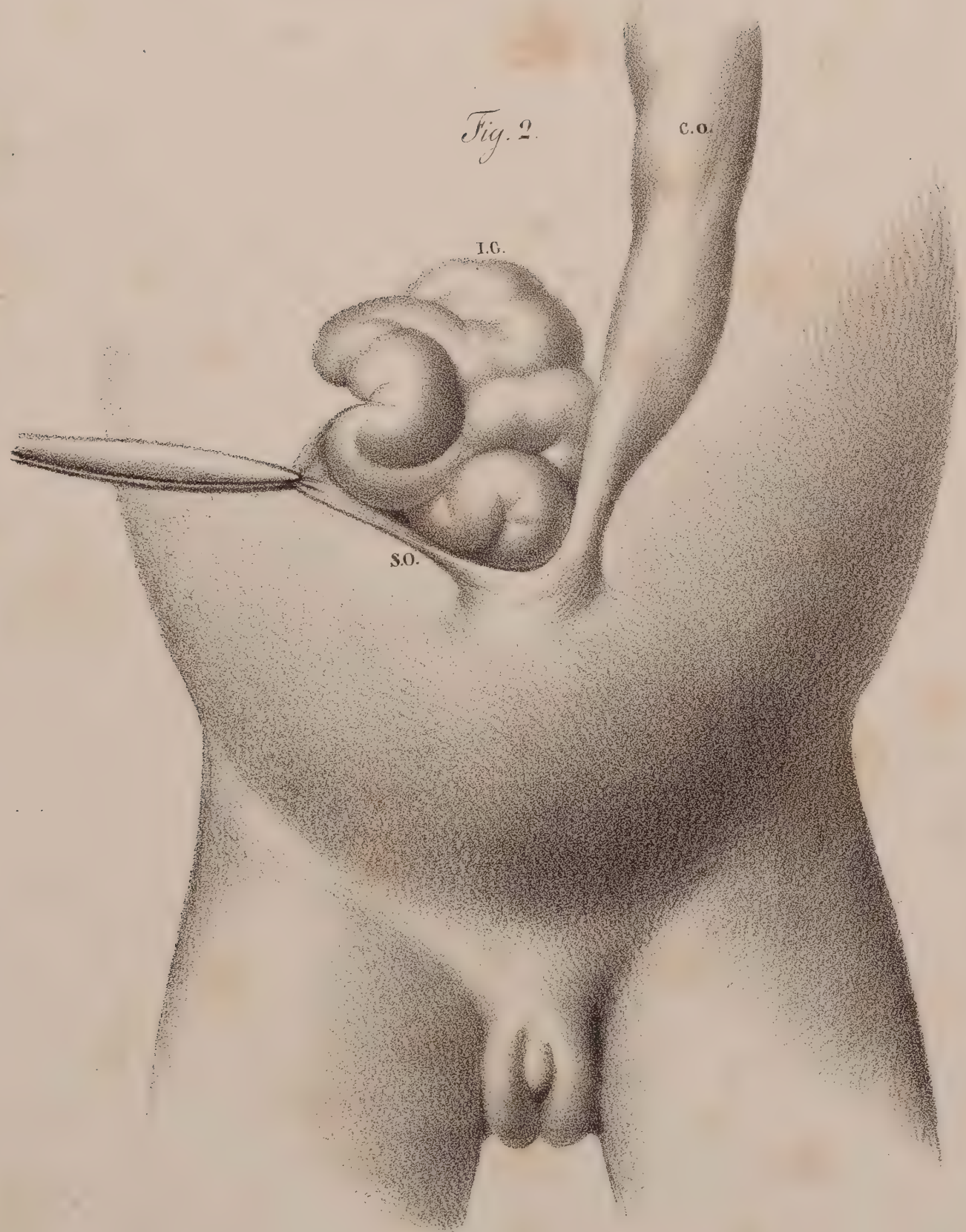

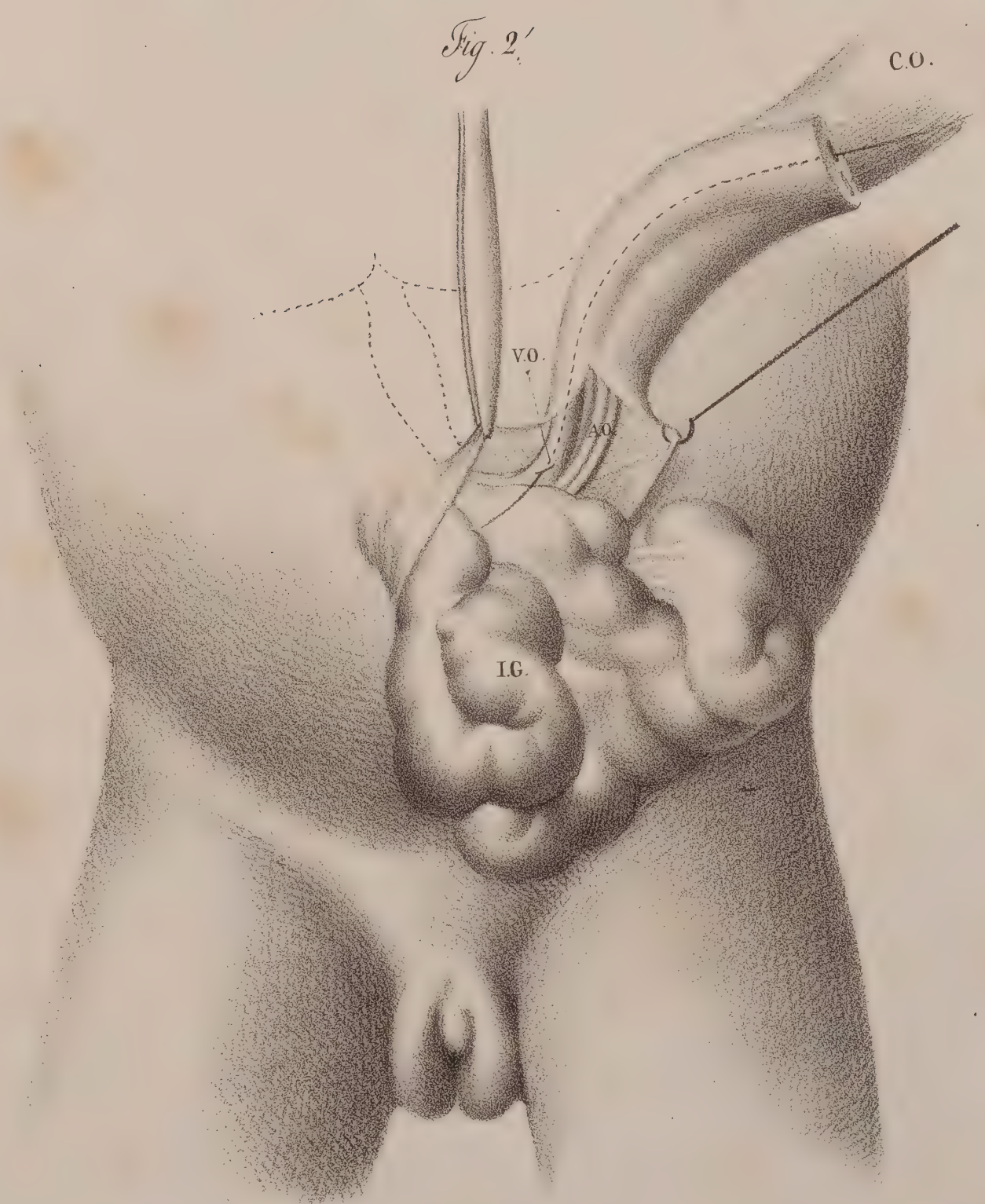

MALADIES DE LA BOUCHE, DE L'ŒSOPHAGE ET DE L'ESTOMAC.

15.^e Livraison Pl. 5.

(Enfants nouveaux nés)

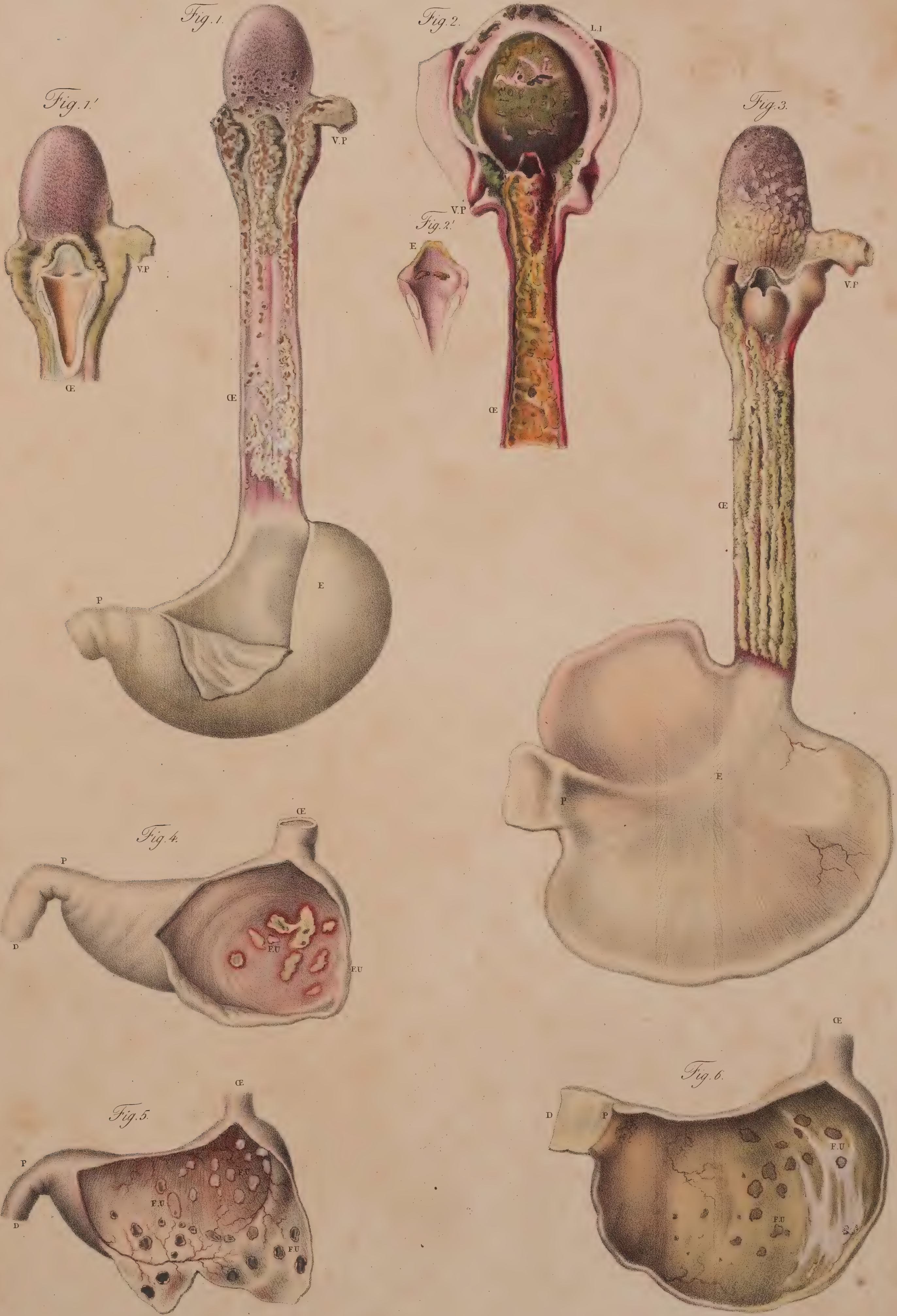

Charal del.

Lith. de Renard.



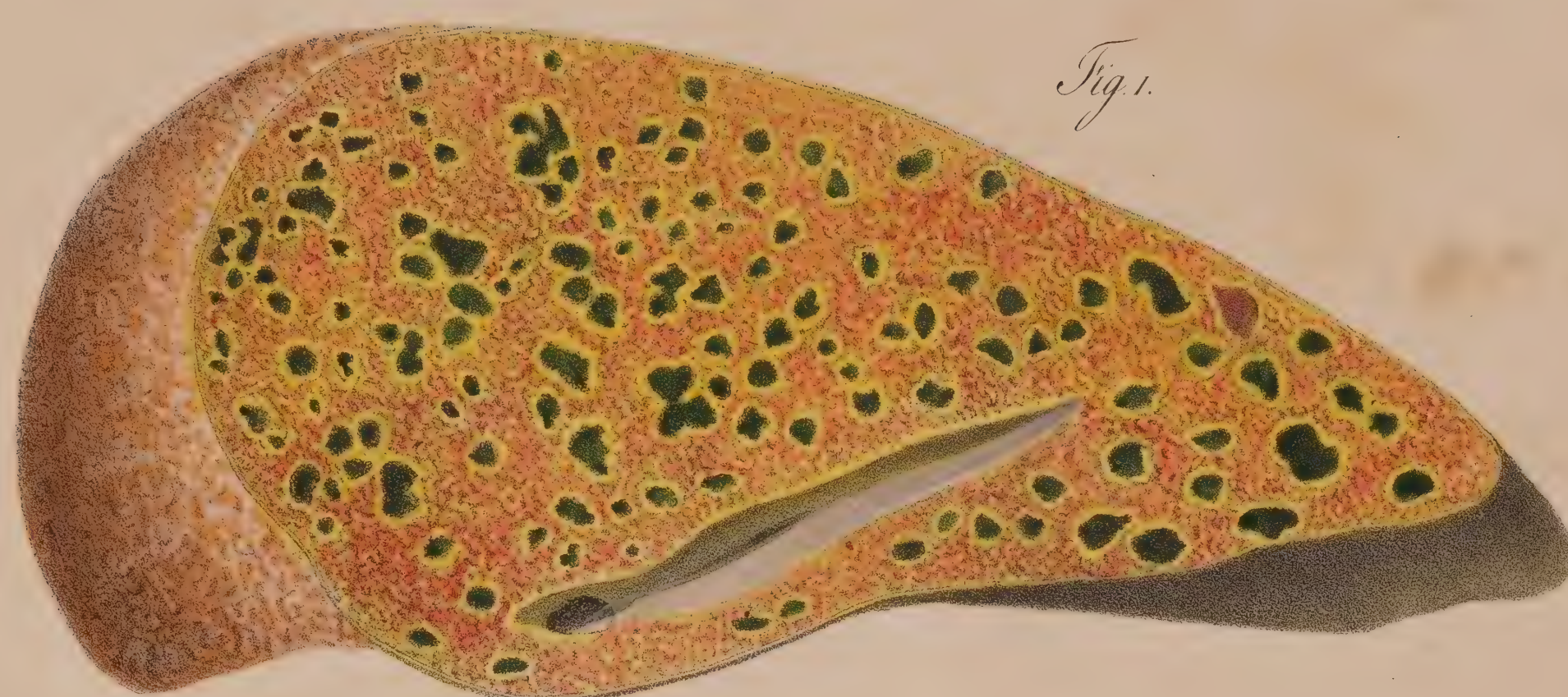

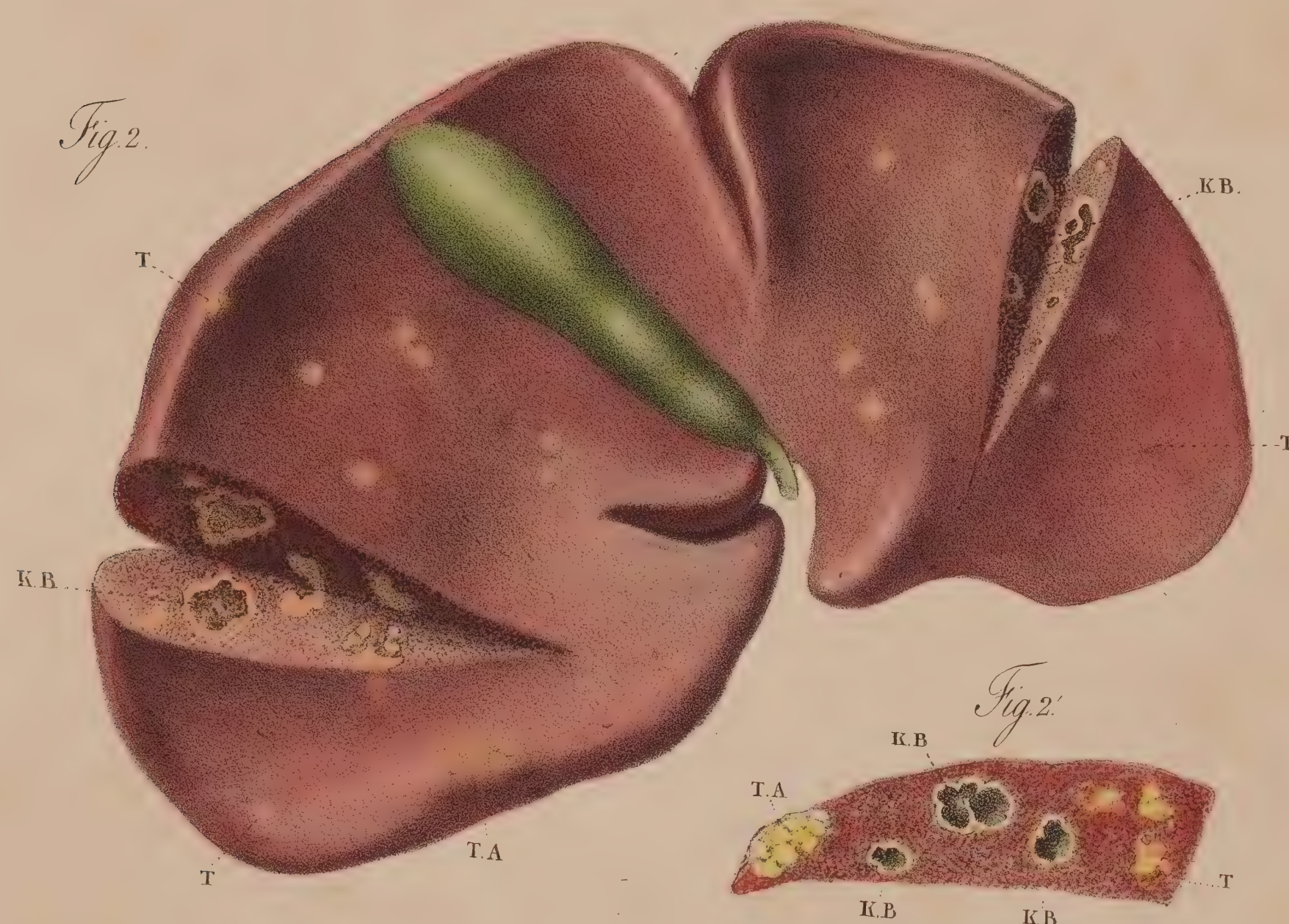

MALADIES DU FOIE.



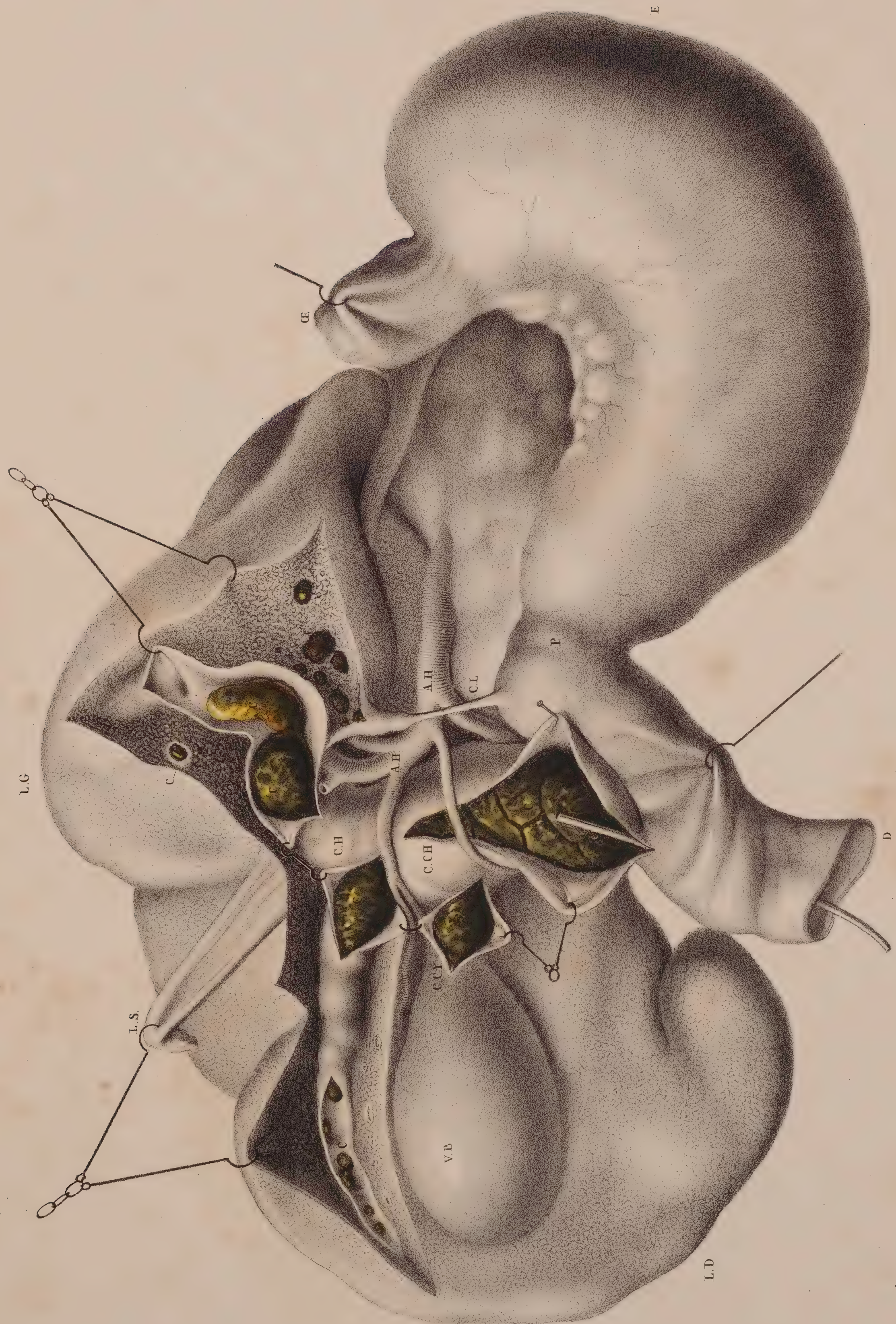

A. Chazal del.

Lith. de Delaporte.



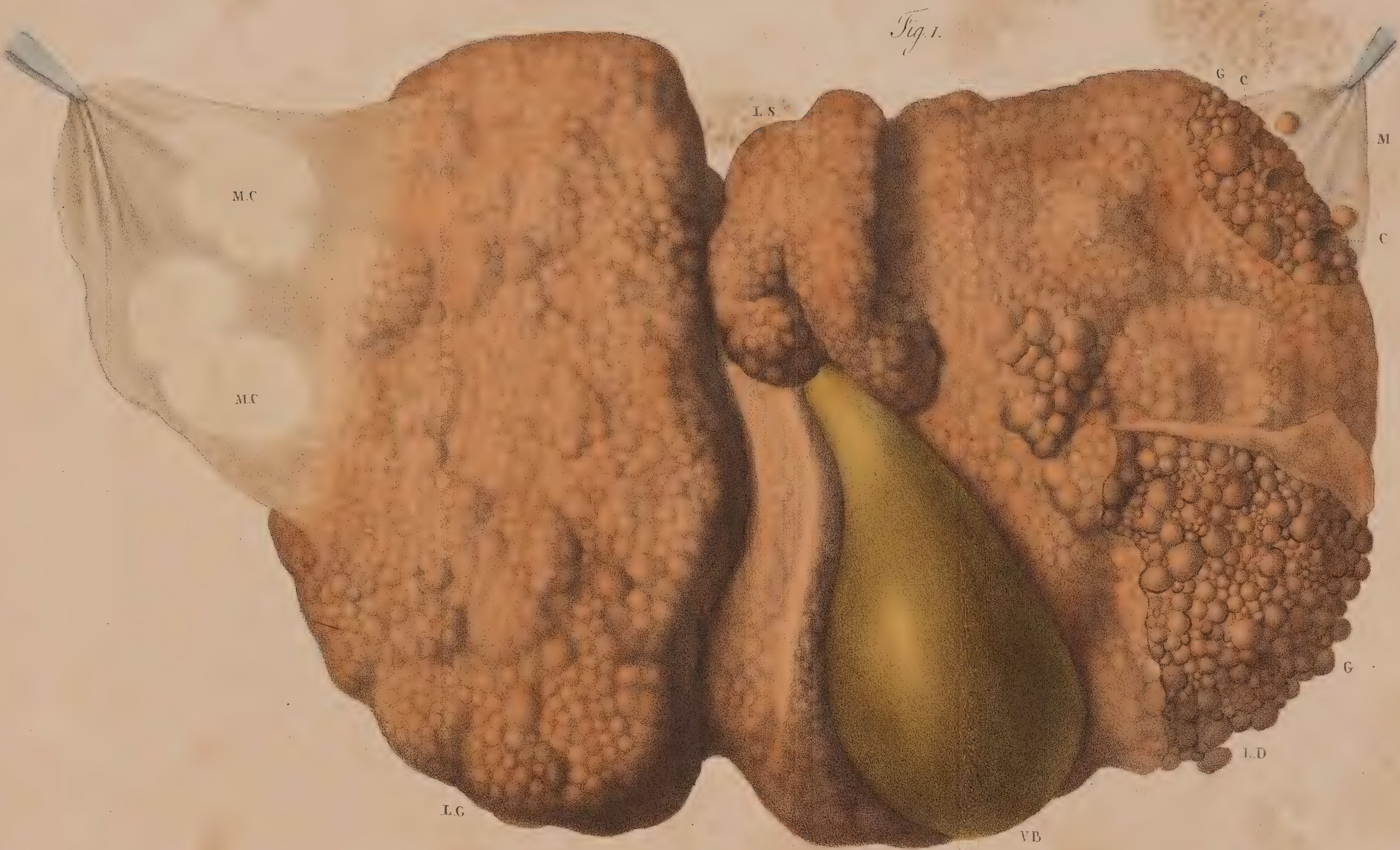

Fig. 1.

L.S.



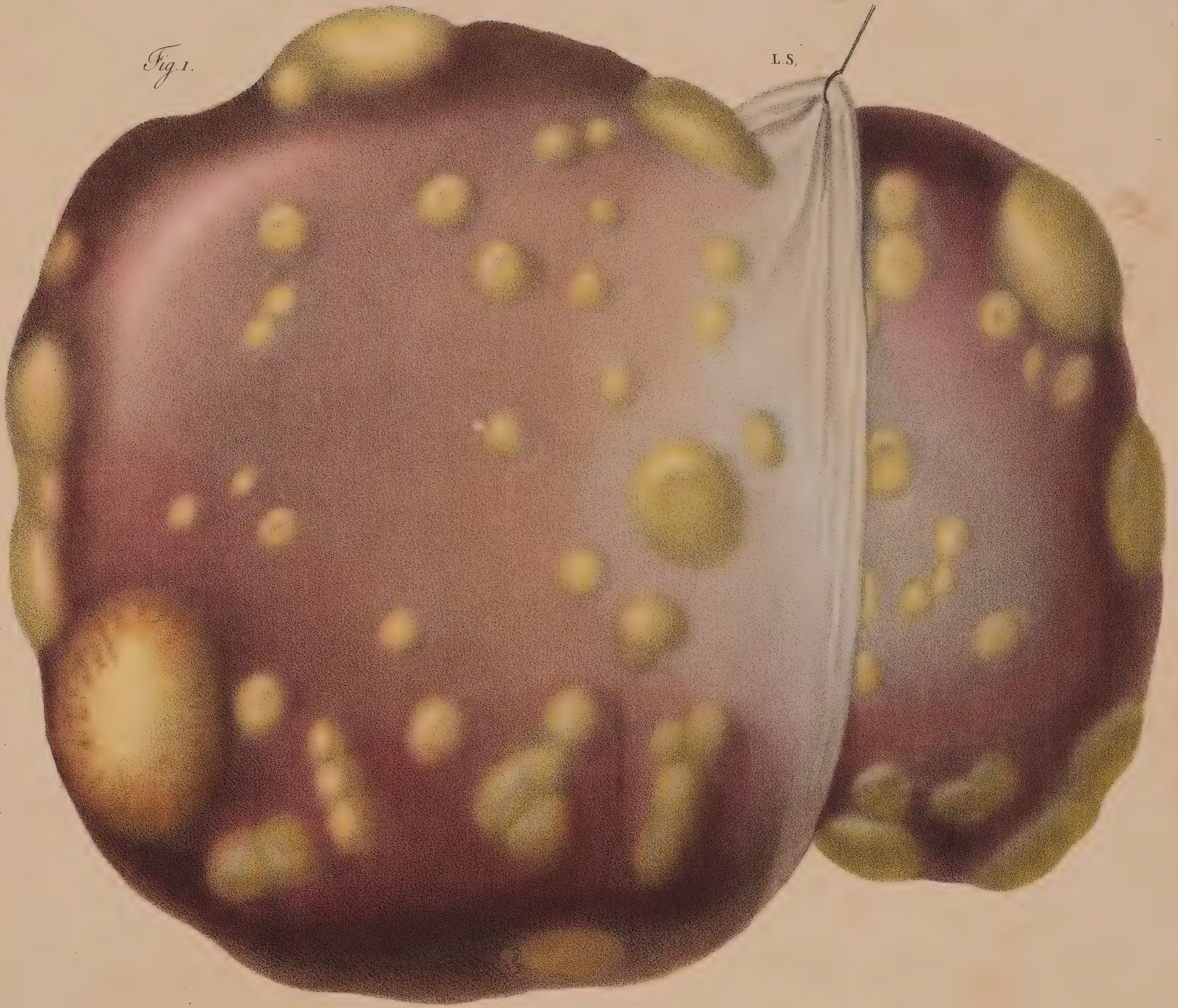

Fig. 2.

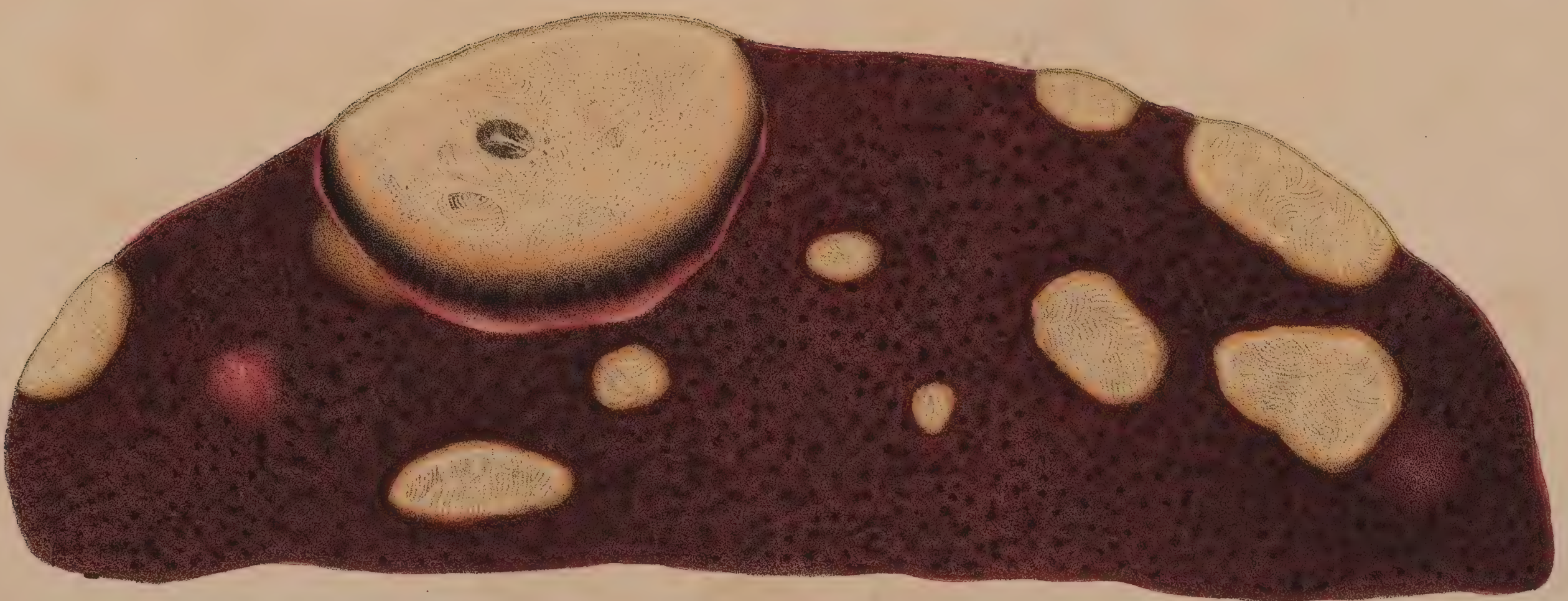

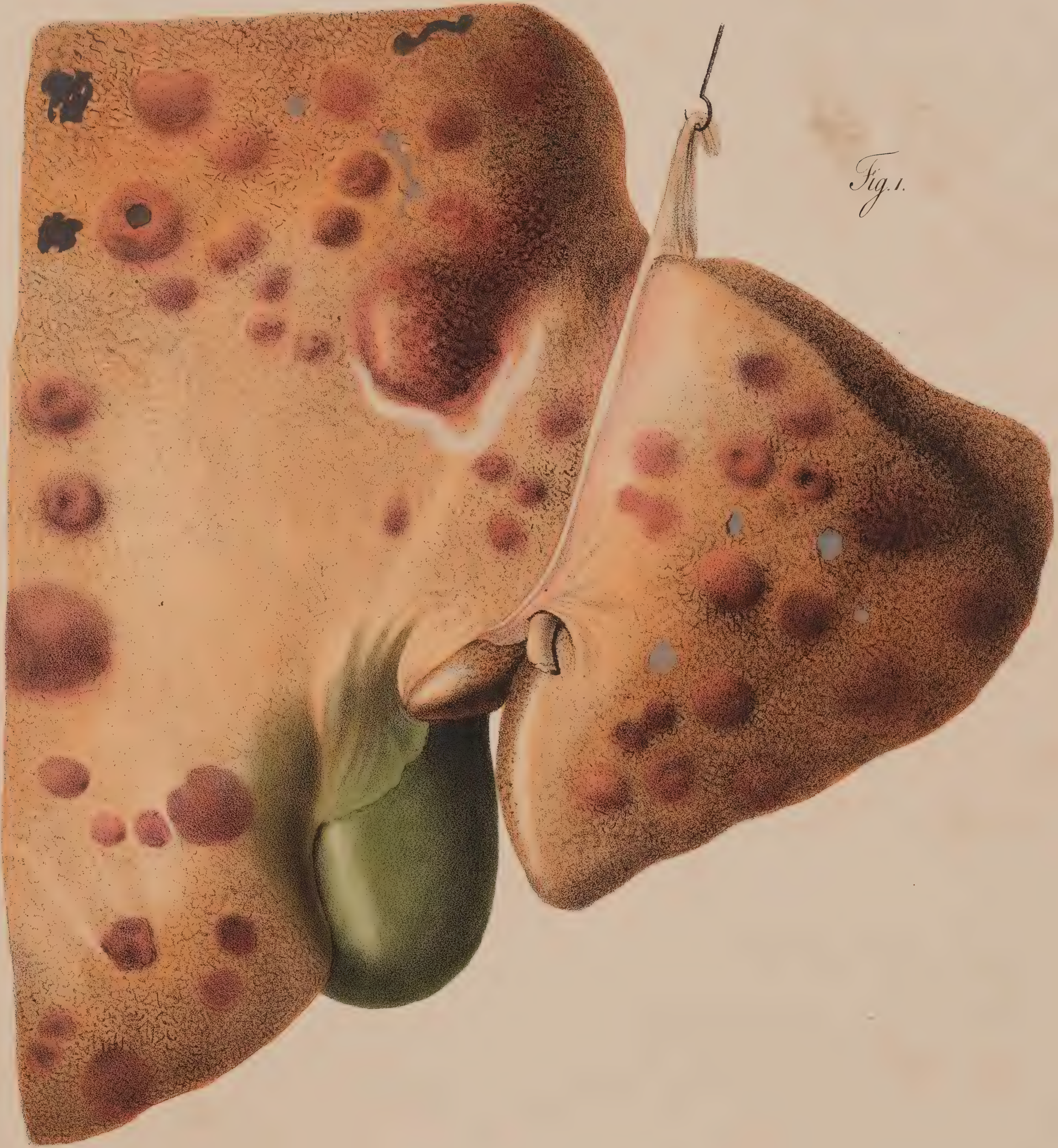

Fig. 1.



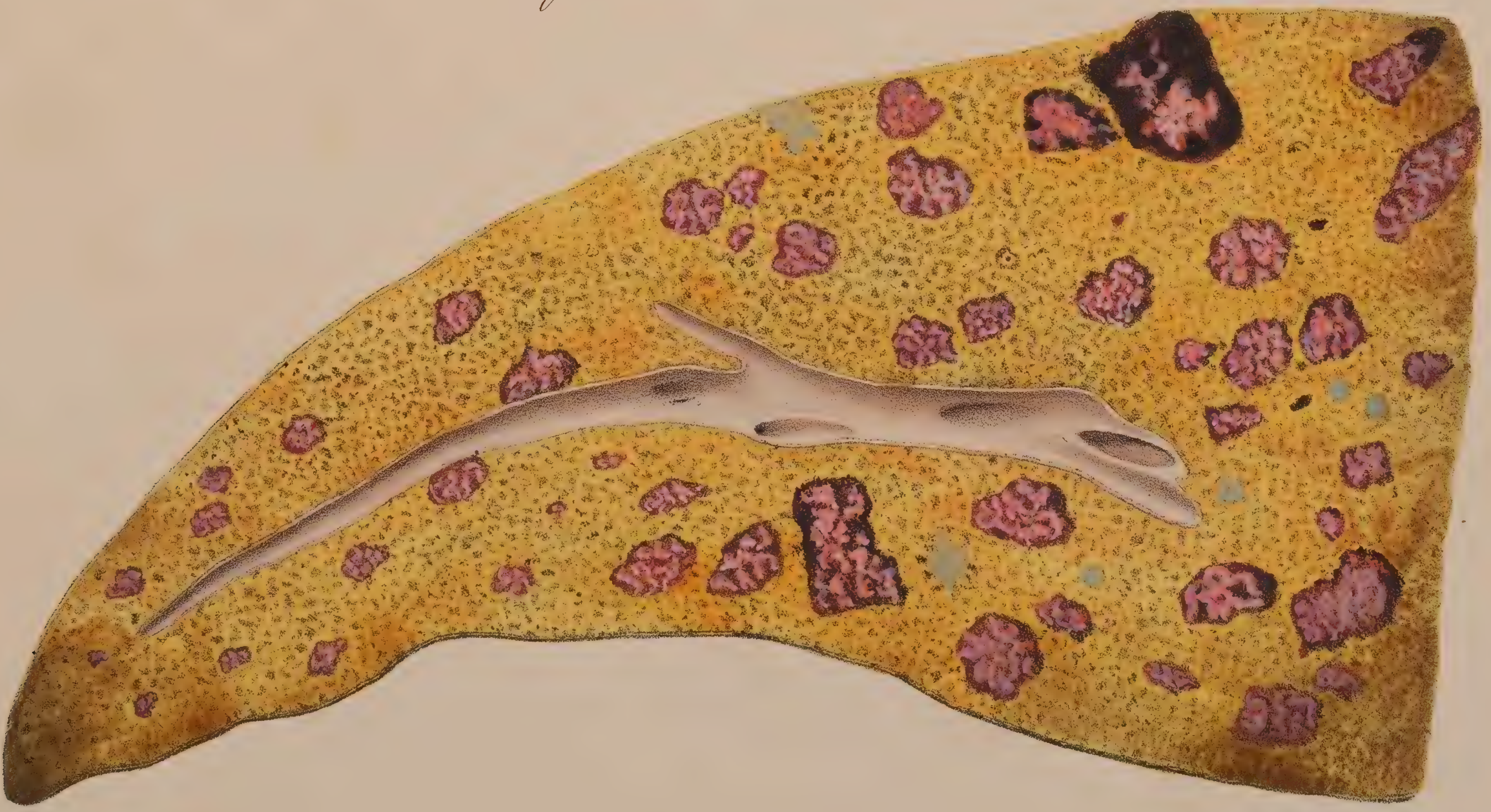

Fig. 2.

MALADIES DU FOIE

(Phlébite)

Fig. 1.



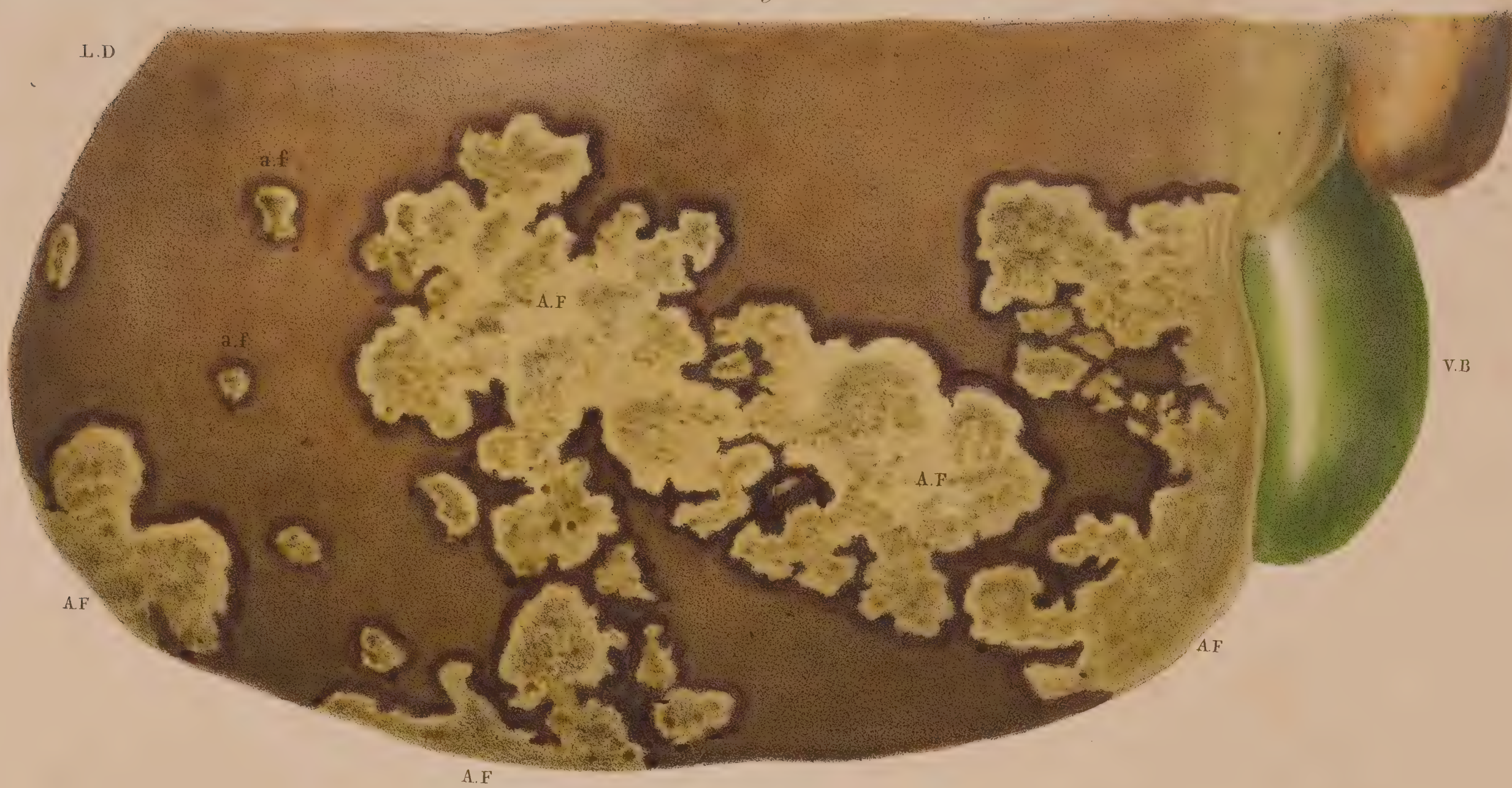

Fig. 1'.



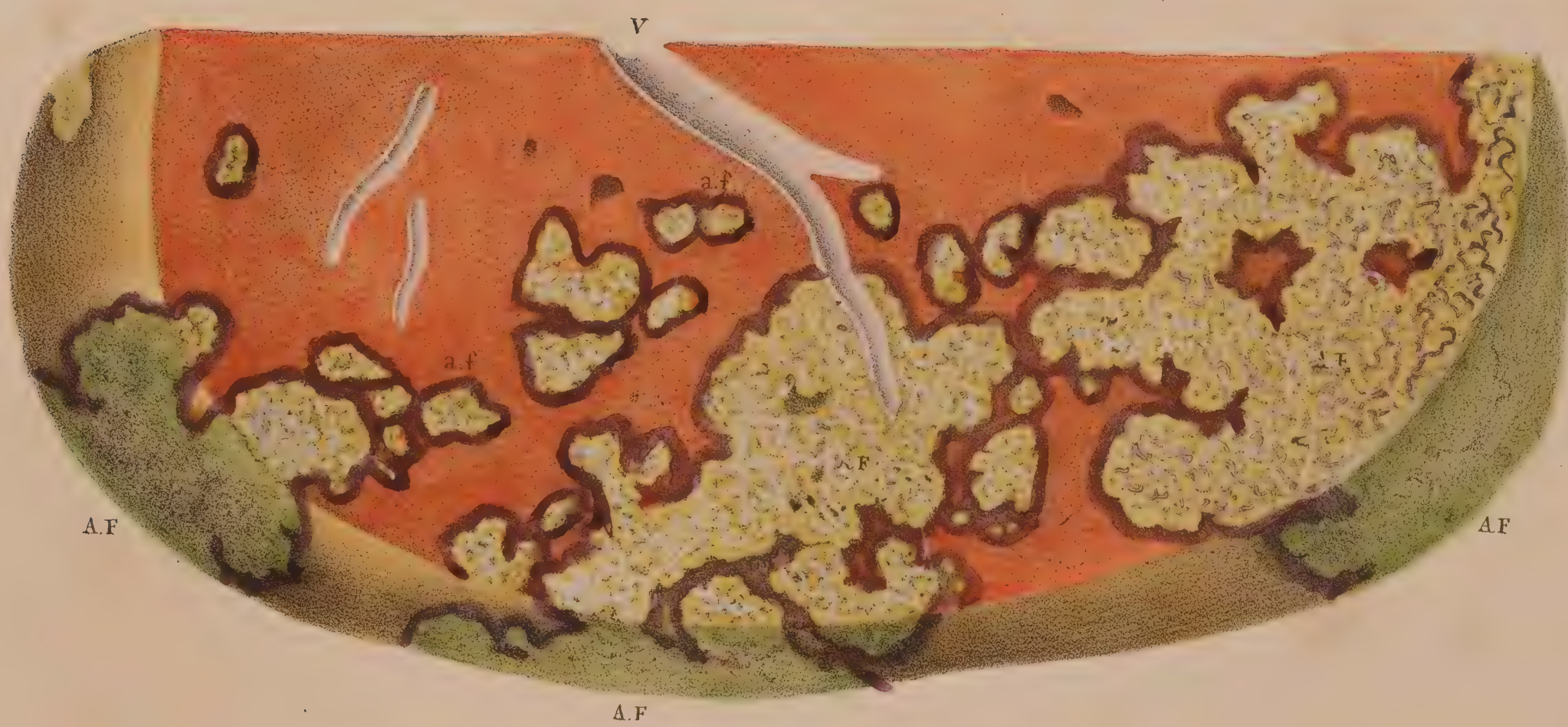

Fig. 2.



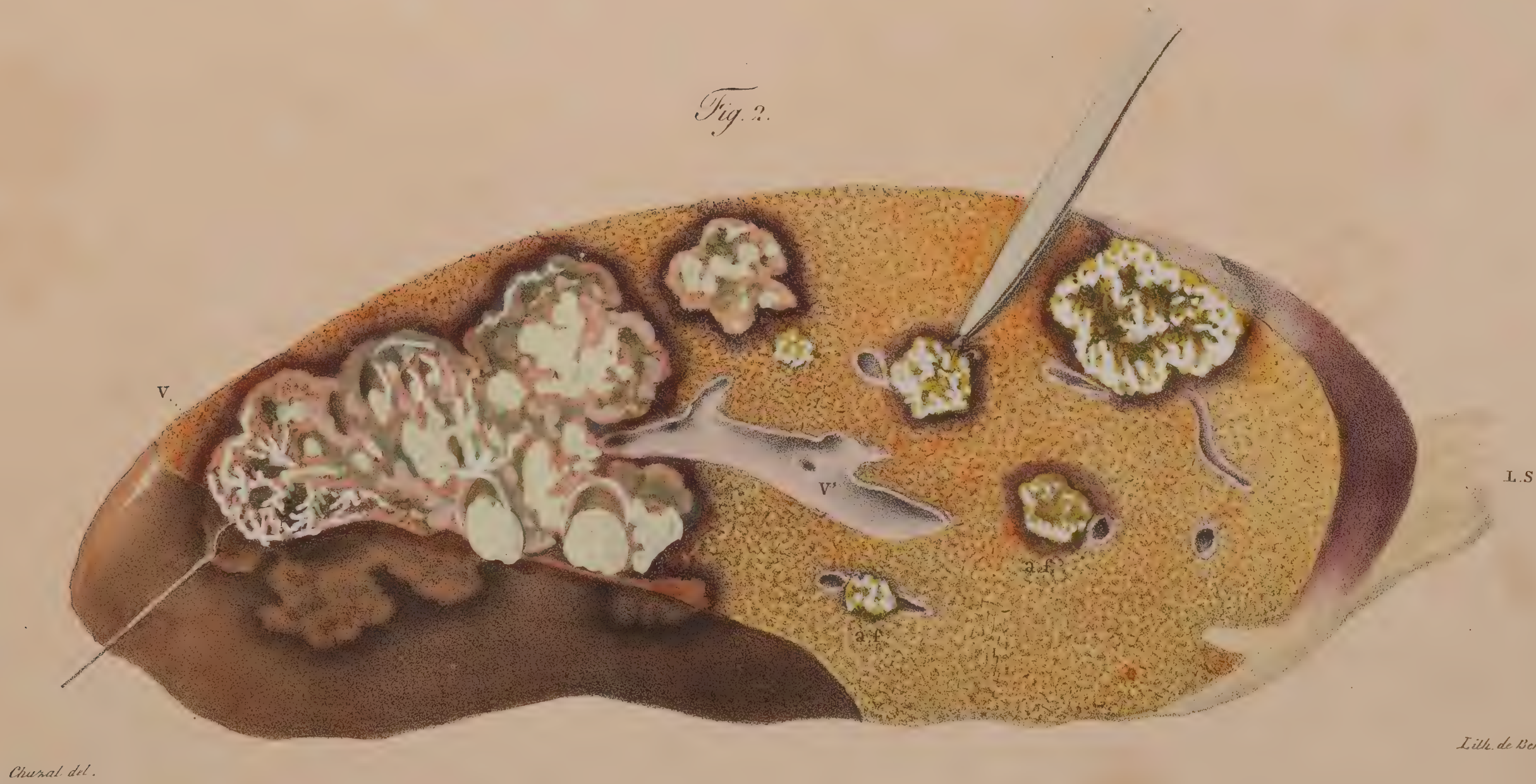

Chesal del.

Lith. de Benard.

MALADIES DU FOIE . (Acéphalocystes .)

Fig. 2.

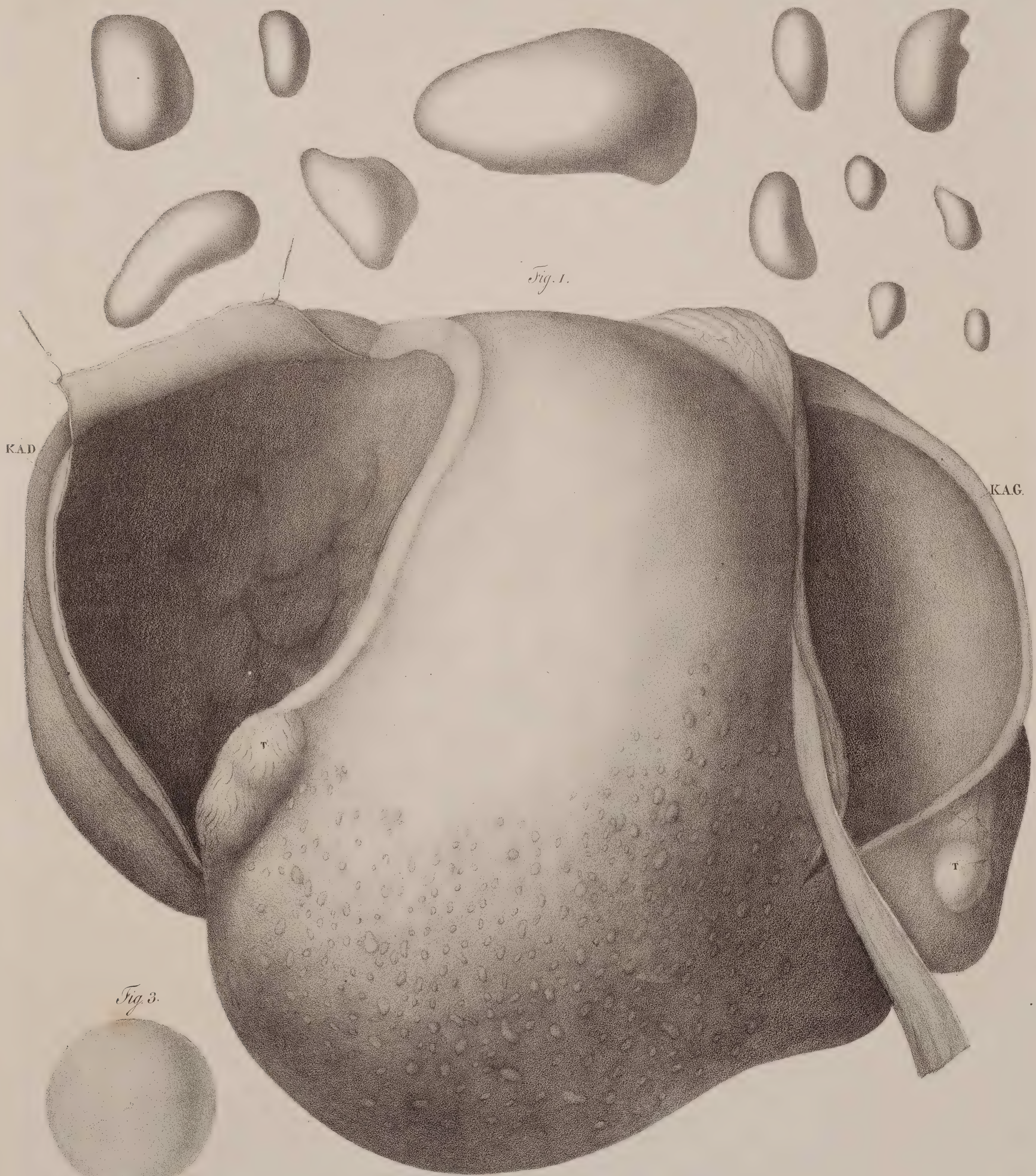

Fig. 3.

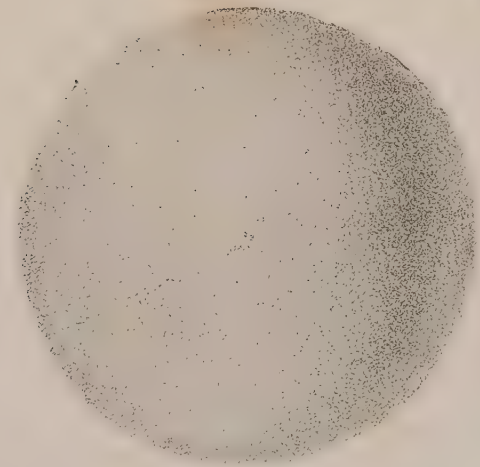

Fig. 6.



J. Martin del.

Fig. 4.



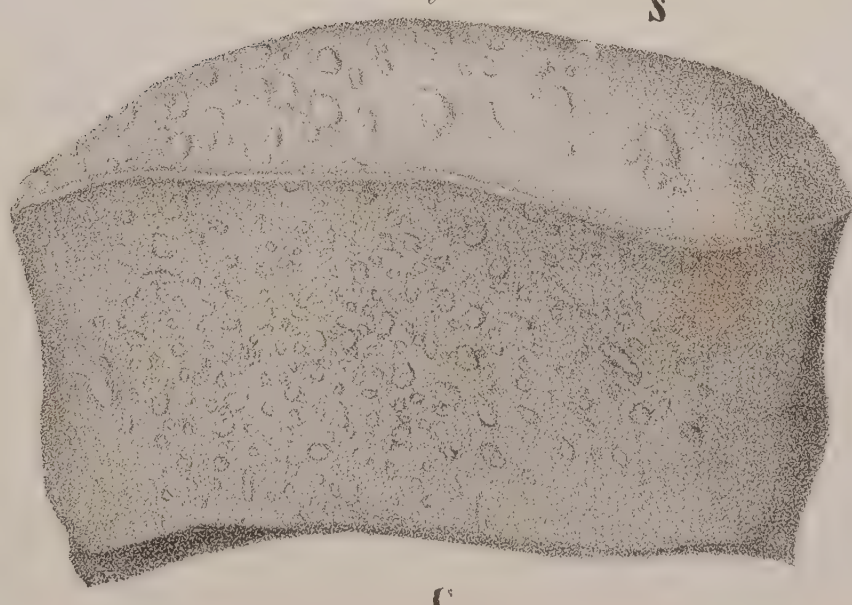

C

Fig. 5.



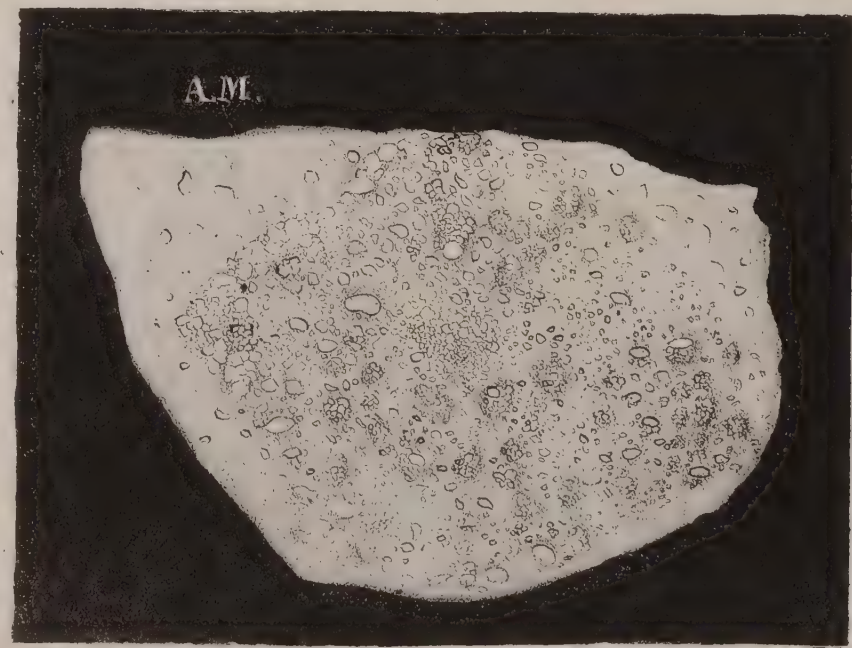

Lith. de Langlumé

MALADIES DU FOIE, DE LA RATE ET DU GRAND EPIPLOON.

19 Livraison. Pl. I.

(Acéphalocistes)





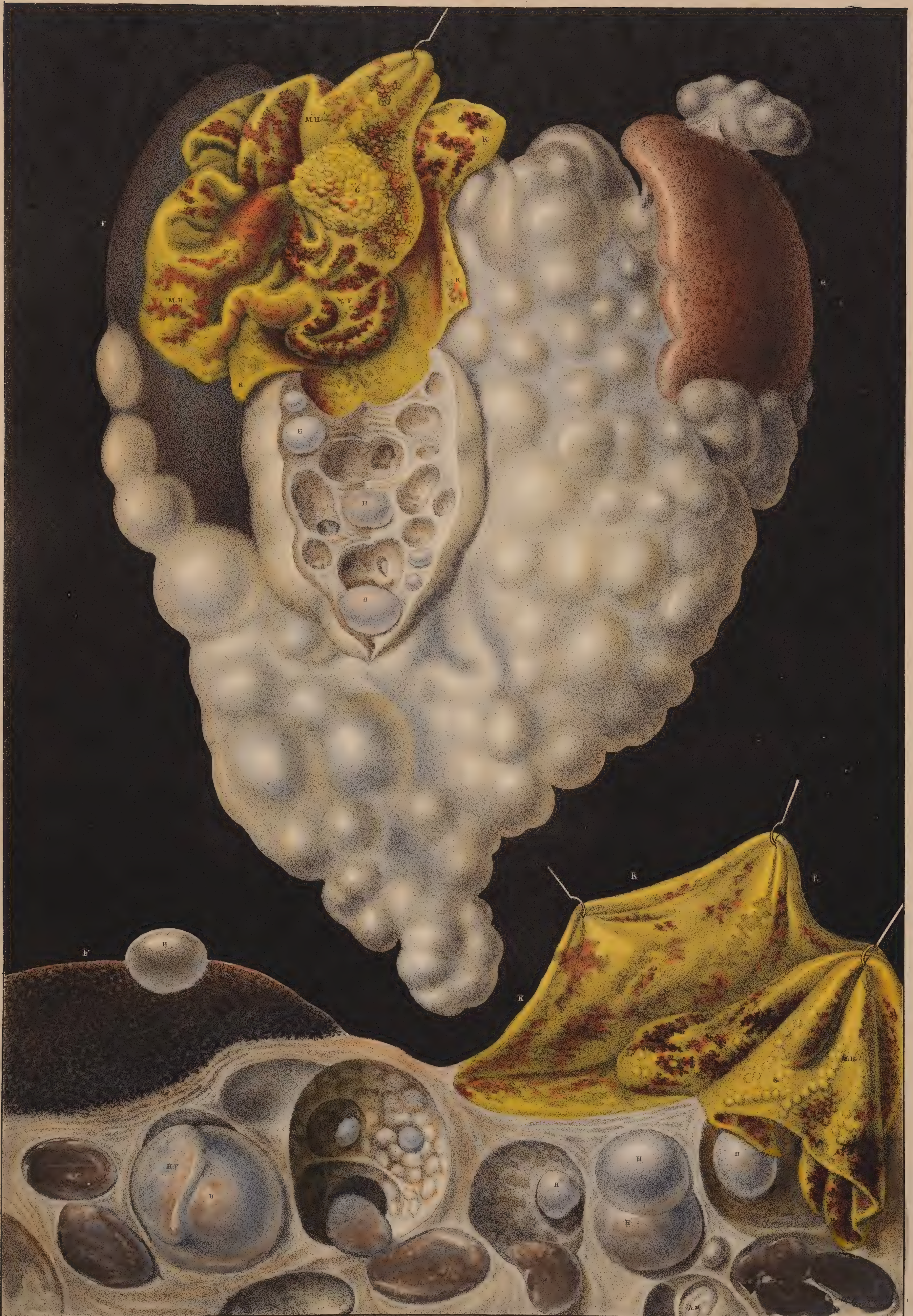

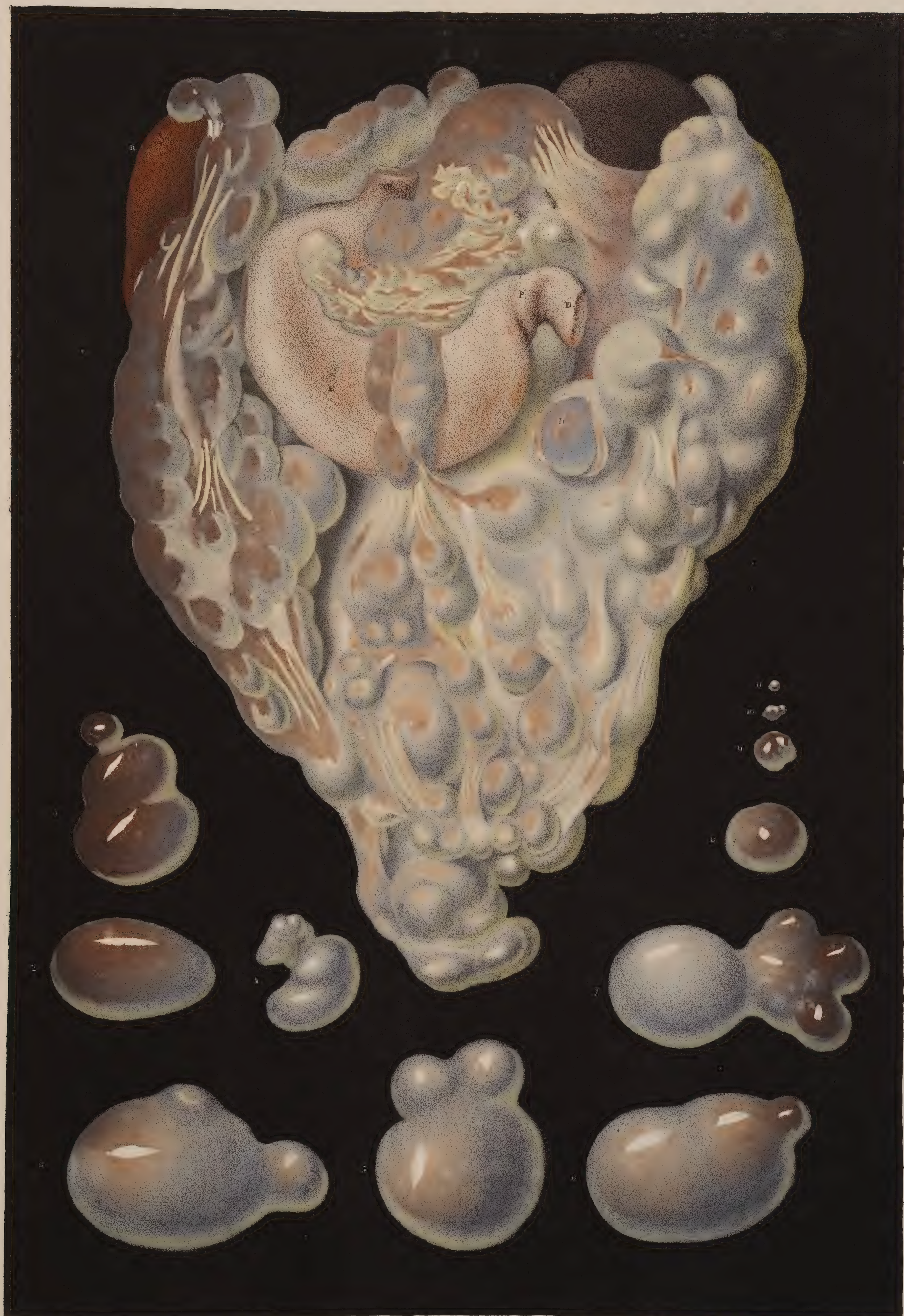

Fig. 1.



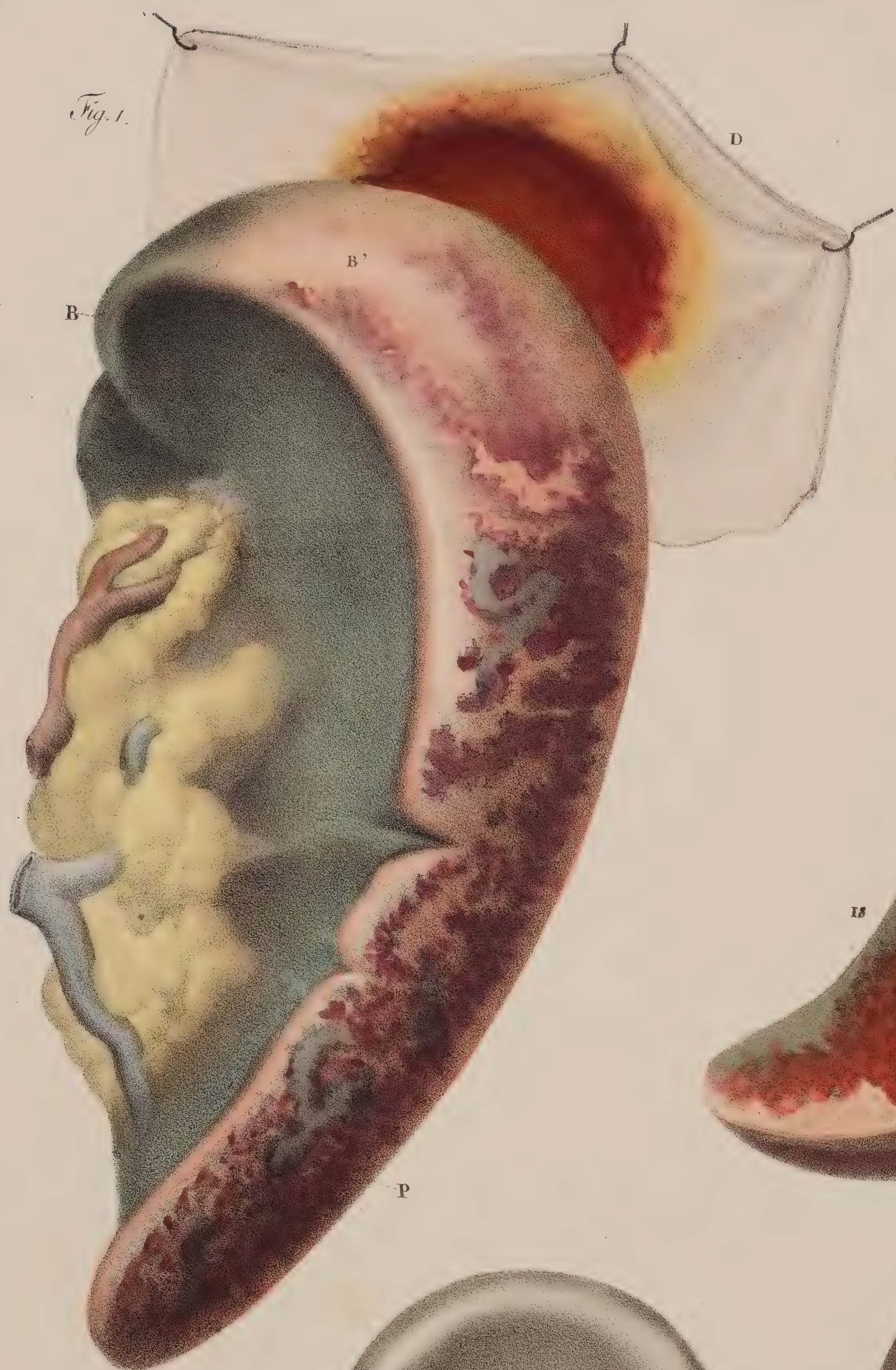

Fig. 2.



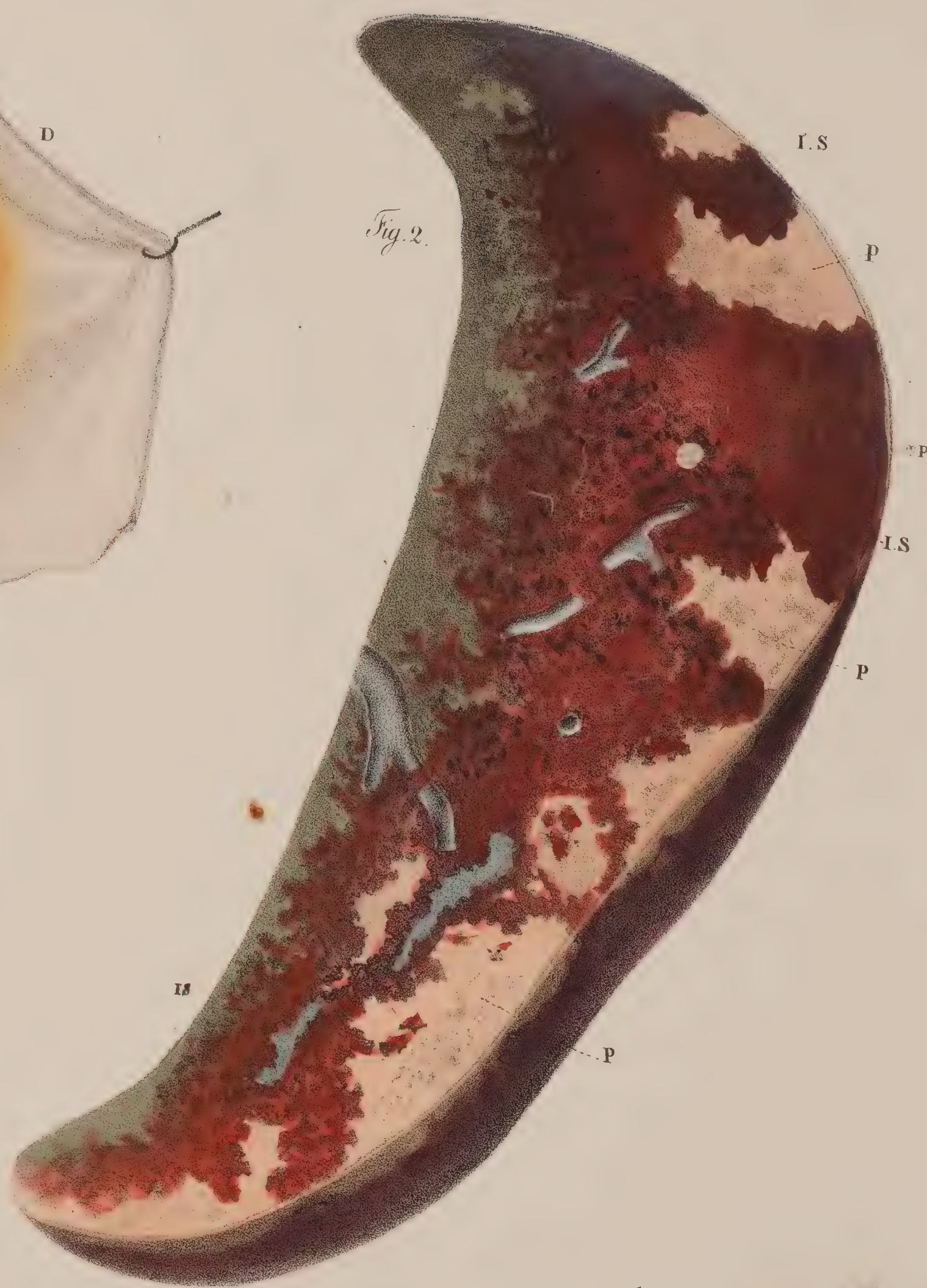

Fig. 3.

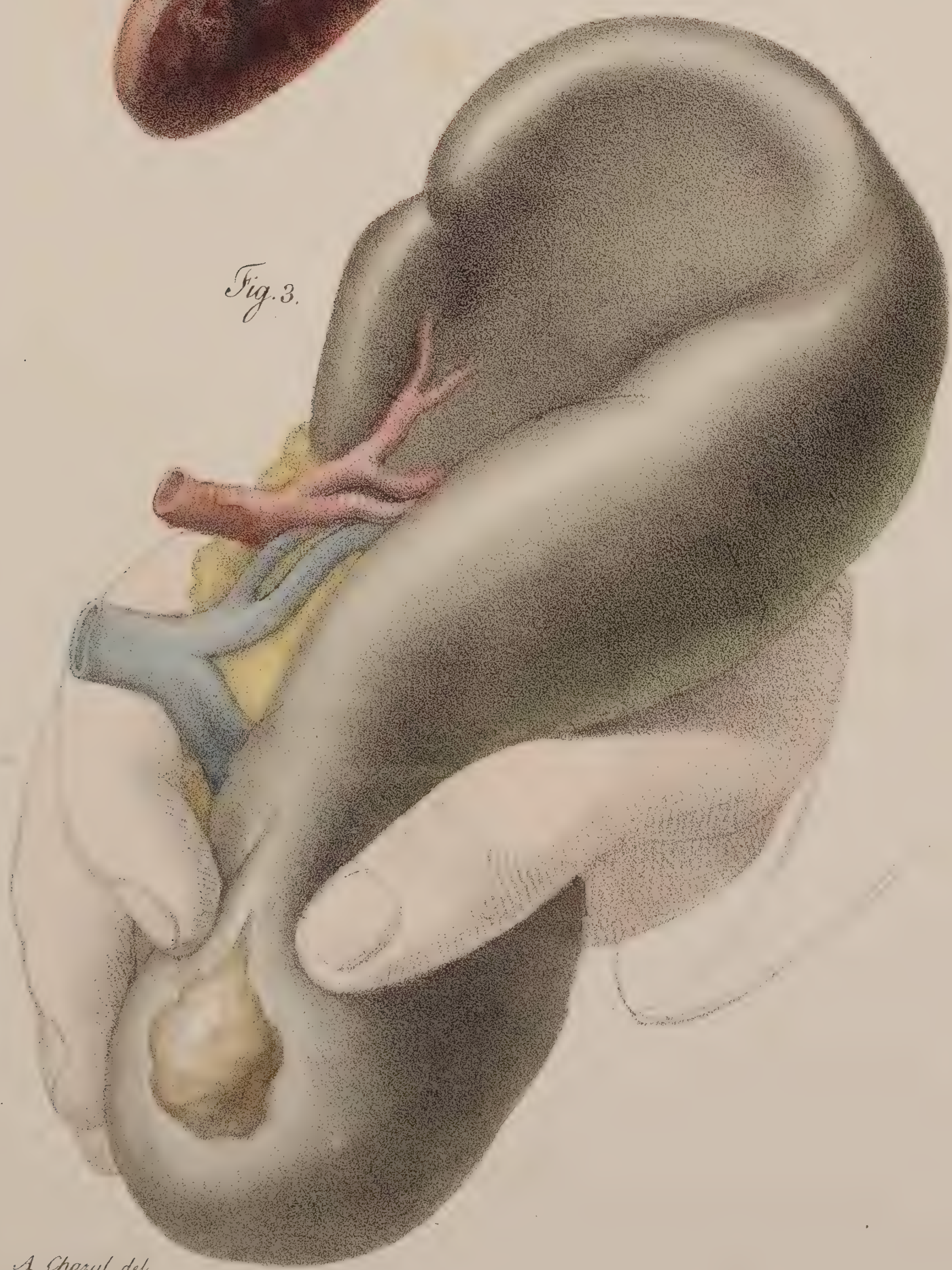

Fig. 4.



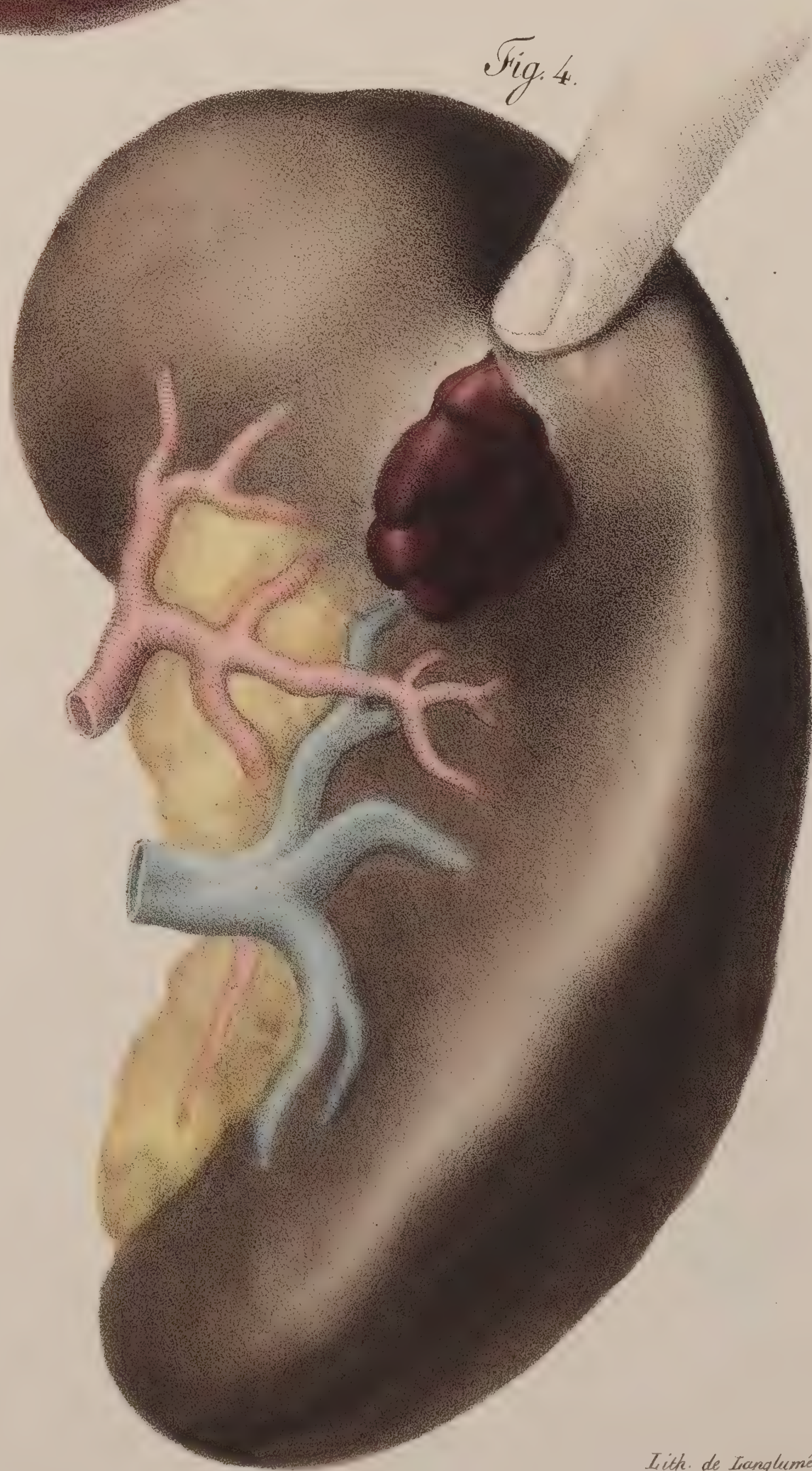

MALADIES DES YEUX — DU LARYNX ET DE LA PAROTIDE

59.^e Livraison Pl. 5.



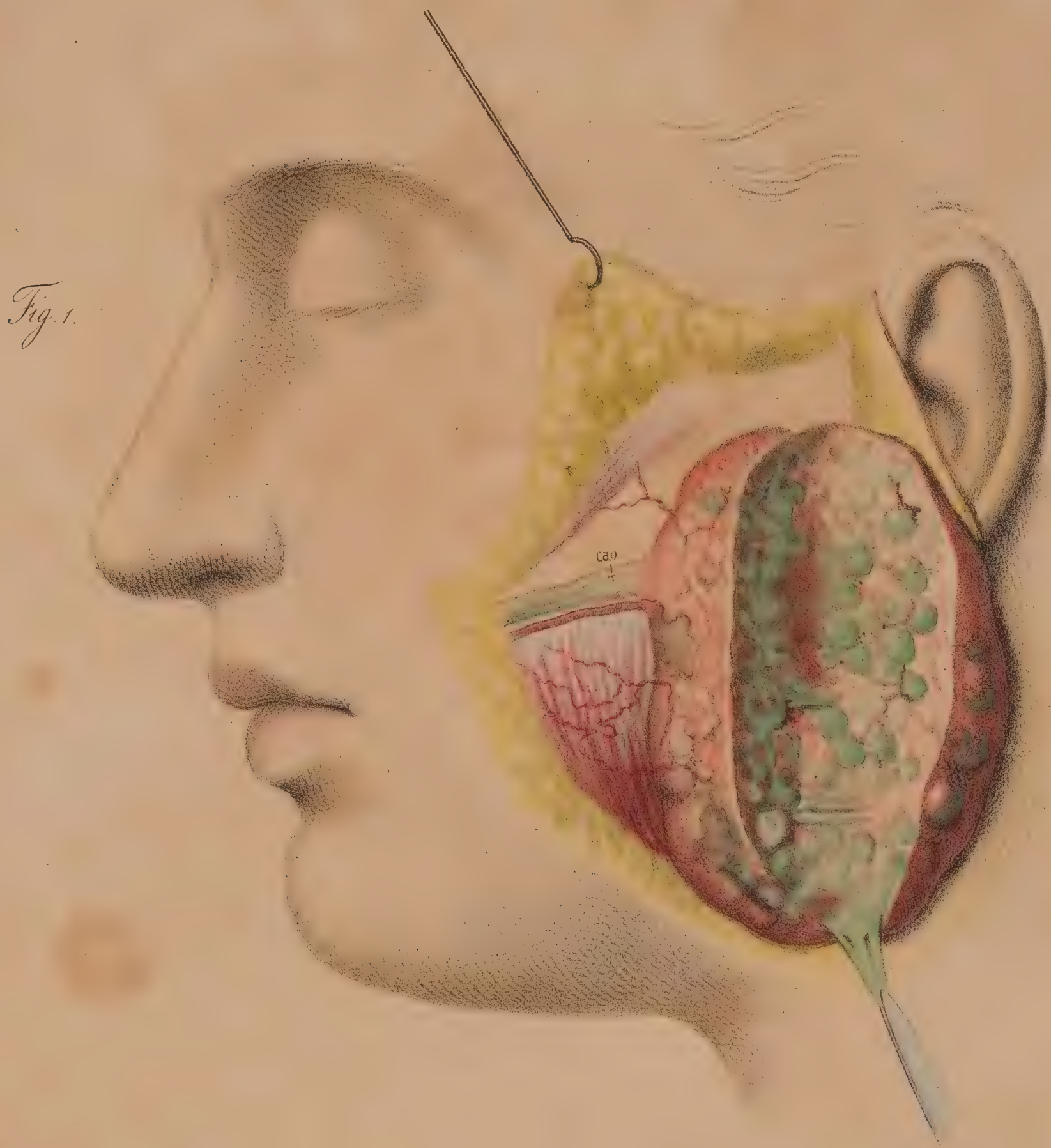

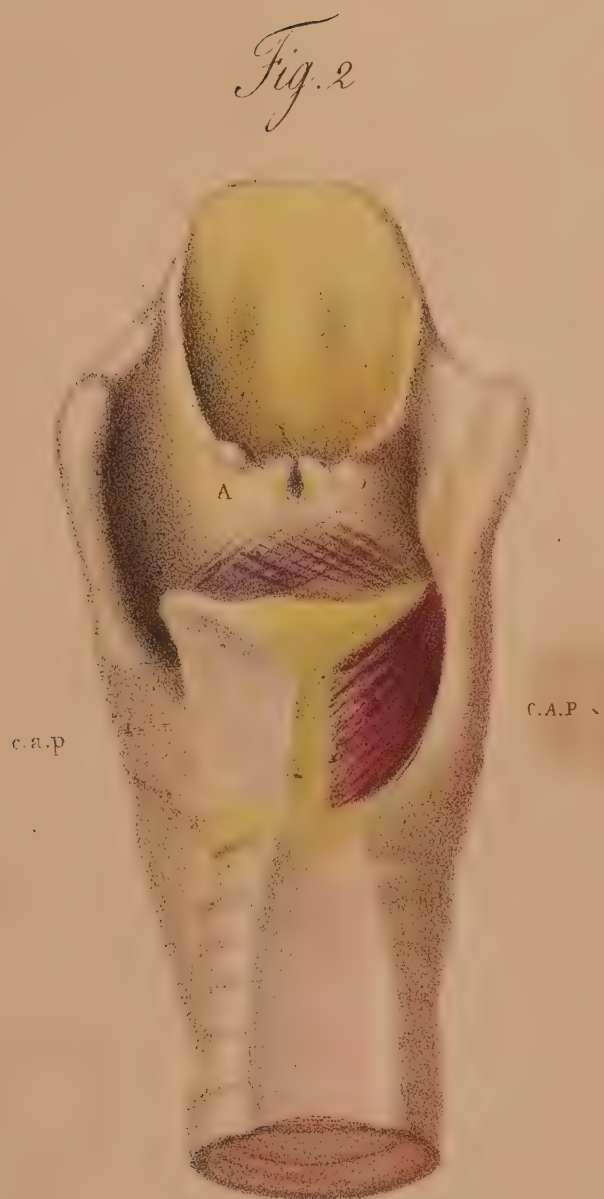

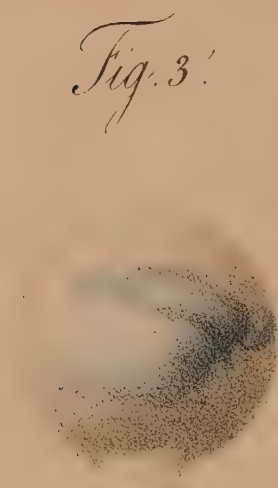

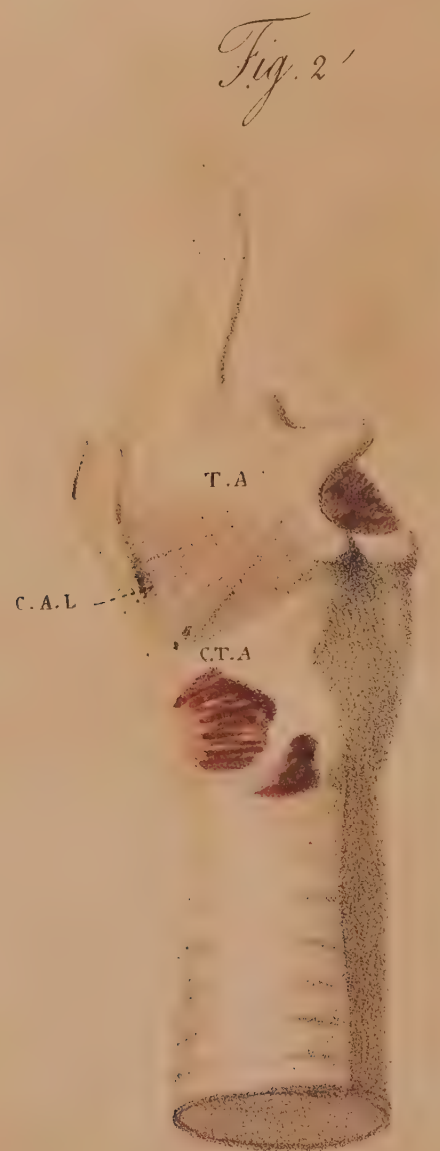

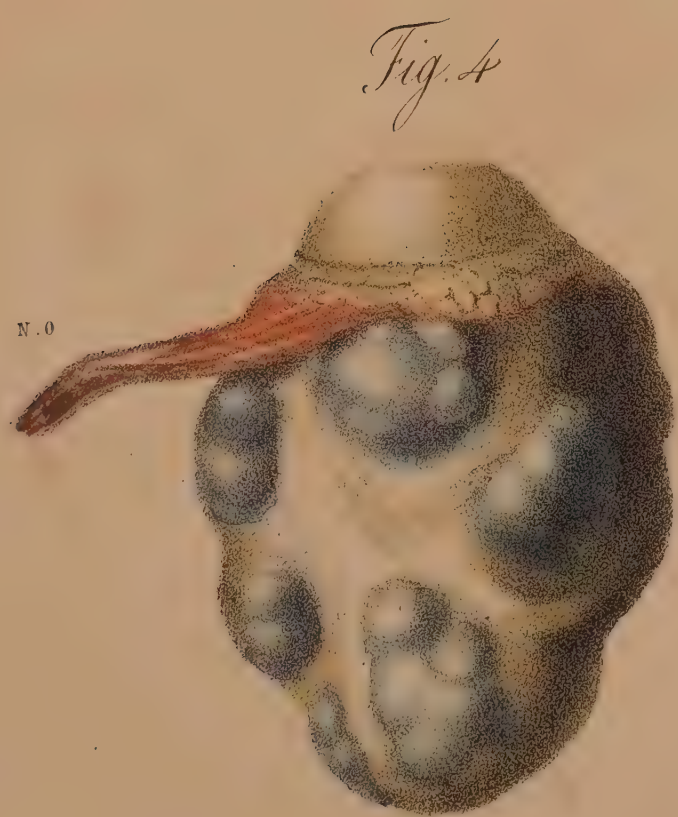

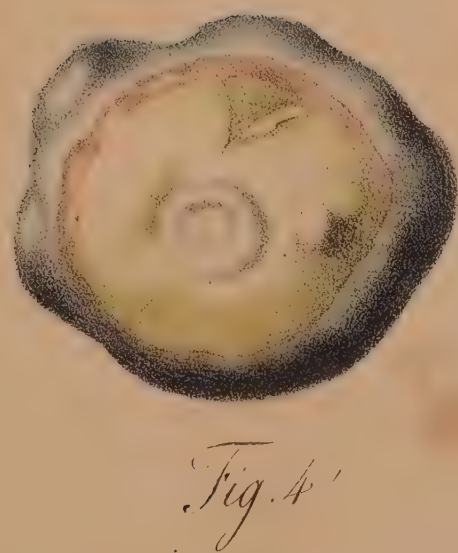

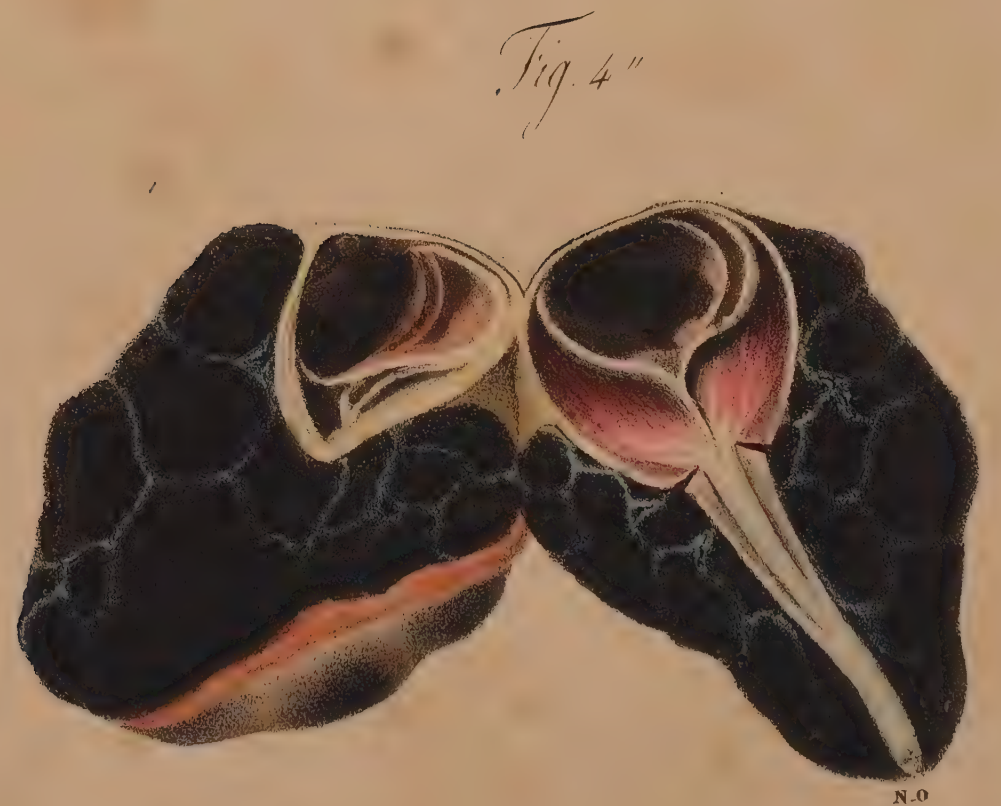

A. Chazal del.

Imp. Lezardier, Paris, 1852.

MALADIES DE L'ŒSOPHAGE ET DES INTESTINS

38^e Livraison Pl. 6.

Végétation et rétrécissement de l'œsophage Perforation de l'intestin duodenum Bride.



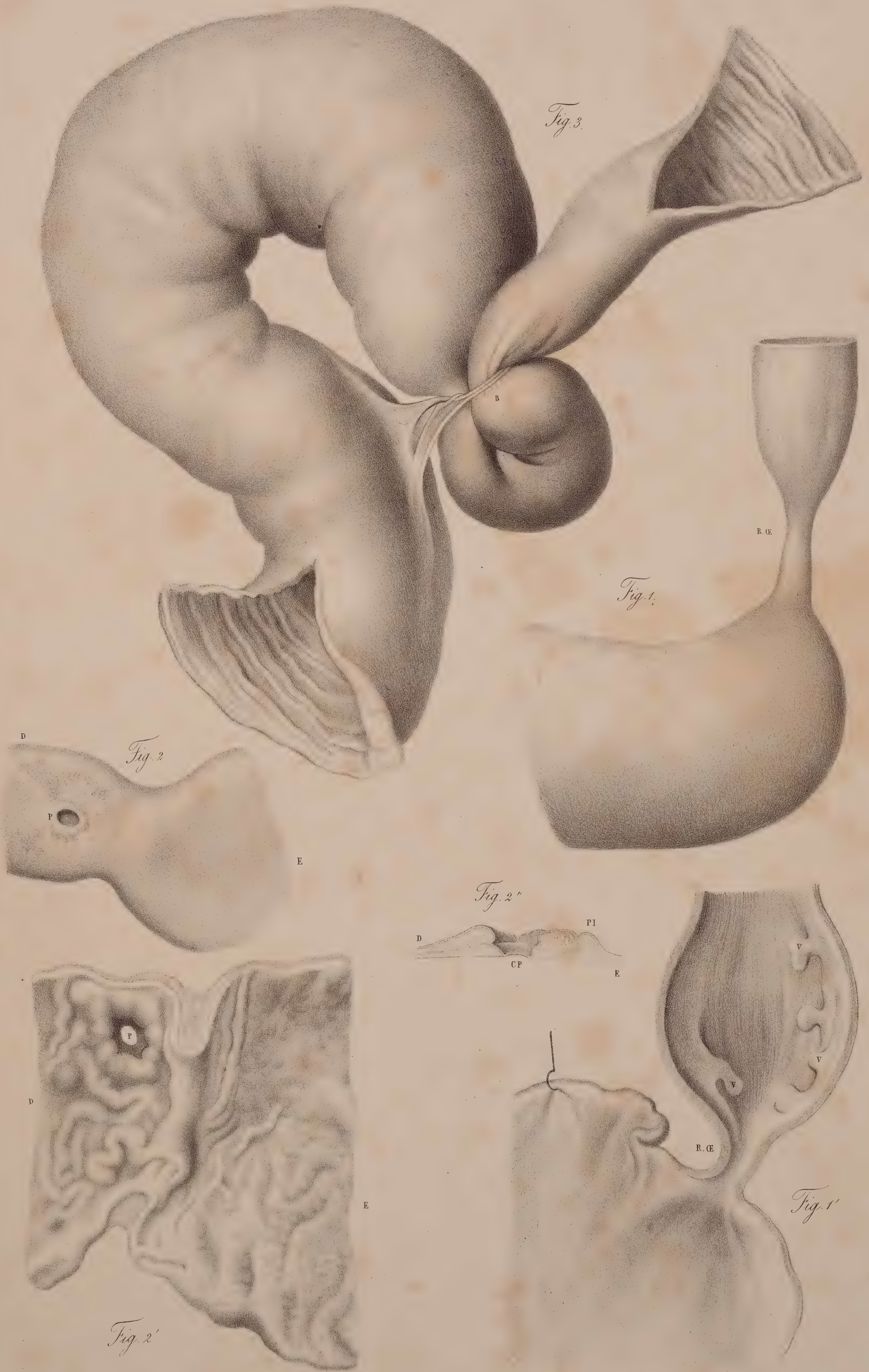

A. Chazal lith.

Imp. Lemercier, Bernad et C.

MALADIES DE L'ESTOMAC.

1.^{re} Cicatrices Mélaniques — 2.^{re} Polypes.

Fig. 1.



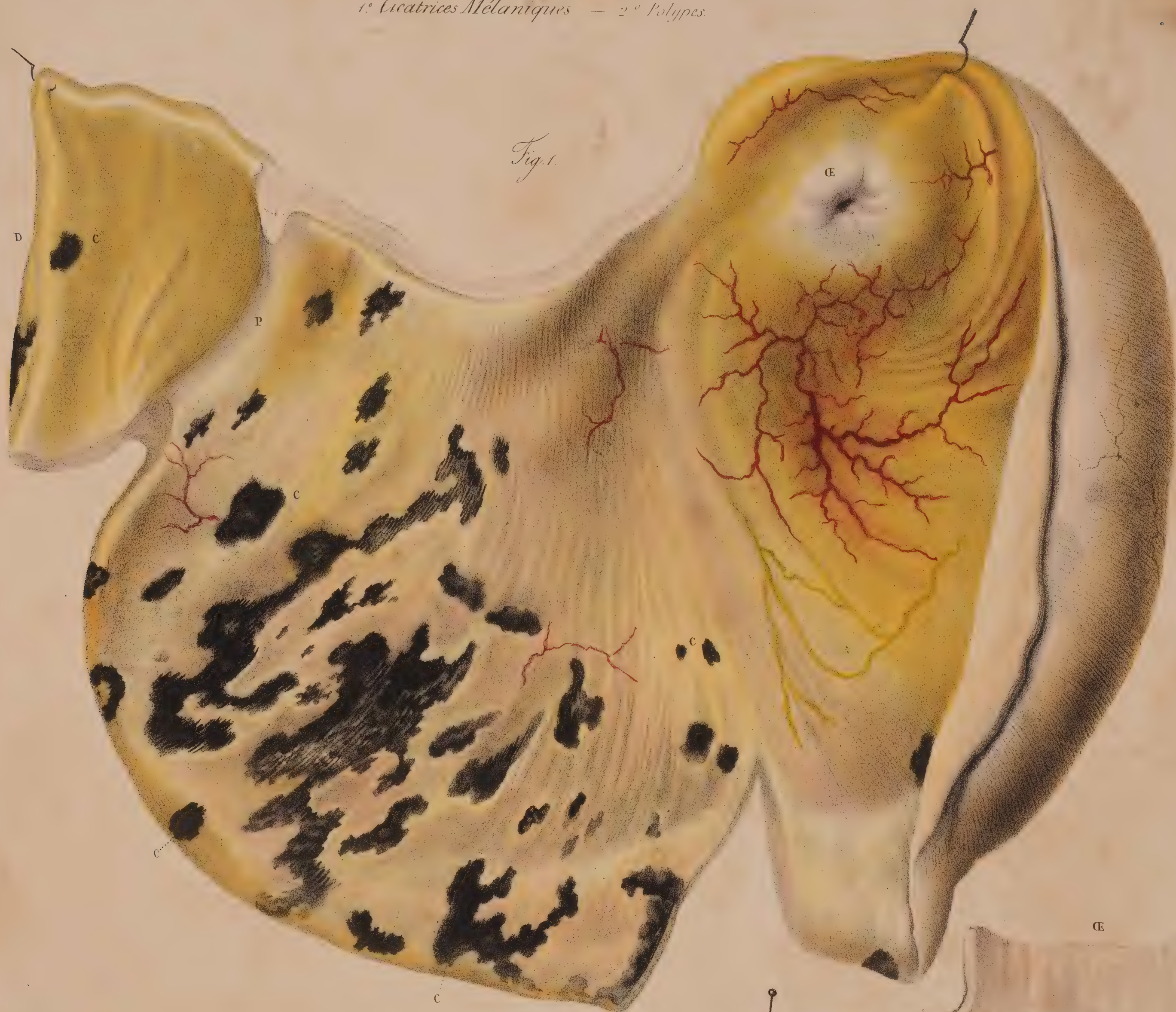

Fig. 2.



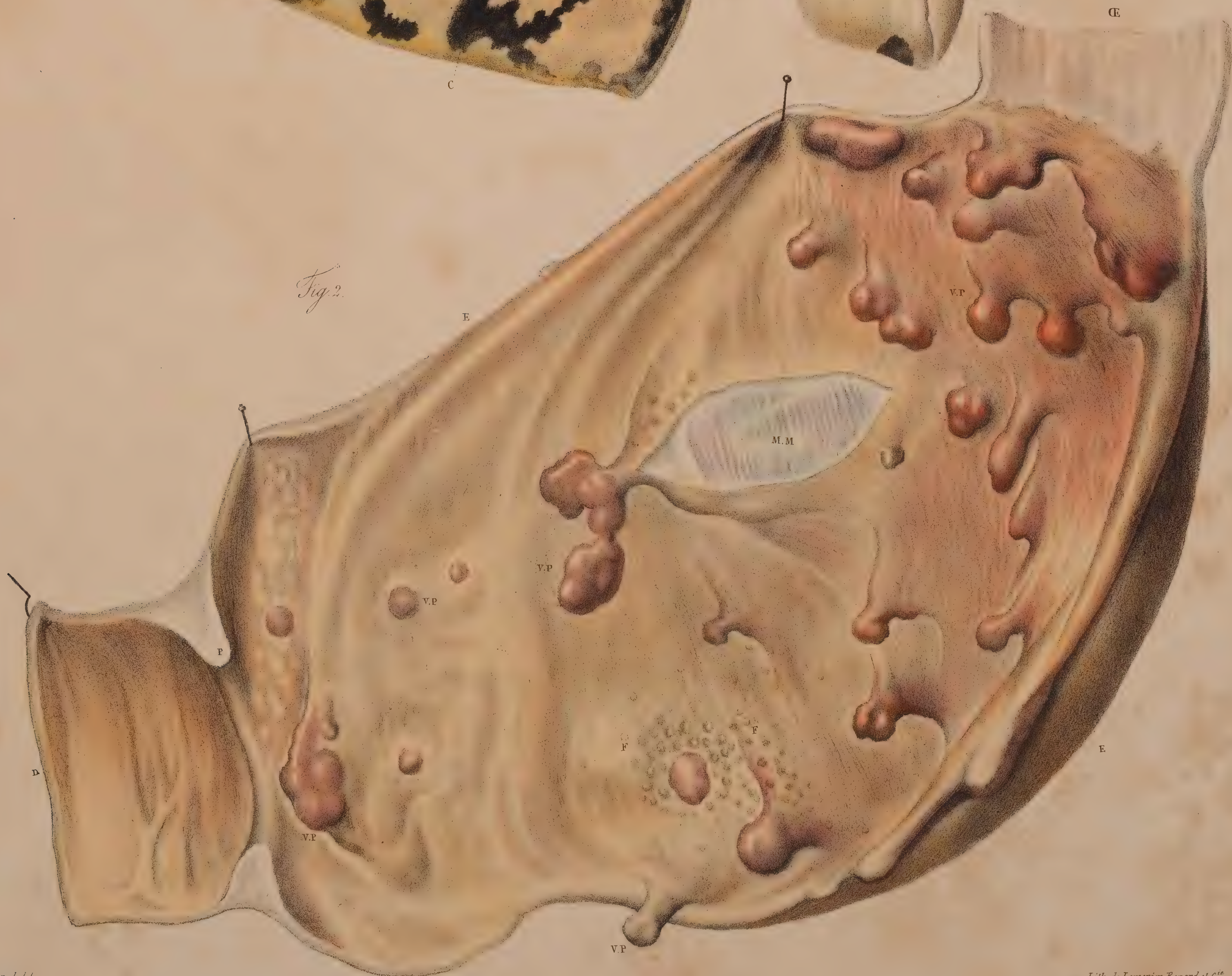

MALADIES DE L'ESTOMAC.

Hémorragies.

Fig. 1.



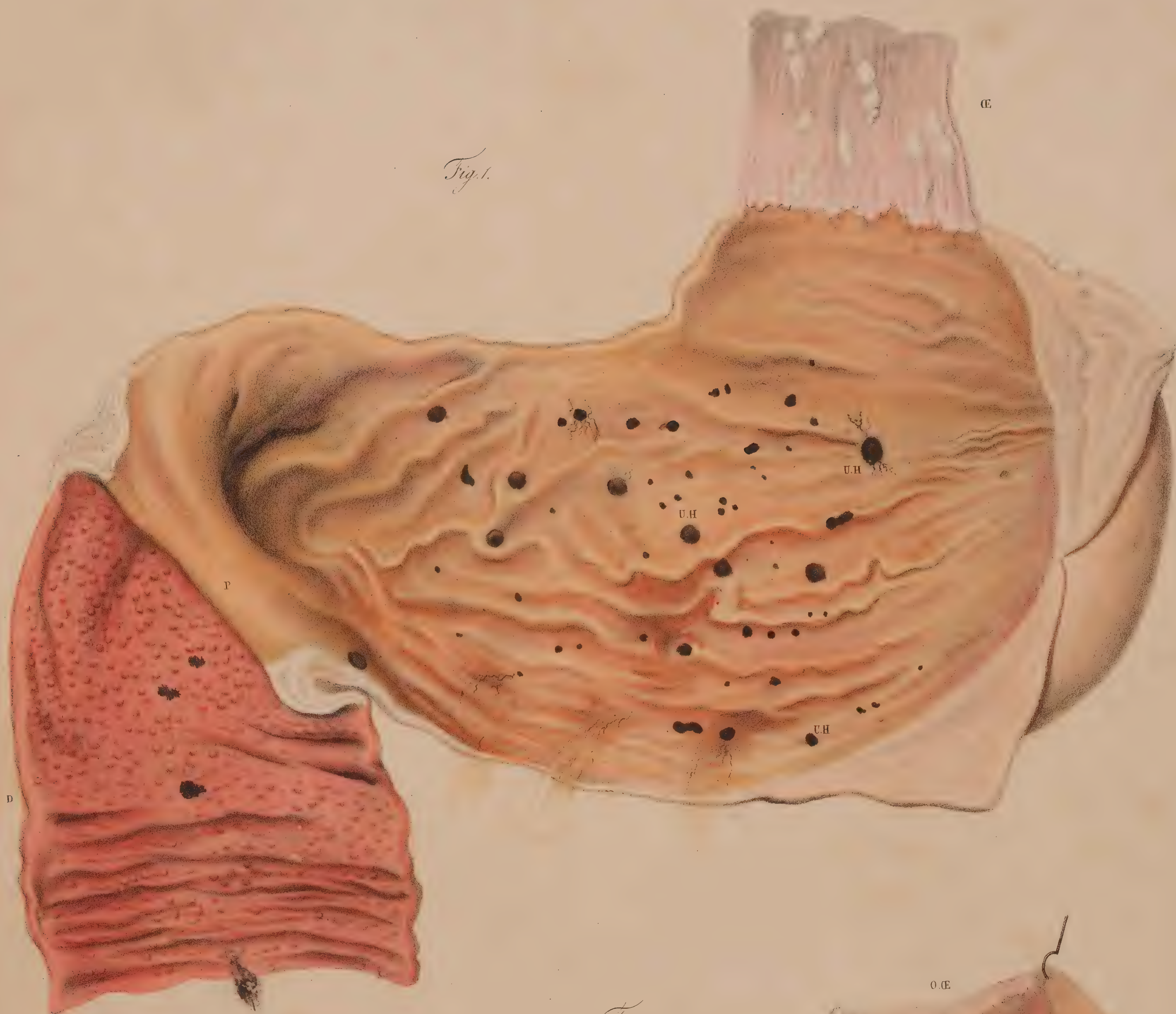

Fig. 2.





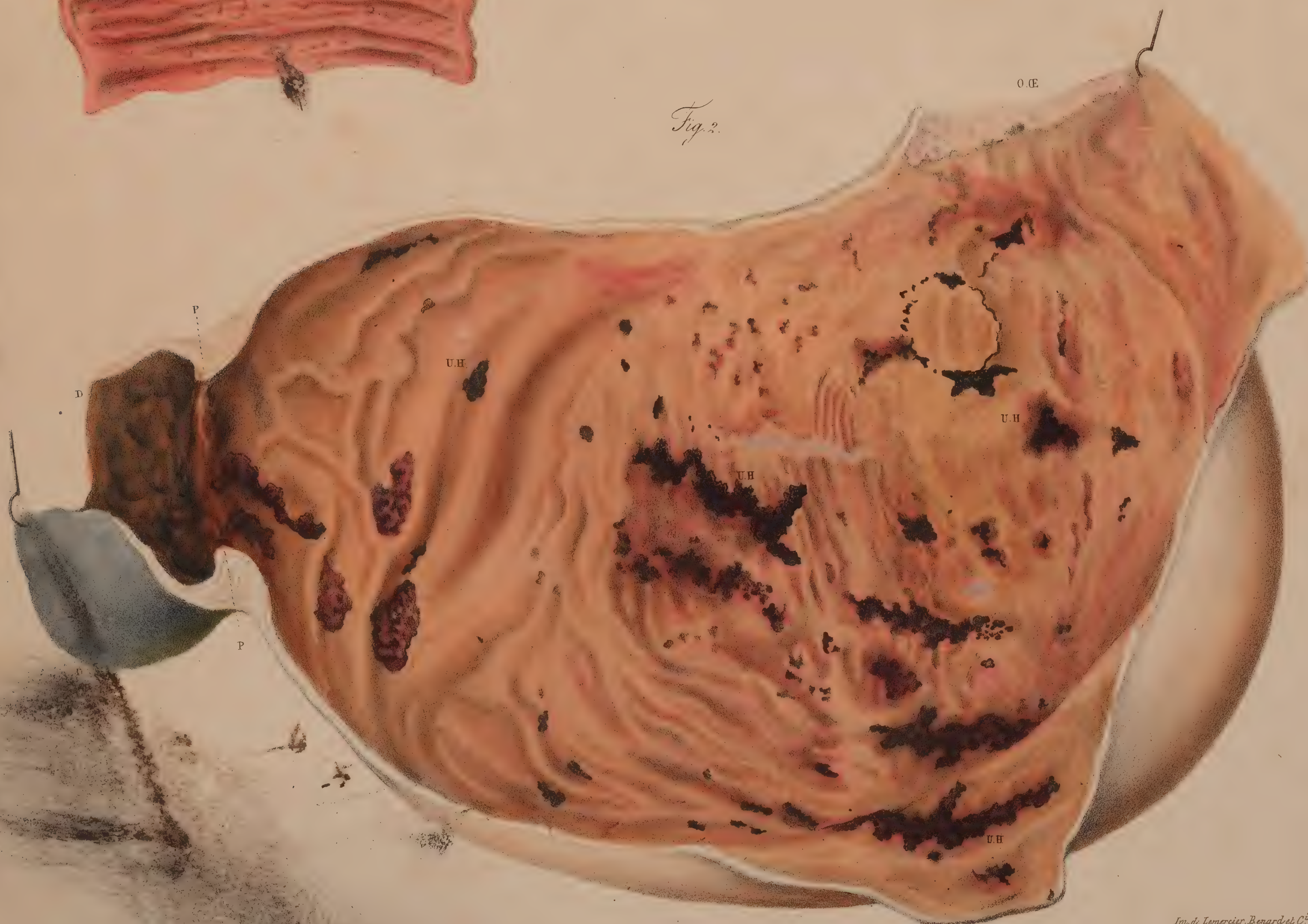

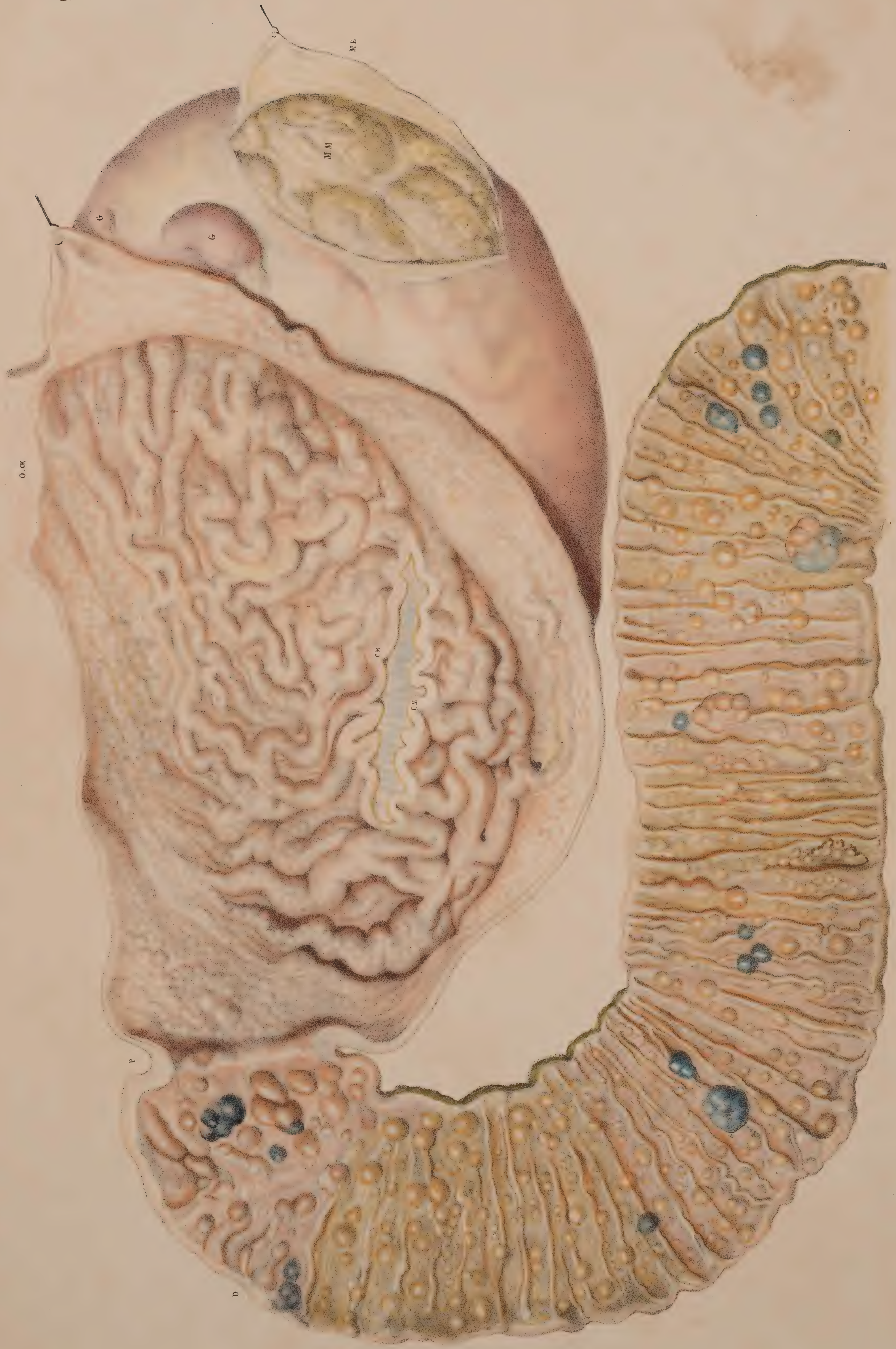

MALADIES DES INTESTINS.

Lesion des follicules du gros intestin.



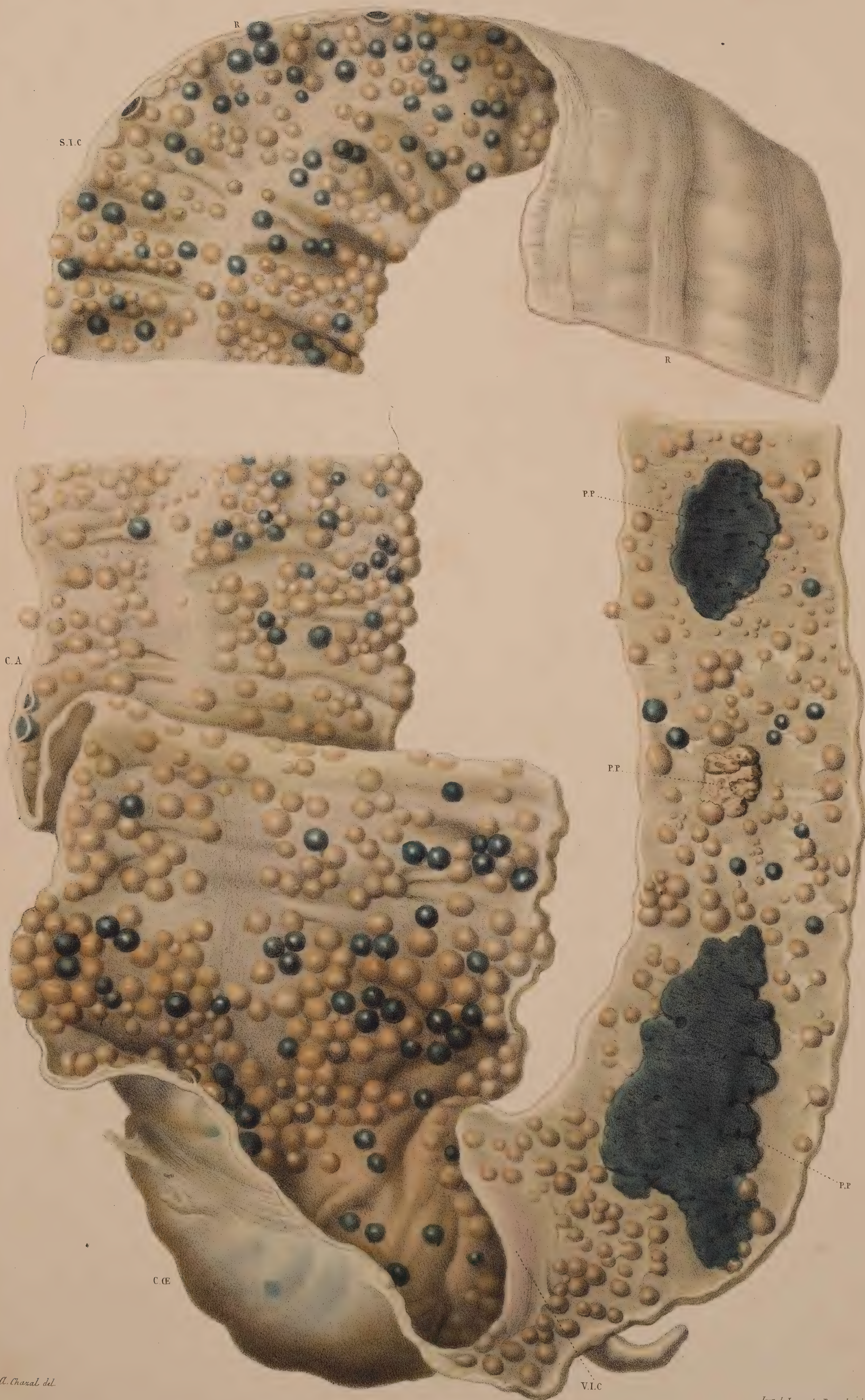

MALADIES DE L'ESTOMAC.

27.^e Livraison Pl. 1.

Cancer.



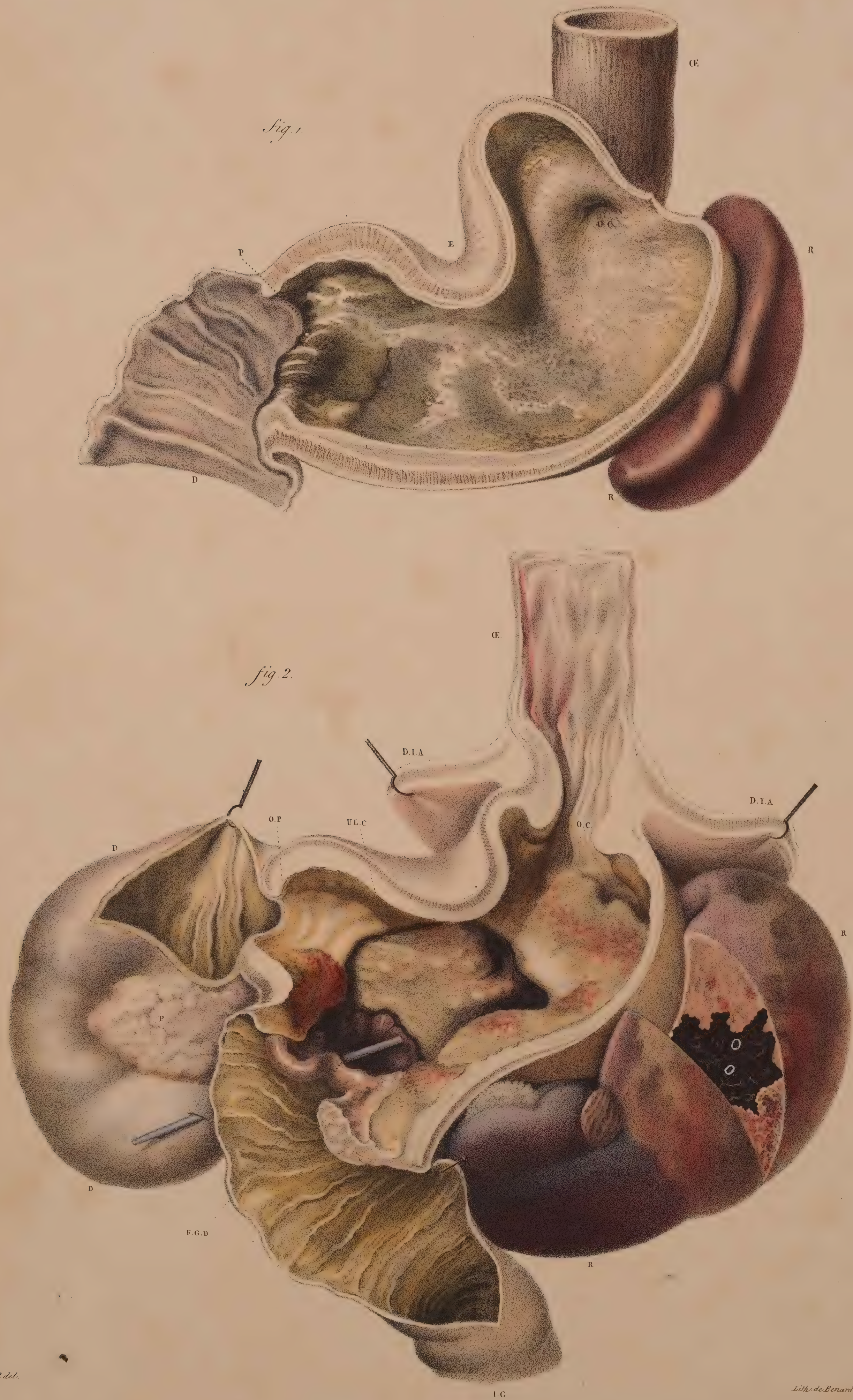

Chasol del.

Lith. de Benard et Bry.

MALADIES DE L'ESTOMAC ET DE L'EPIPLOON

37^e Livraison Pl. 3.

Cancer Gélatiniforme. — Tubercules.



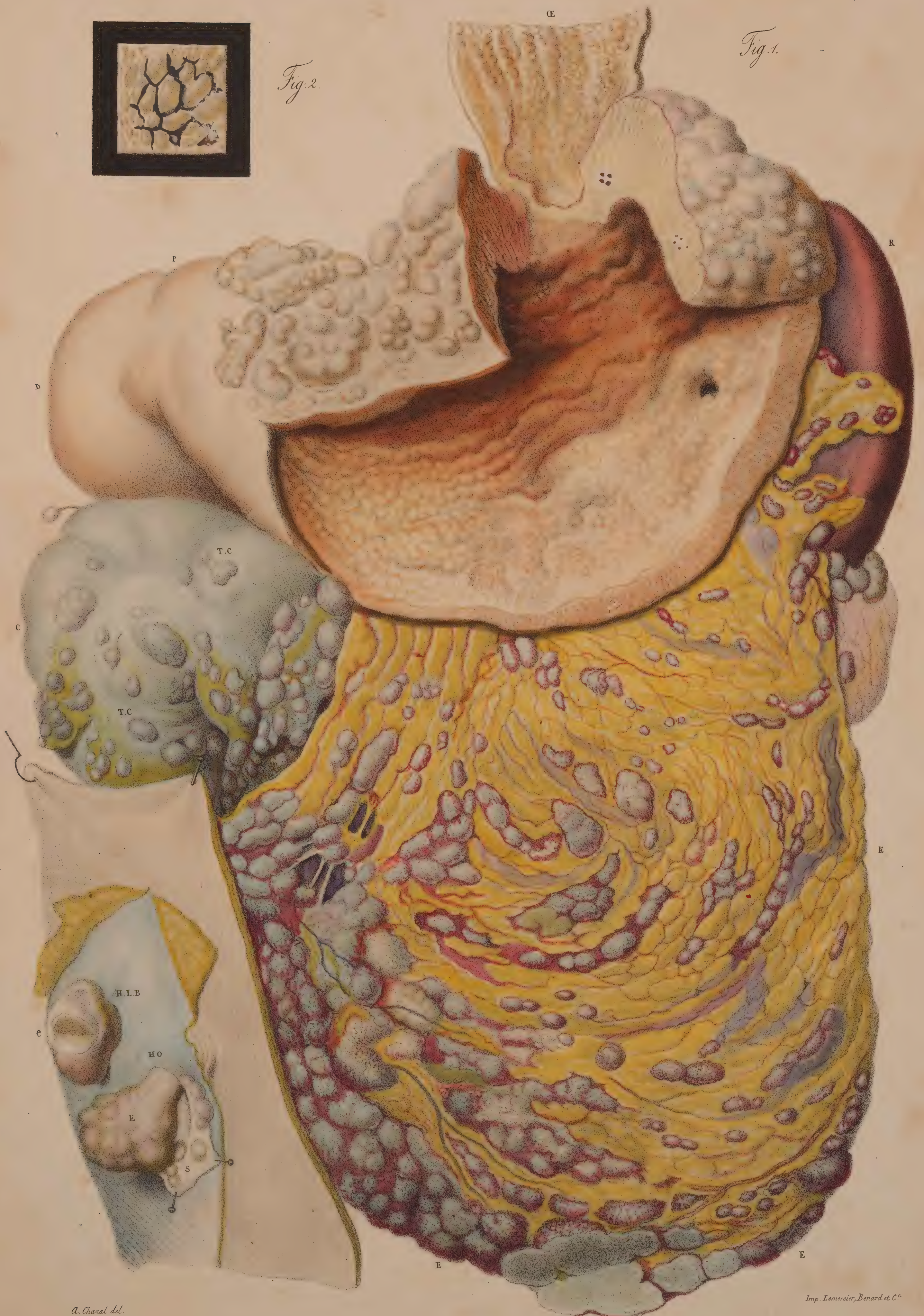

MALADIES DES INTESTINS.

21^e Livraison, Pl 6.

Fig. 1.



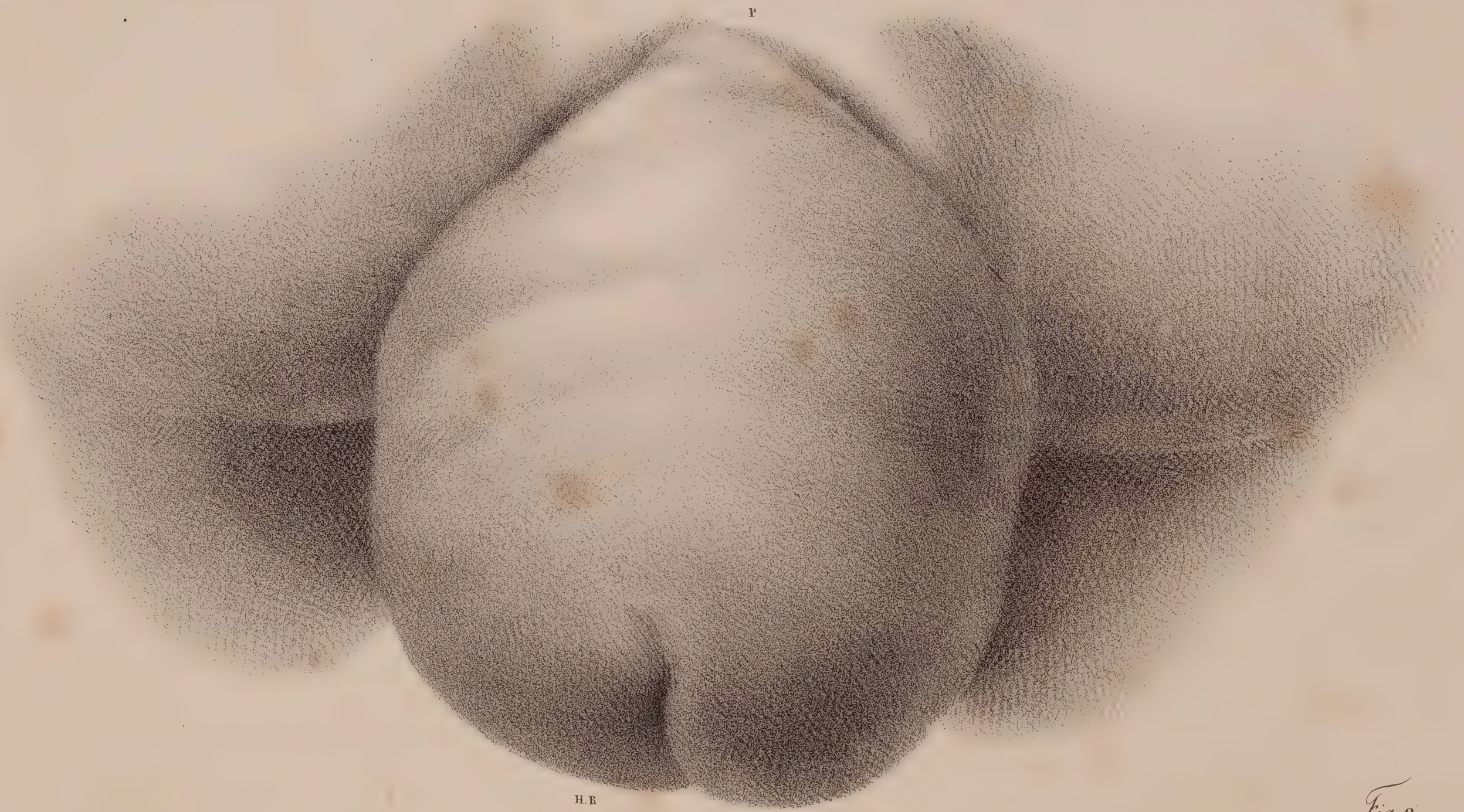

Fig. 2.



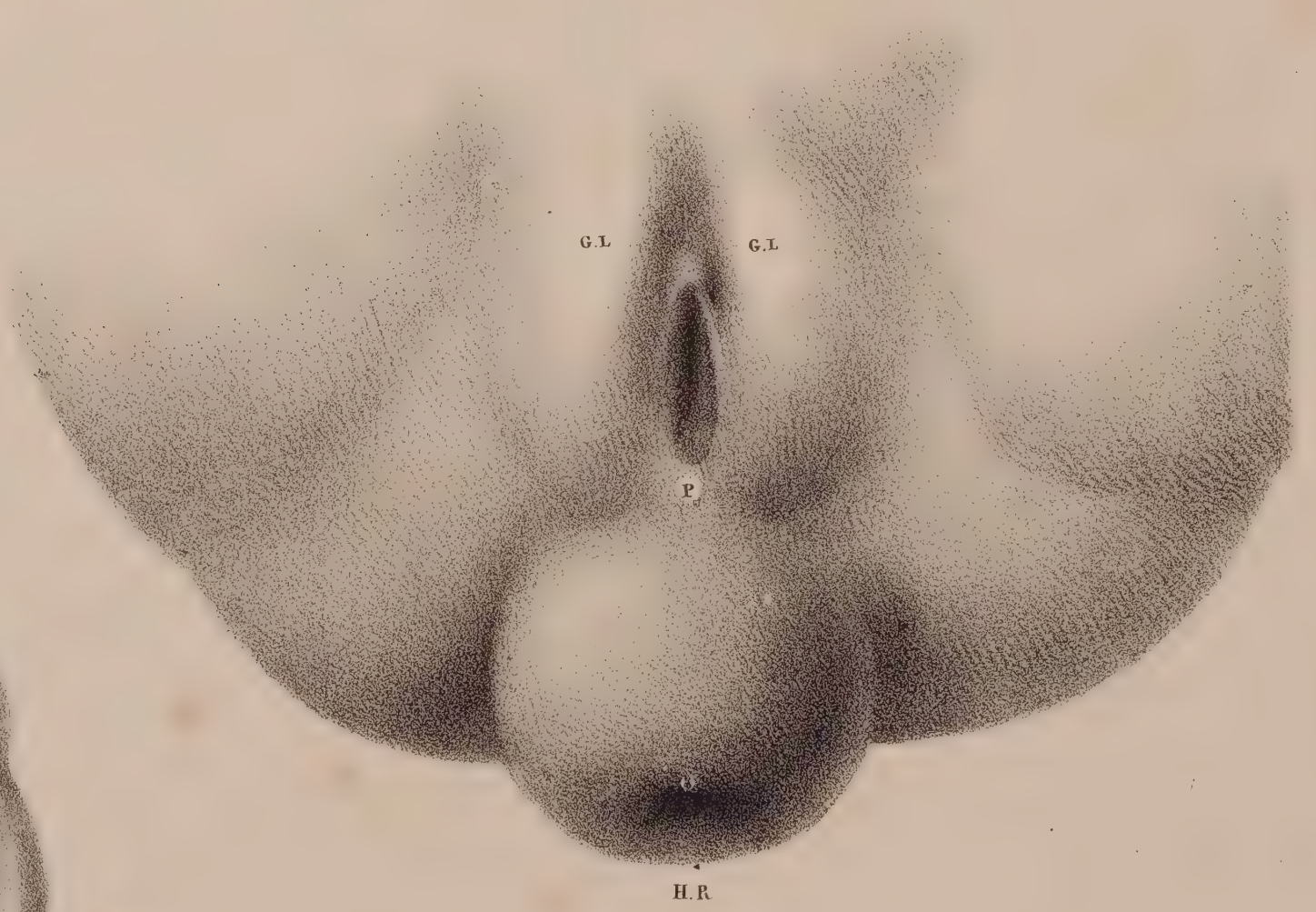

Fig. 4.

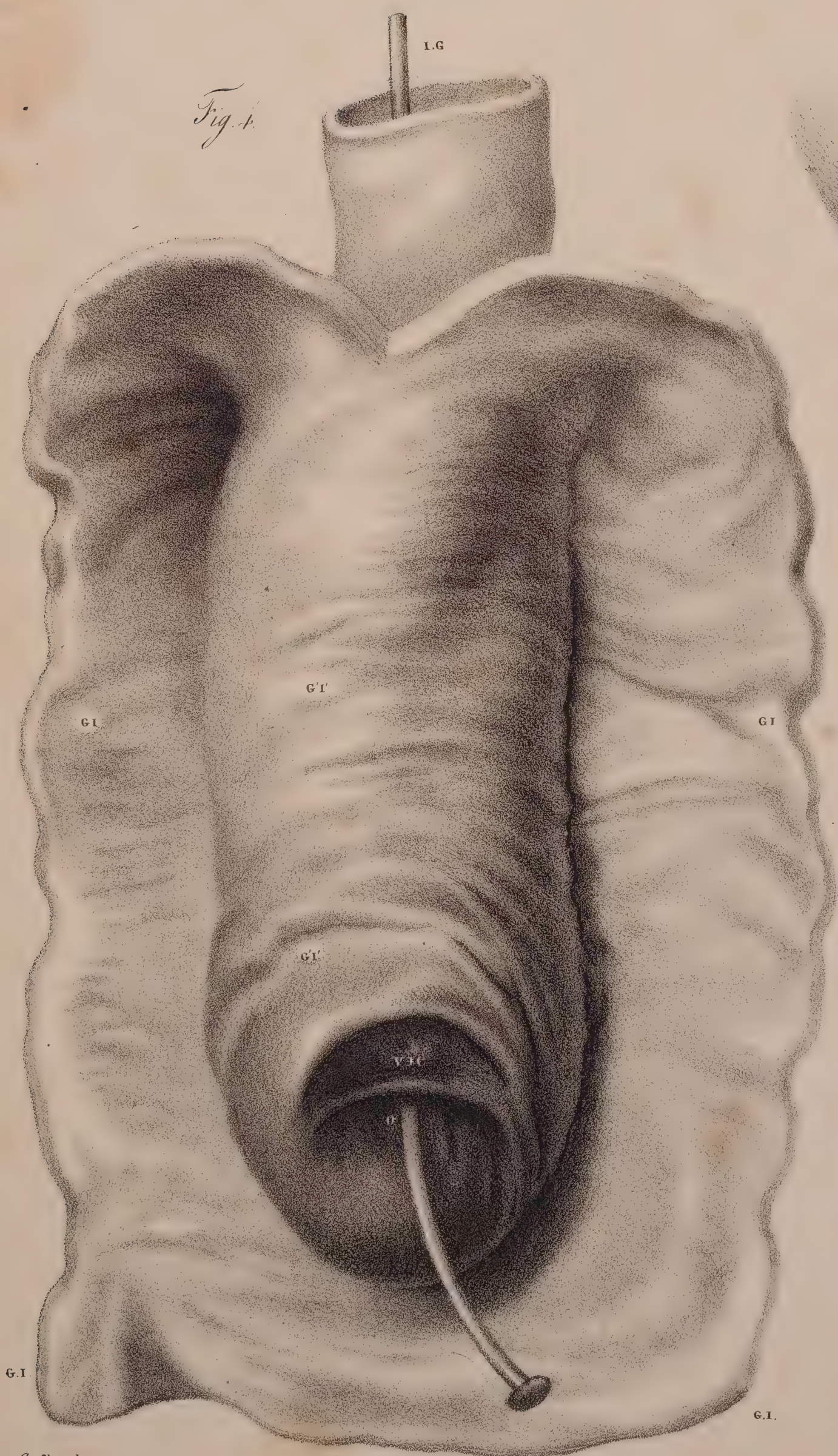

Fig. 3.



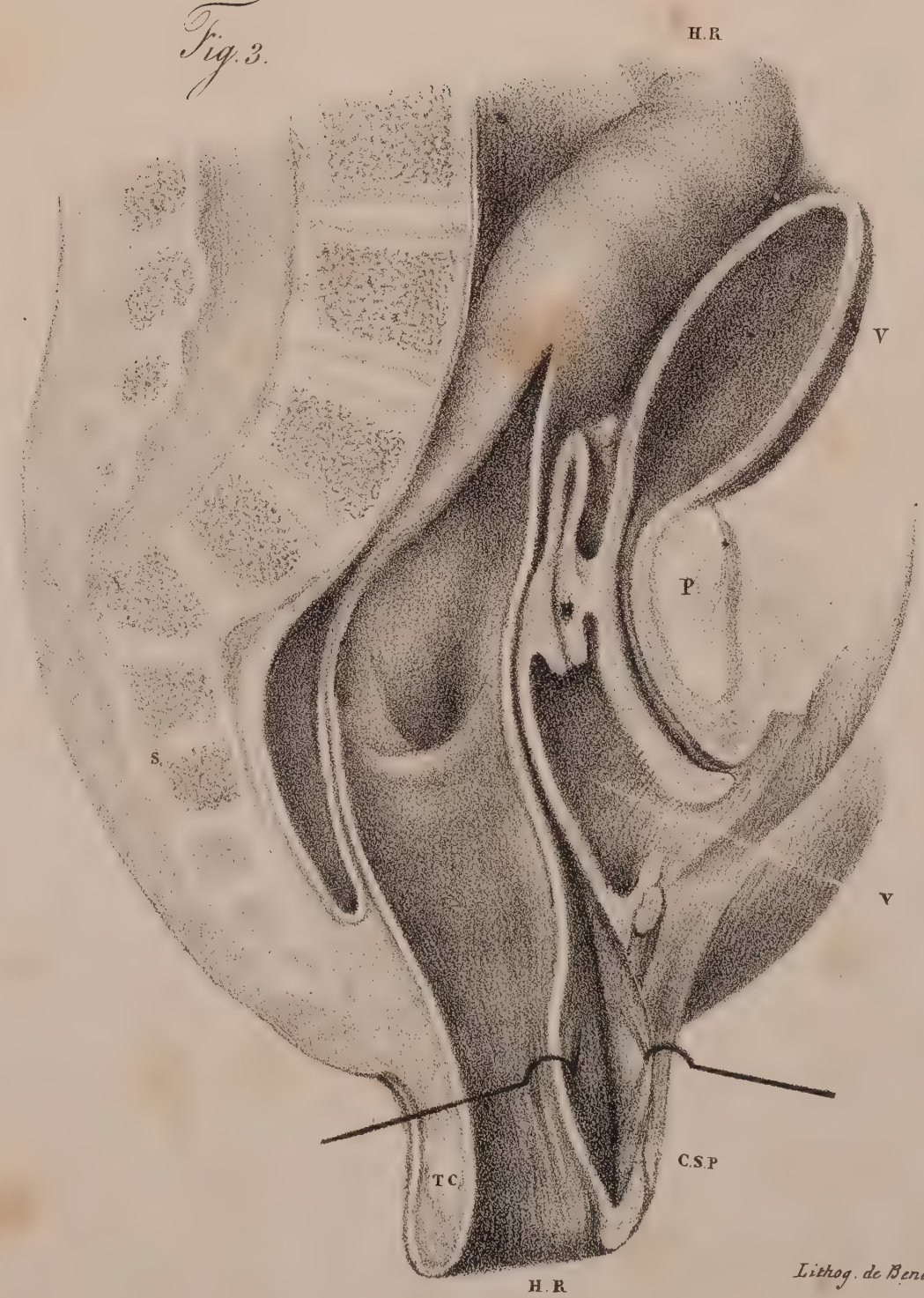

A. Chazal.

Lithog. de Benard.

MALADIES DES INTESTINS.

Hernie Ombilicale.



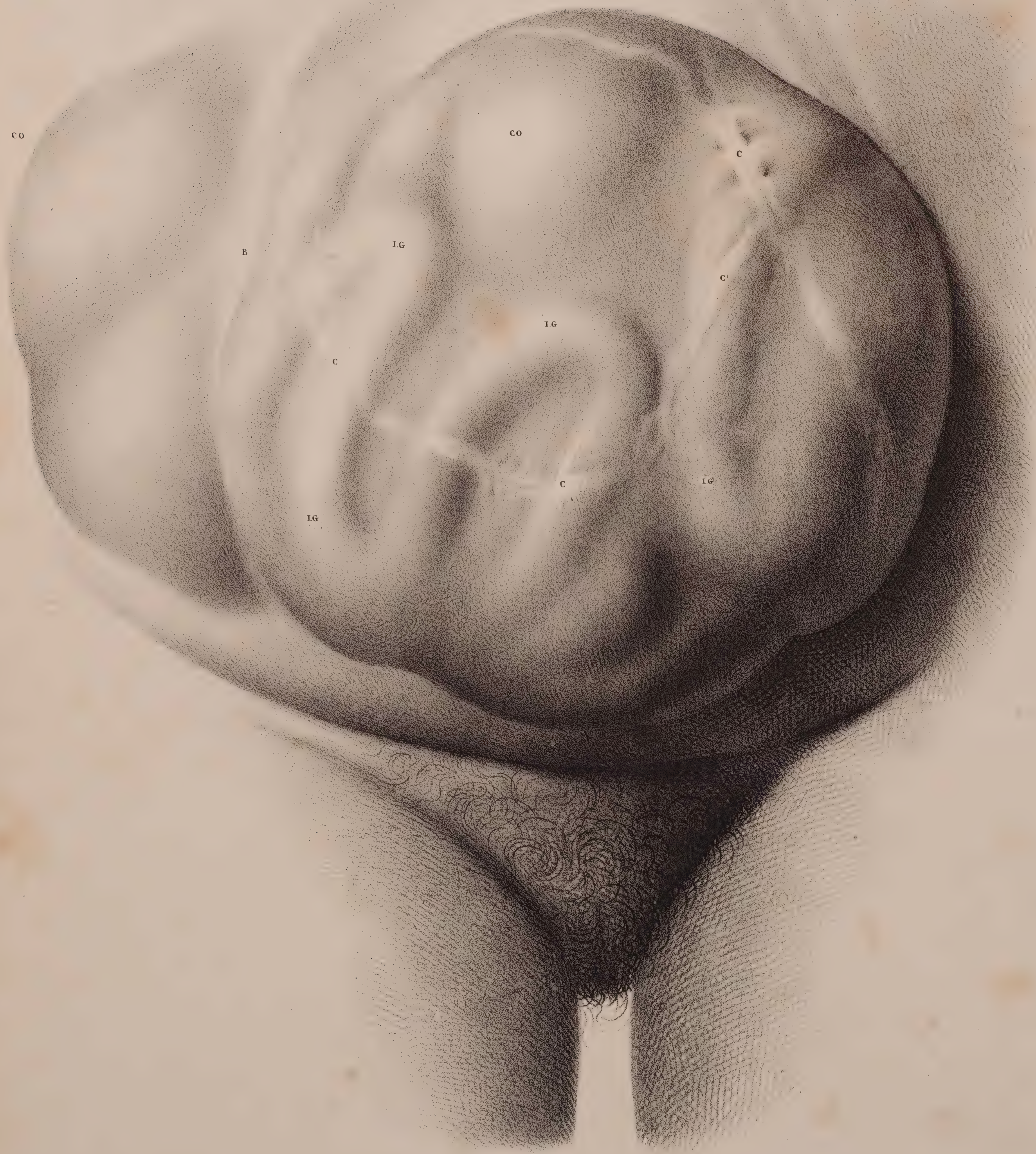

MALADIES DES INTESTINS.

Hernie Ombilicale.



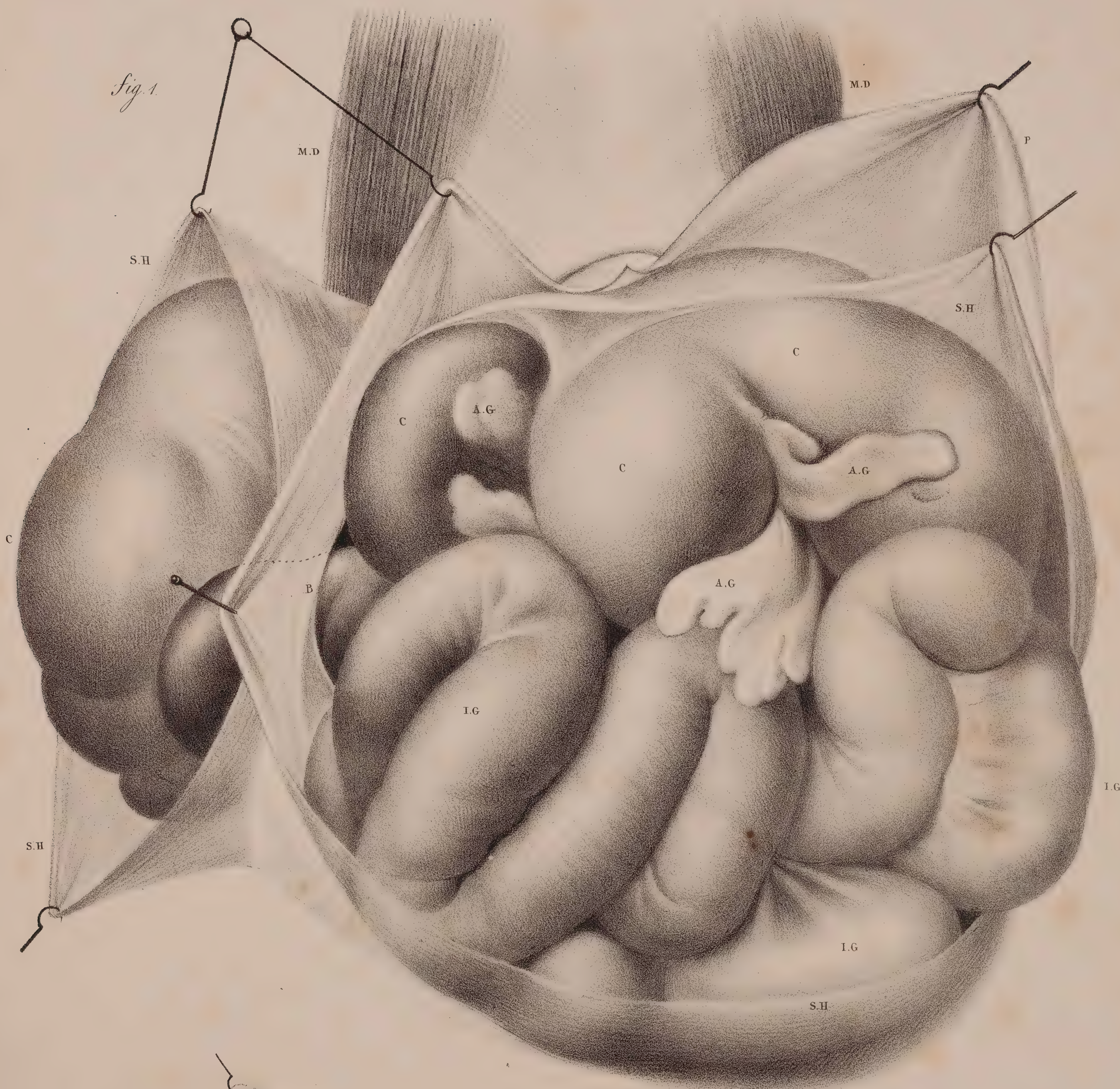

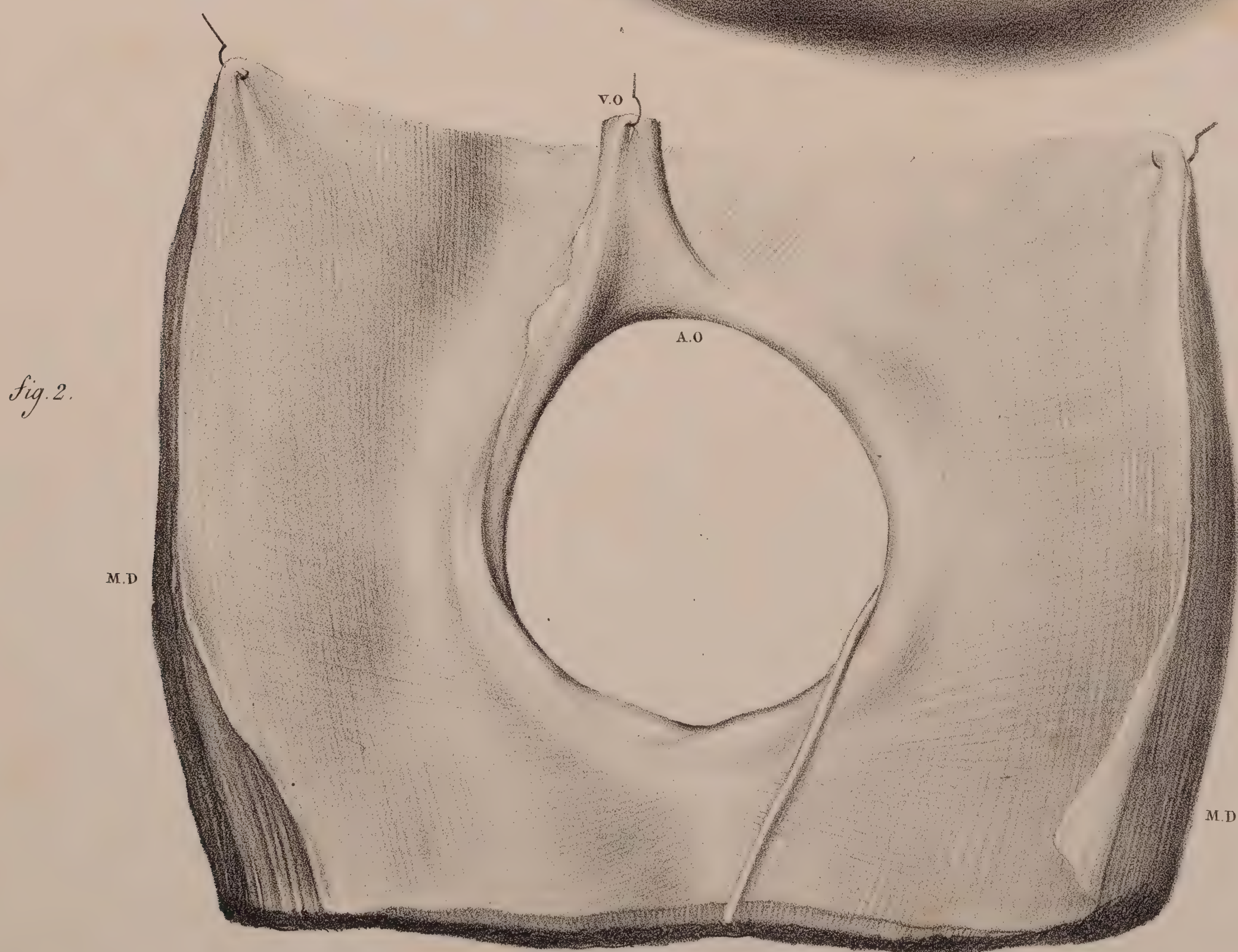

MALADIES DES INTESTINS

Hernie inguinale double.

37.^e Livraison Pl. 6.

Fig. 1.

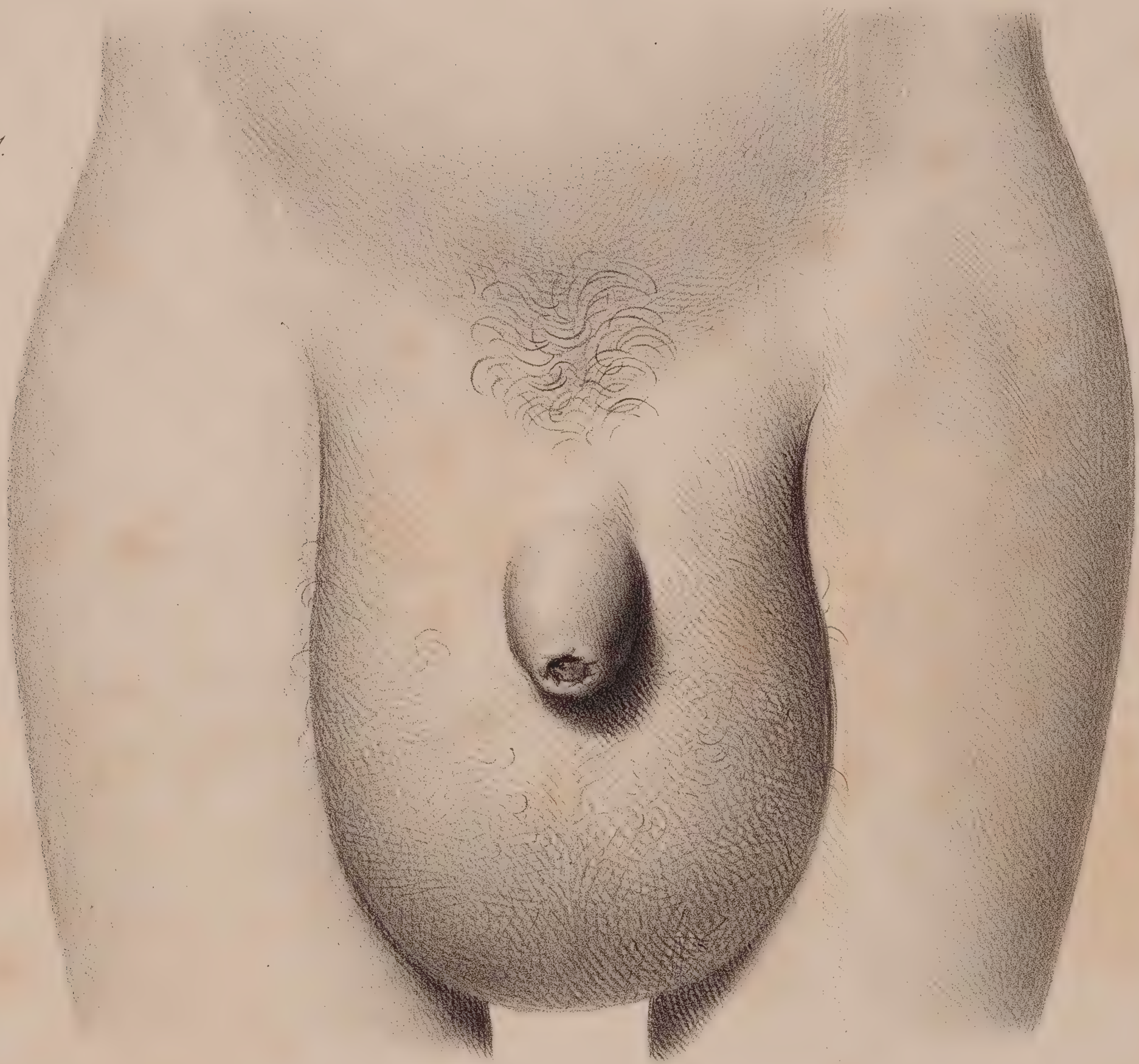

Fig. 2.

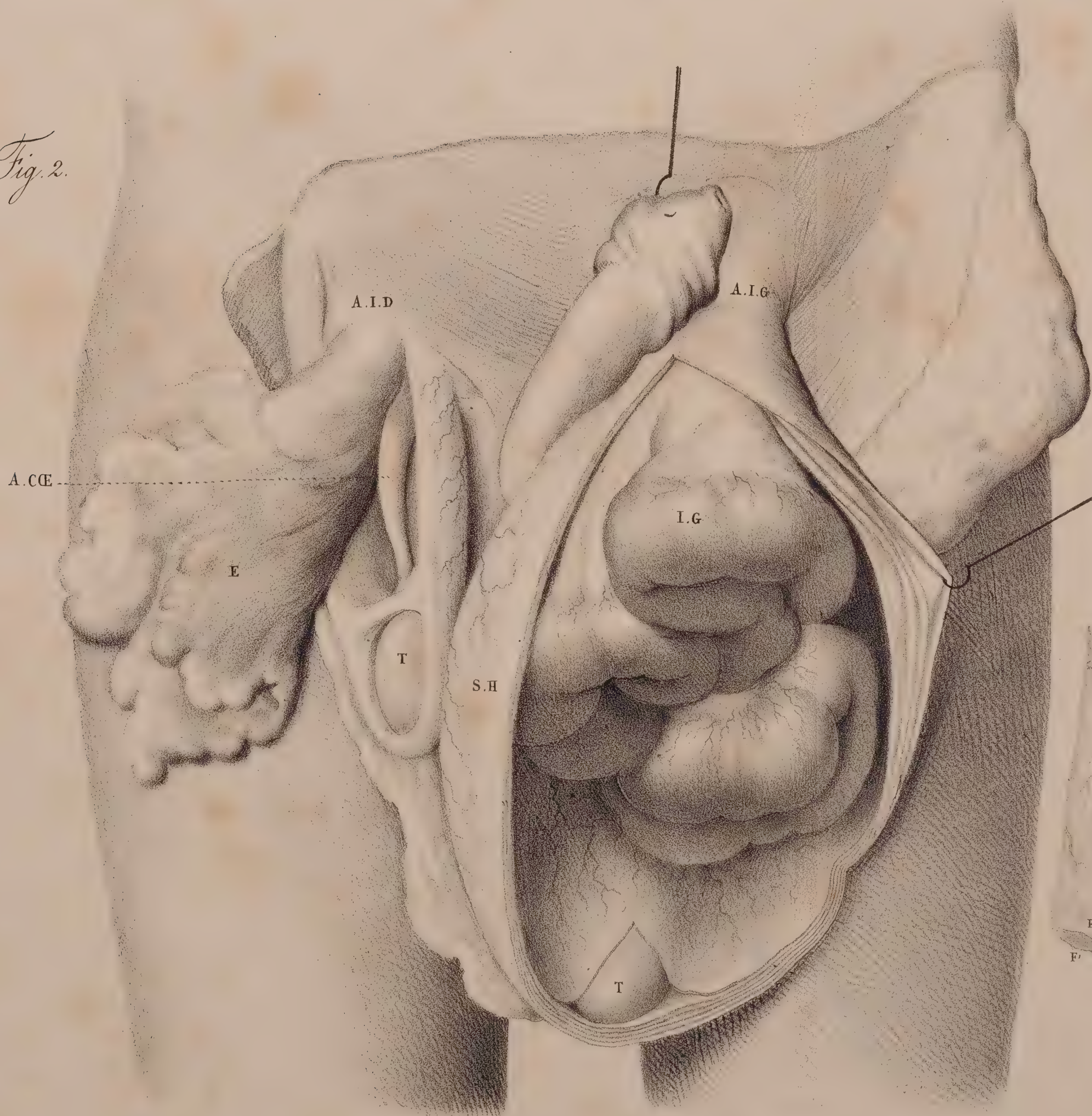

Fig. 3.



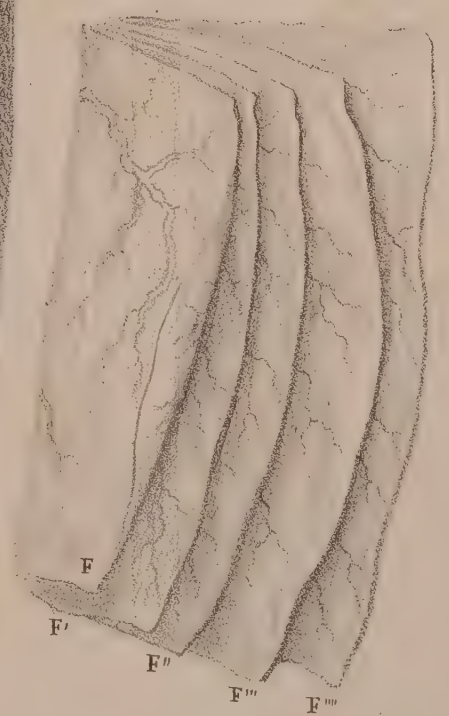

MALADIES DES INTESTINS.

Hernies Ombilicales Congéniales.

31.^e Livraison Pl. 5.



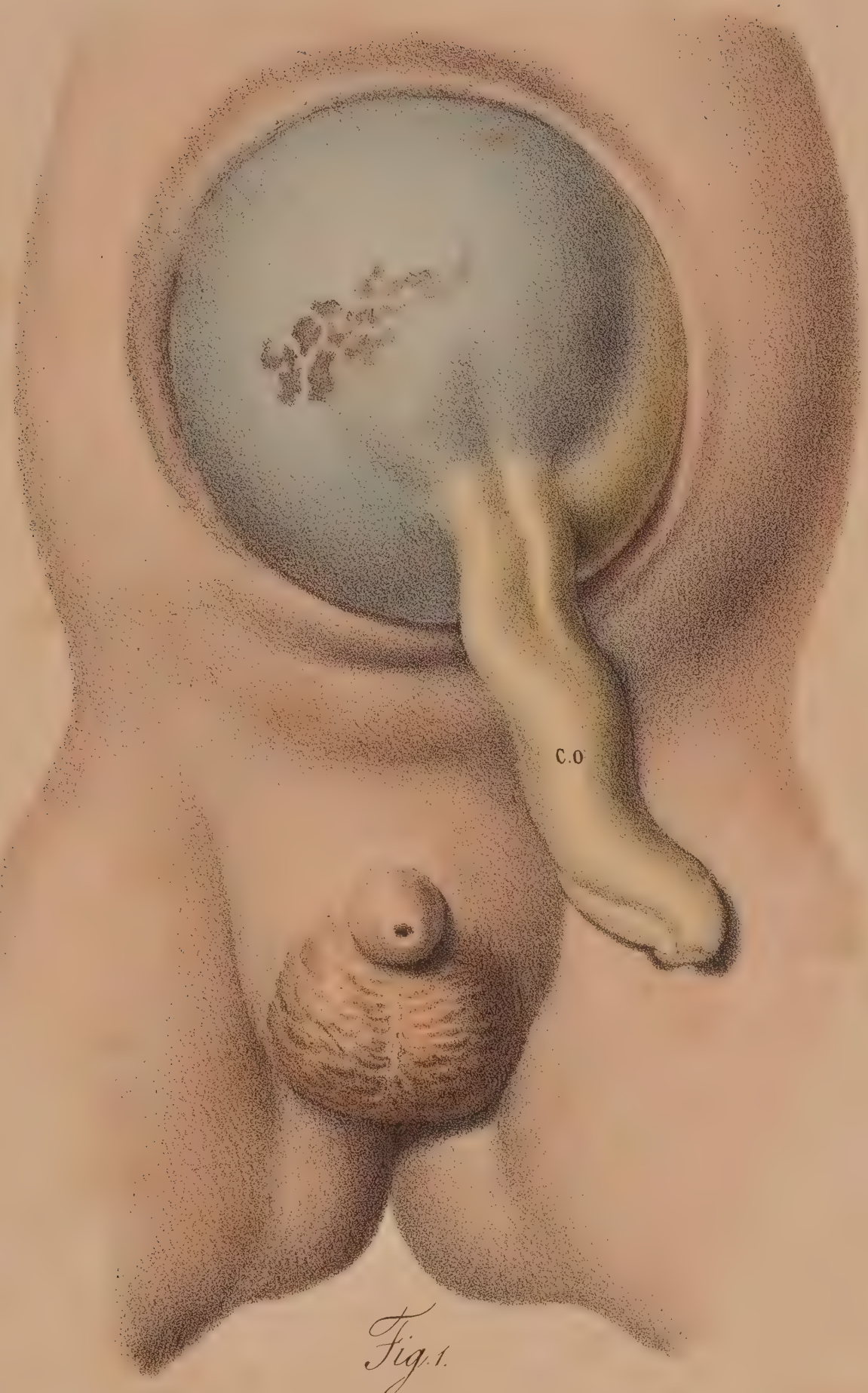

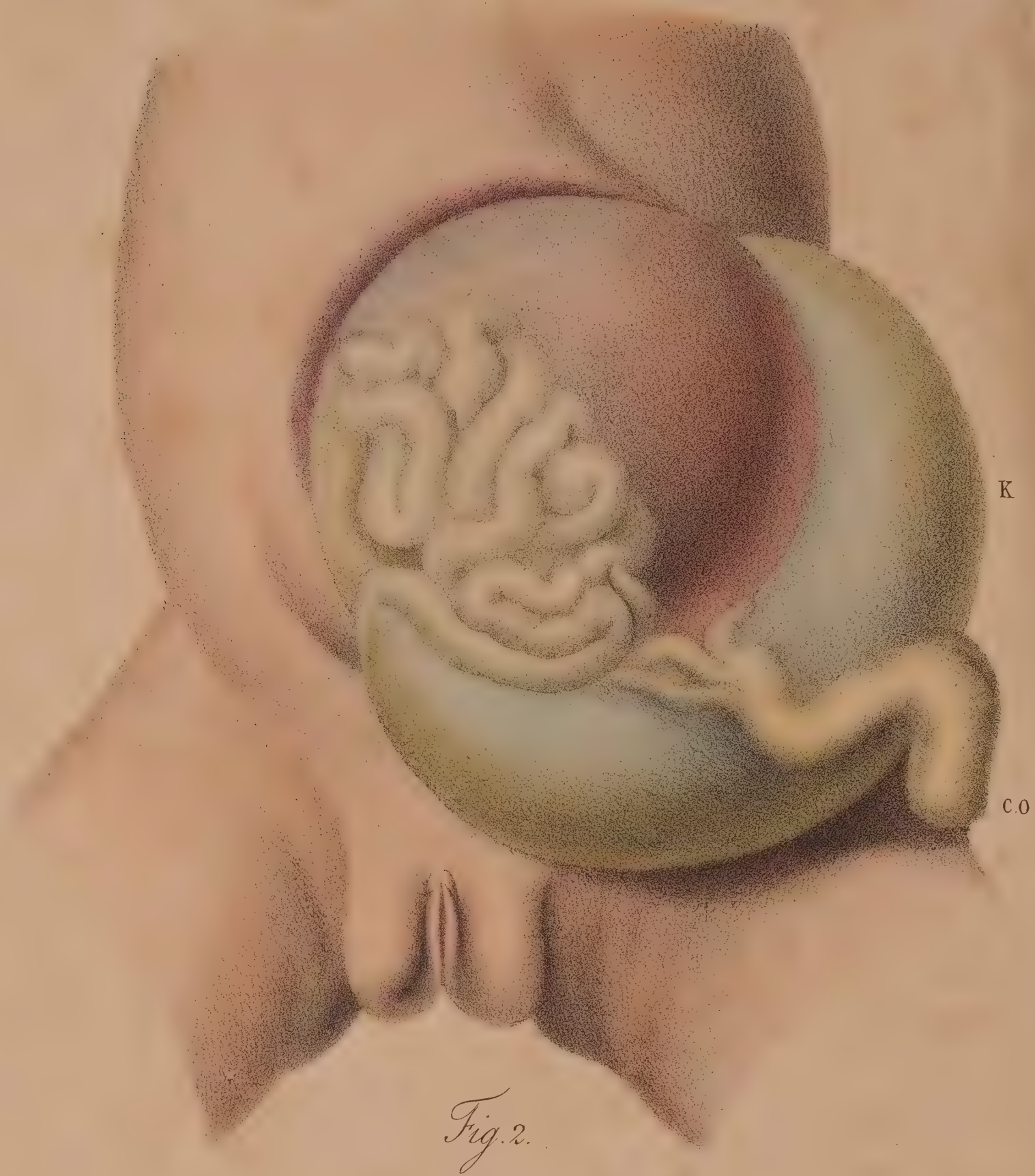

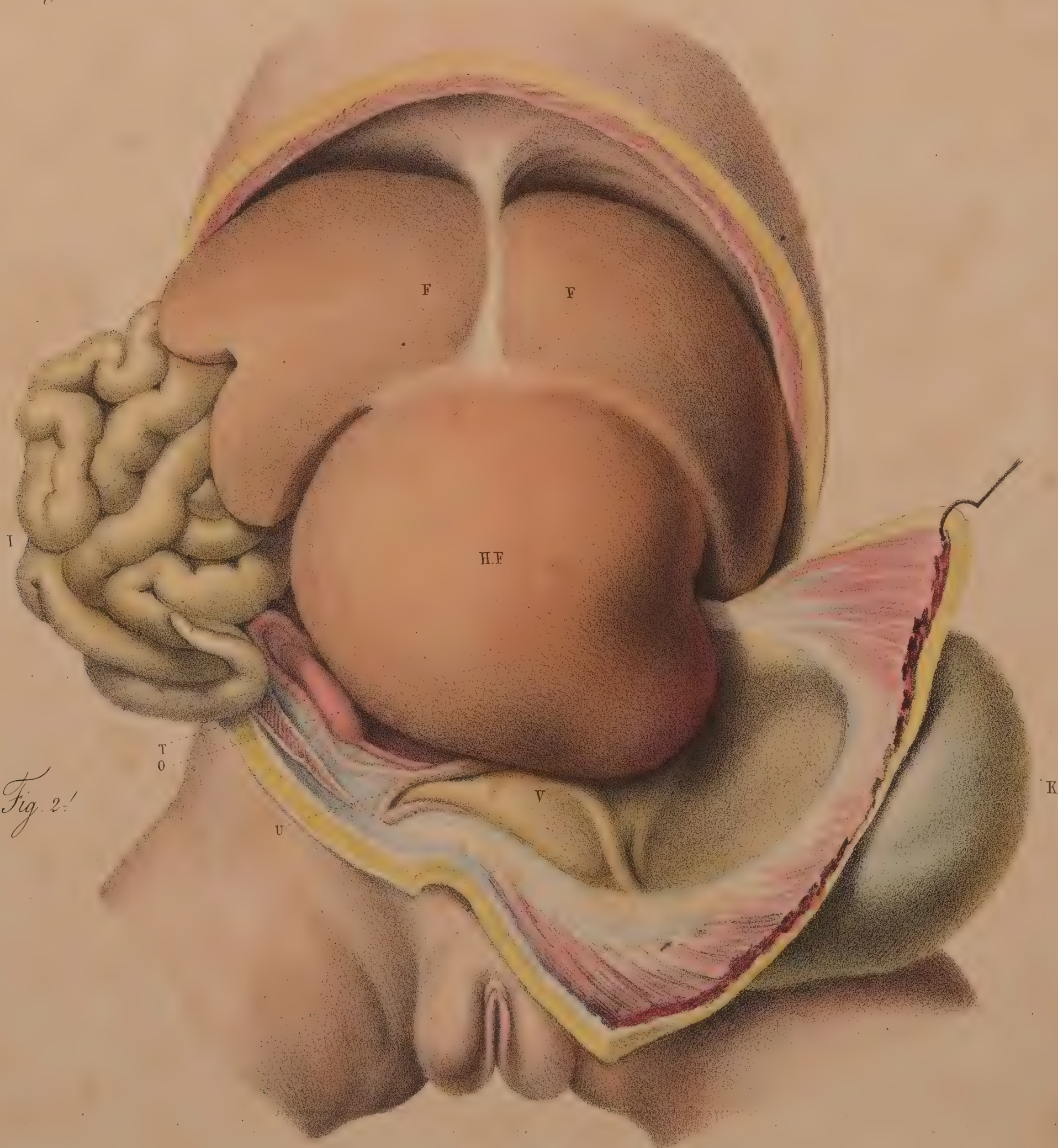

A. Chazal del.

Imp. de Lemercier, Benard & C^{ie}

MALADIES DE L'INTESTIN GRÉLE

Invagination.







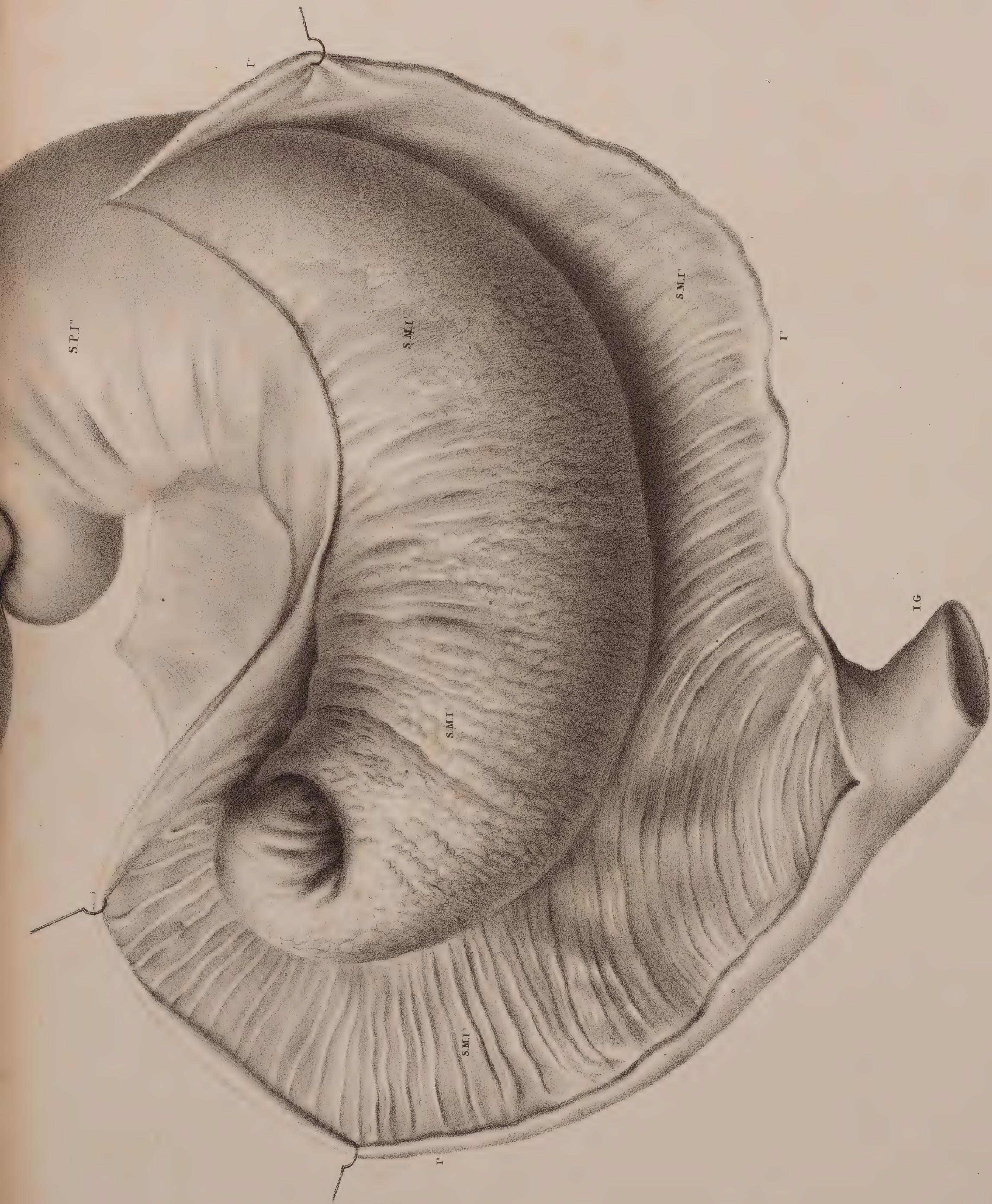

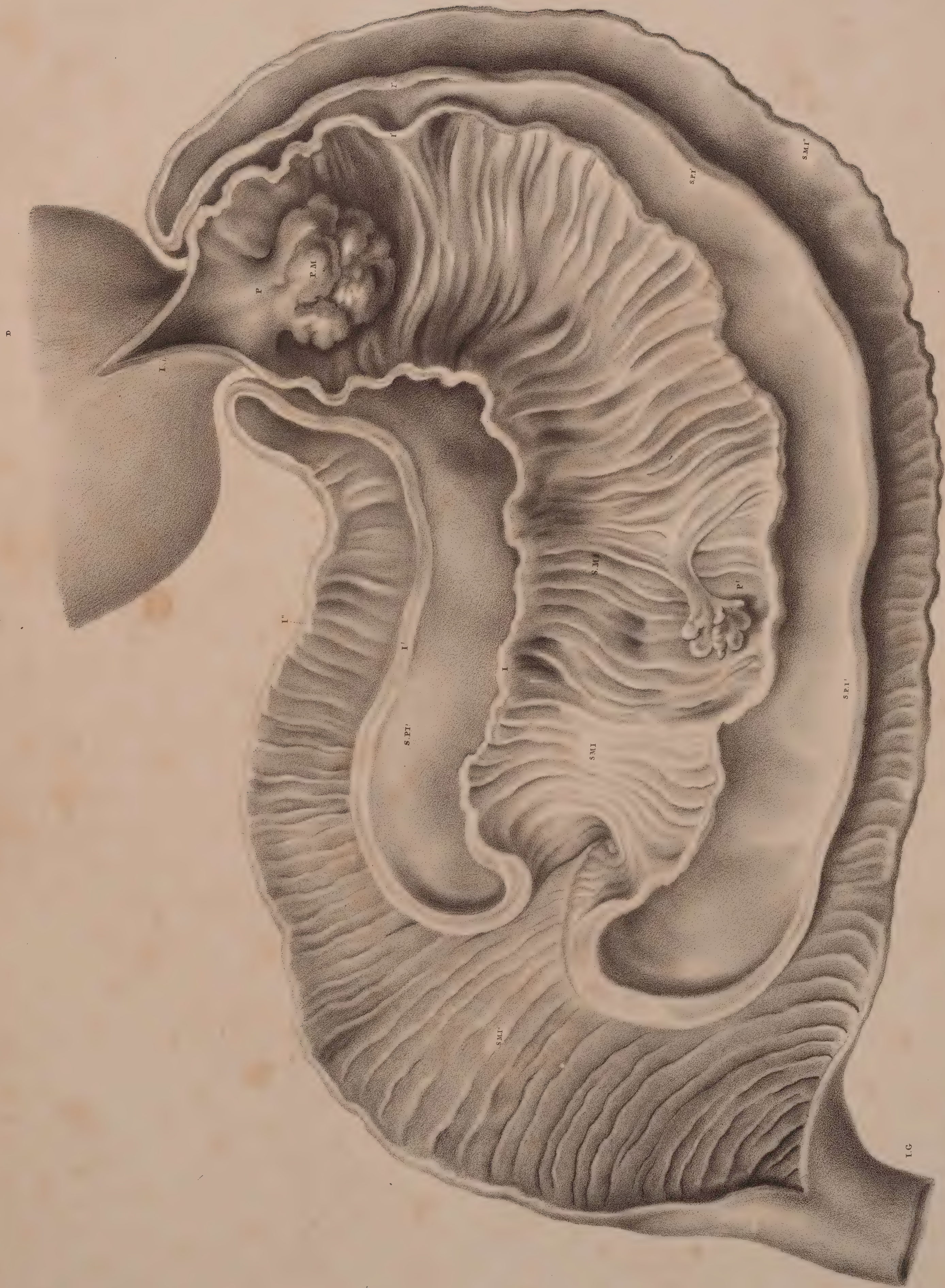

MALADIES DES INTESTINS
Rétrécissement: Corps étrangers.



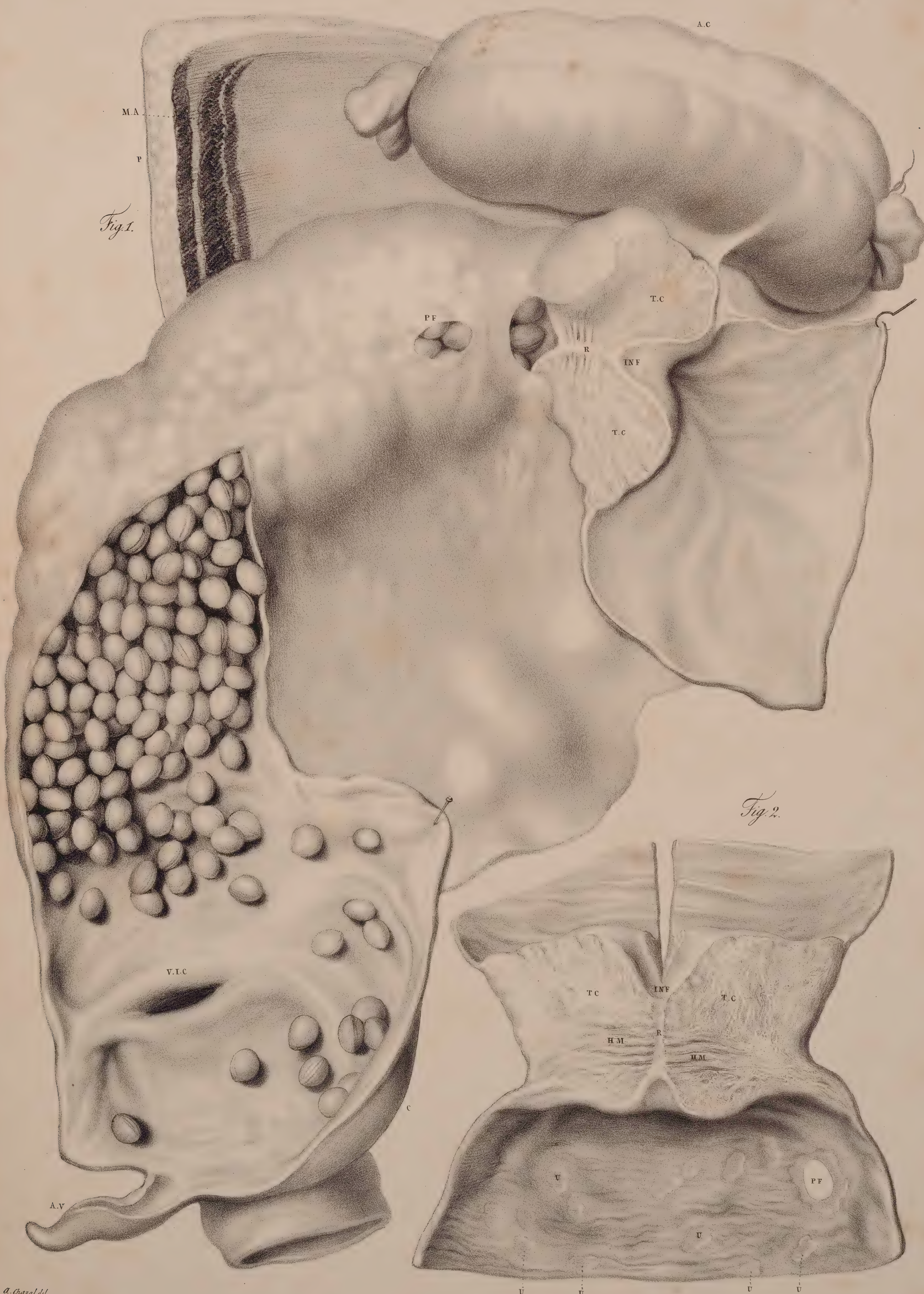

MALADIES DES INTESTINS.

30.^e Livraison Pl. 3.

1.^o Entérite folliculeuse . 2.^o Cicatrices.



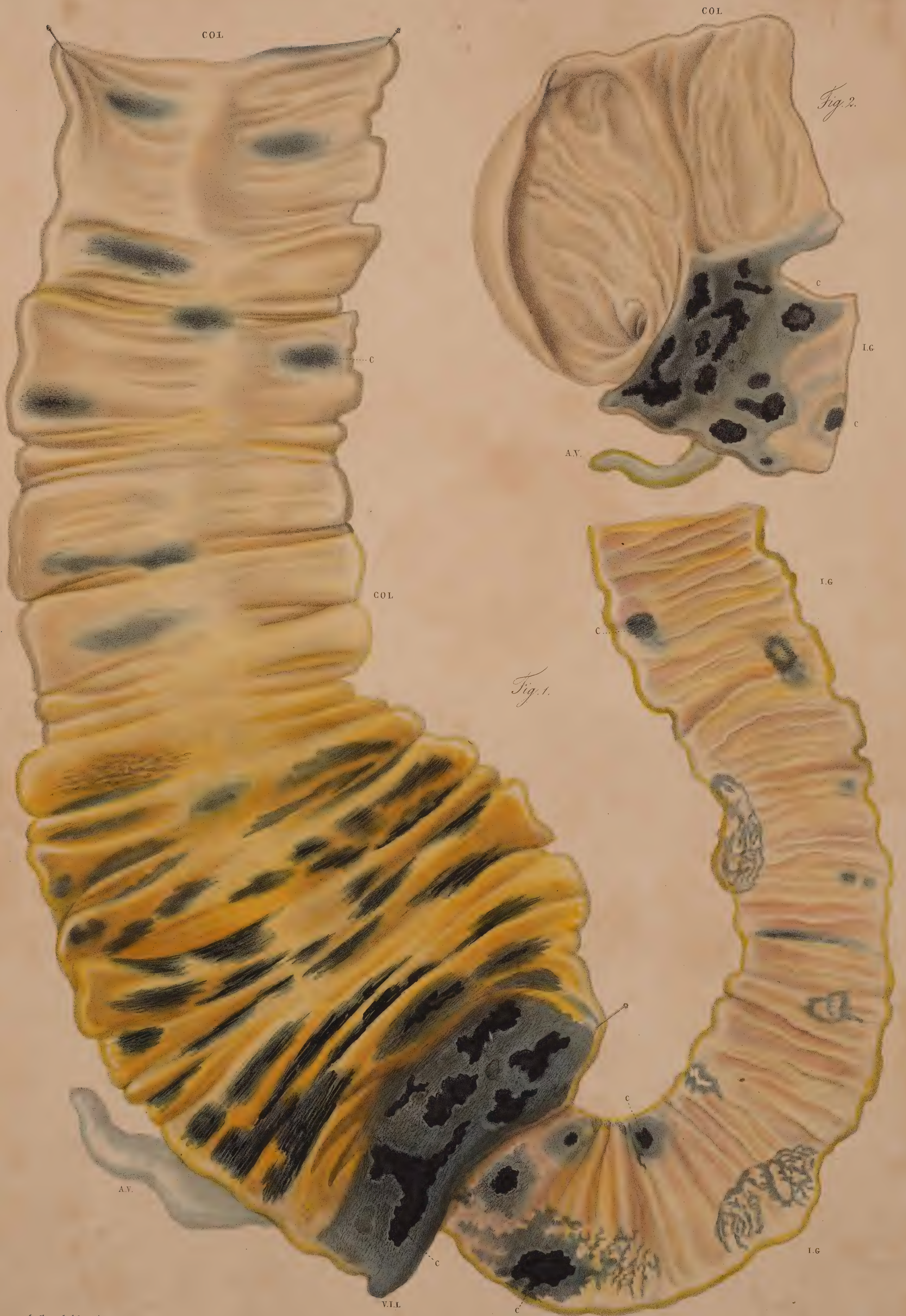

A. Charcot del.

Lith. de Lemerai, Benard et C^{ie}



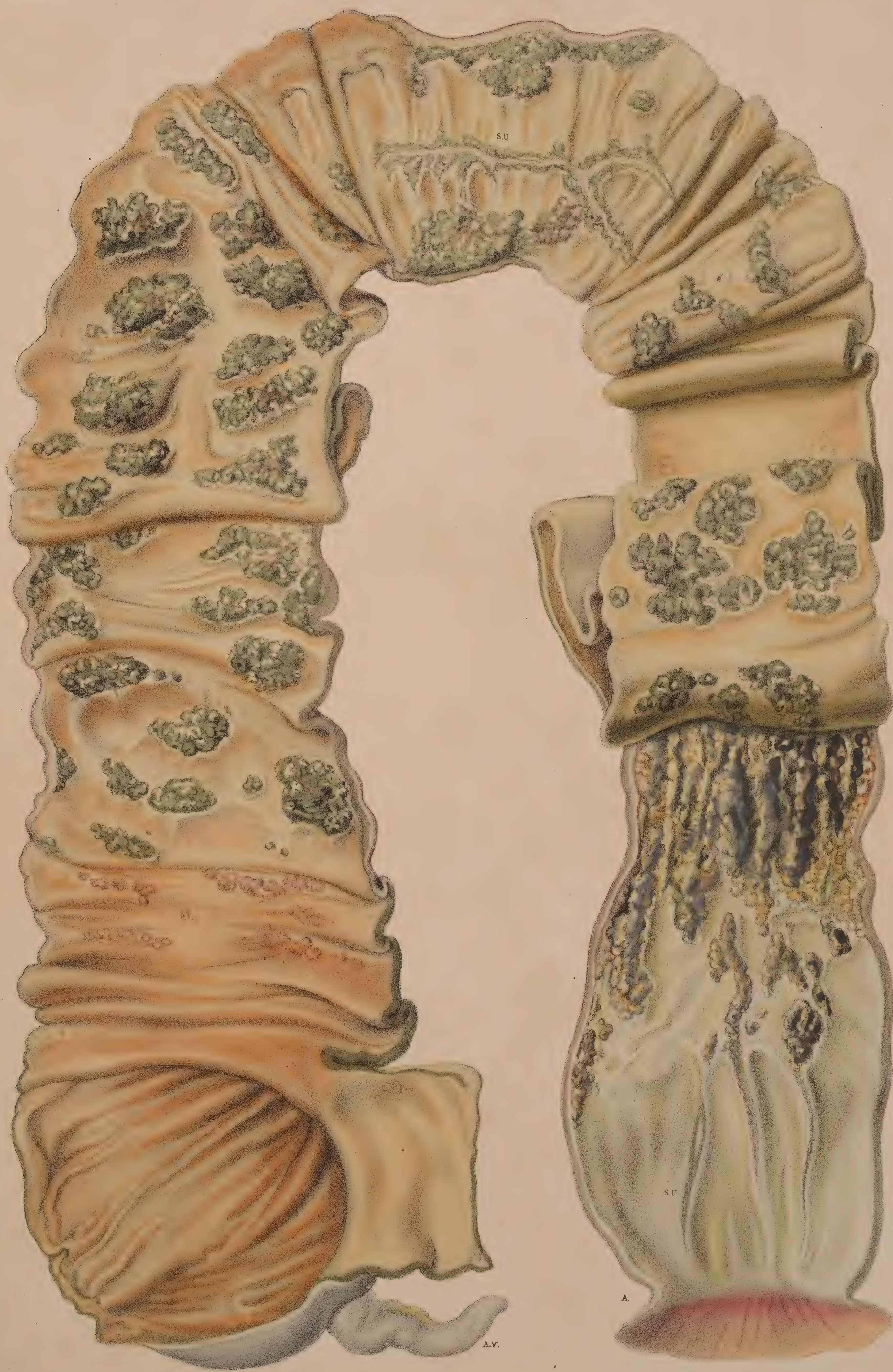

MALADIES DES INTESTINS

38^e Livraison Pl. 2.

Entérite folliculeuse.

Fig. 1.



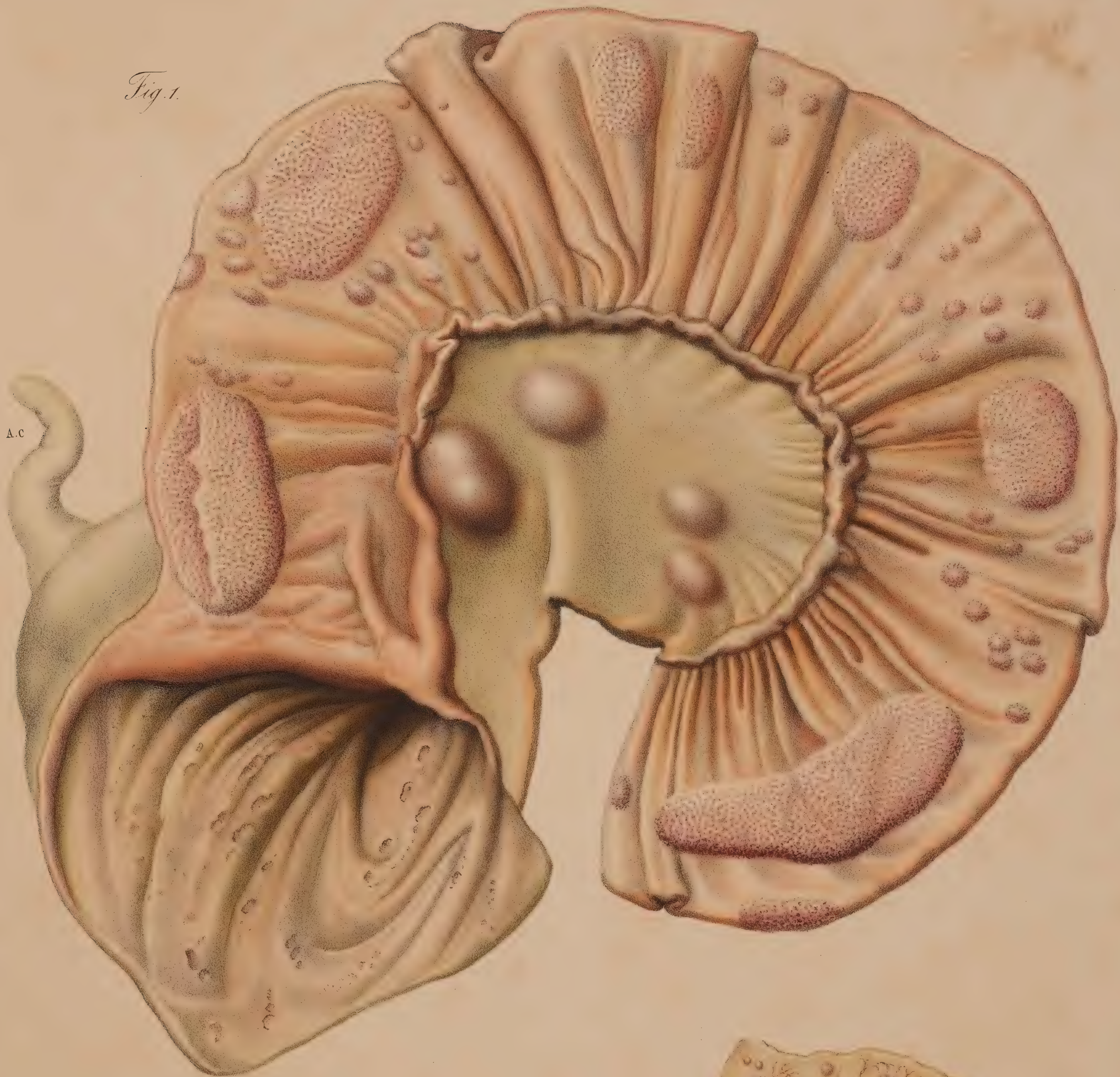

Fig. 2.



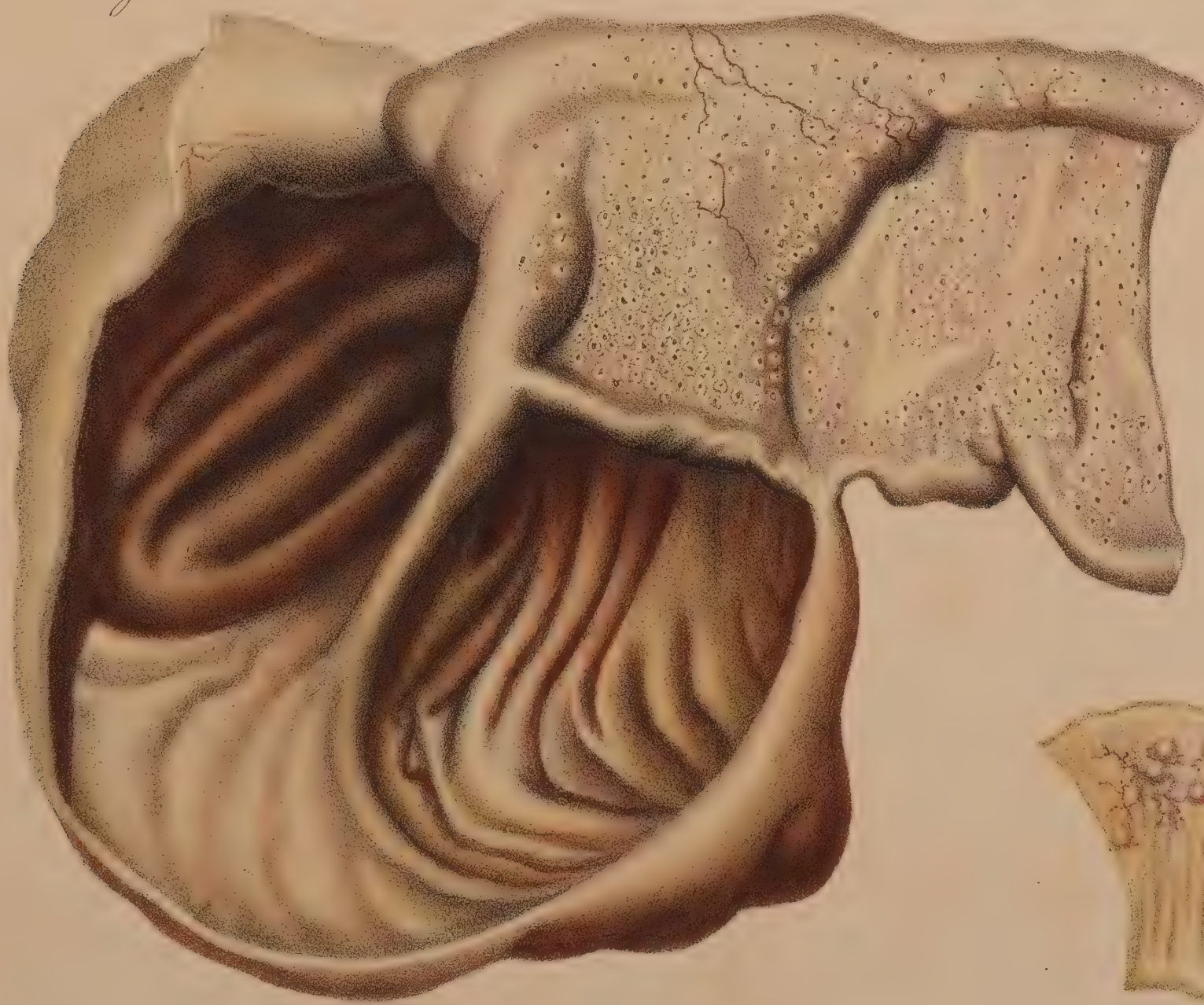

Fig. 3.



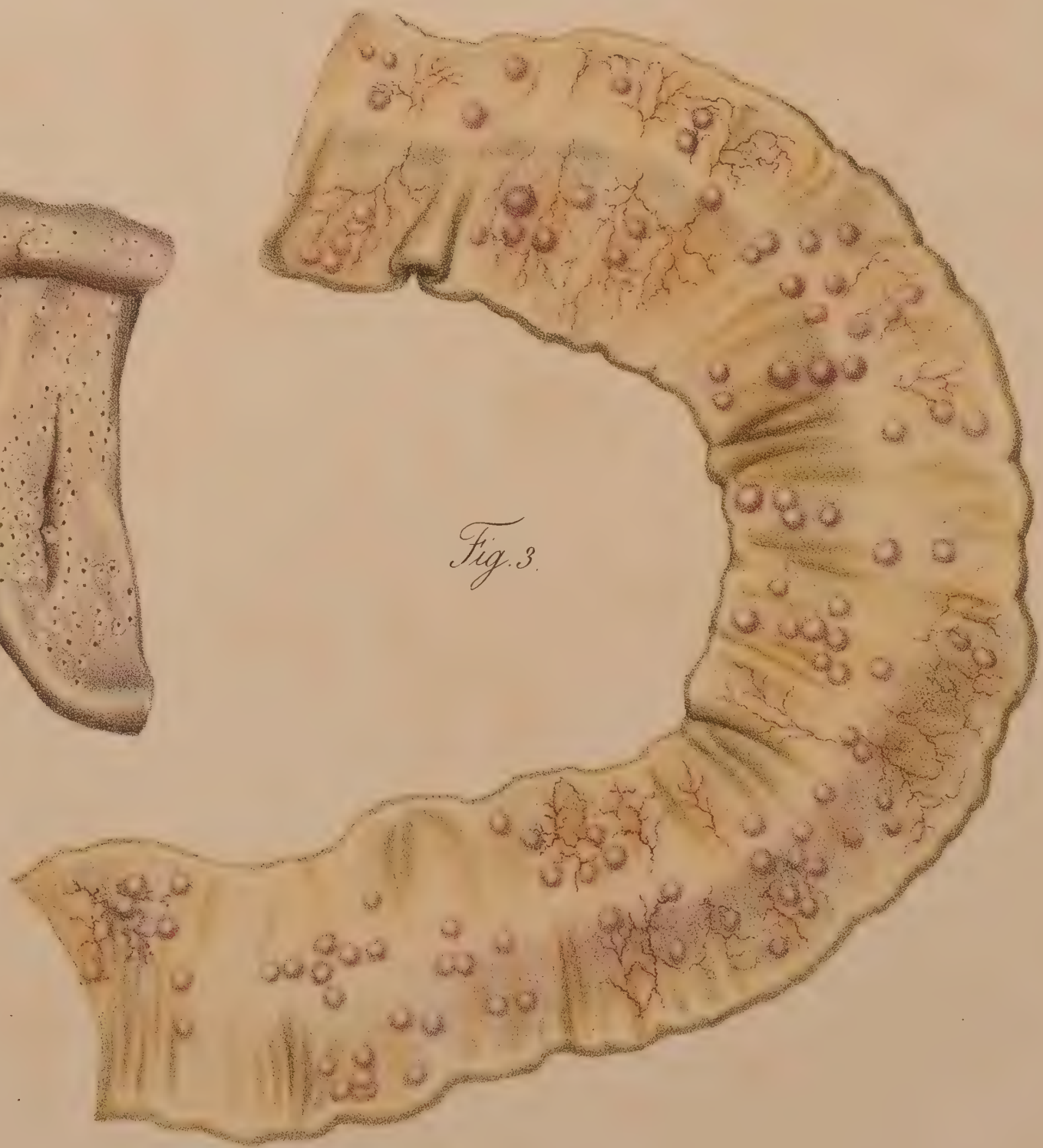

A. Charcot del.

Imp. Lemercier, Benard et C.

MALADIES DES INTESTINS

38.^e Livraison Pl. 5.

Entérites pseudo-membraneuses.



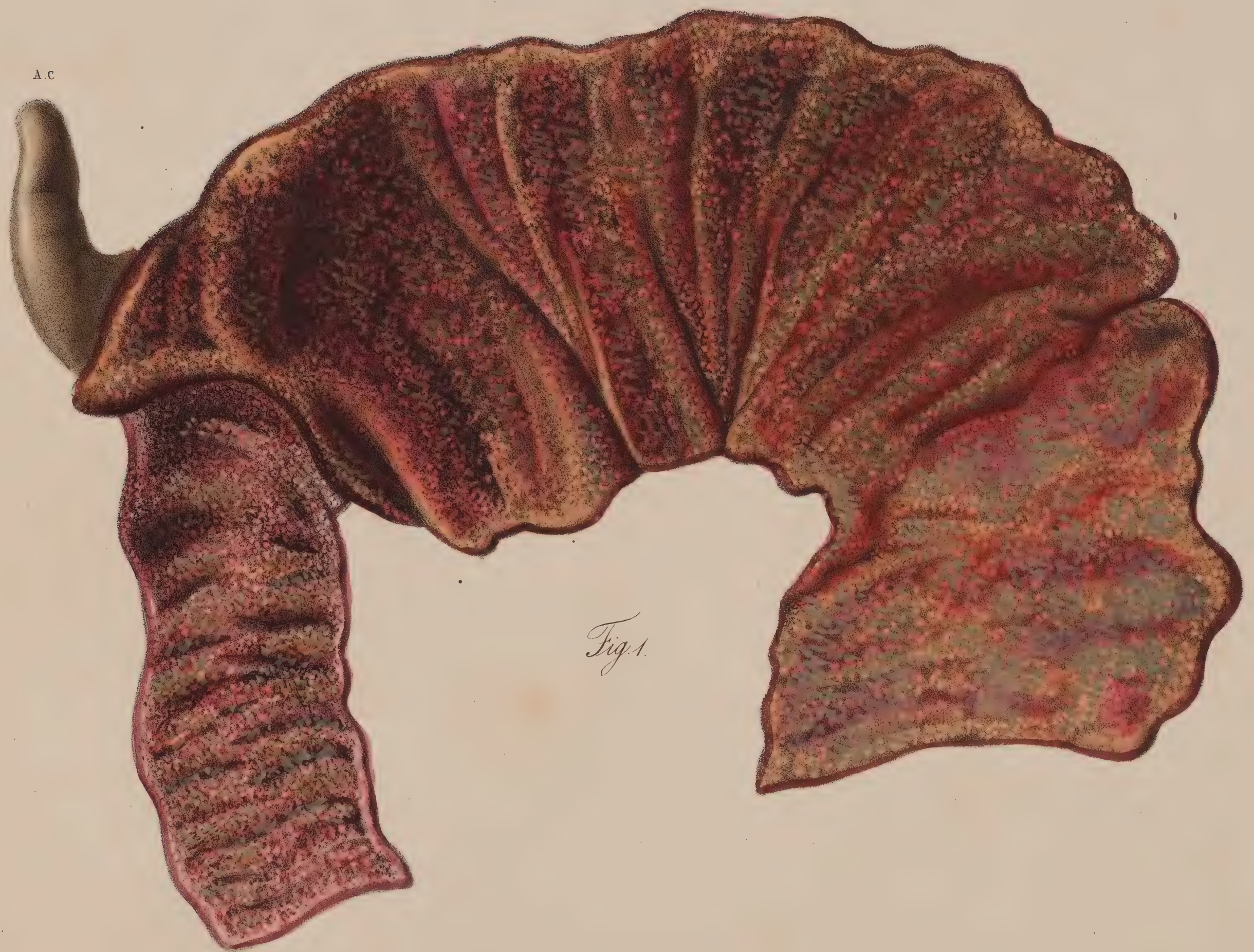

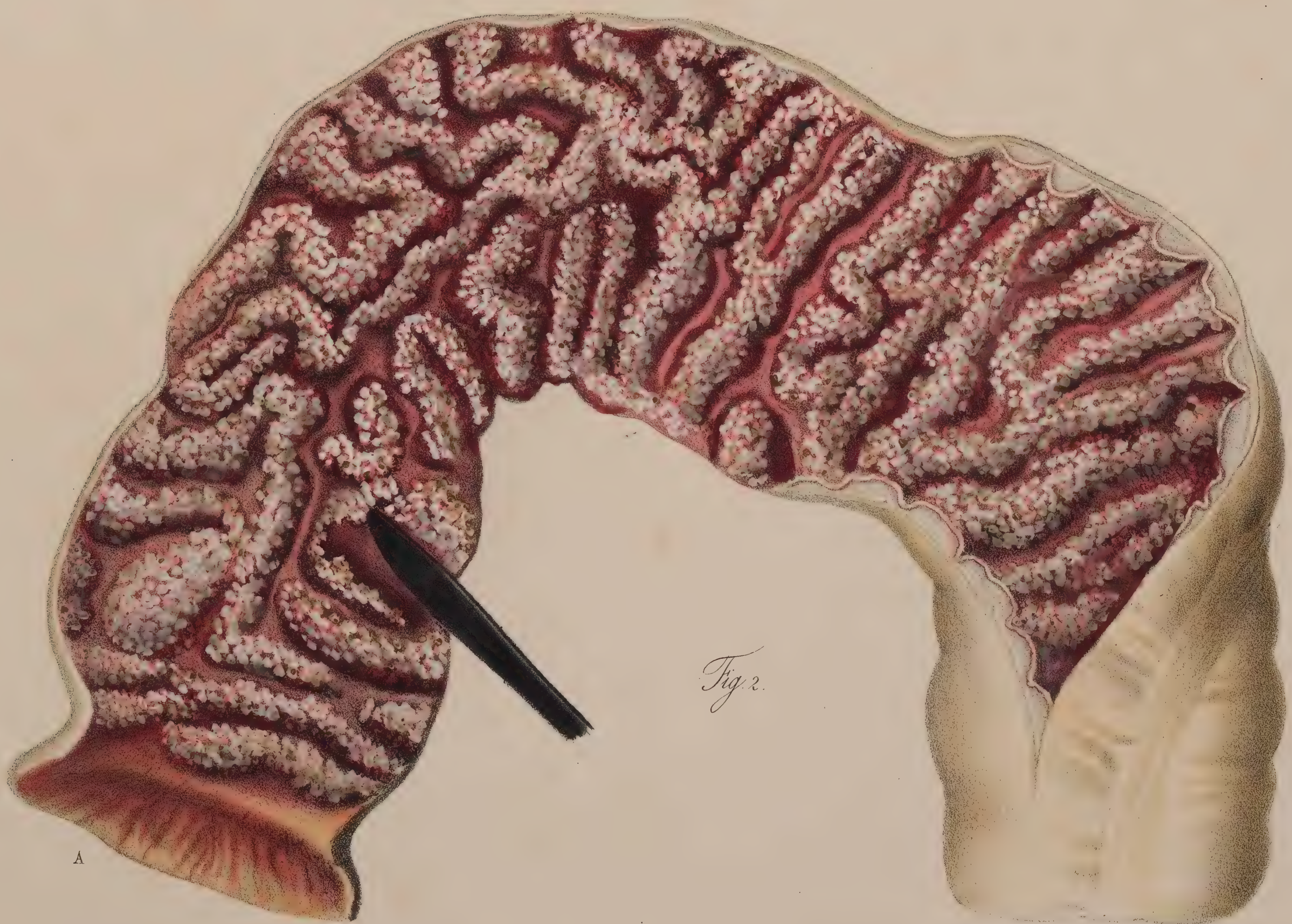

A. Charcot del.

Imp. Lemerier, Benard et C.

MALADIES DES INTESTINS.

38^e Livraison Pl. 4.



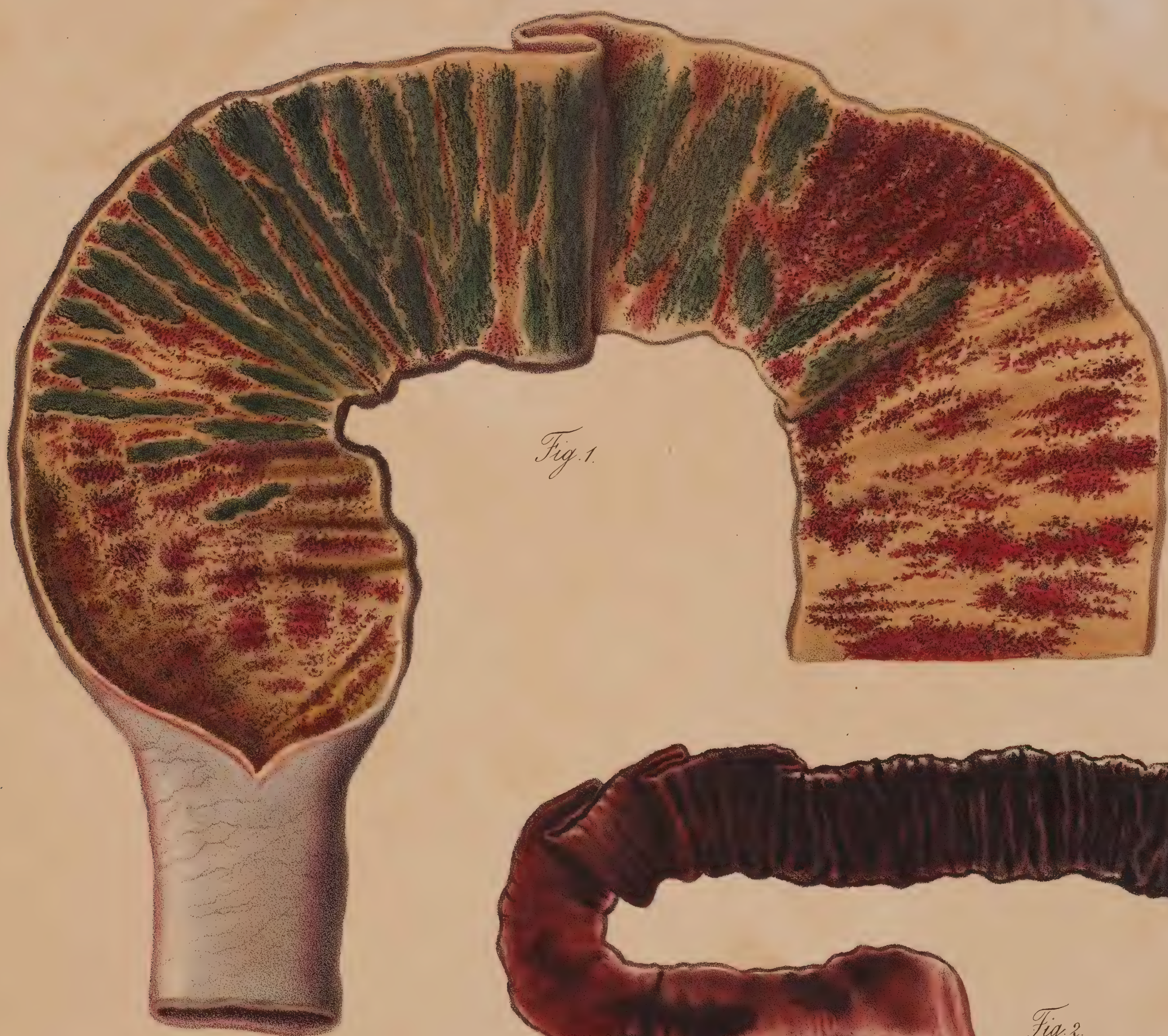

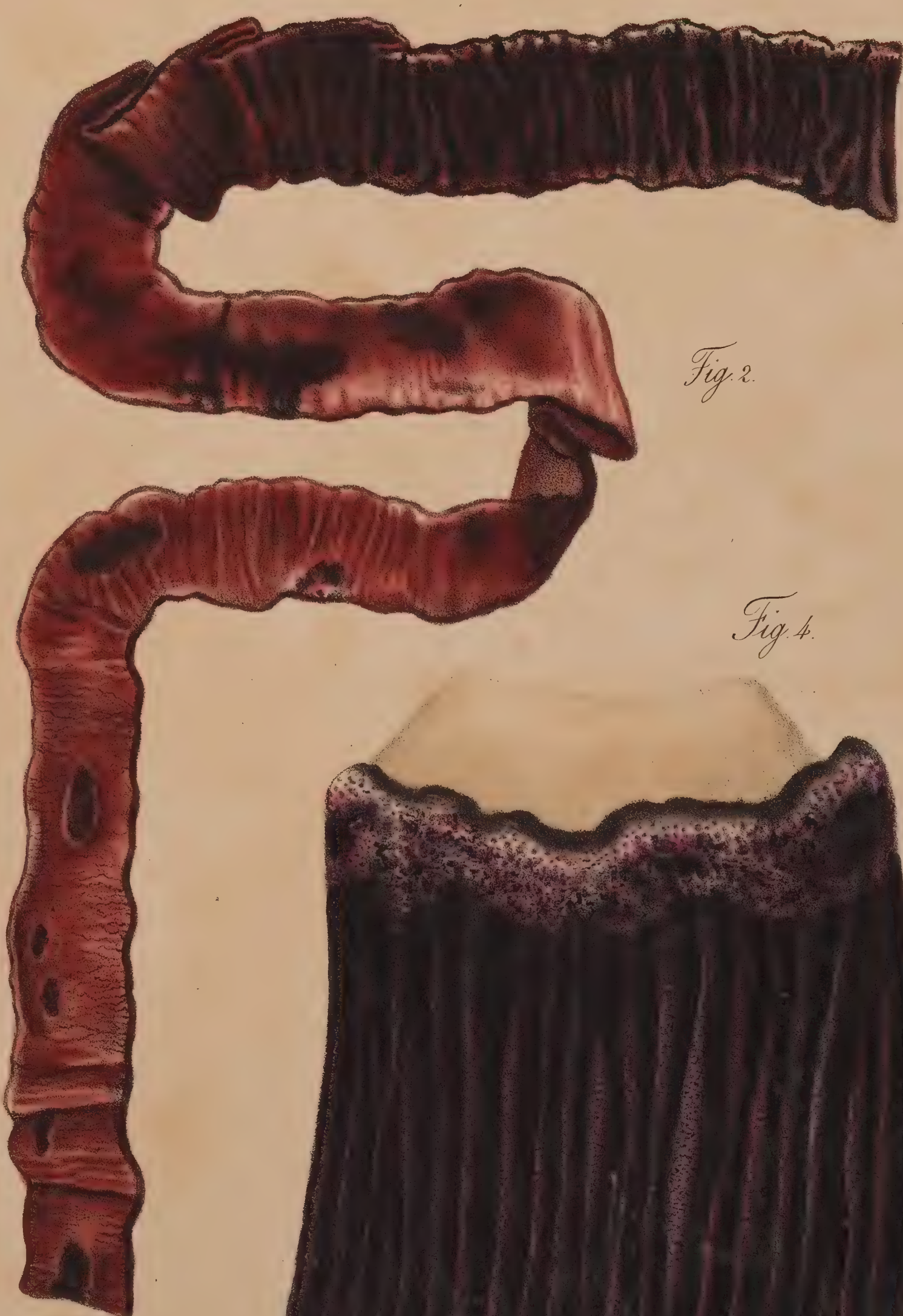

MALADIES DES INTESTINS

40^e livraison Pl. 5.

Dysenterie.



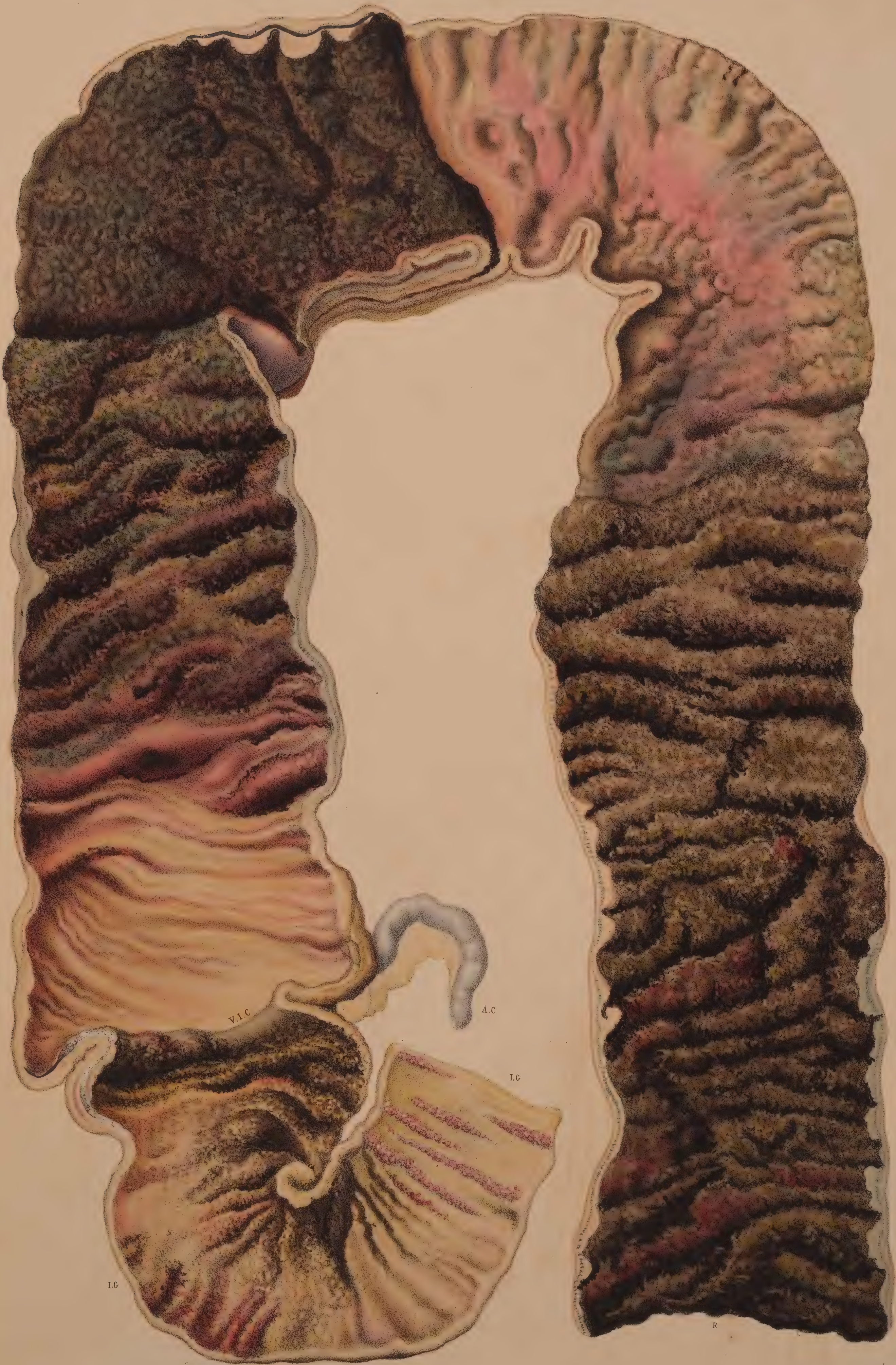

A. Charal del.

Imp. Lameris, Bonard et C.

MALADIES DES INTESTINS.

(Rectum)

25^e Livraison, Pl. 3.

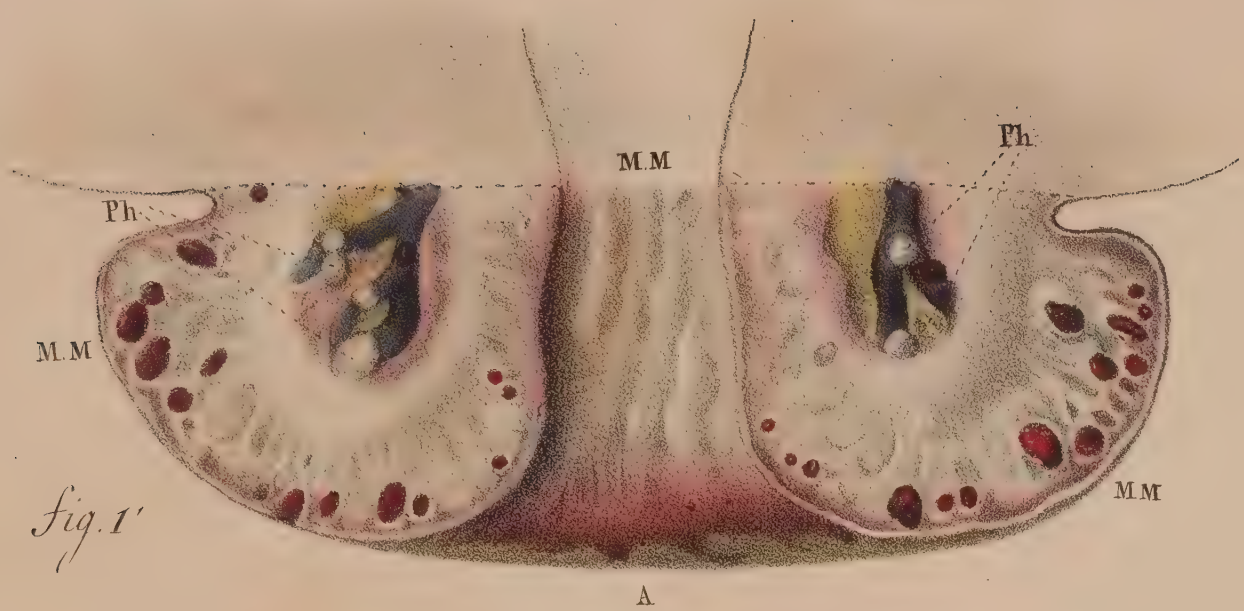

fig. 2.



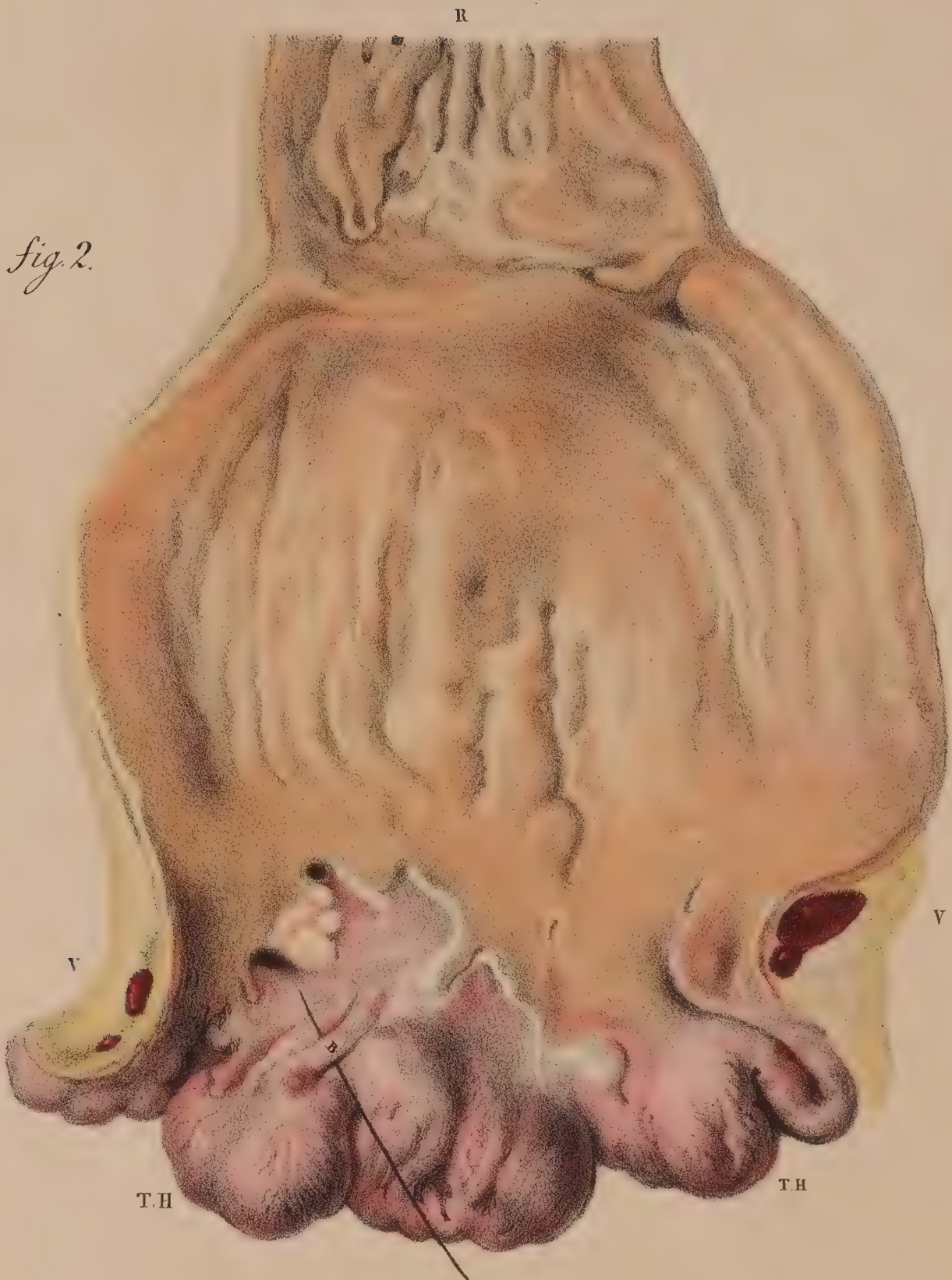

Fig. 1.



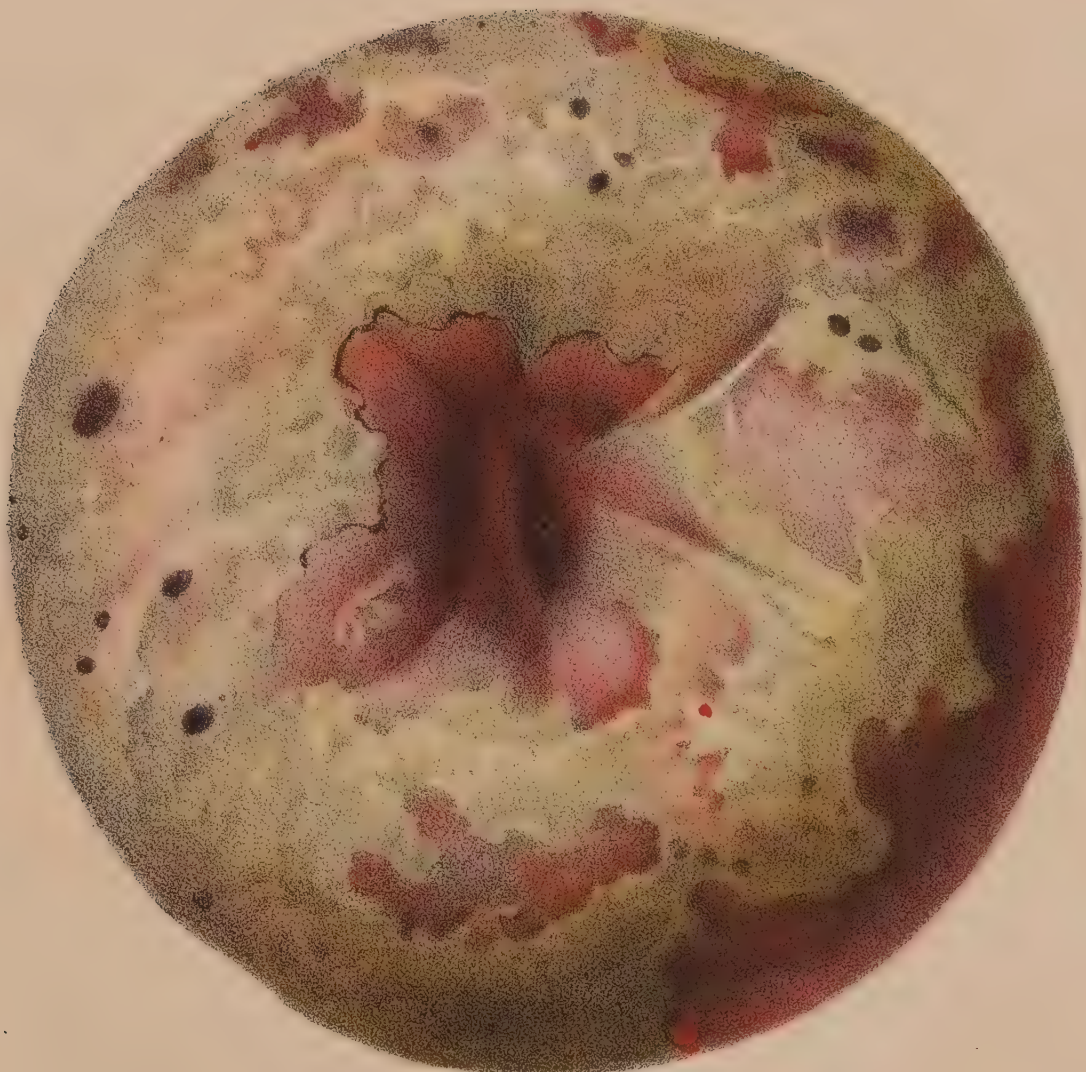

fig. 2'

Fig. 3.



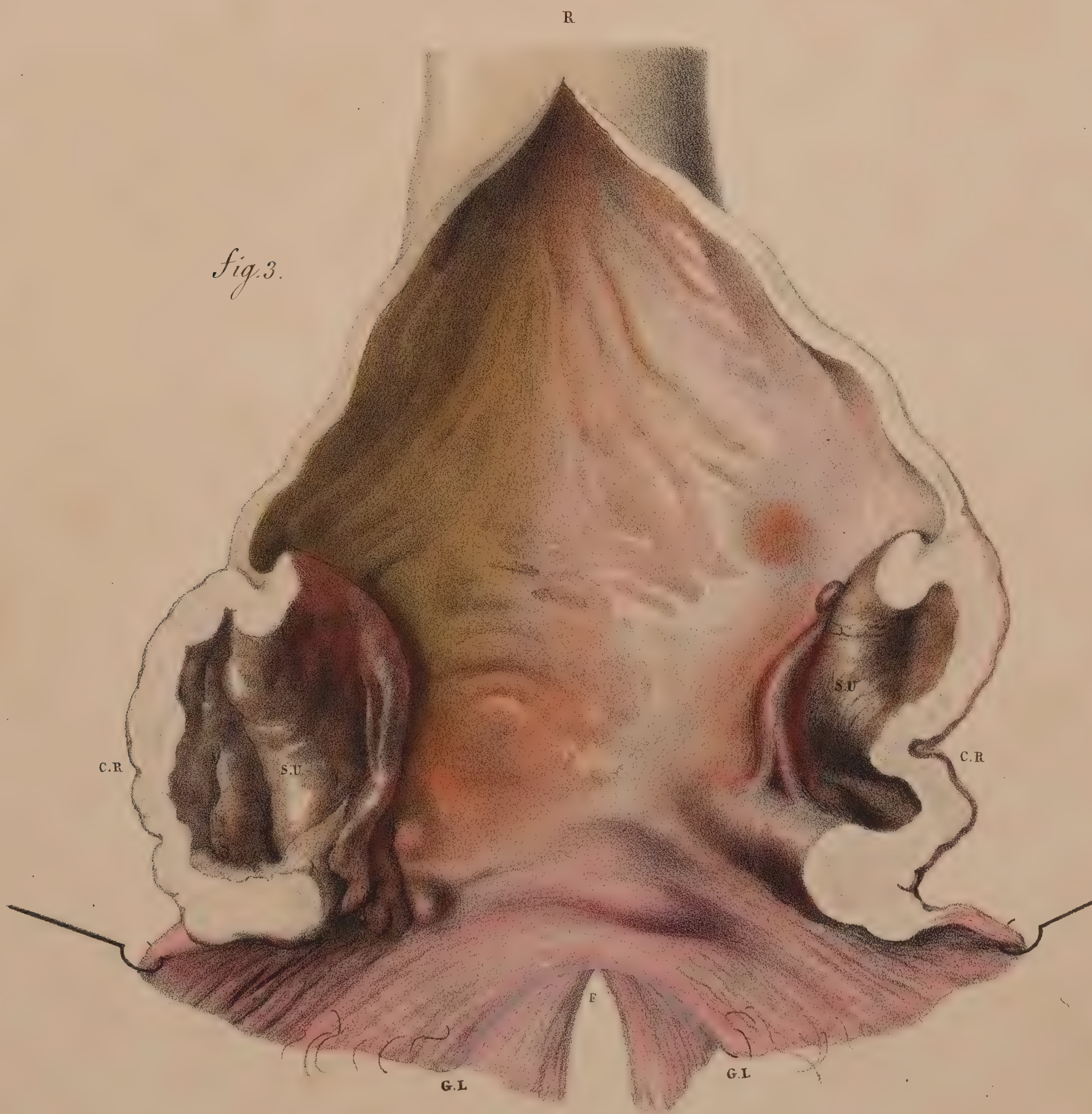

MALADIES DU RECTUM.

Inflammation chronique. Cancer du rectum.

33^e Livraison Pl. 1^{re}



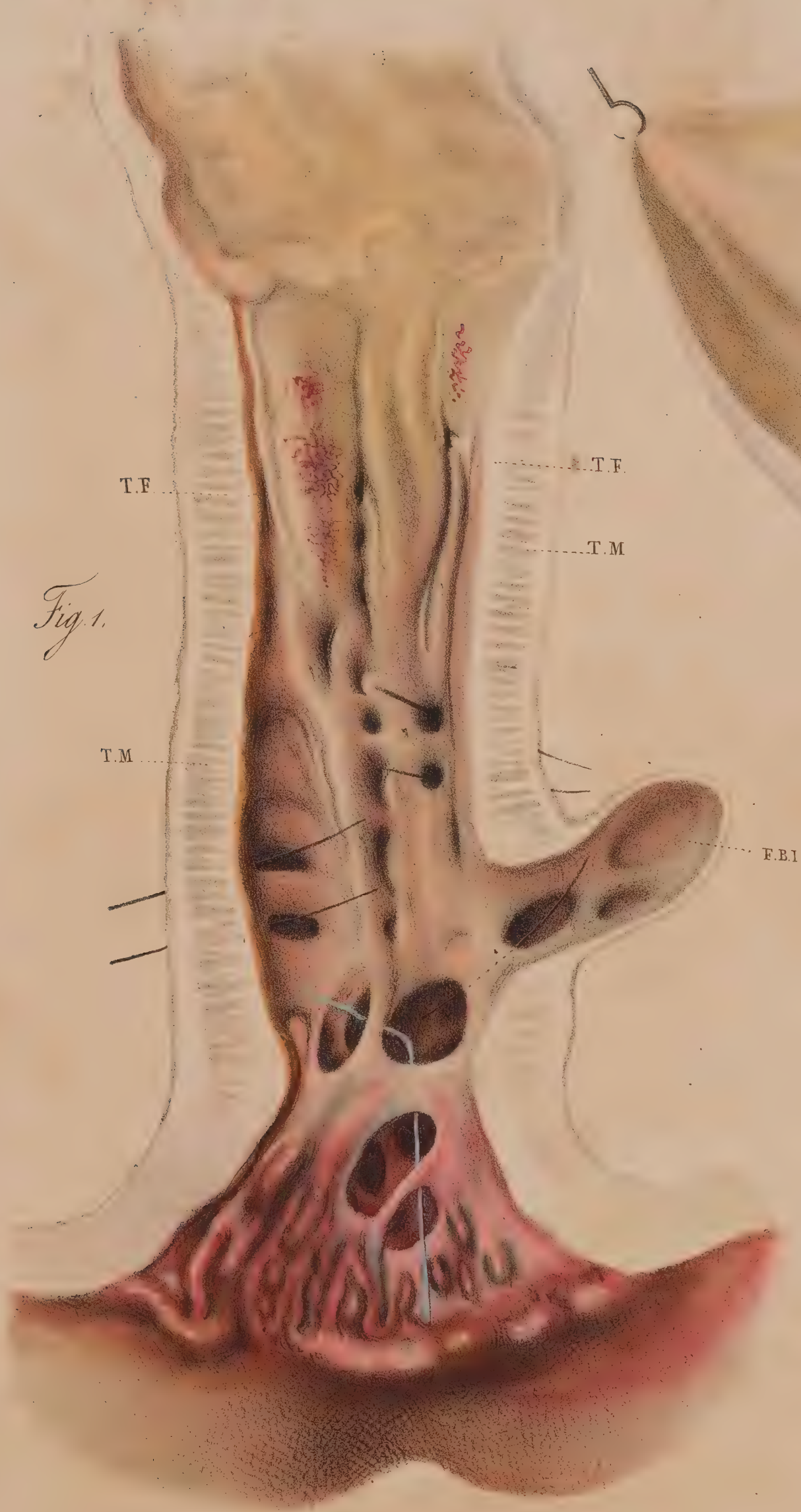

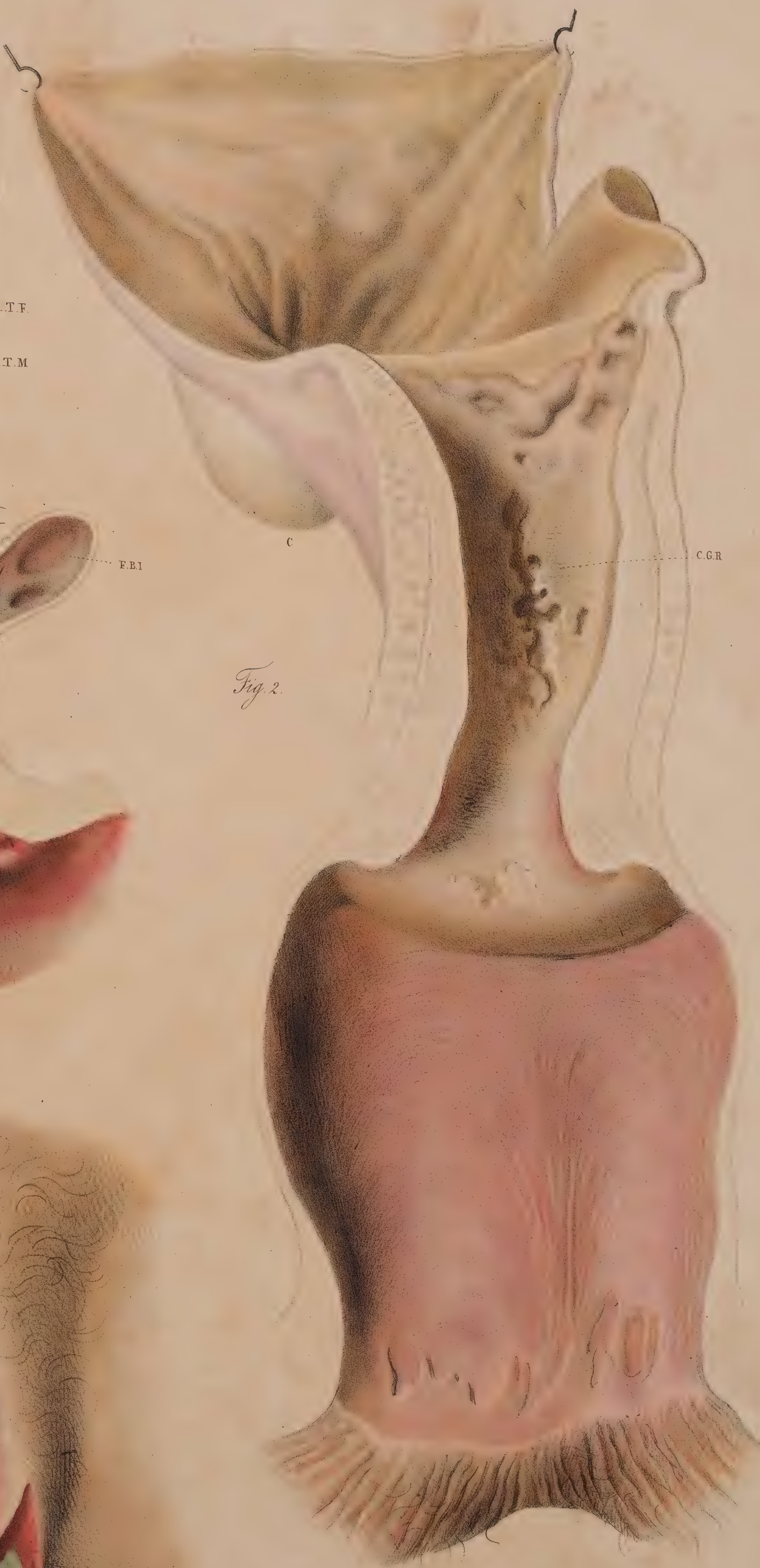

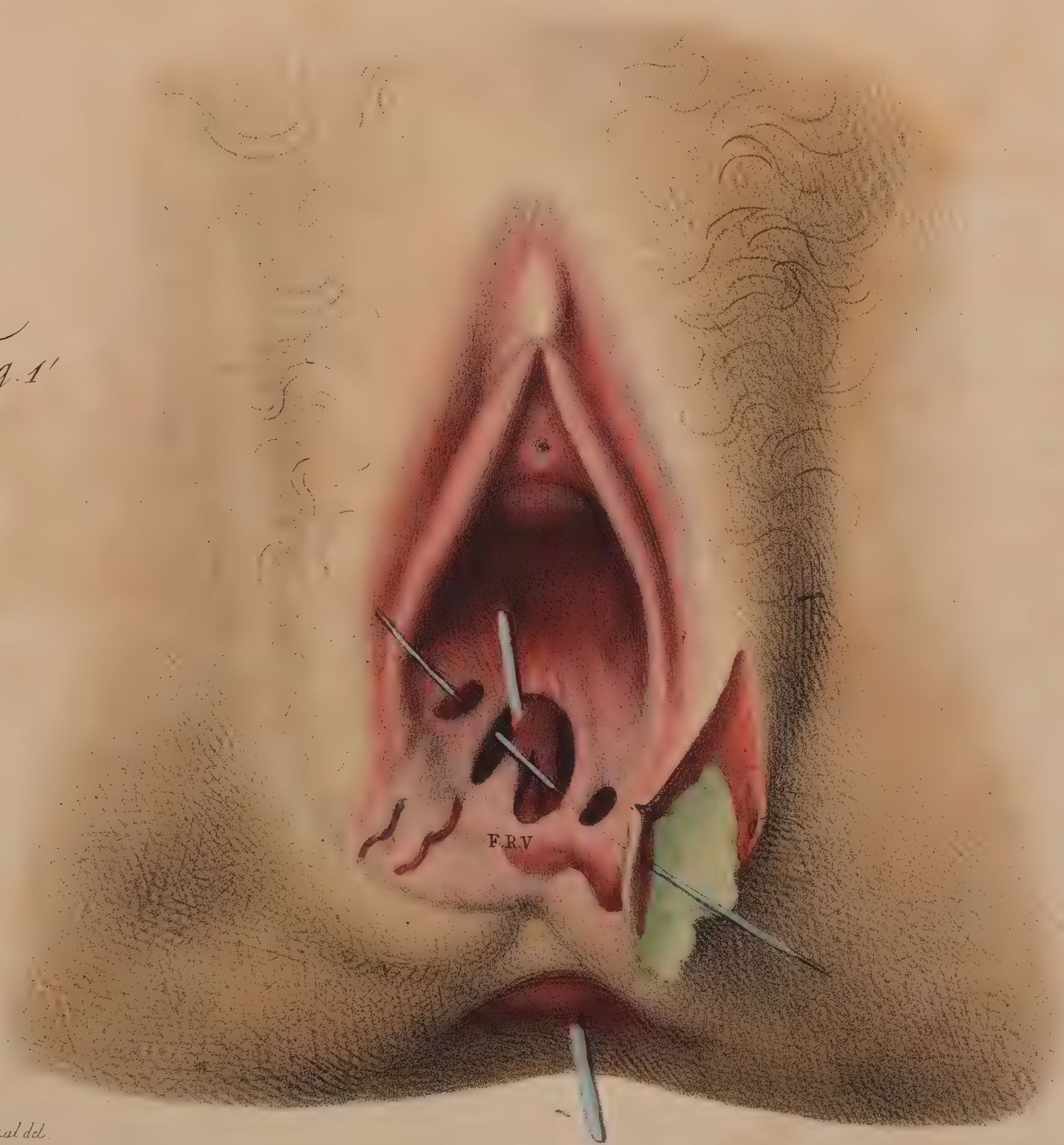

A. Charcot del.

Imp. de Lemerle, Benard et Co

MALADIES DE LA RATE

31. Livraison Pl. 4.

1.° Foyers Sanguins. — 2.° Tubercules.



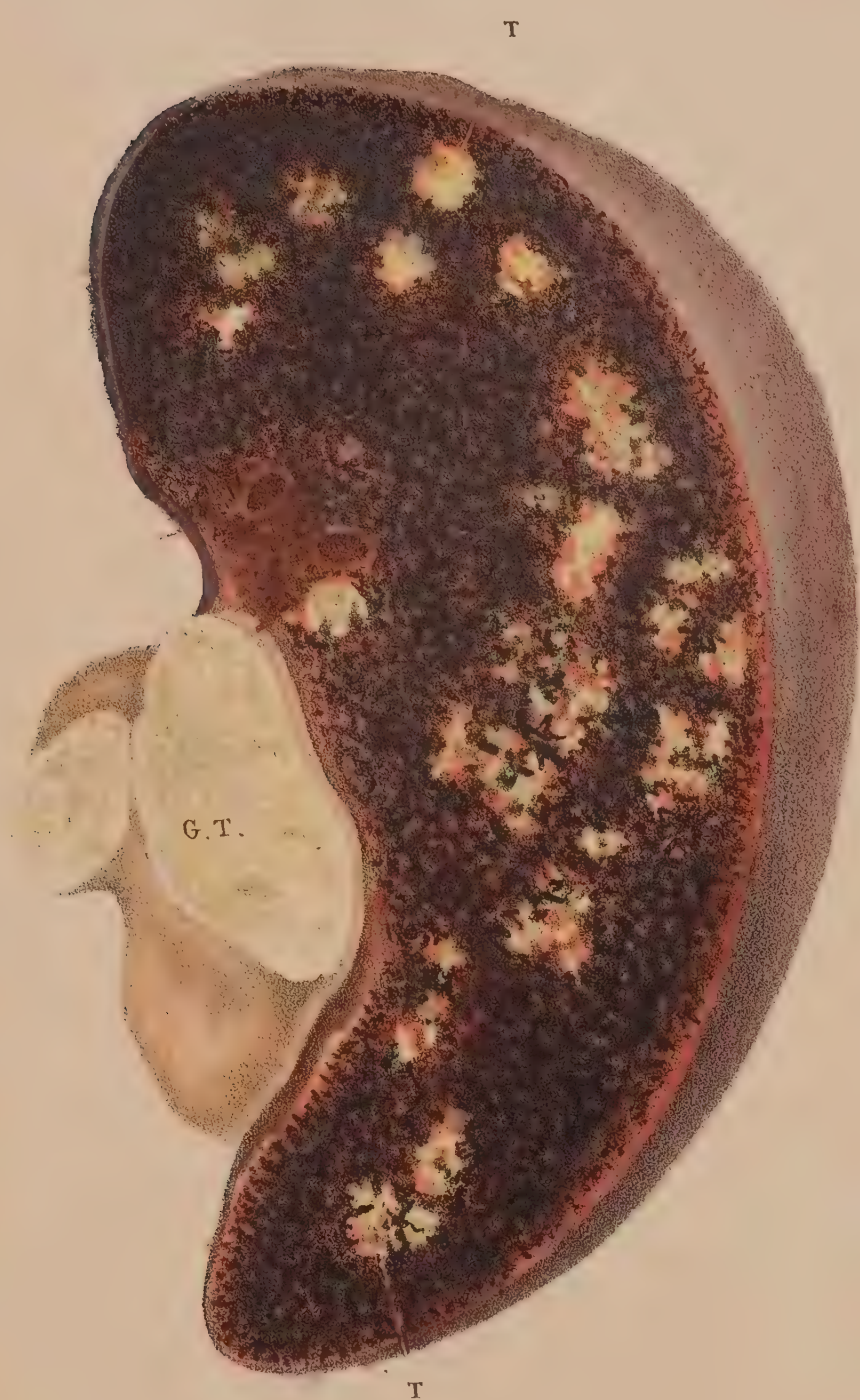

Fig. 3.



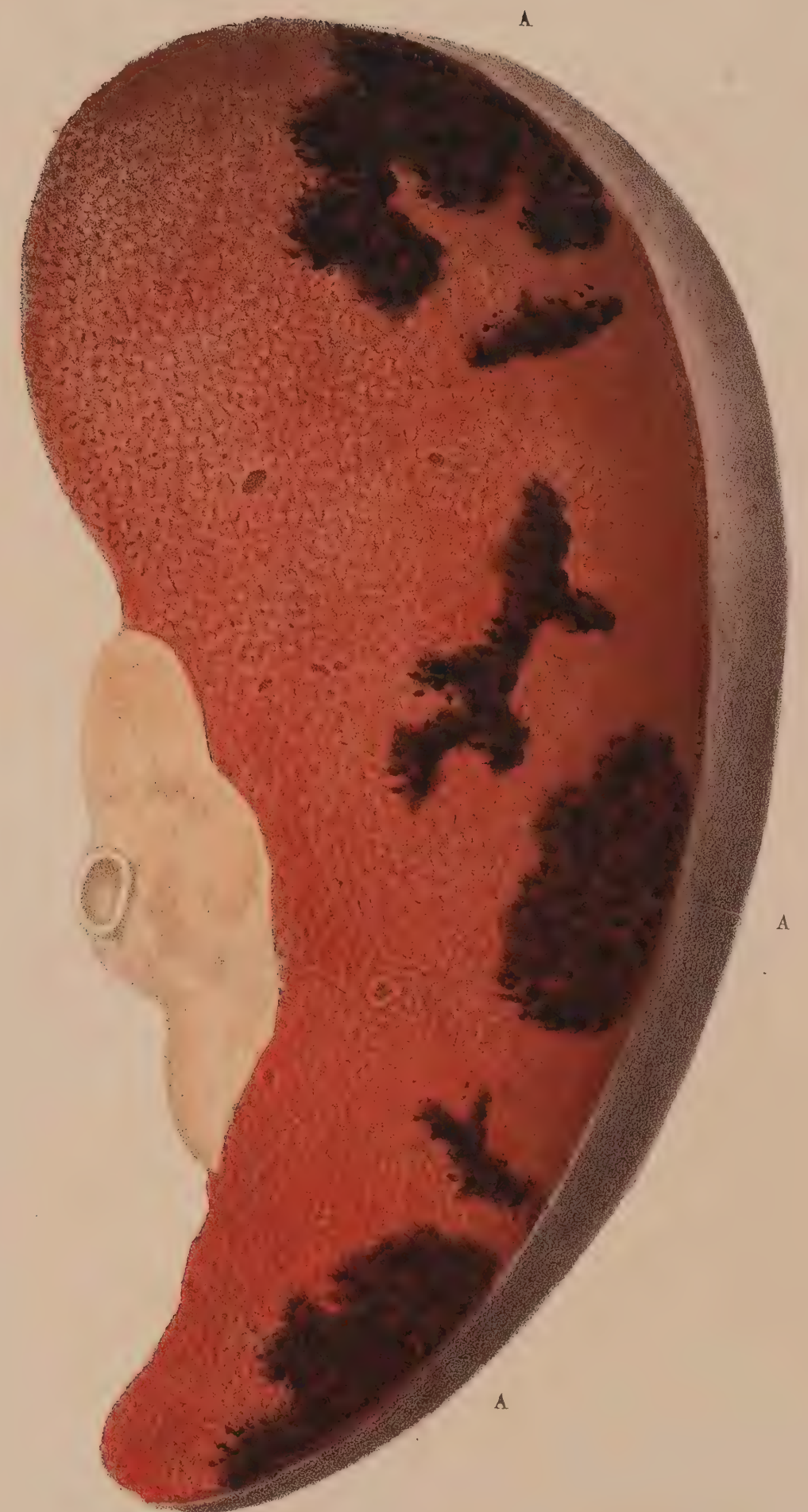

Fig. 1.



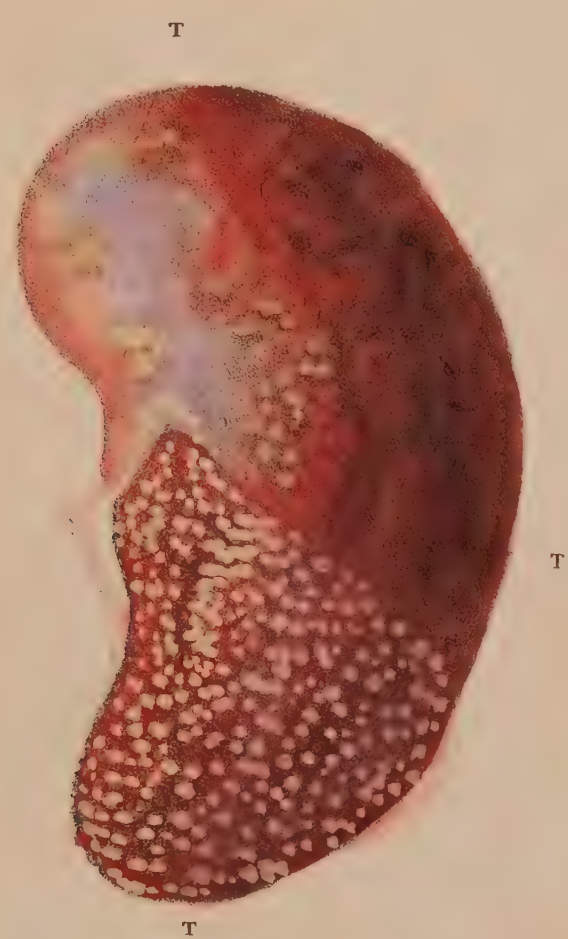

Fig. 2.



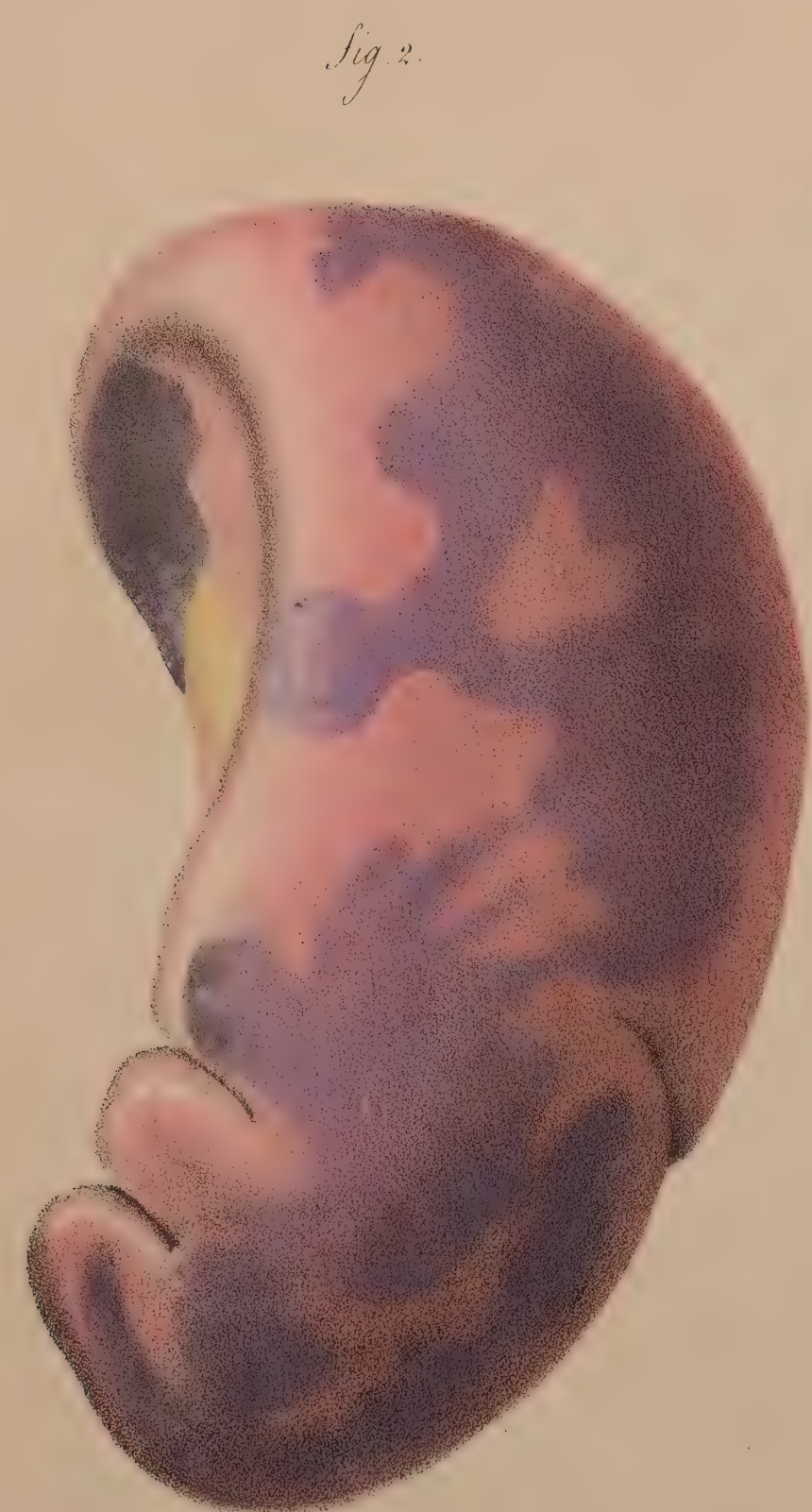

Fig. 2'.



Fig. 4.



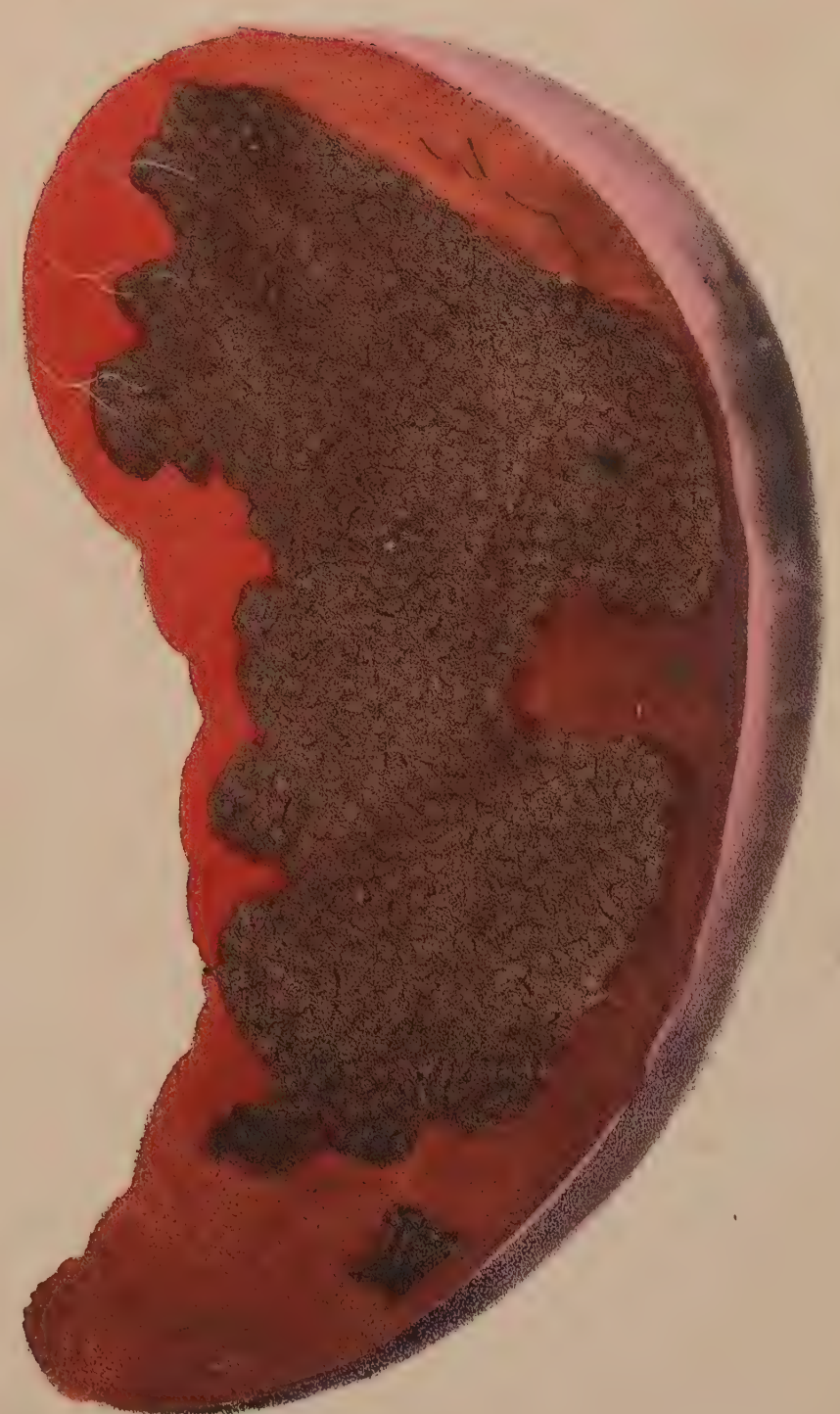

Fig. 2'.

MALADIE DE LA RATE

35.^e Livraison Pl.^{1^{re}}

Kystes Acéphalocystes.

Fig. 1.



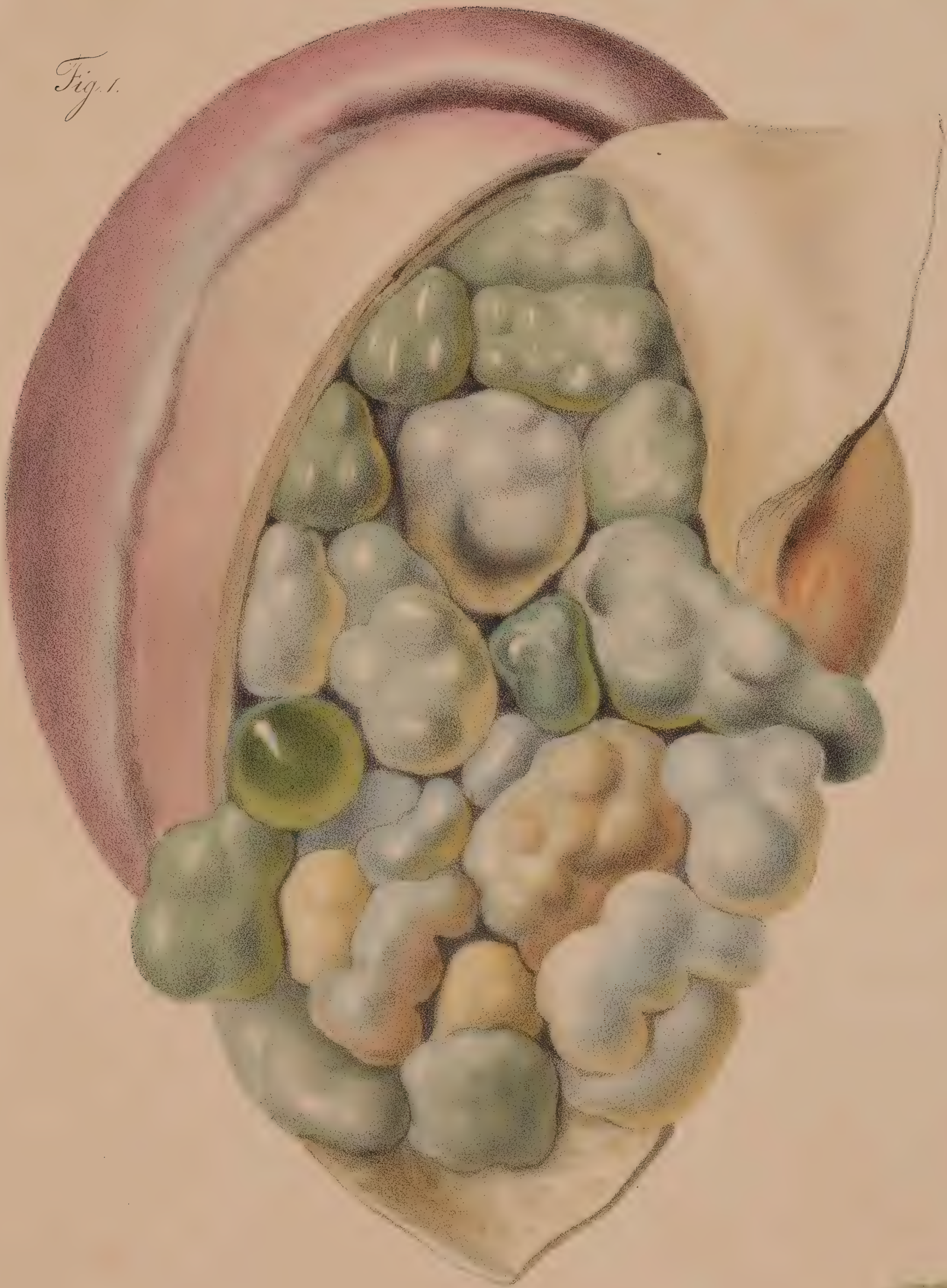

N° 1



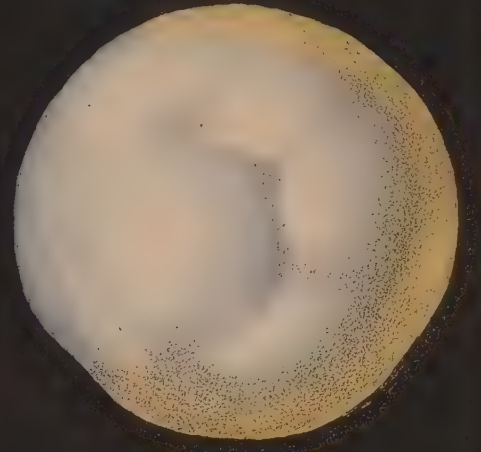

N° 2



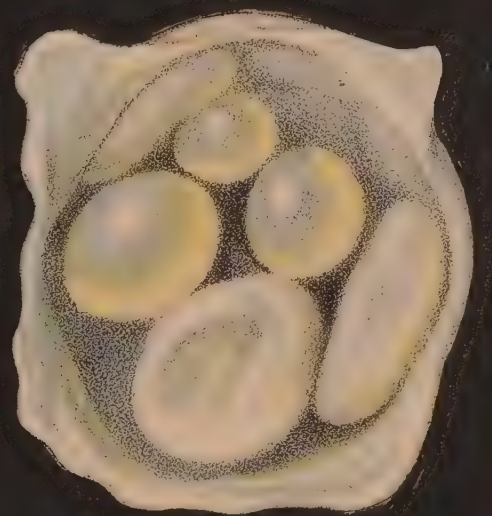

N° 3



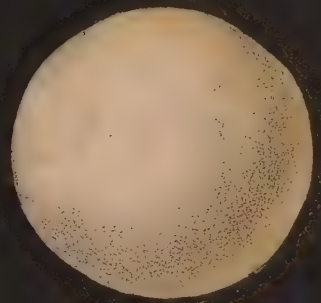

N° 4

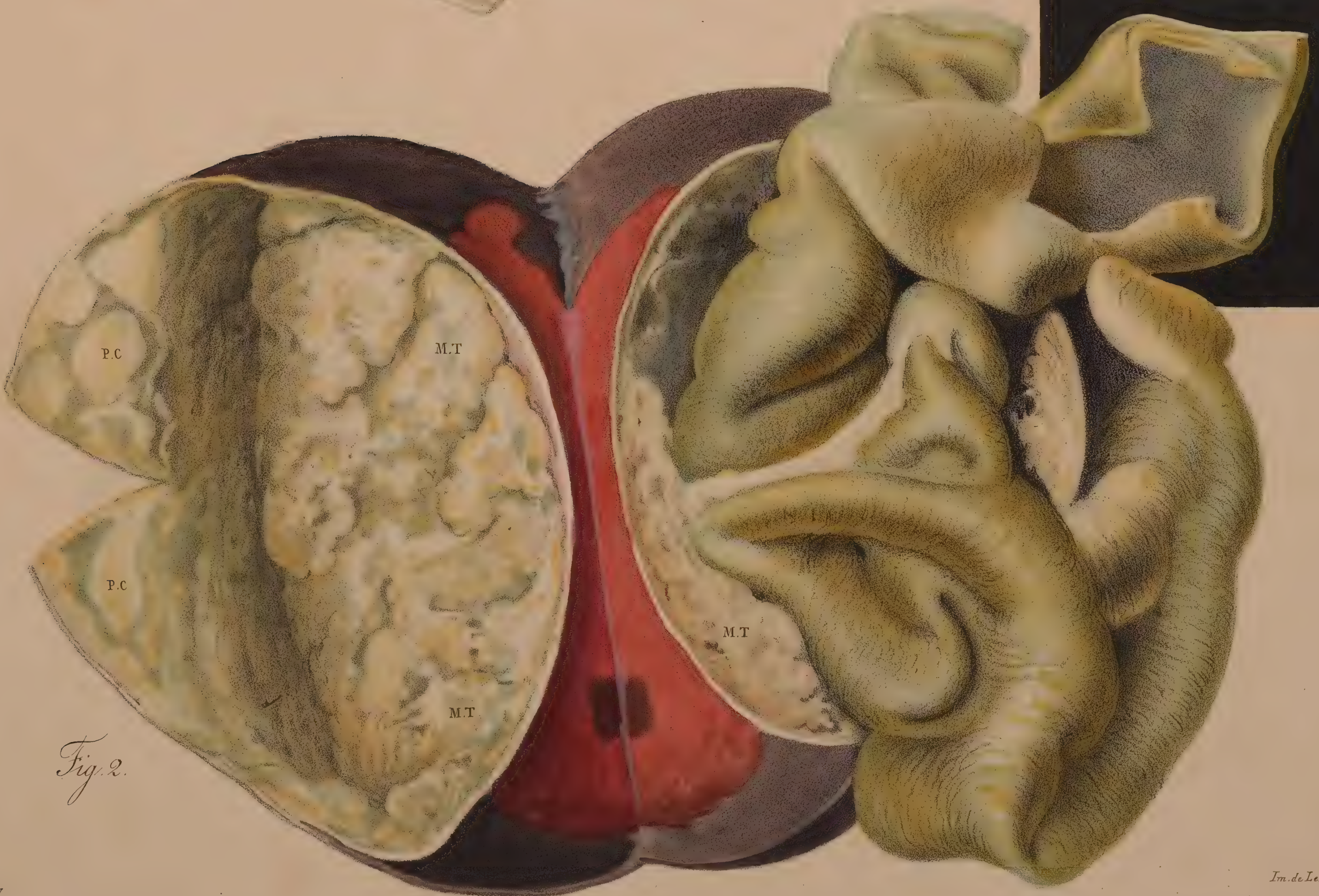

Fig. 2.

C.L.







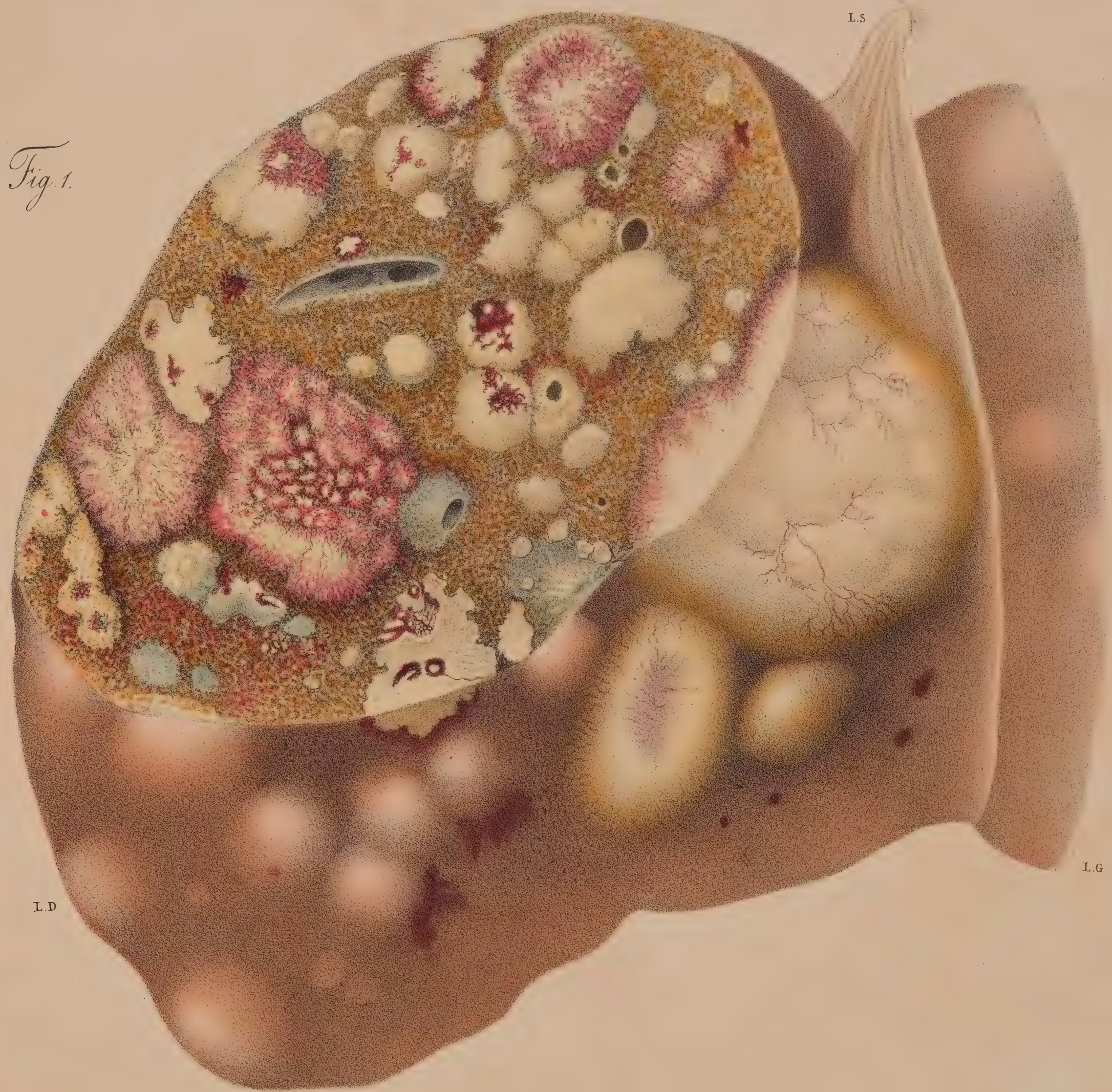

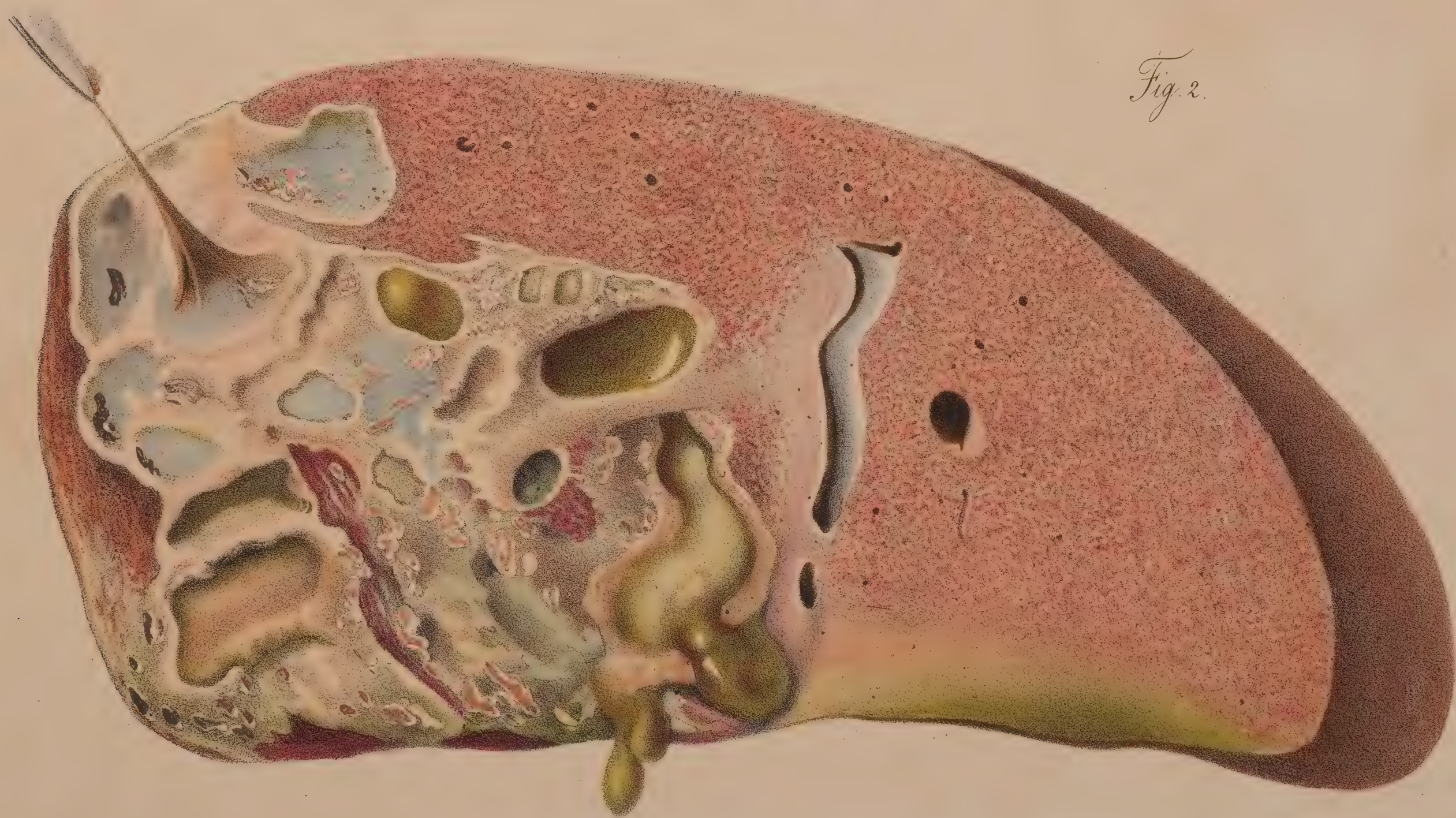

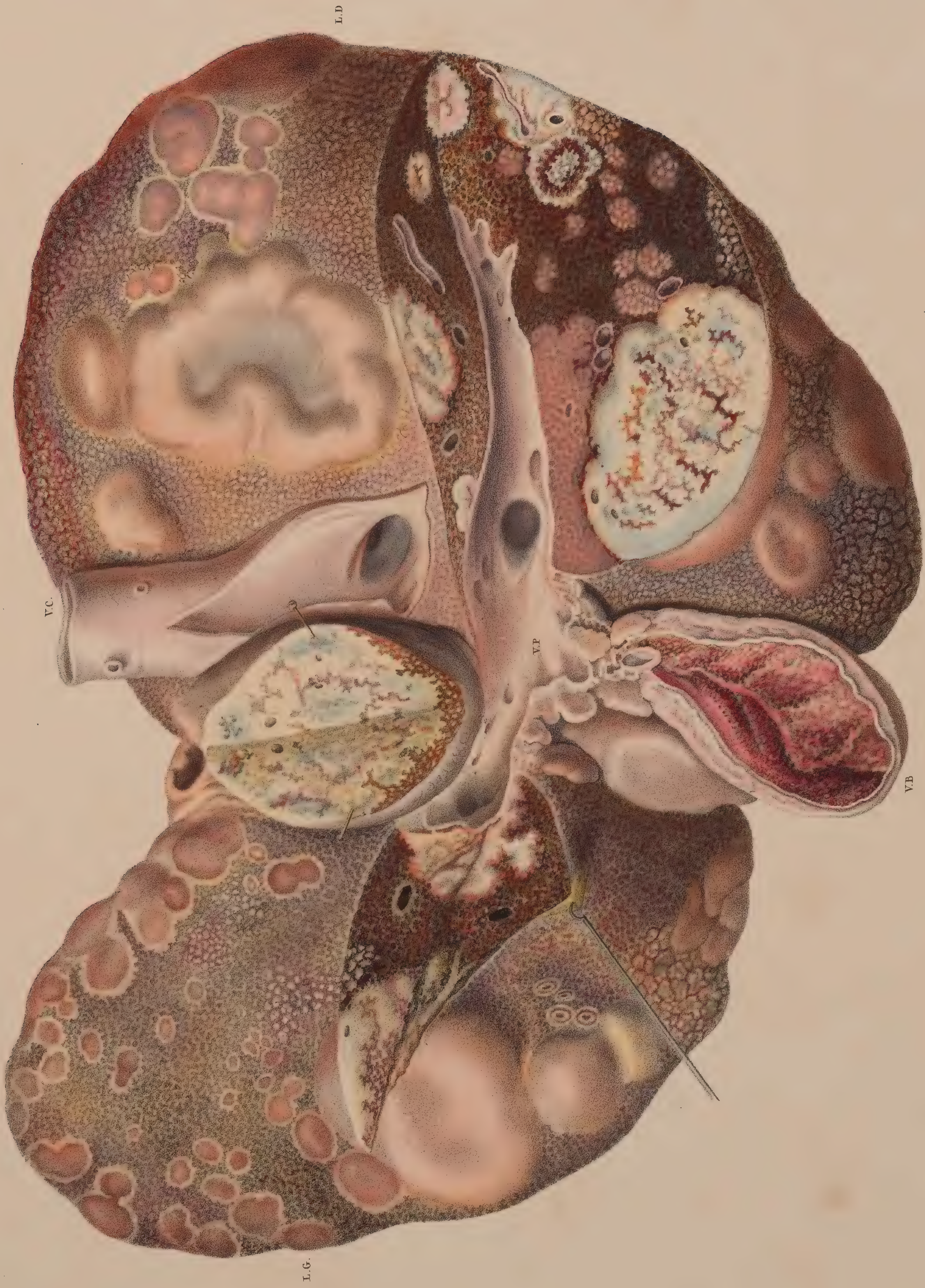

MALADIES DU FOIE.

Cancer.

MALADIES DU FOIE

Calculs biliaires.

29.^e Livraison Pl. 4

Fig. 1.



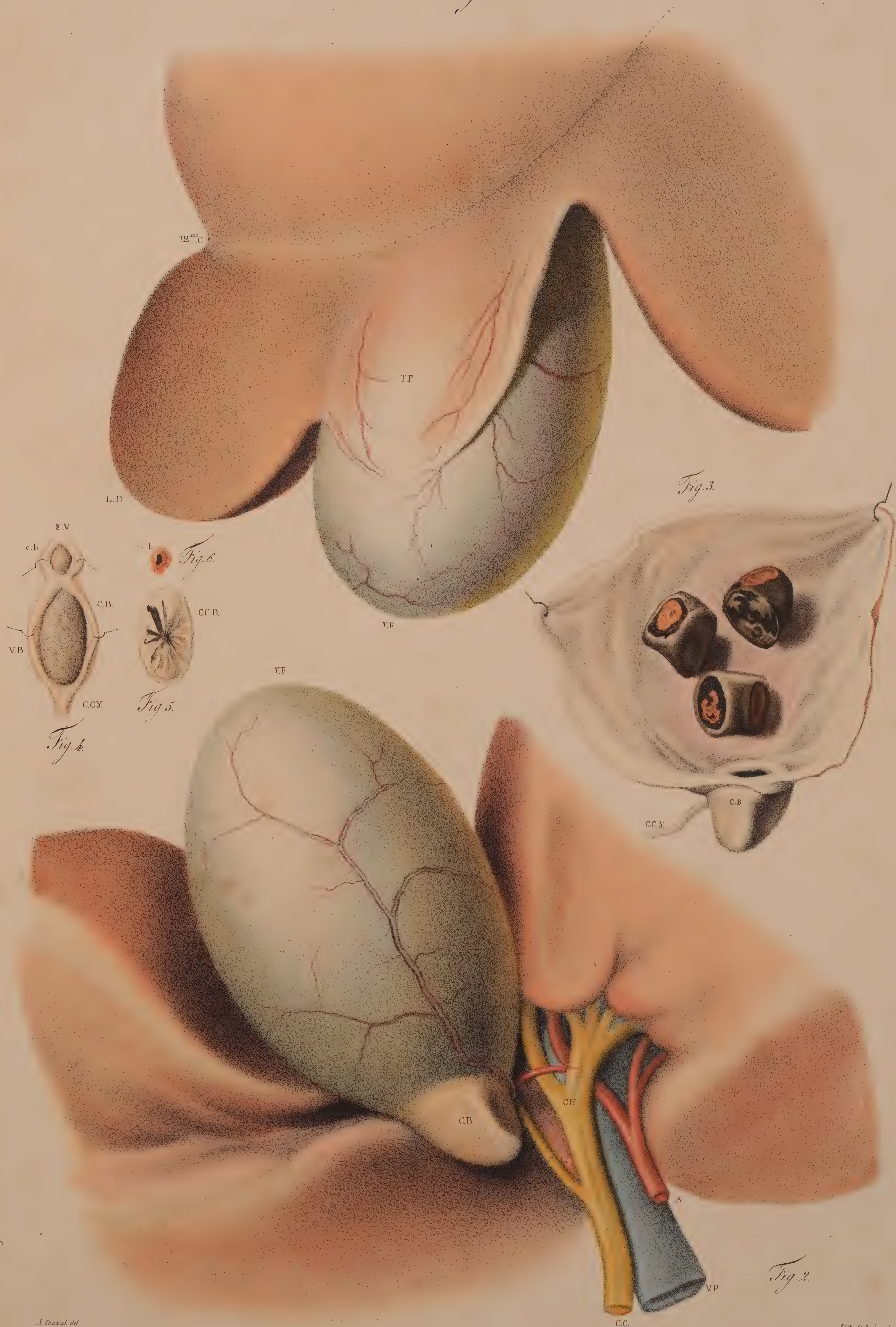

A. Chaxal del.

Lith. de Lemercier, Barraud & Co

MALADIES DU FOIE

Abcès.

40.^e livraison Pl. 1.



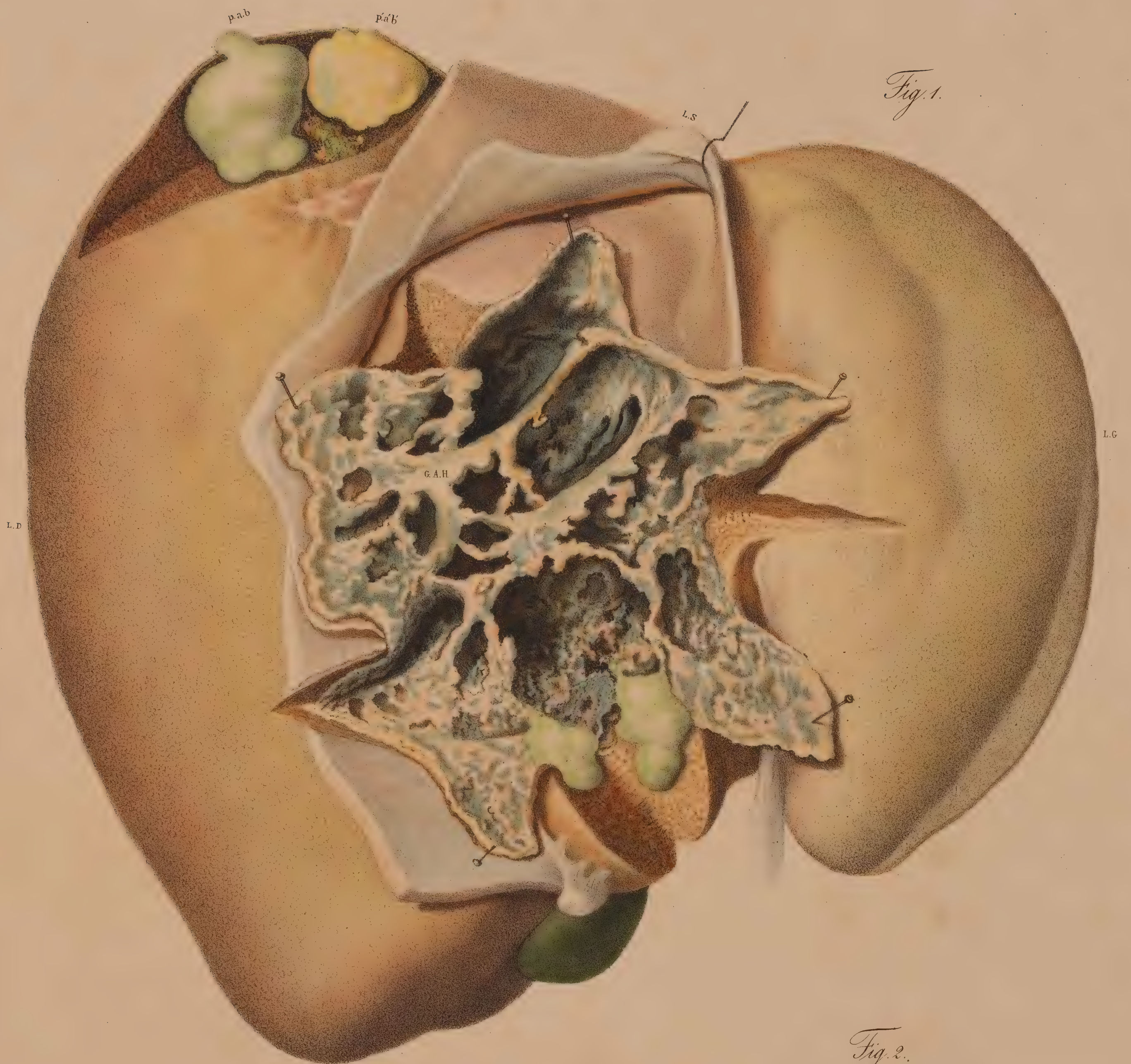

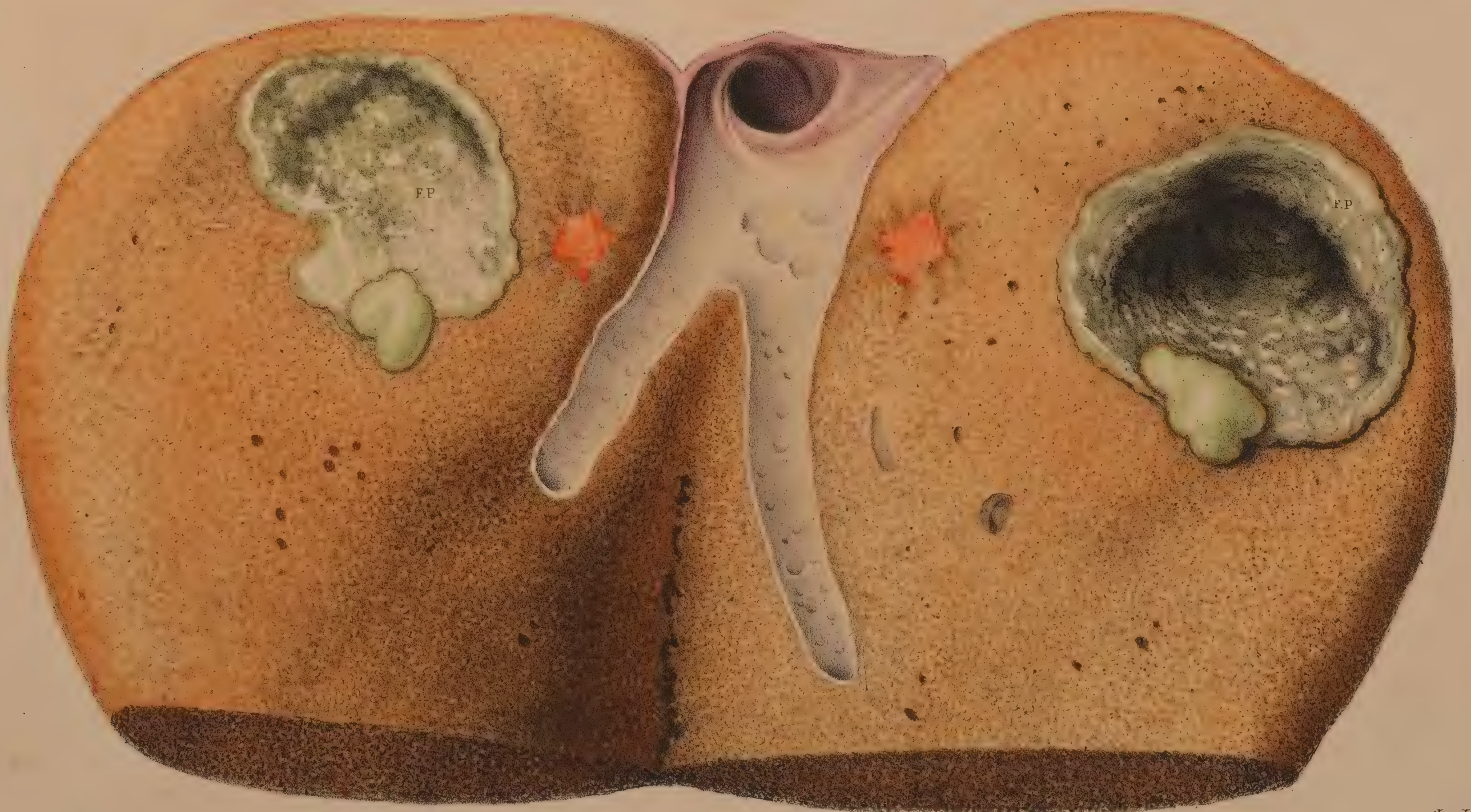

A. Charal del.

Imp. Lemercier, Bonard et C.

MALADIES DU FOIE

Mélanose.

22.^e Livraison, Pl. I.



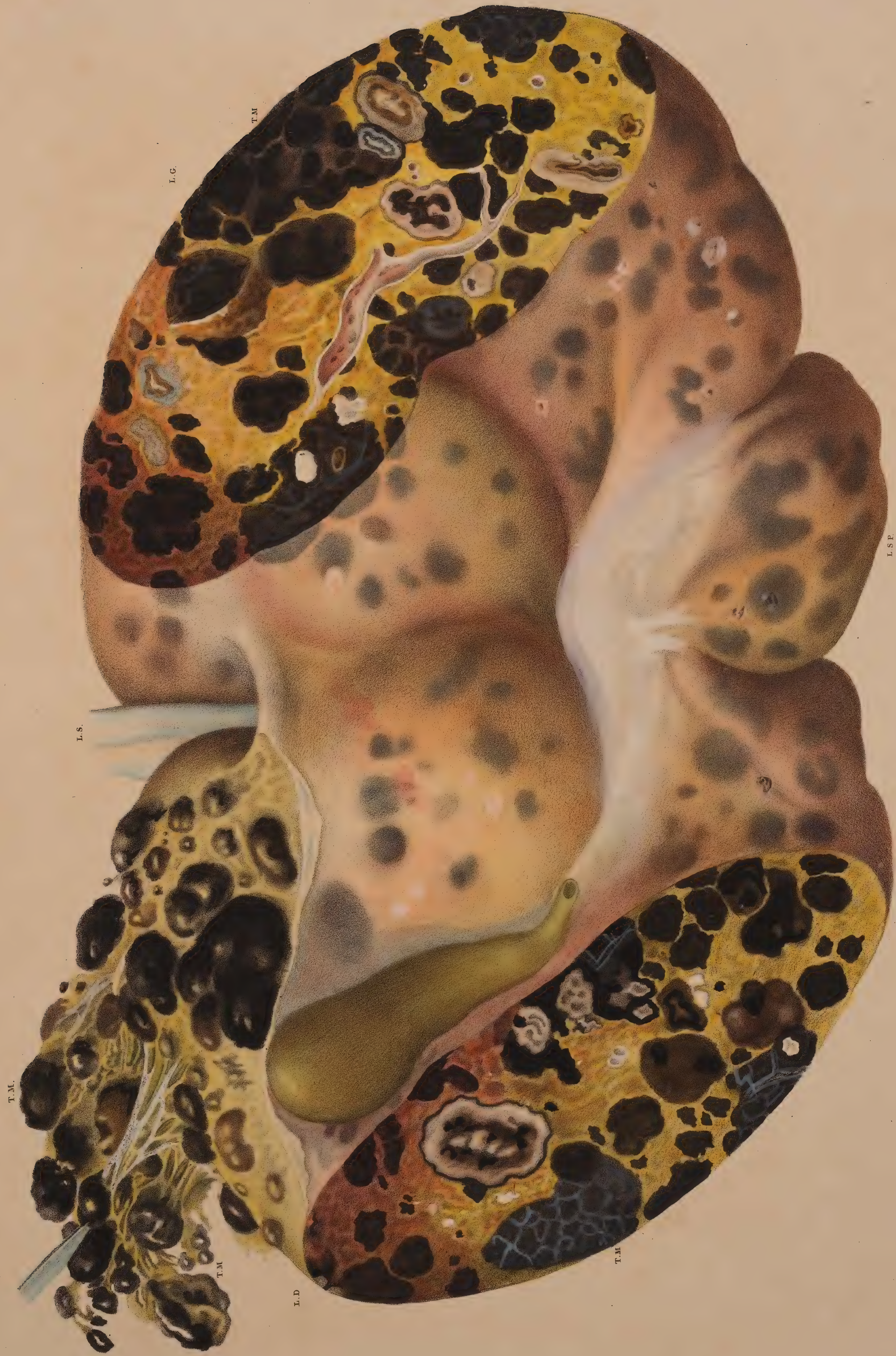

A. Charcot del.

J. de Bonard, r. de l'abbaye 4.

